

ANATOMY

**Ushbu yig'ilgan ma'lumotlar osteologiya
bo'limiga oid!**

**[TASHKENT MEDICAL ACADEMY]
[G'ulomov Iqboljon]
[Anatomy]
[Osteology]
[October 13.2021]**

IBOB UMURTQA POG'ONASI

BO'YIN UMURTQALARI

3-6 BO'YIN UMURTQALARI KO'RINISHI



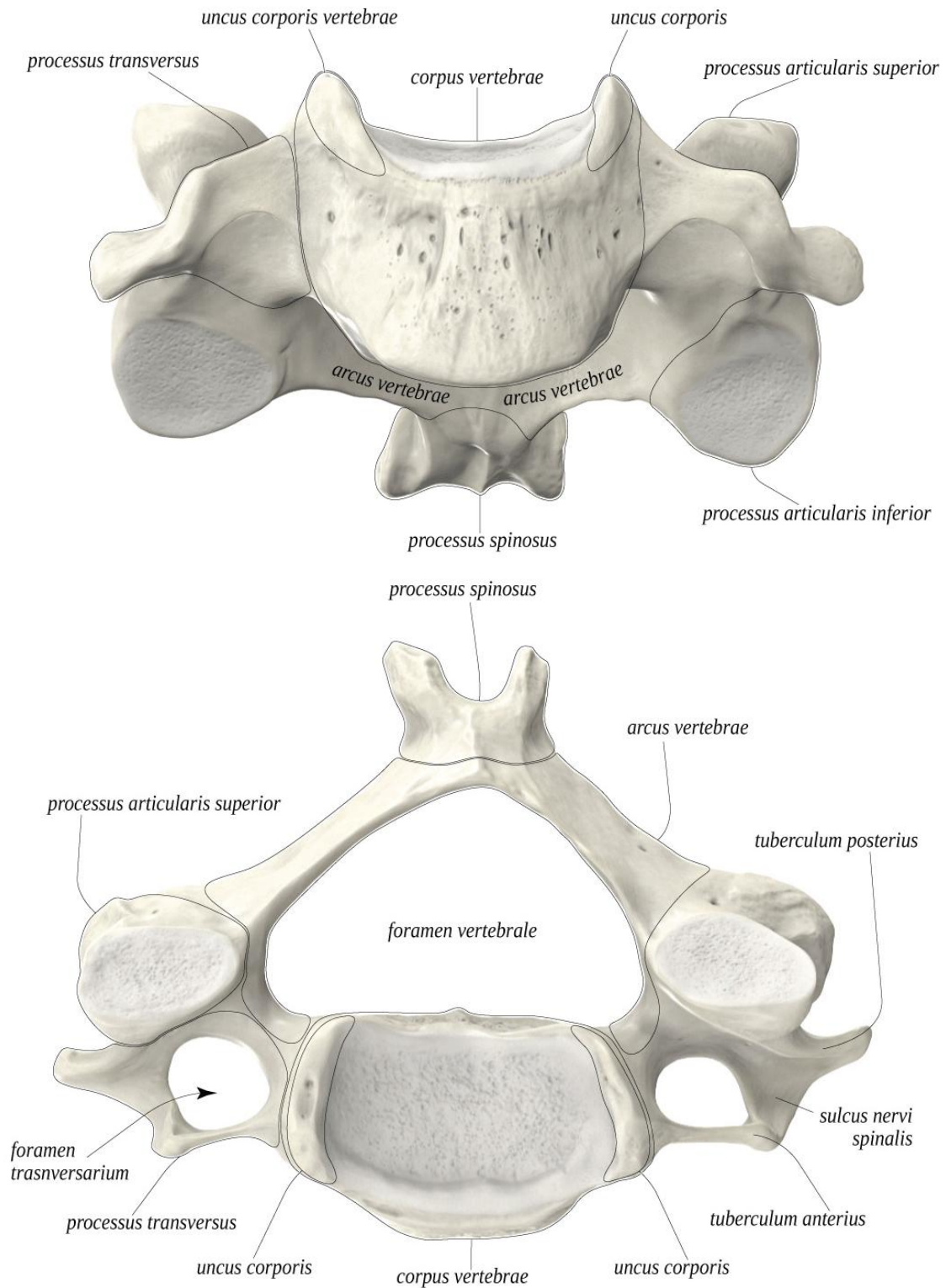

G'ulomov Iqboljon



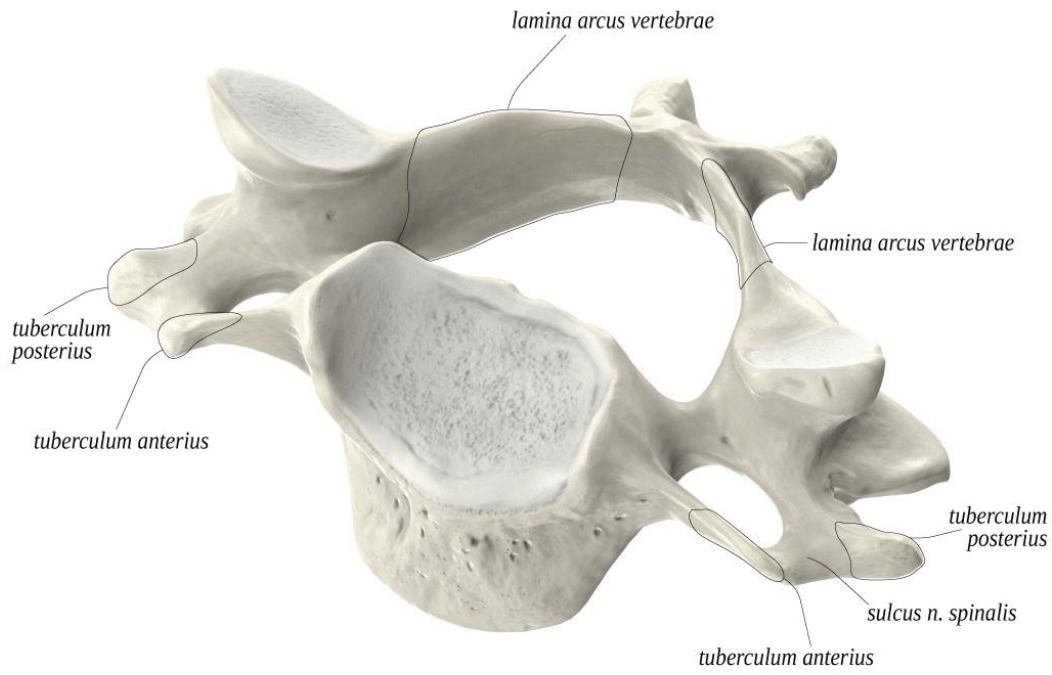

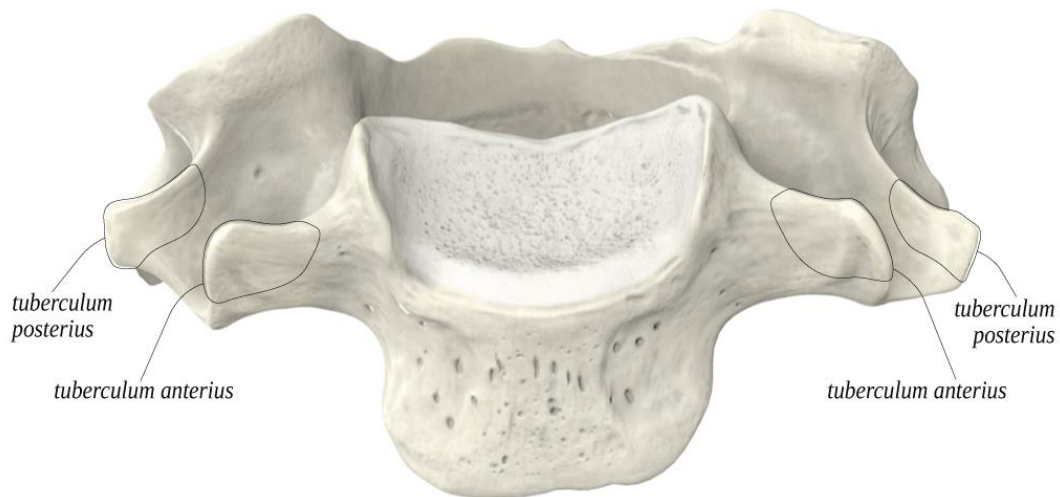

1-BO'YIN UMURTQASI ATLASNING TUZILISHI



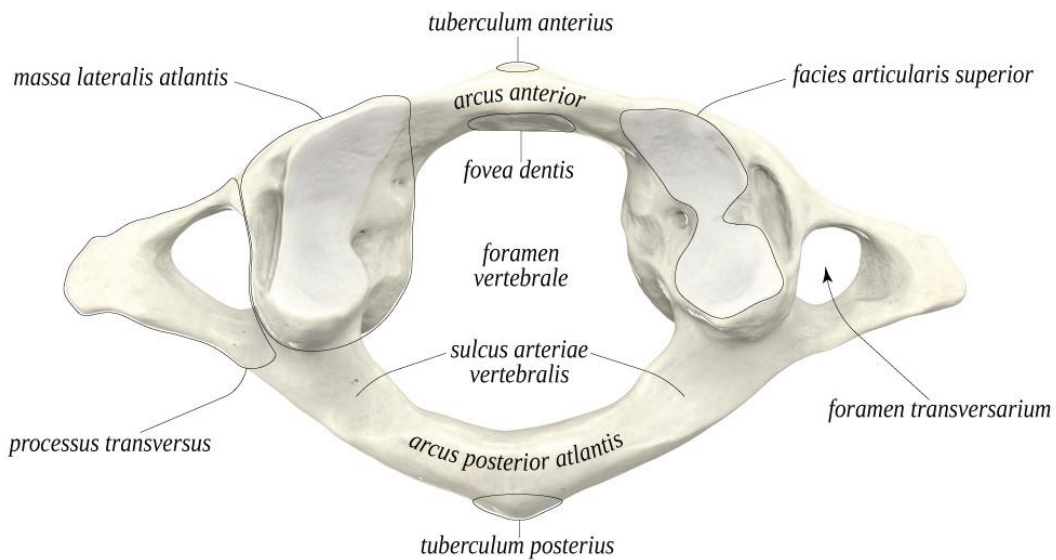

G'ulomov Iqboljon



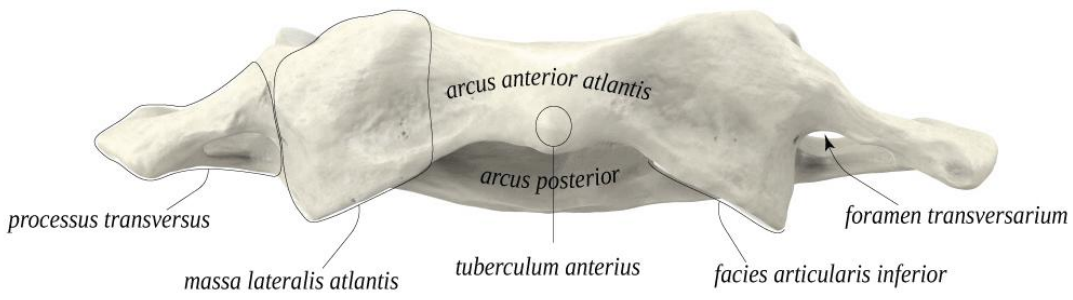

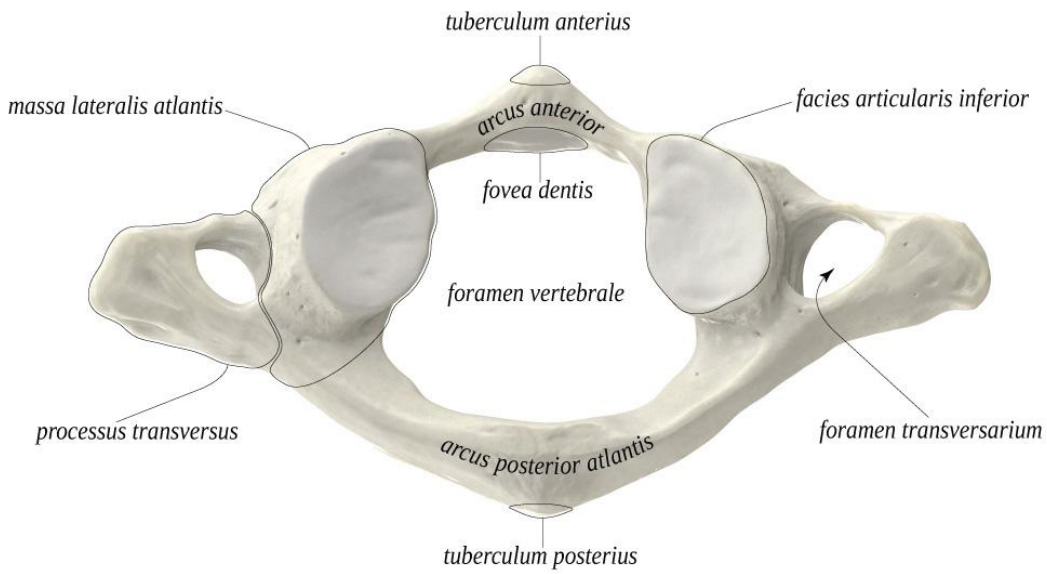

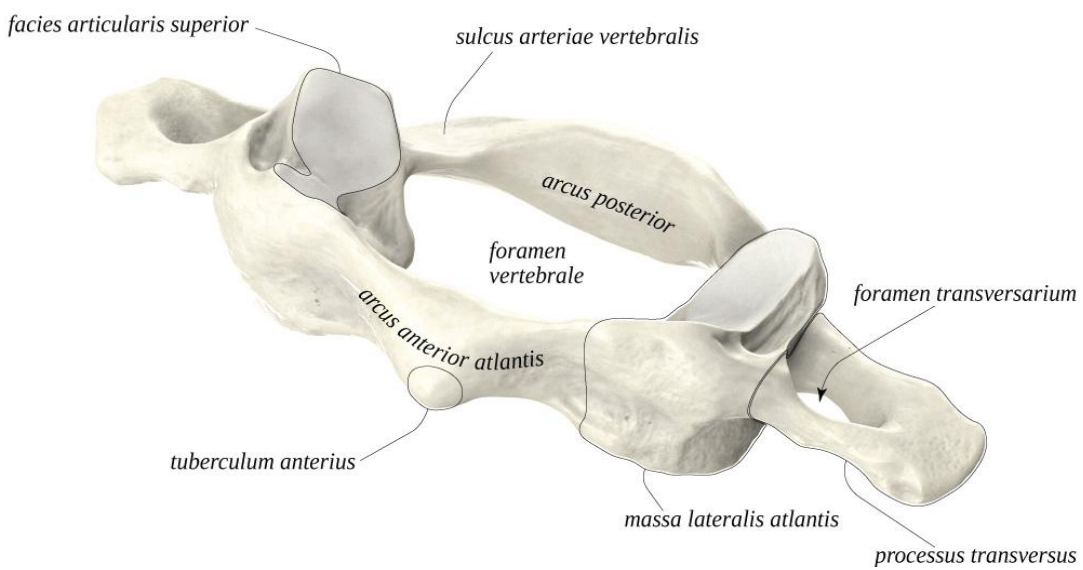

G'ulomov Iqboljon
2-BO'YIN UMURTQASI AXISNING TUZILSHI



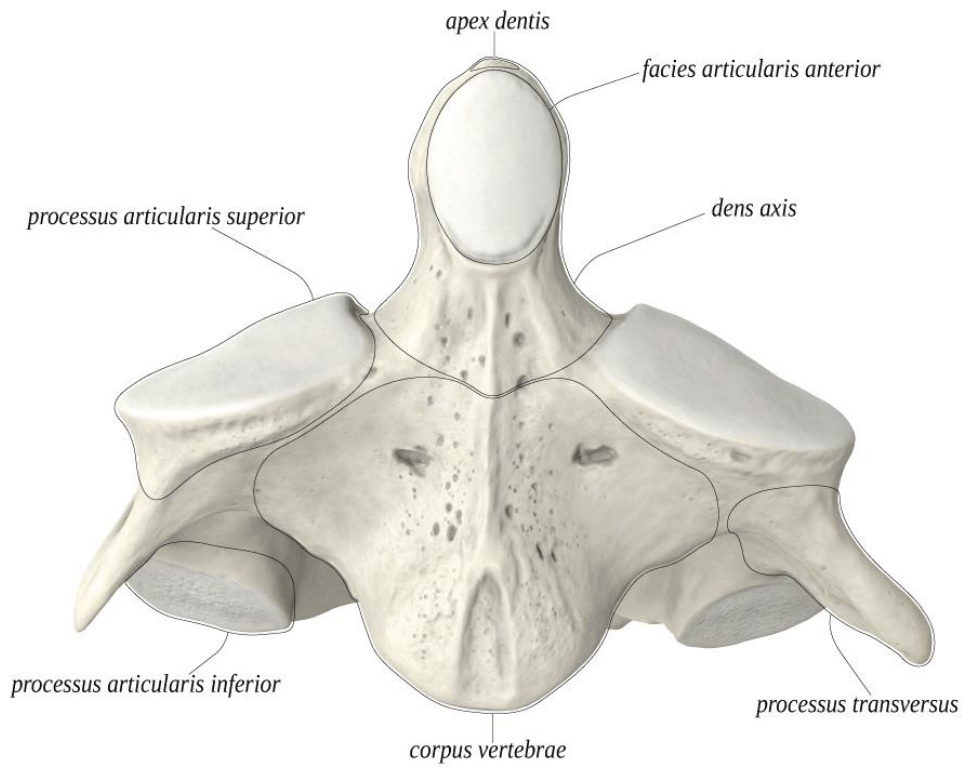

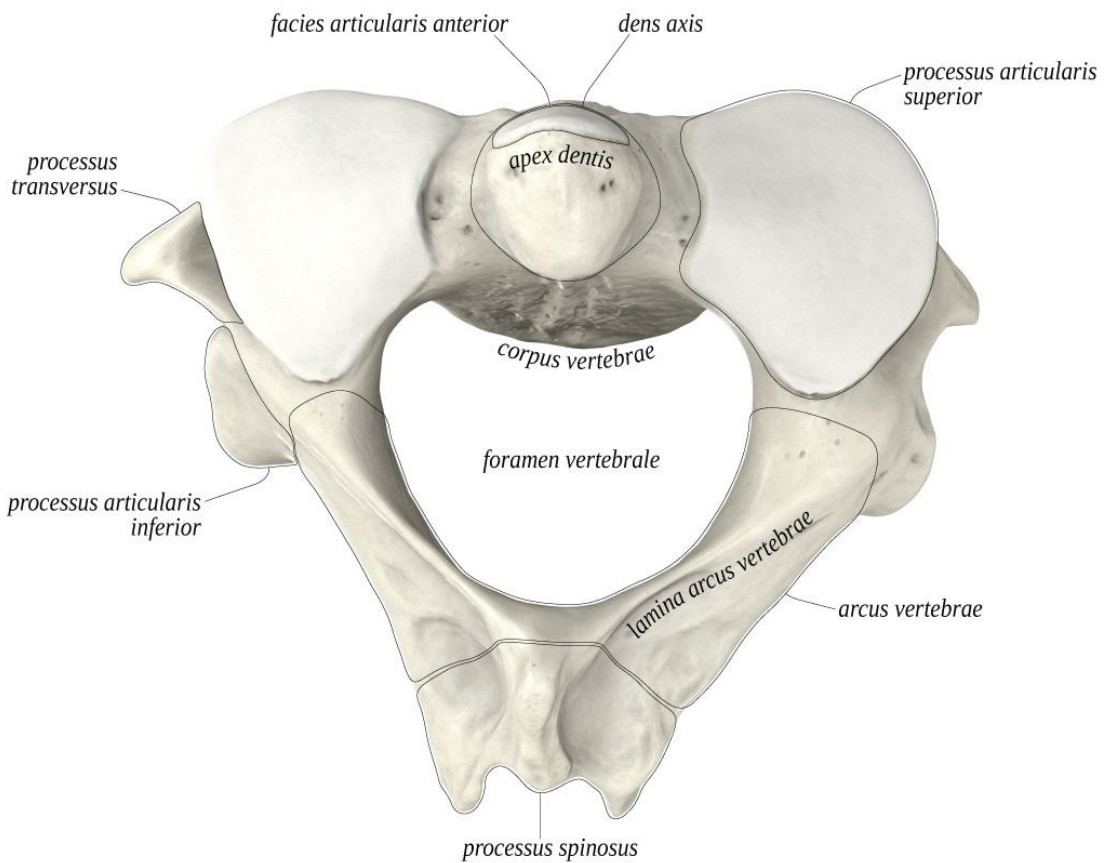

G'ulomov Iqboljon



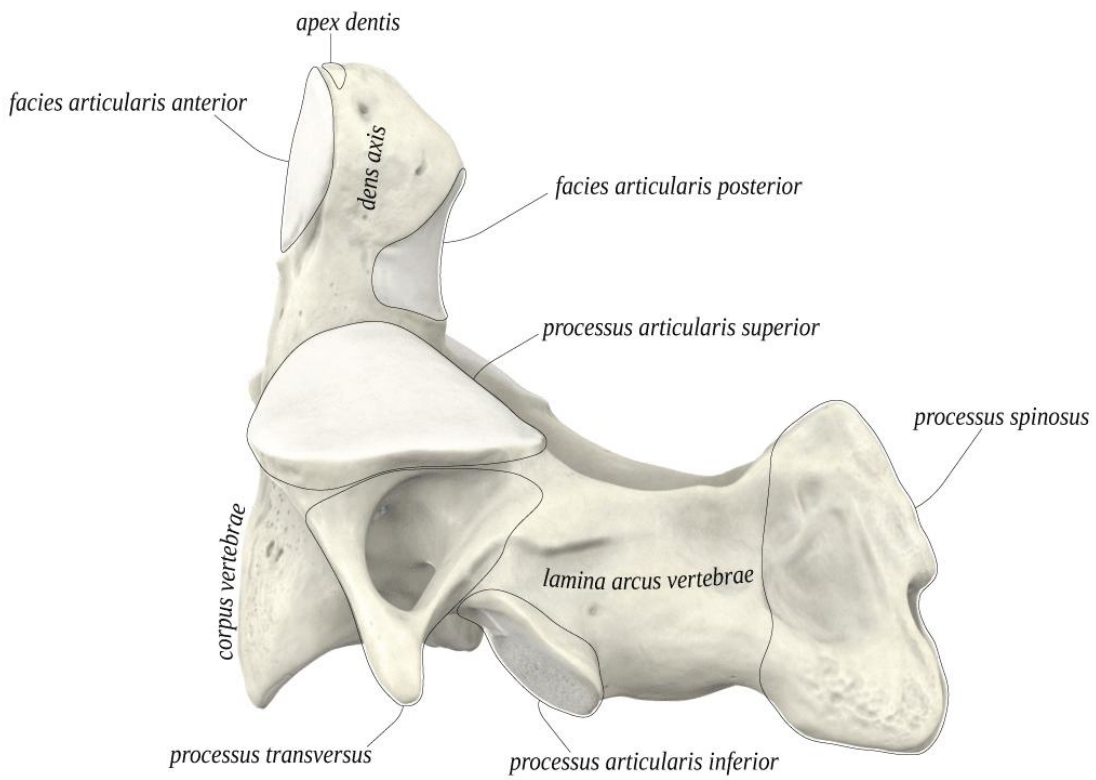

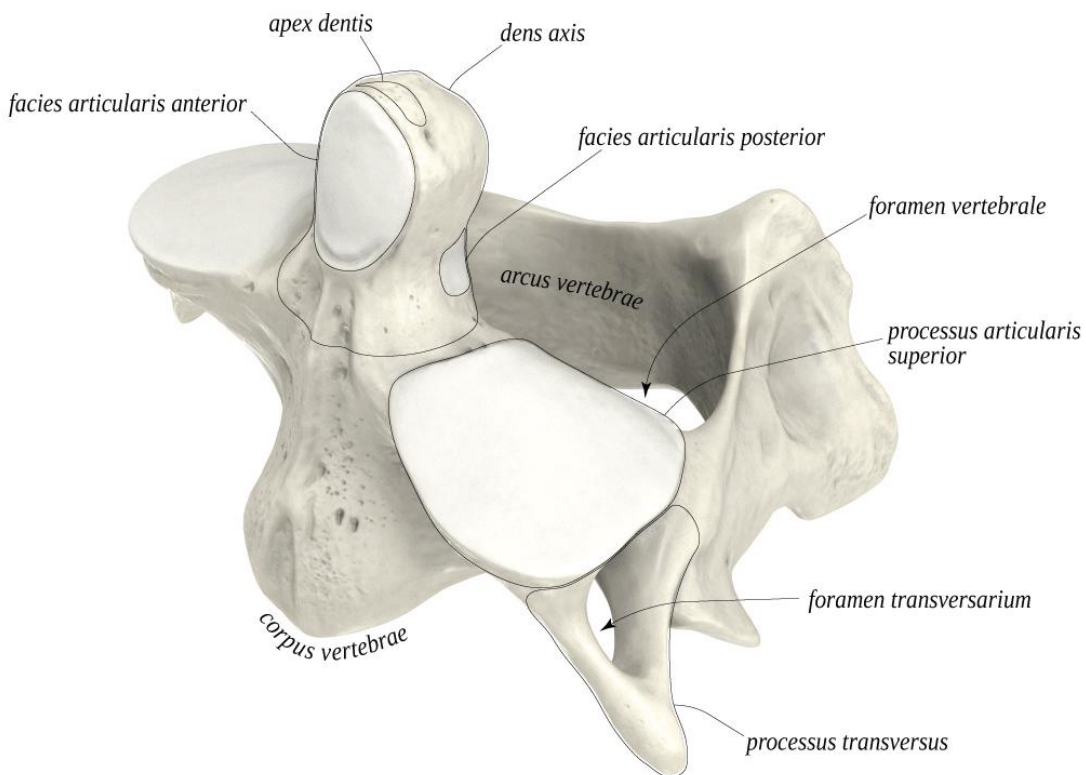

G'ulomov Iqboljon
VII BO'YIN UMURTQASI VERTEBRA PROMINENSNI TUZILISHI



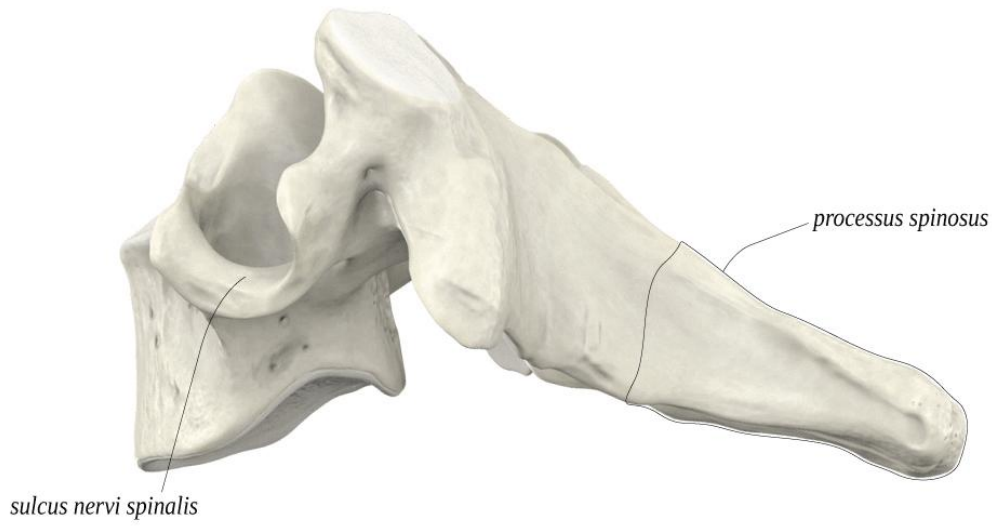

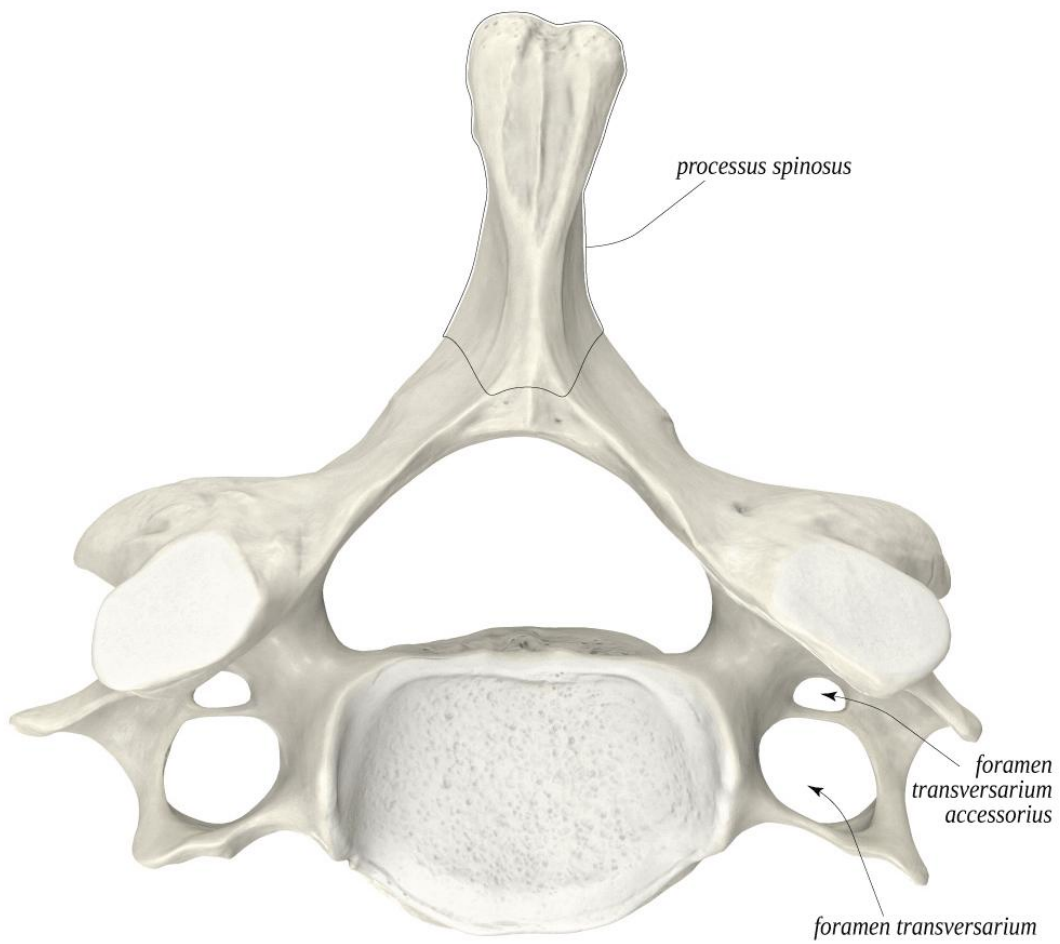

G'ulomov Iqboljon
BO'YIN UMURTQALARINING KOMLEKS KO'RINISHI



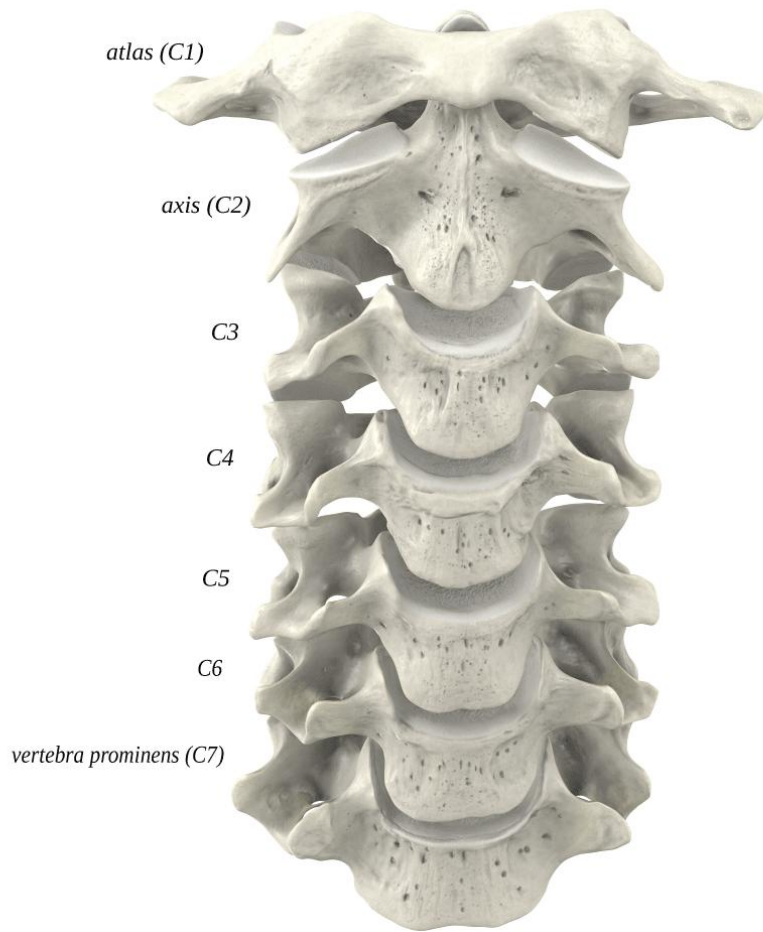

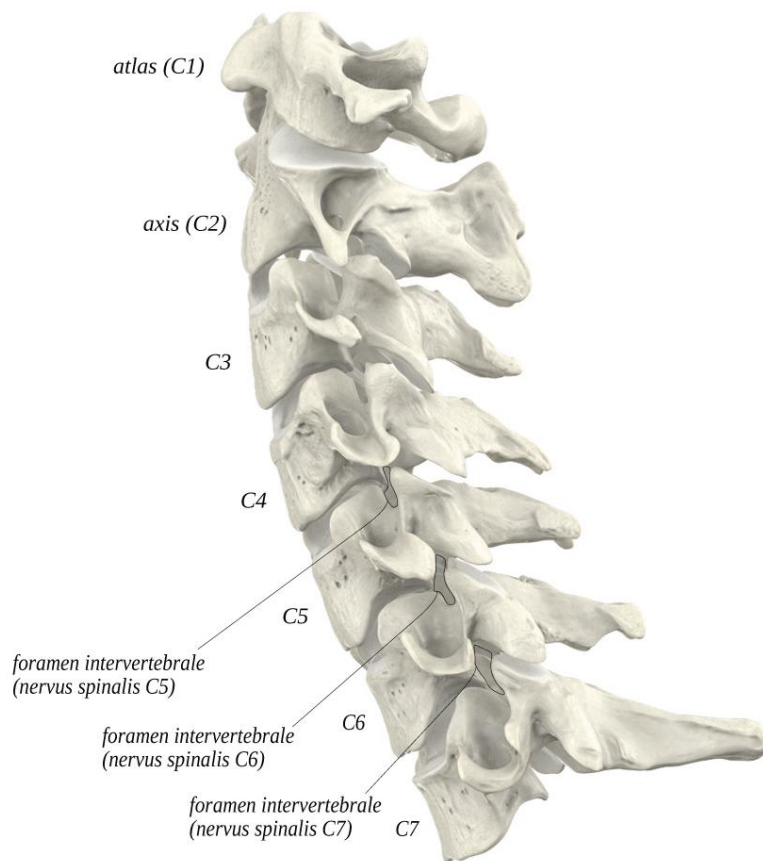

G'ulomov Iqboljon
KO'KRAK UMURTQALARINING TUZILISHI



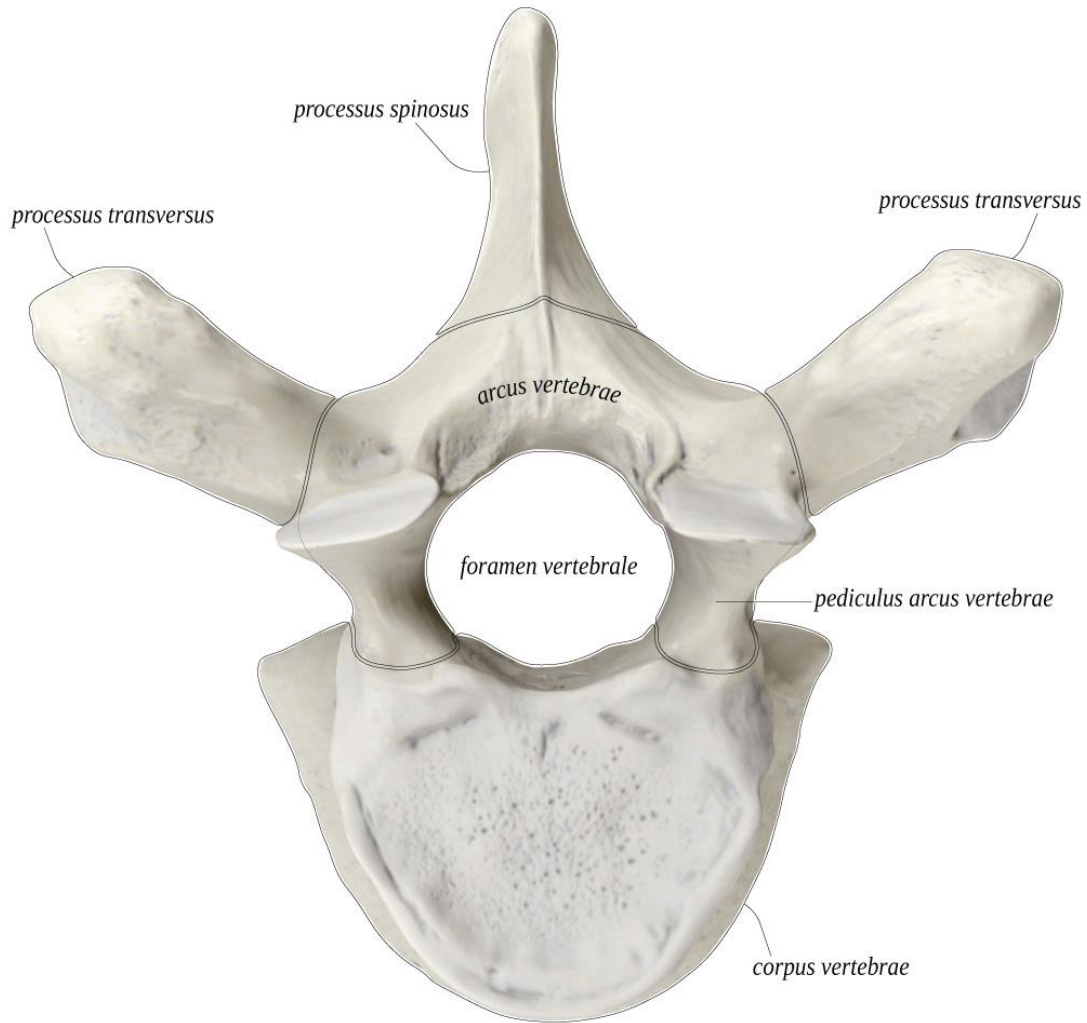

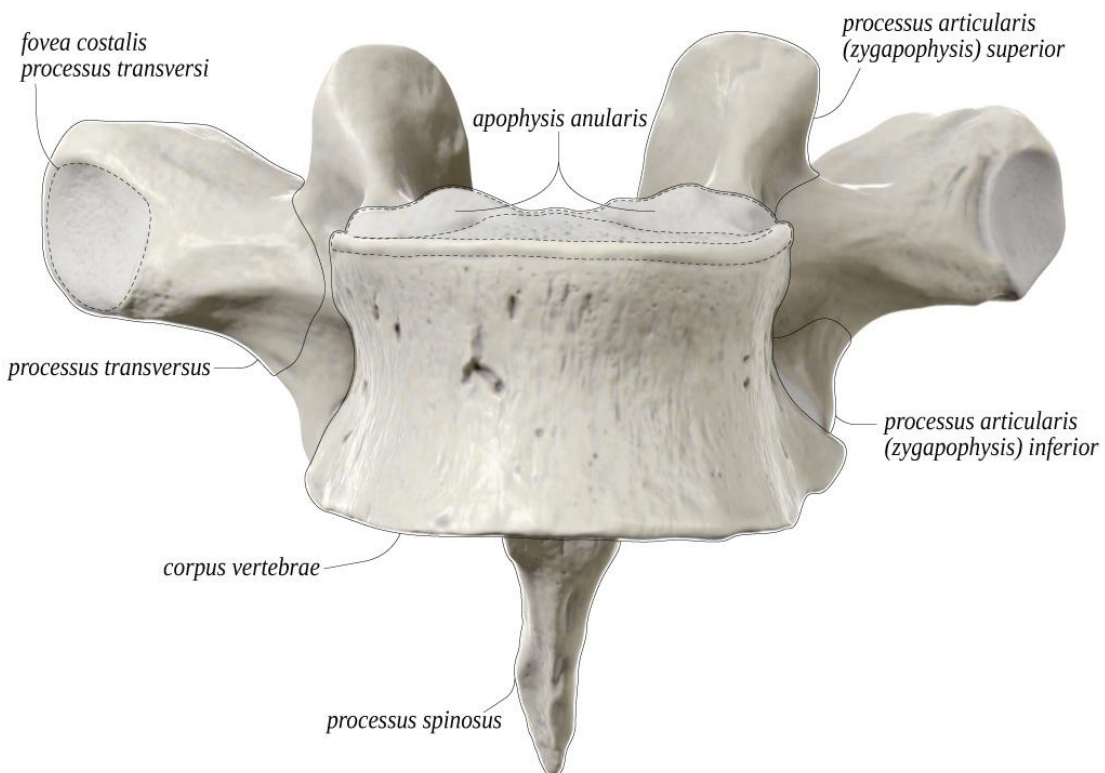

G'ulomov Iqboljon



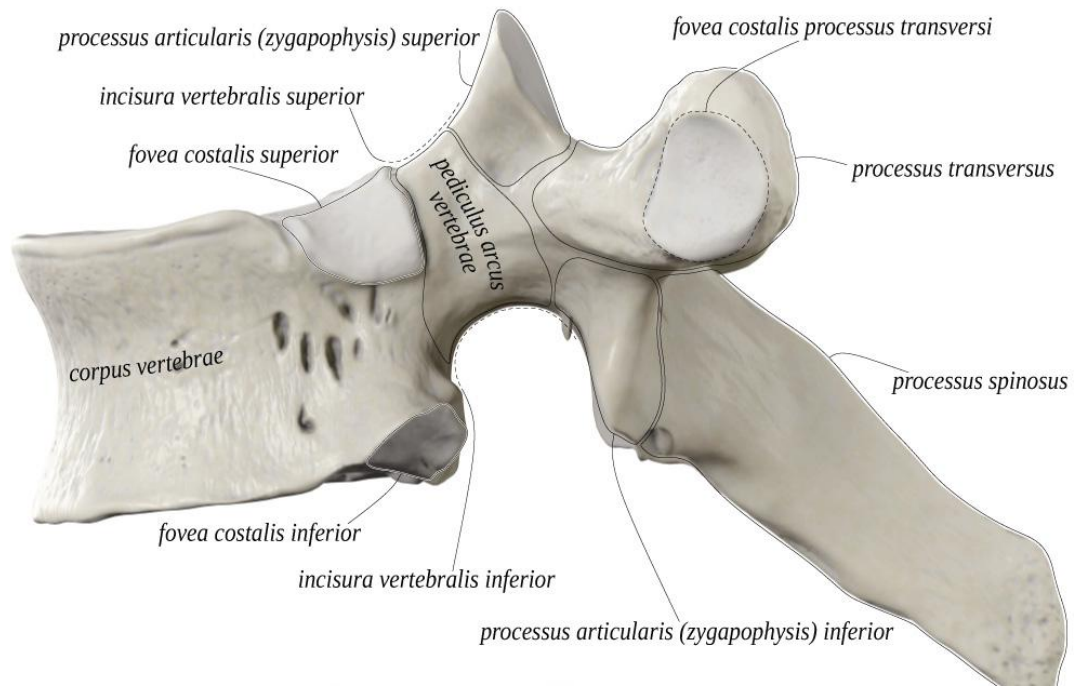

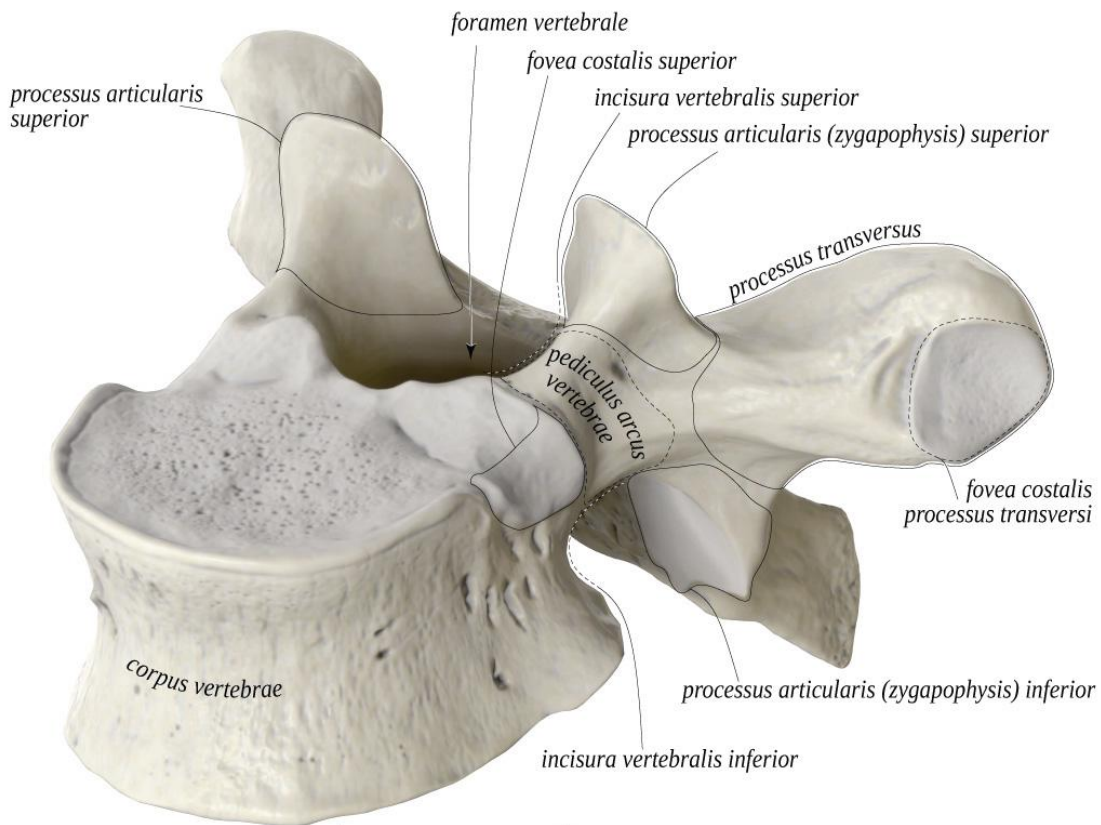

G'ulomov Iqboljon



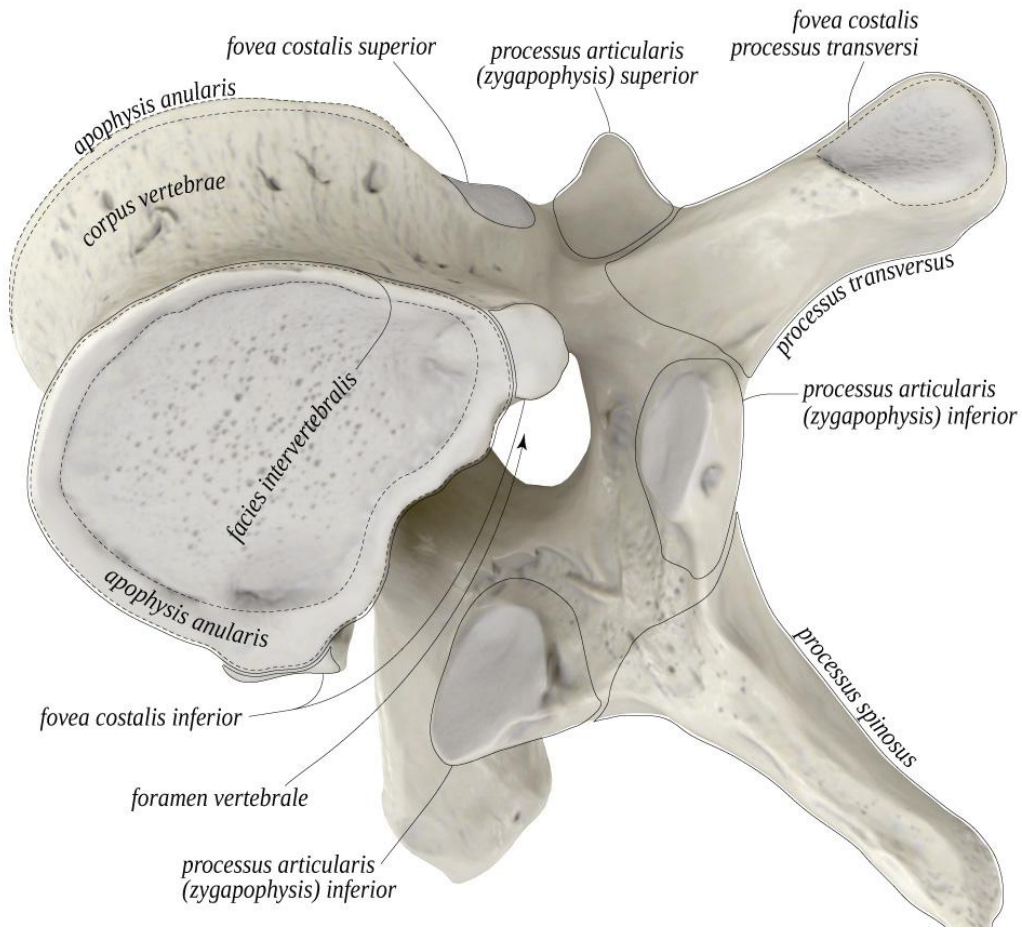

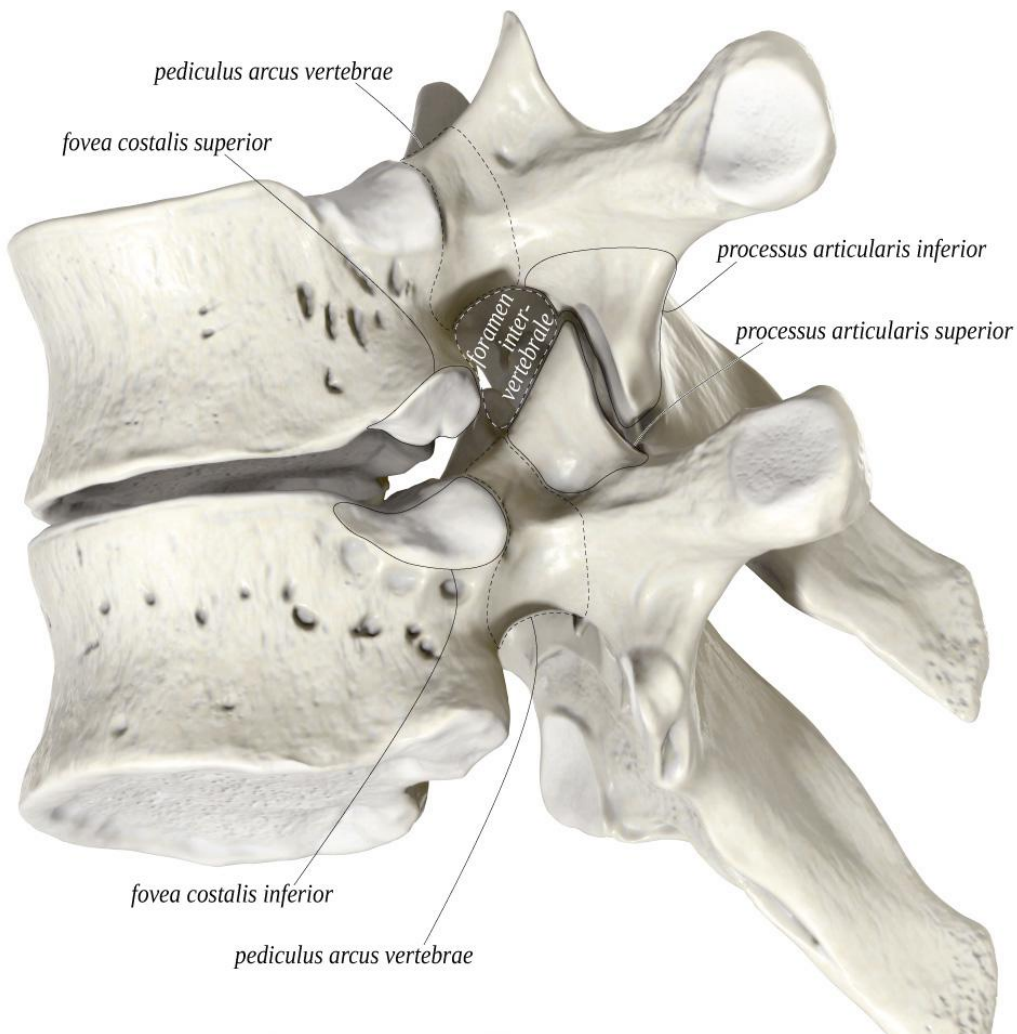

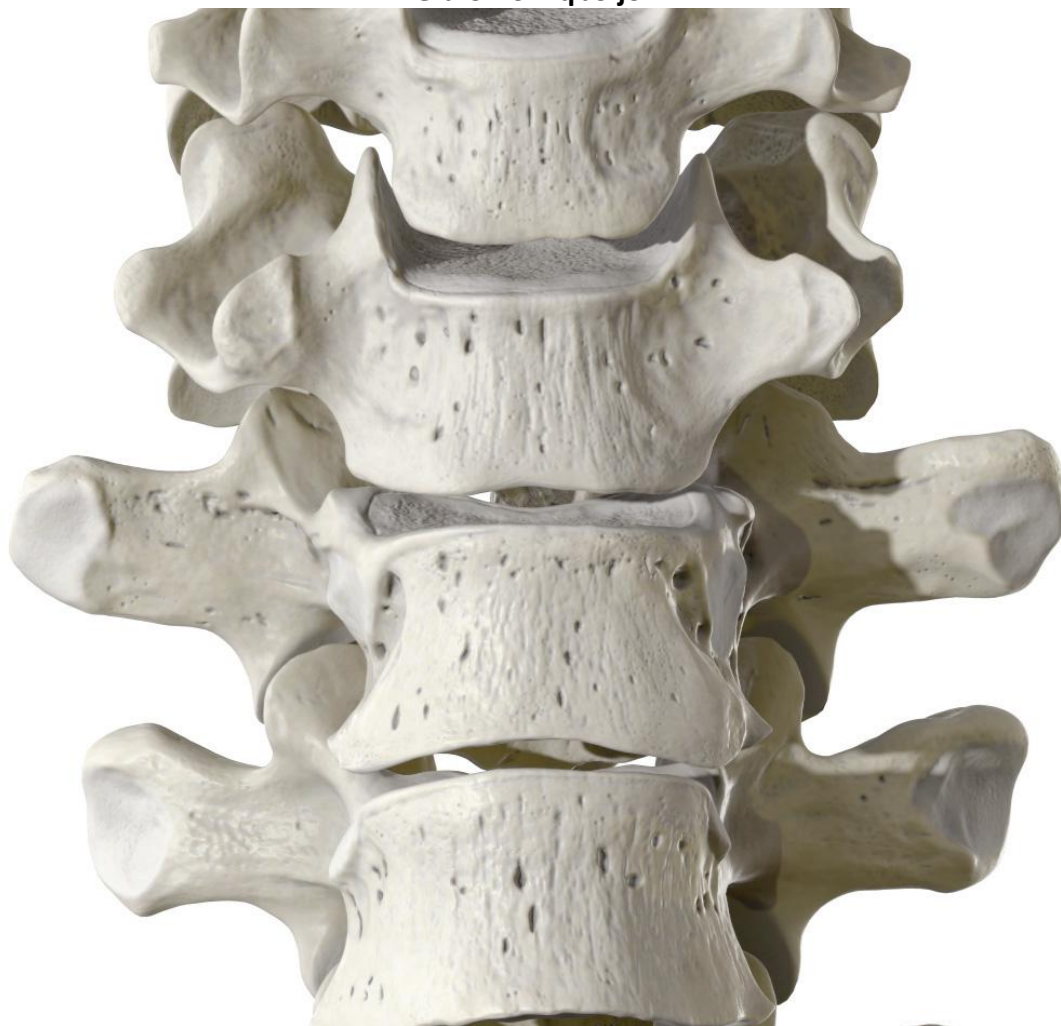

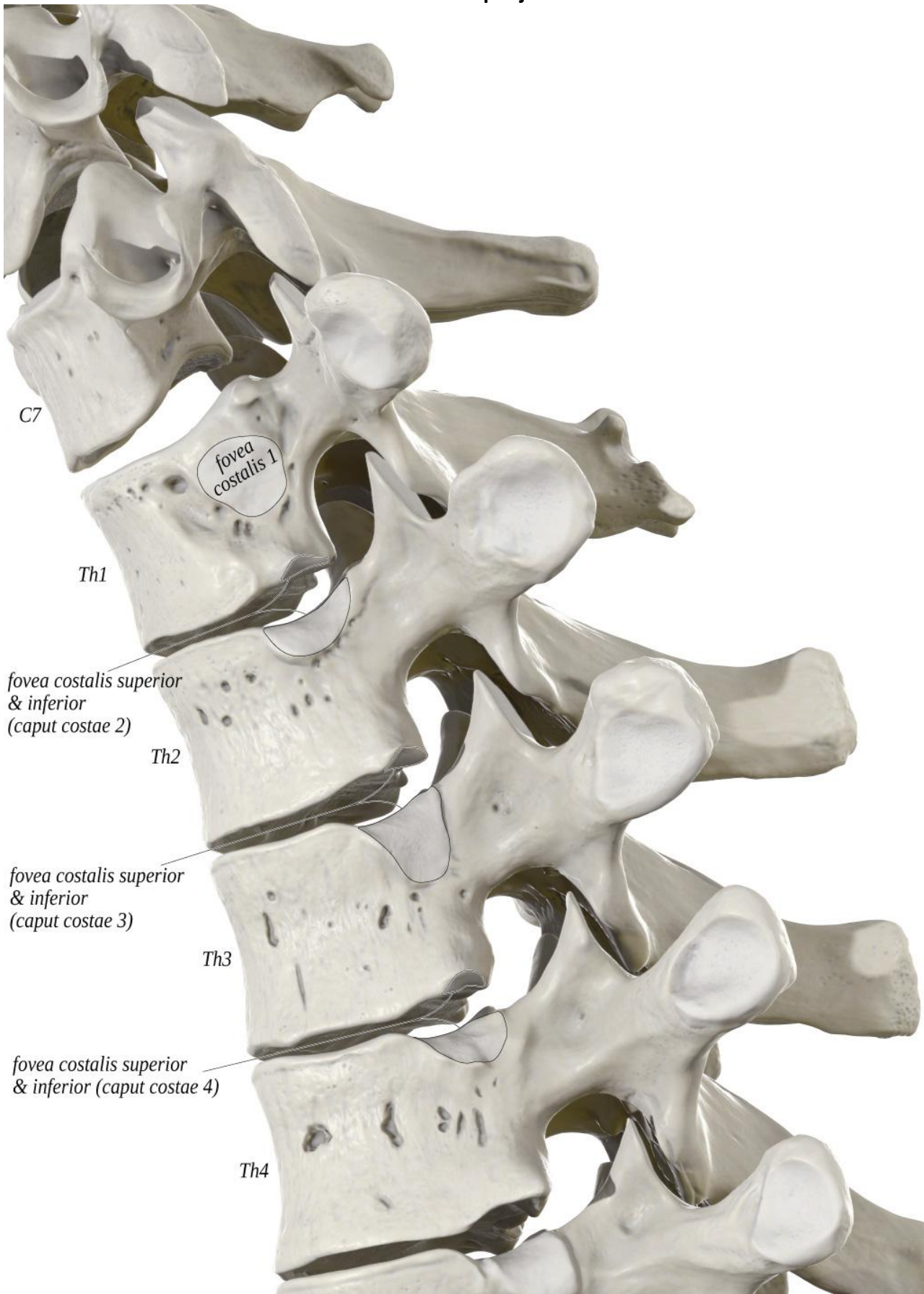

G'ulomov Iqboljon

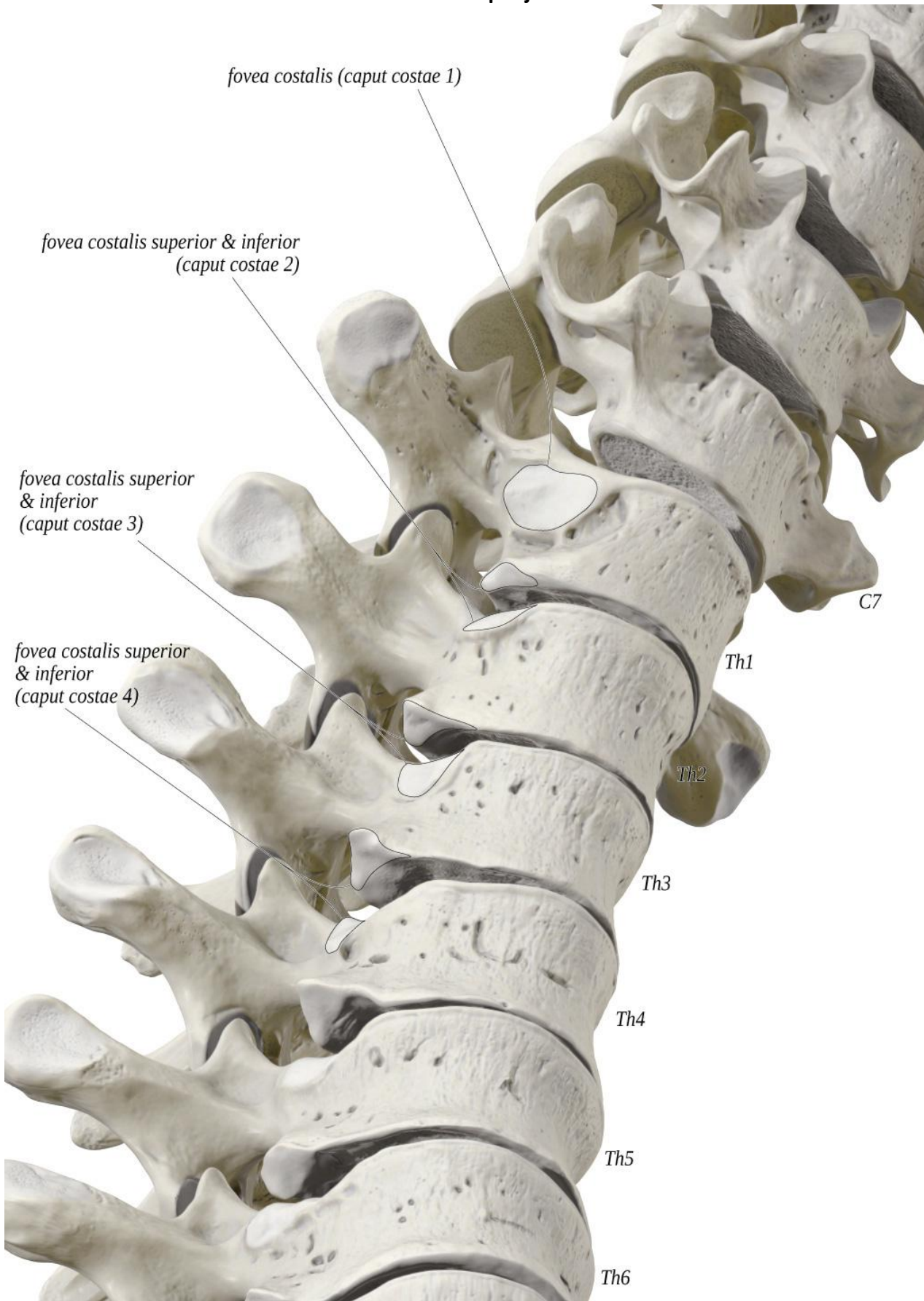

G'ulomov Iqboljon

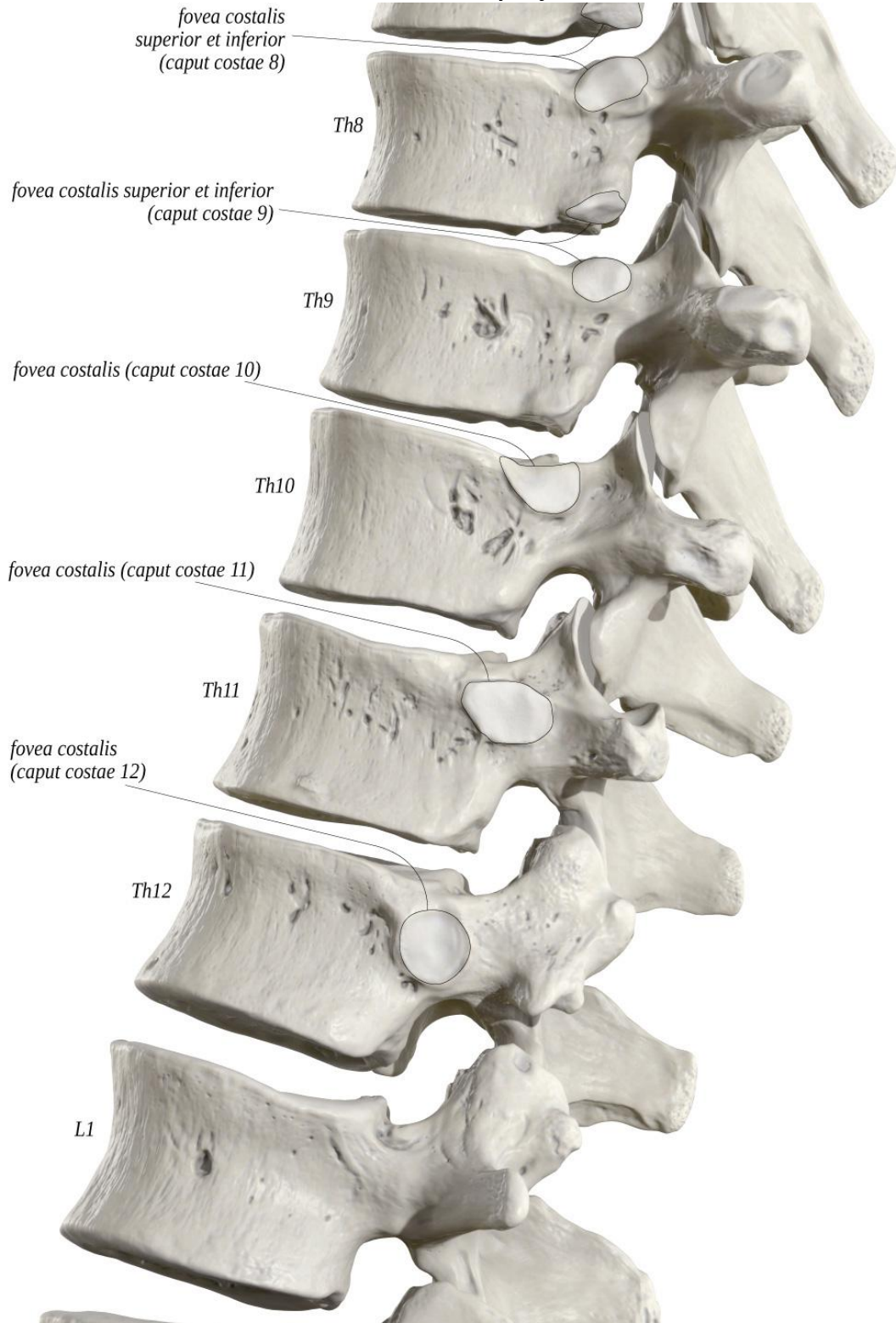

G'ulomov Iqboljon





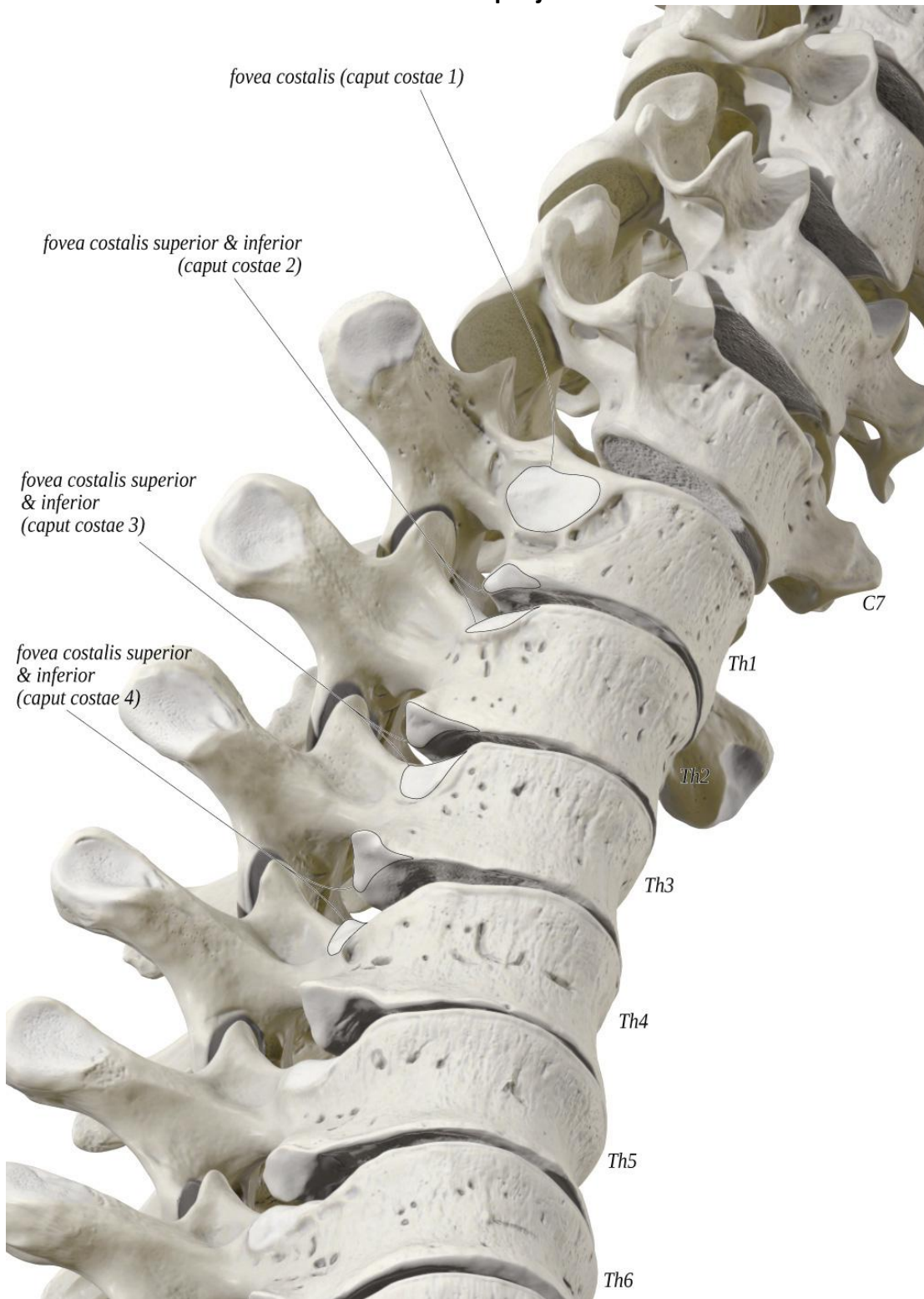

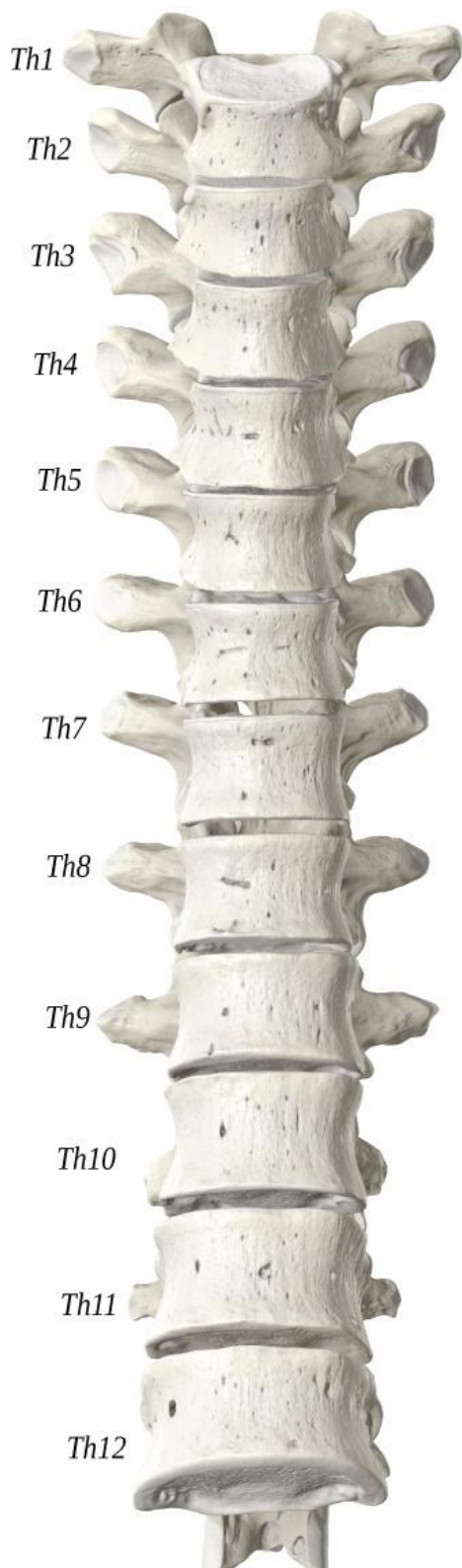

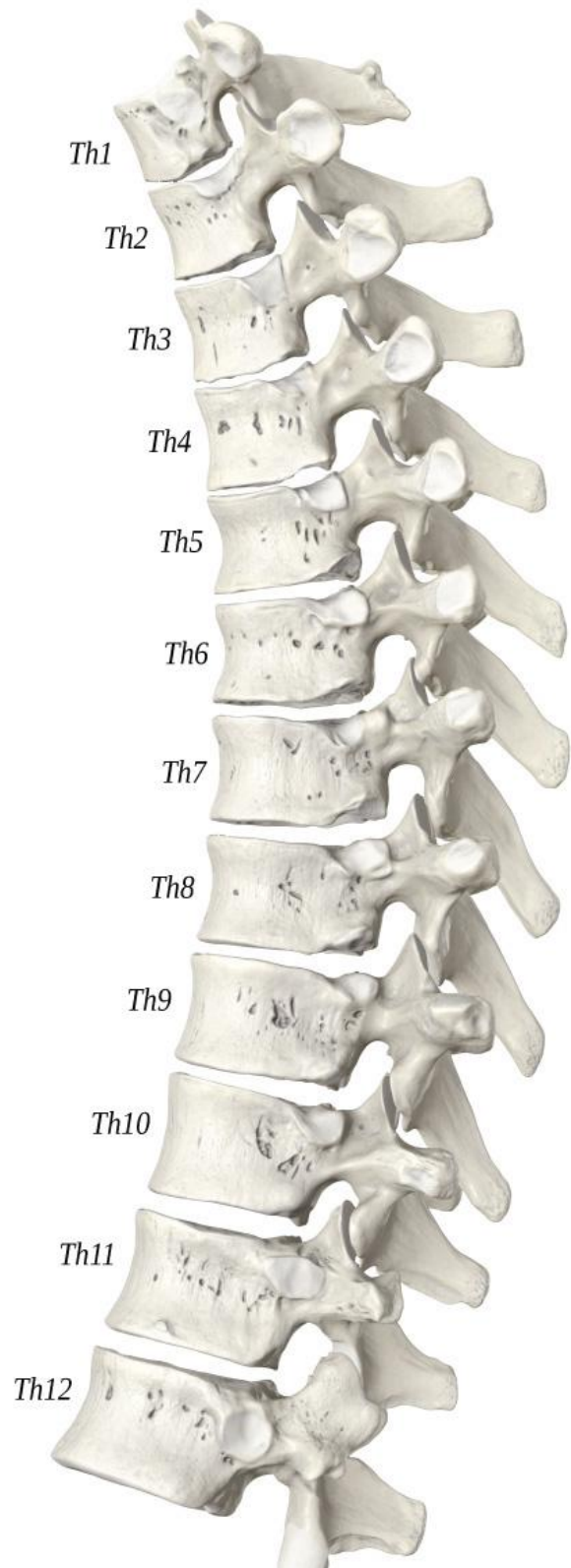

G'ulomov Iqboljon



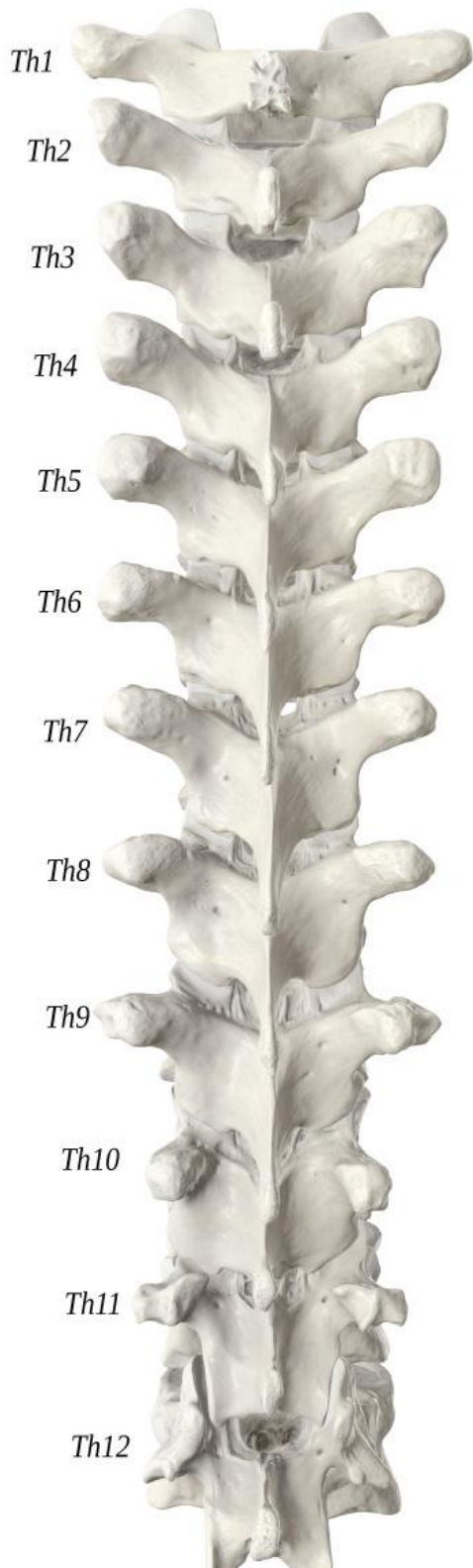

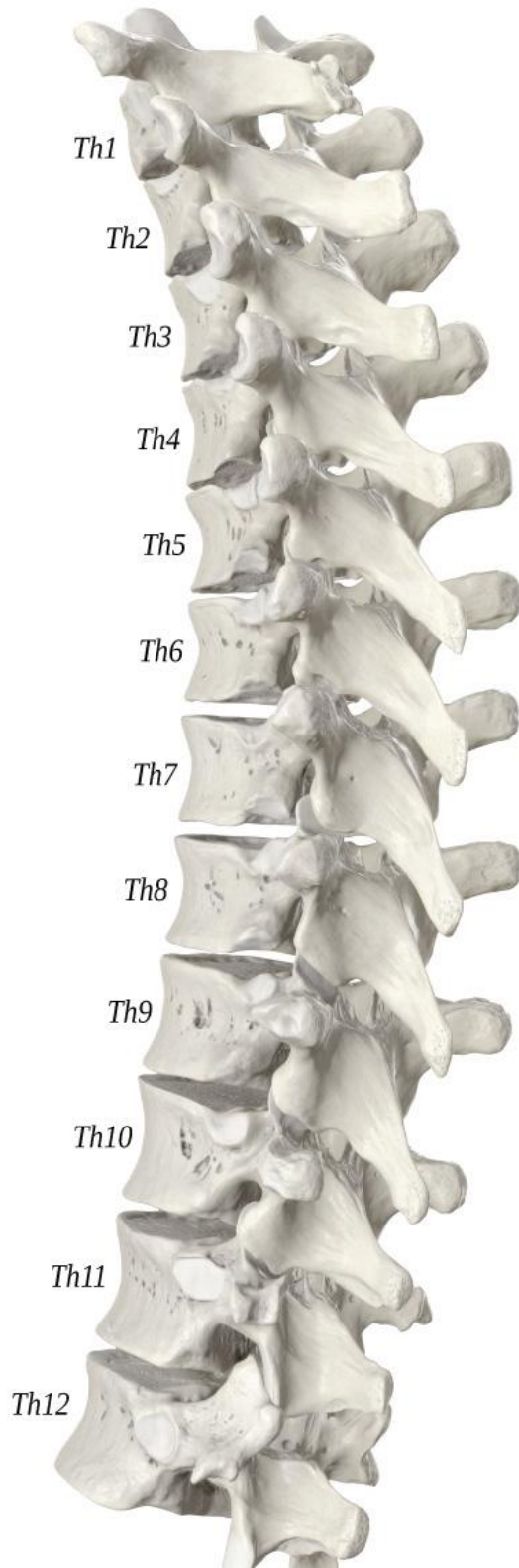

G'ulomov Iqboljon



BEL UMURTQALARINING TUZILISHI



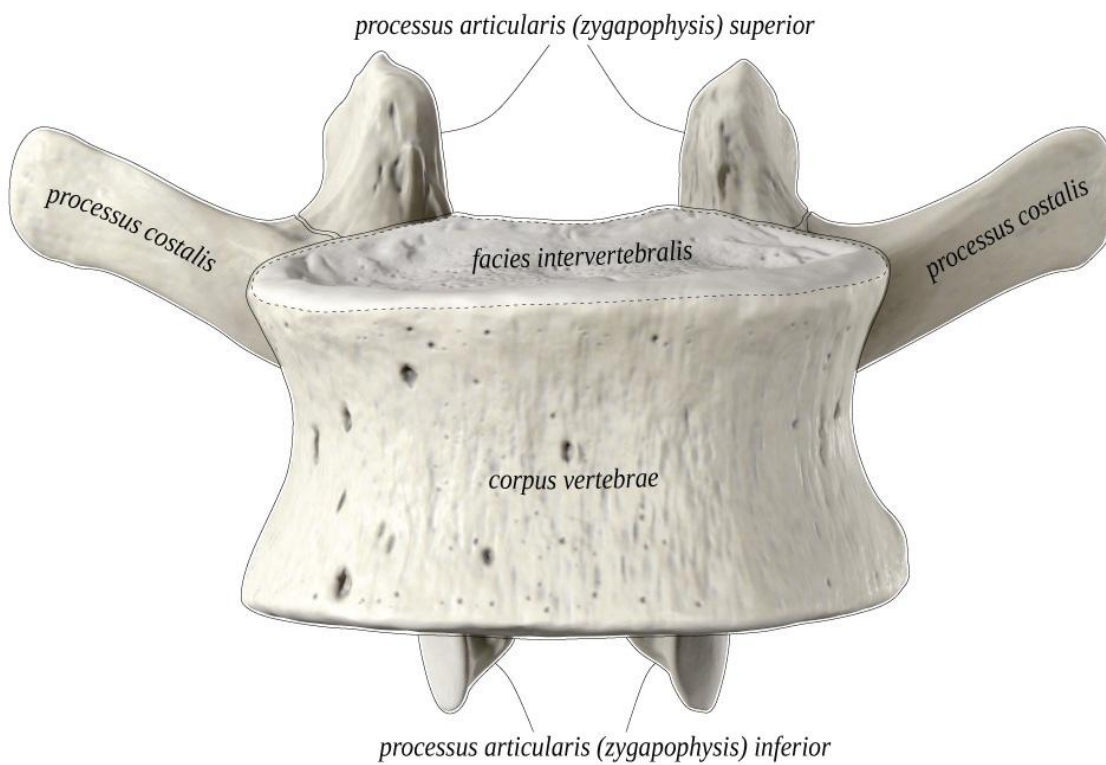

G'ulomov Iqboljon



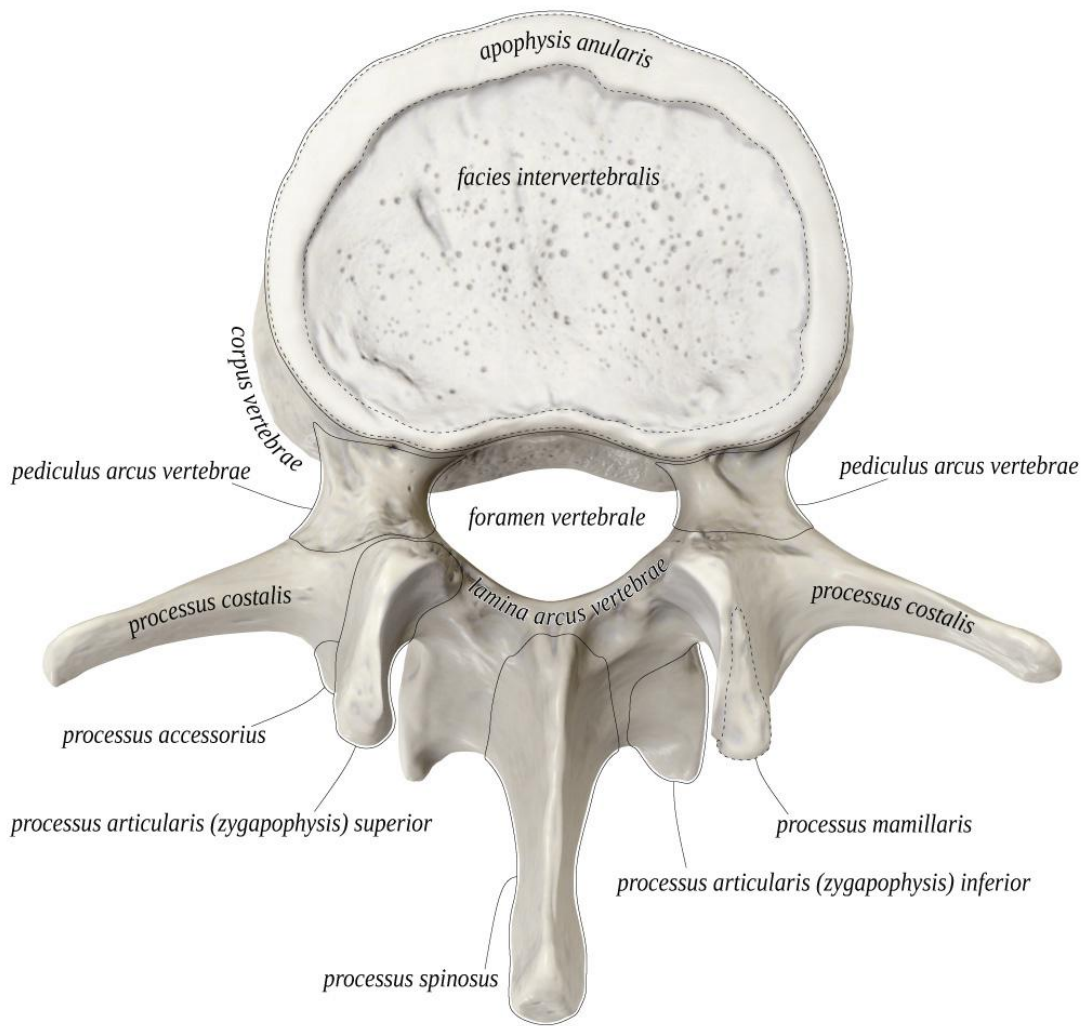

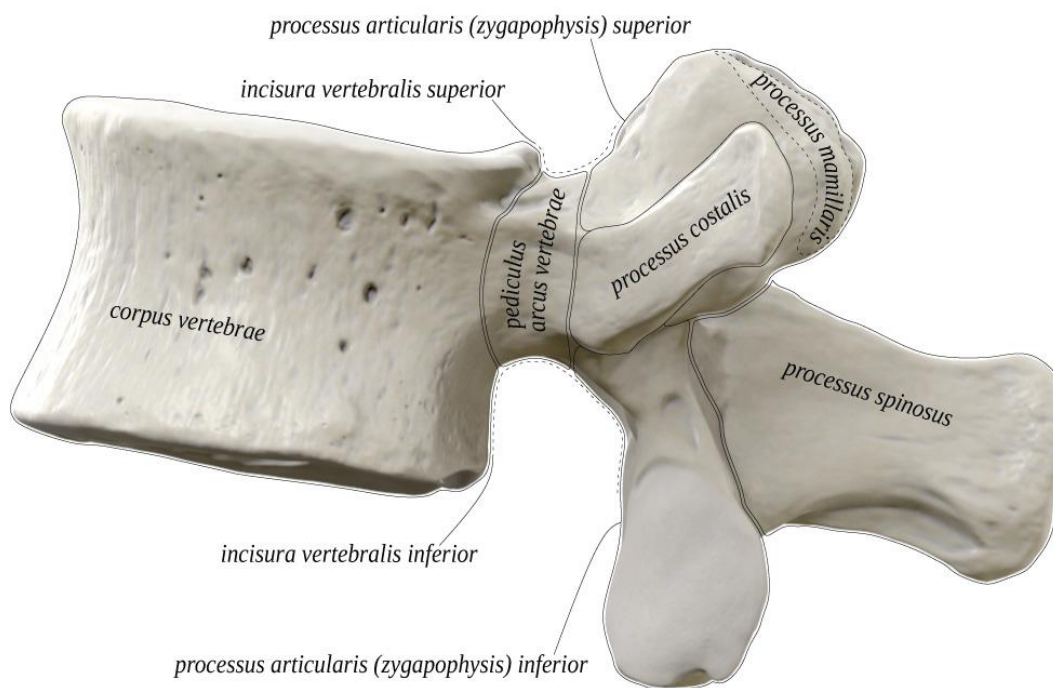

G'ulomov Iqboljon



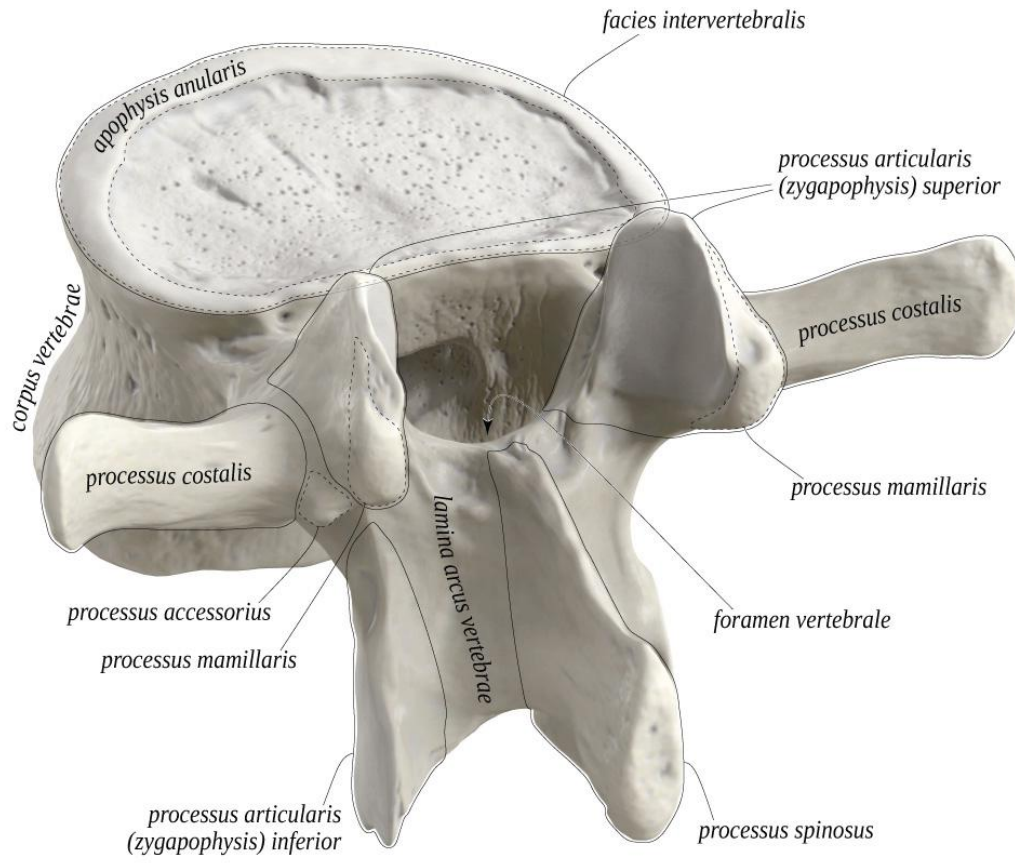

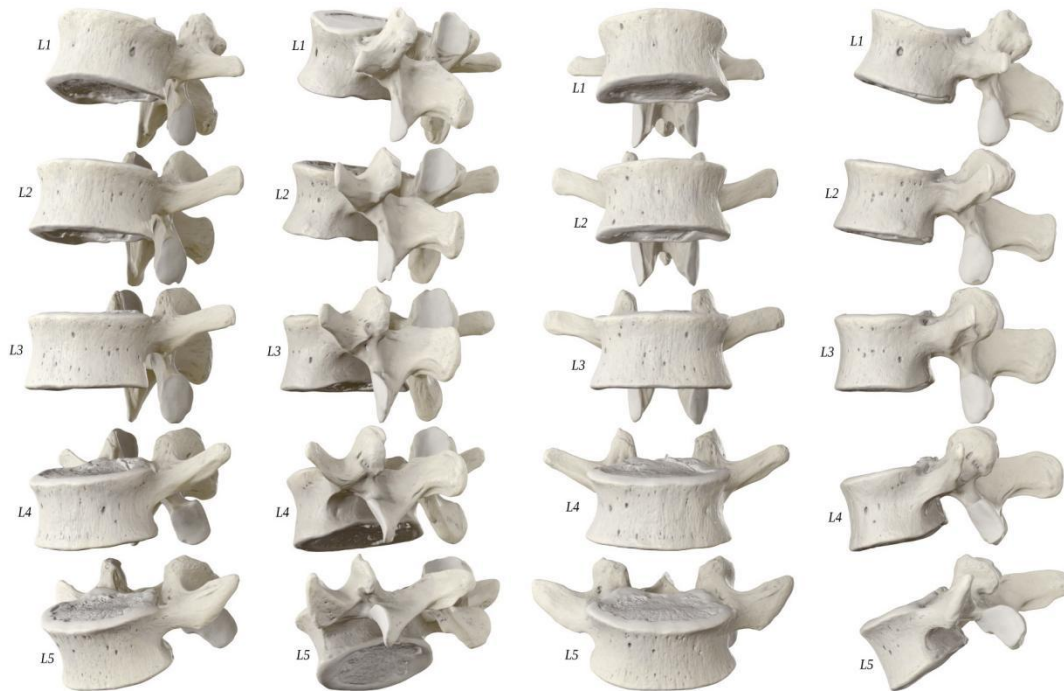

G'ulomov Iqboljon



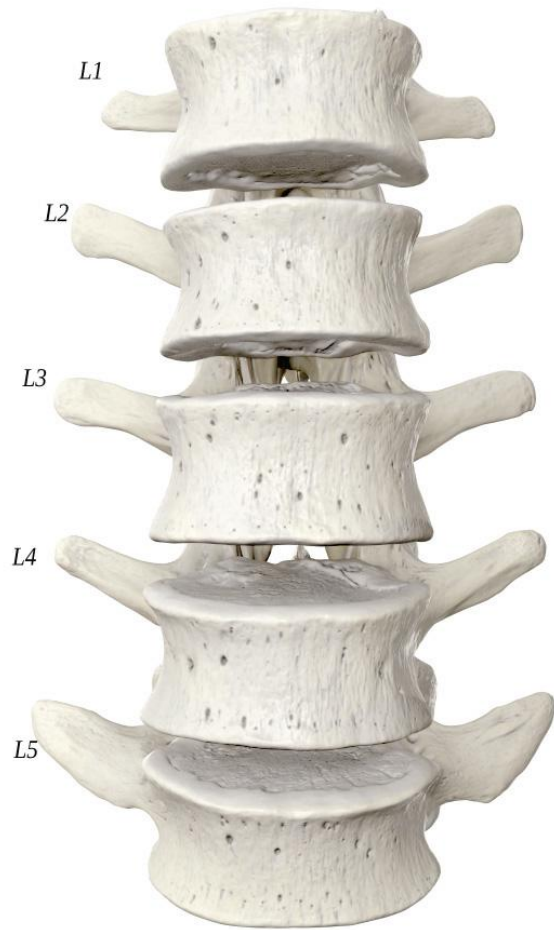

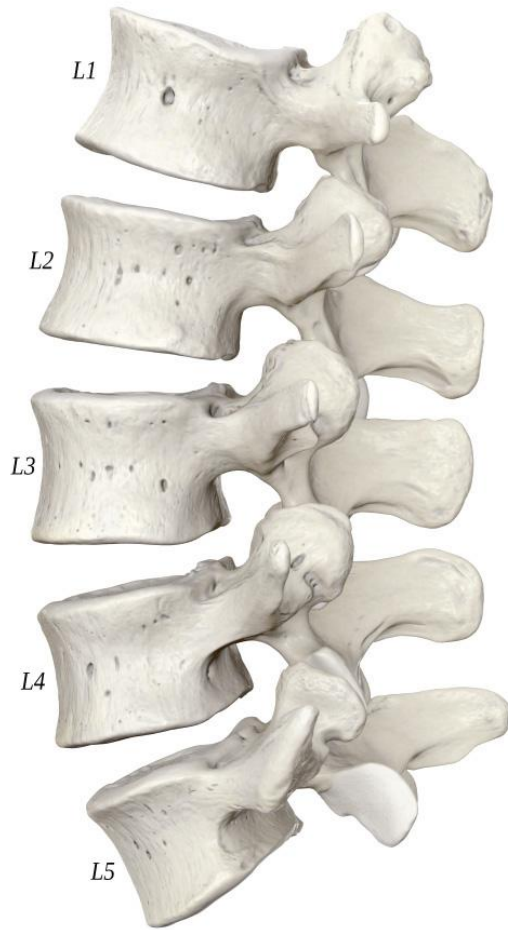

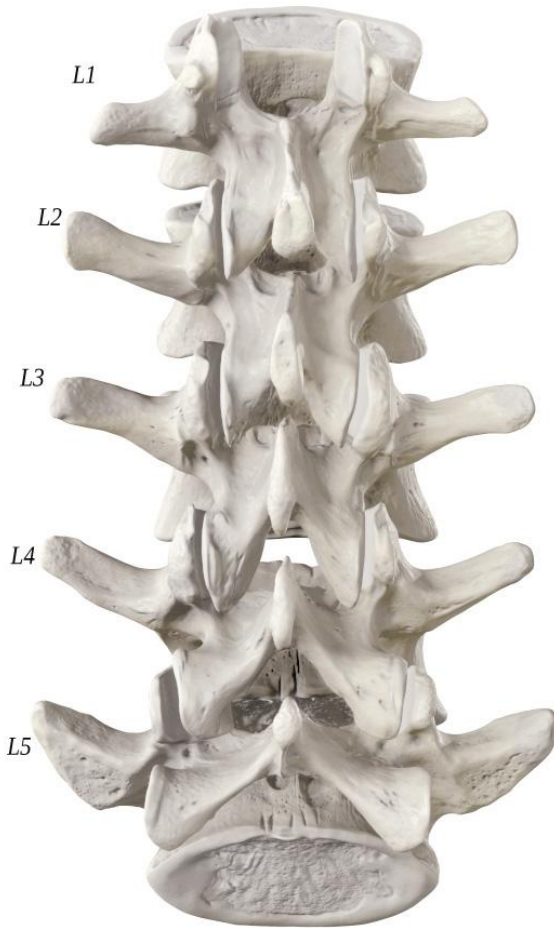

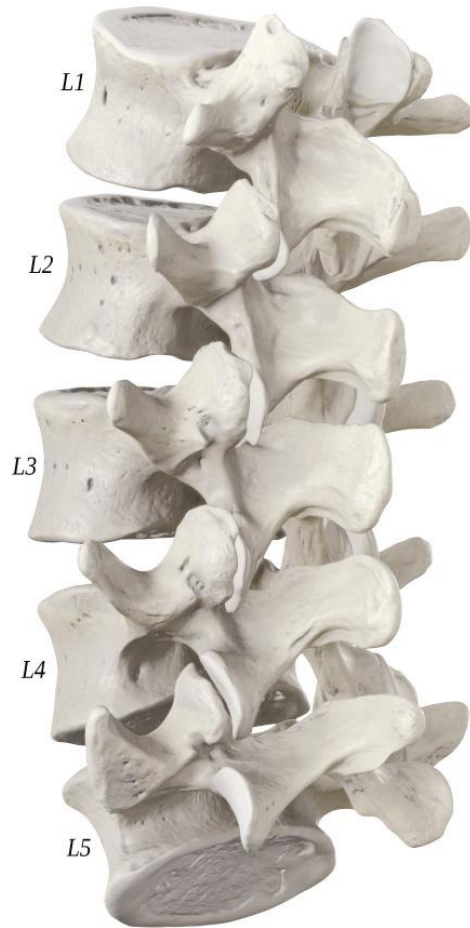

DUMG'AZA UMURTQALARINING TUZILISHI



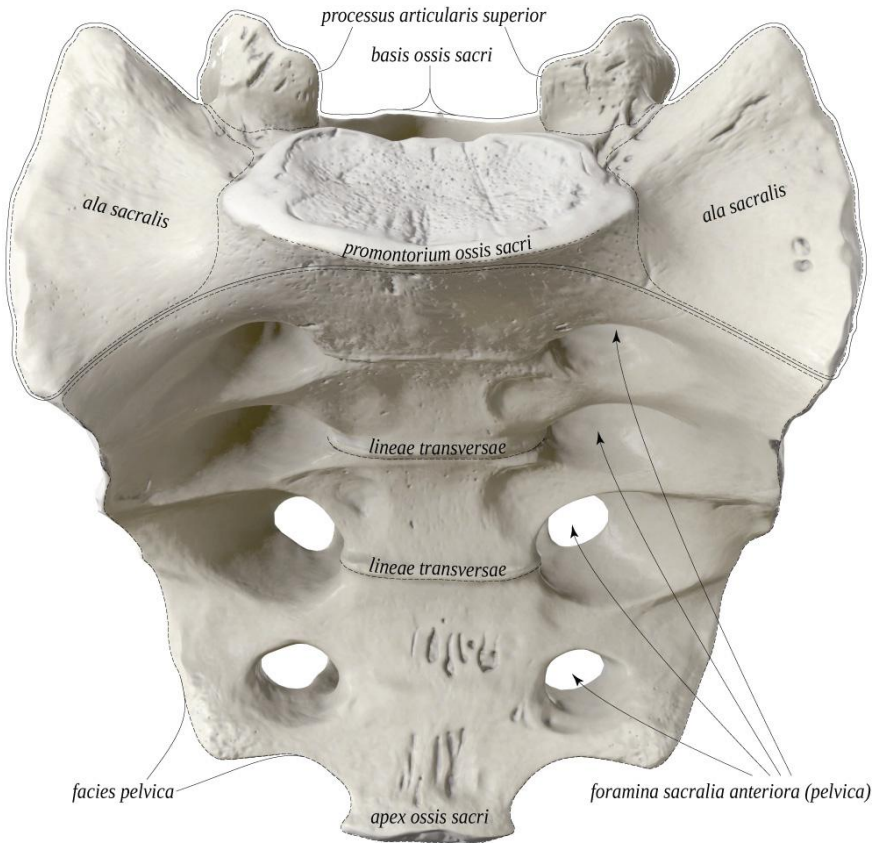

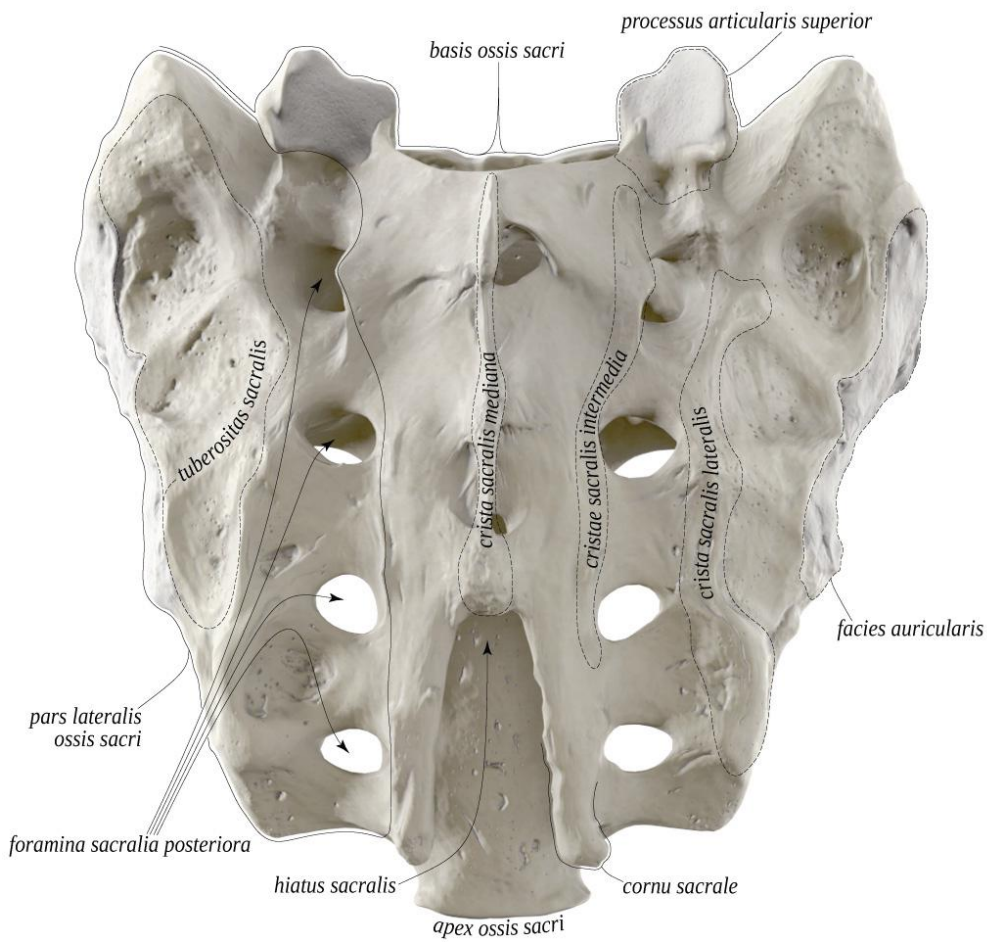

G'ulomov Iqboljon



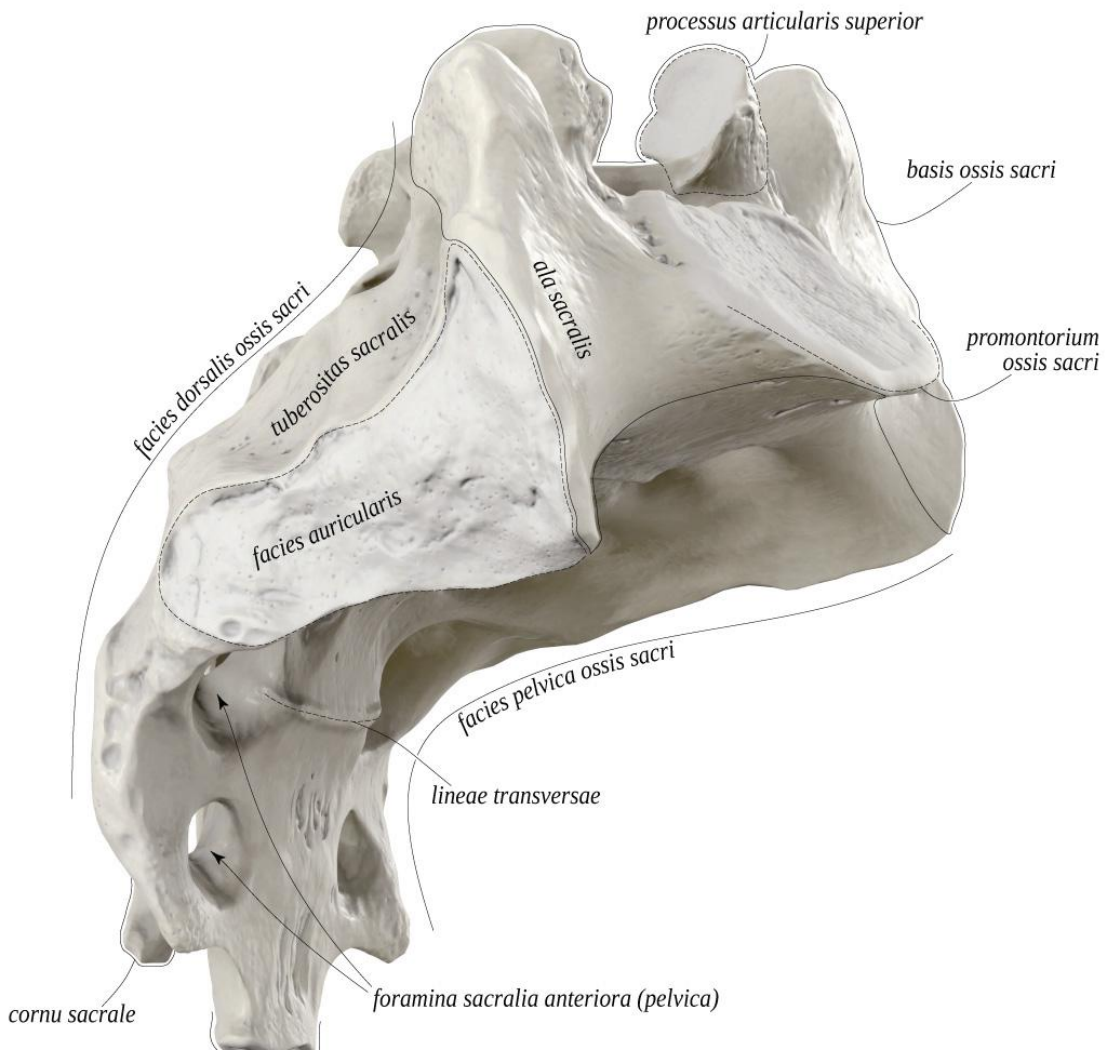

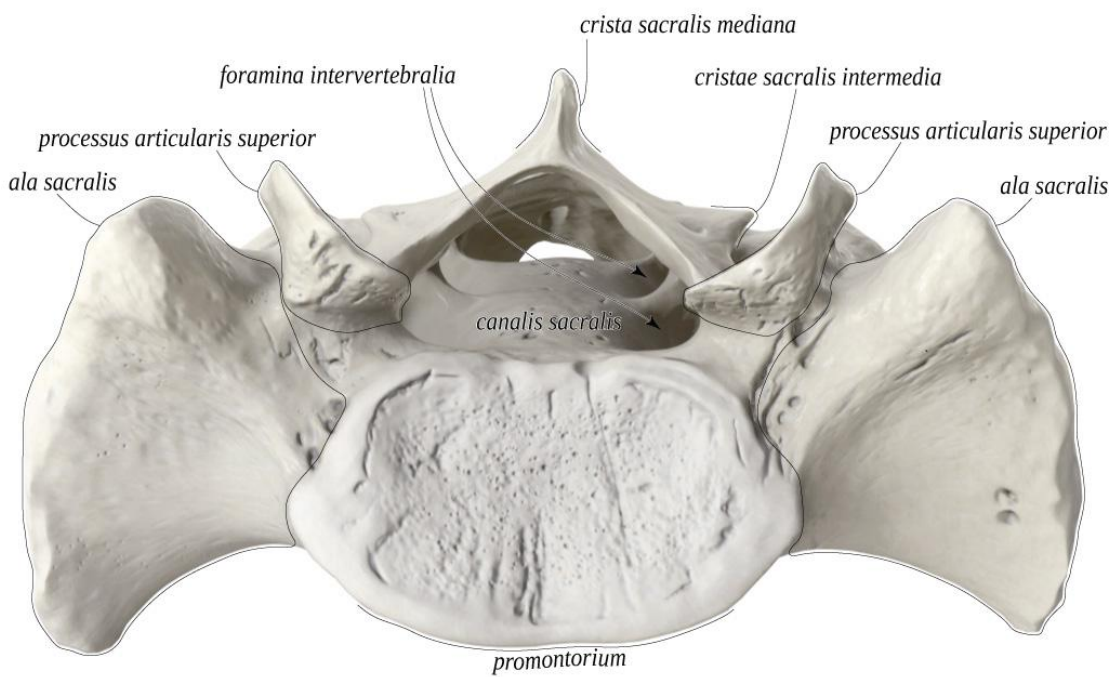

G'ulomov Iqboljon
DUM UMURTQALARINING TUZILISHI



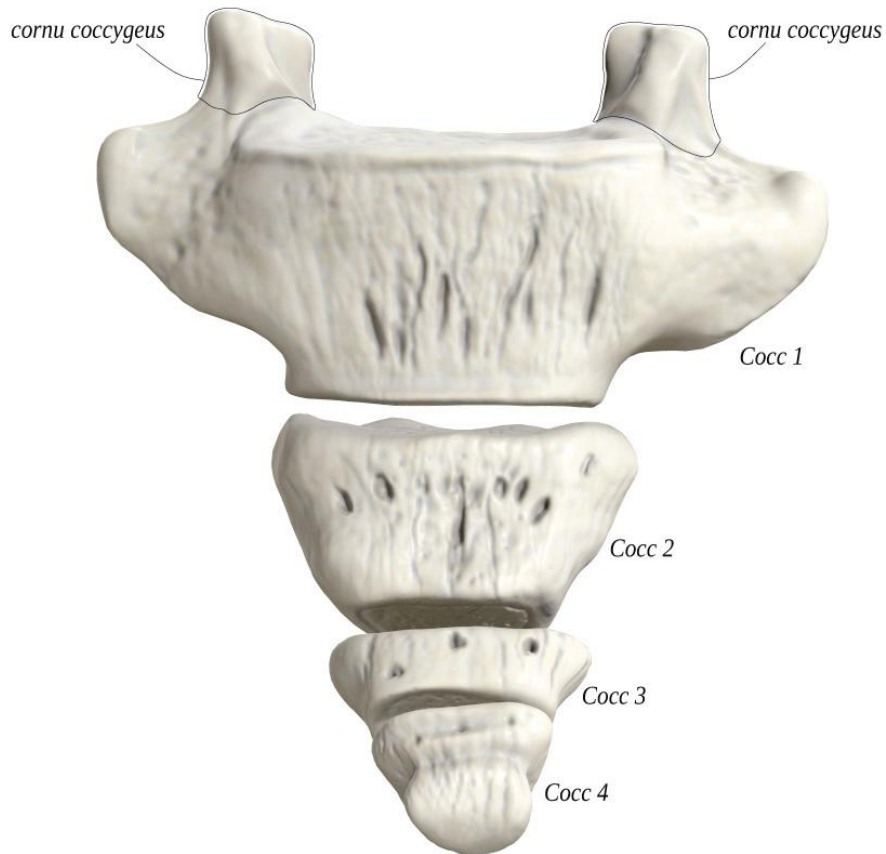

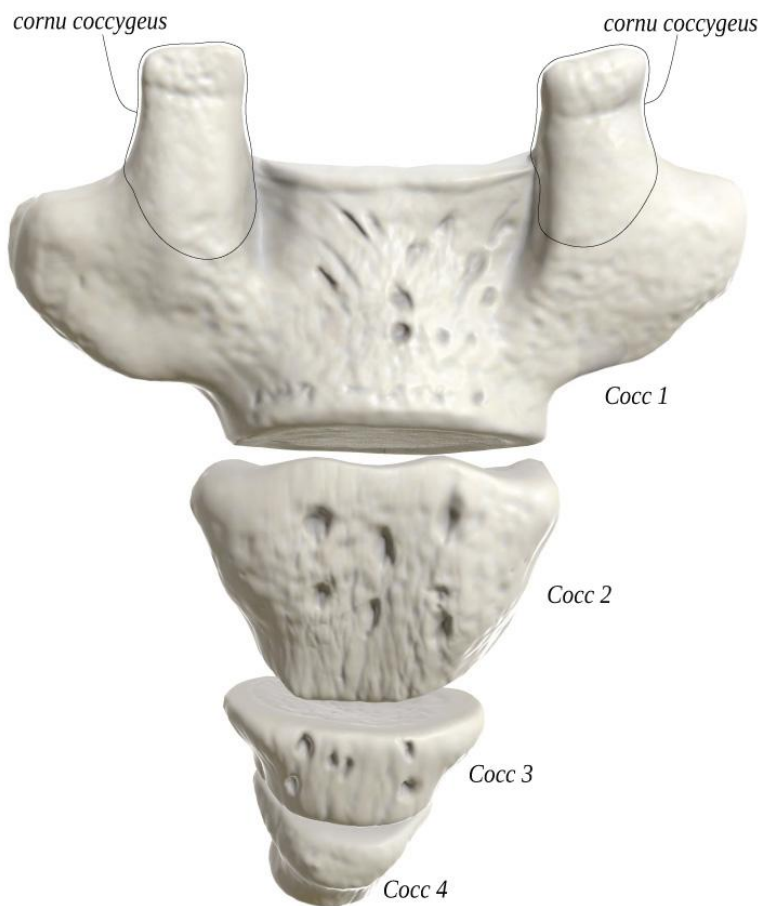

G'ulomov Iqboljon

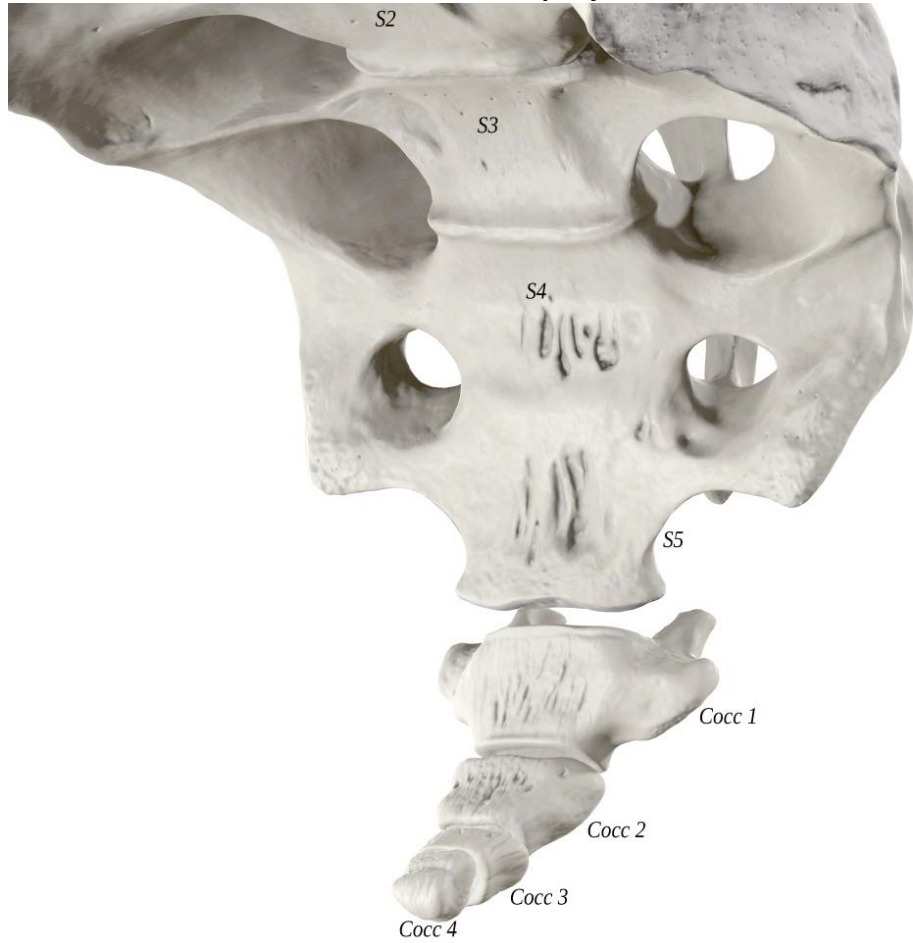

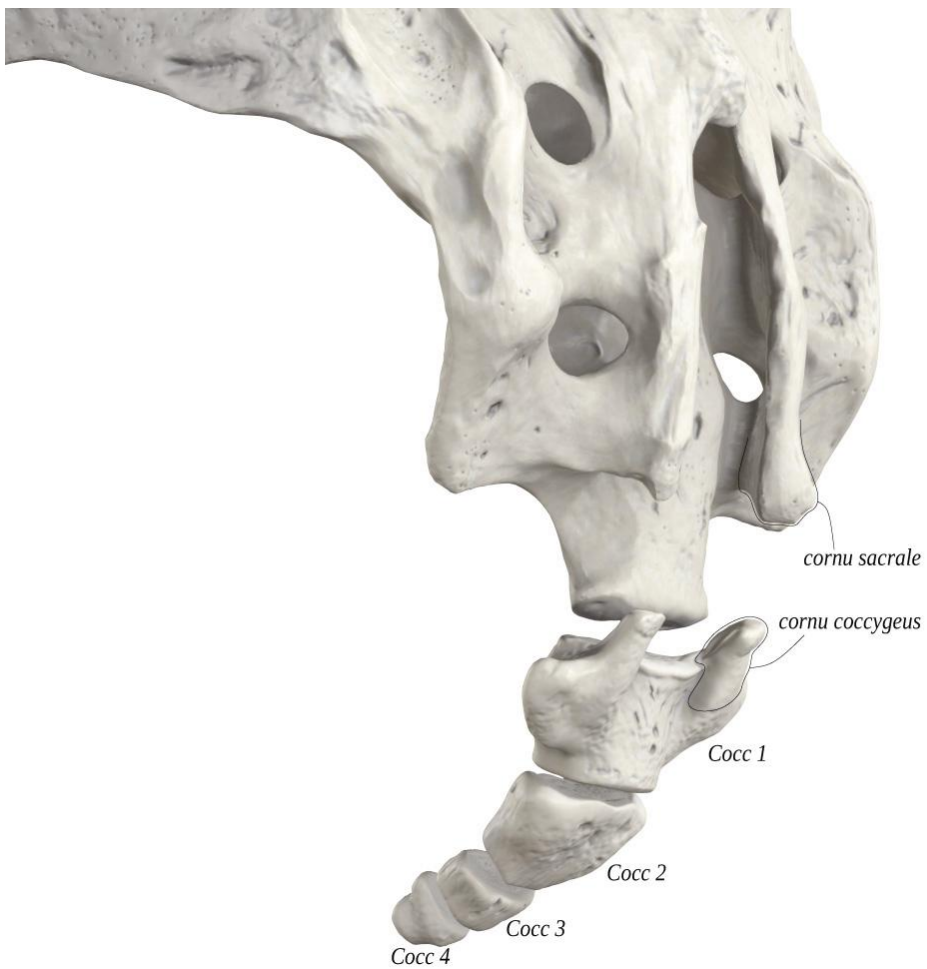

G'ulomov Iqboljon

**II BOB KO'KRAK QAFASI
TO'SH SUYAGINING TUZILISHI**



G'ulomov Iqboljon

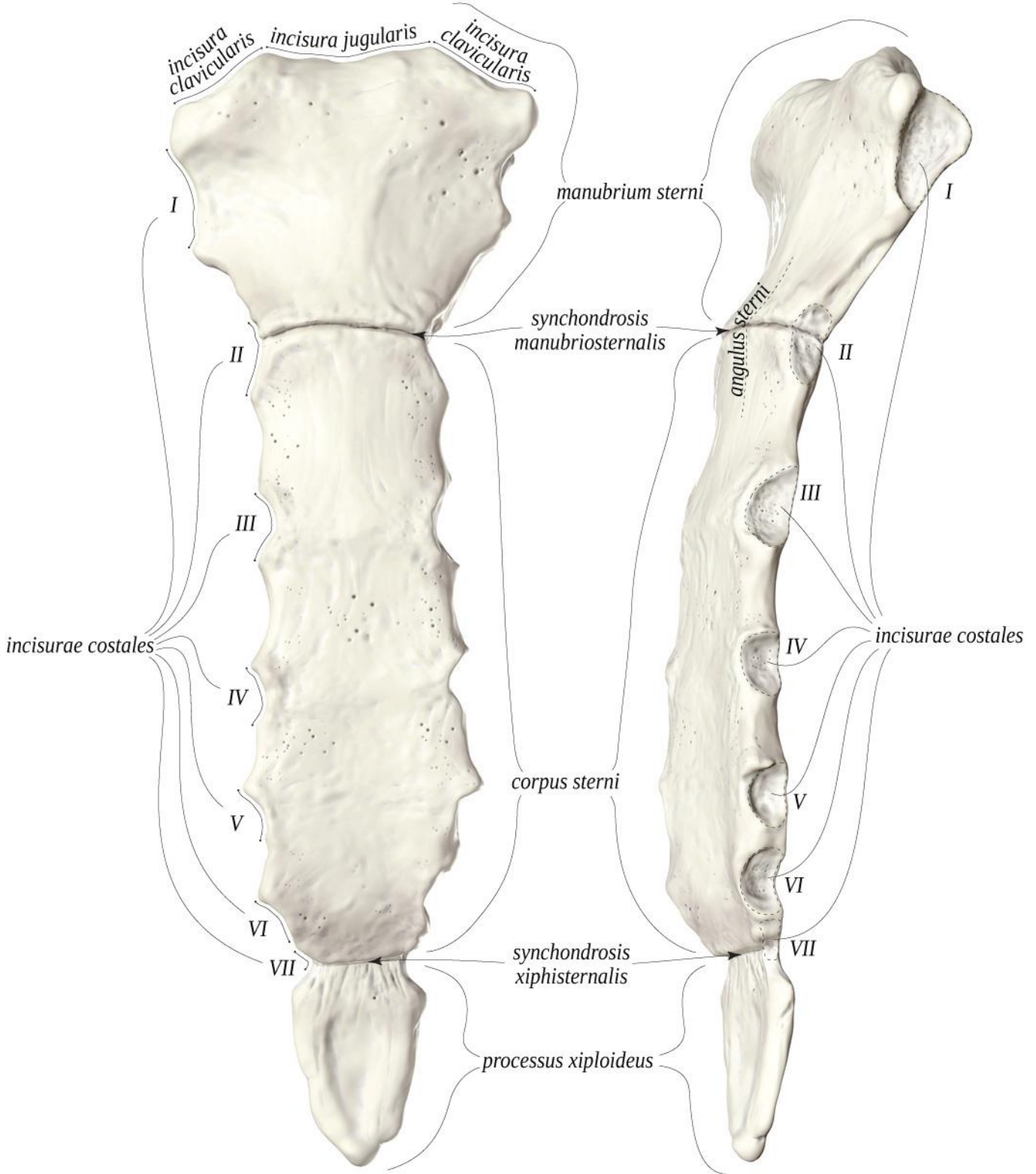

G'ulomov Iqboljon
QOVURG'ALARNING TUZILISHI

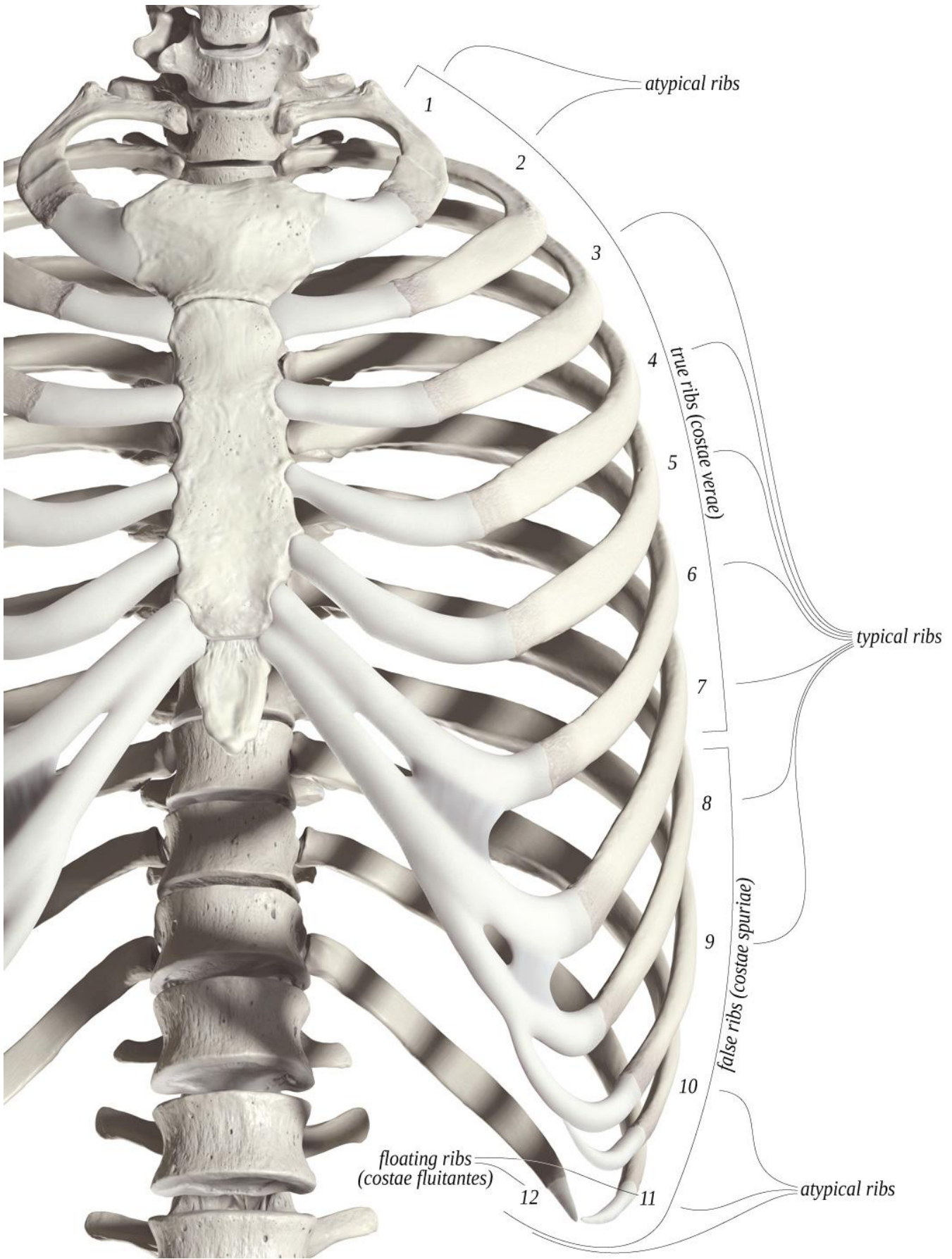

G'ulomov Iqboljon

tuberculum costae

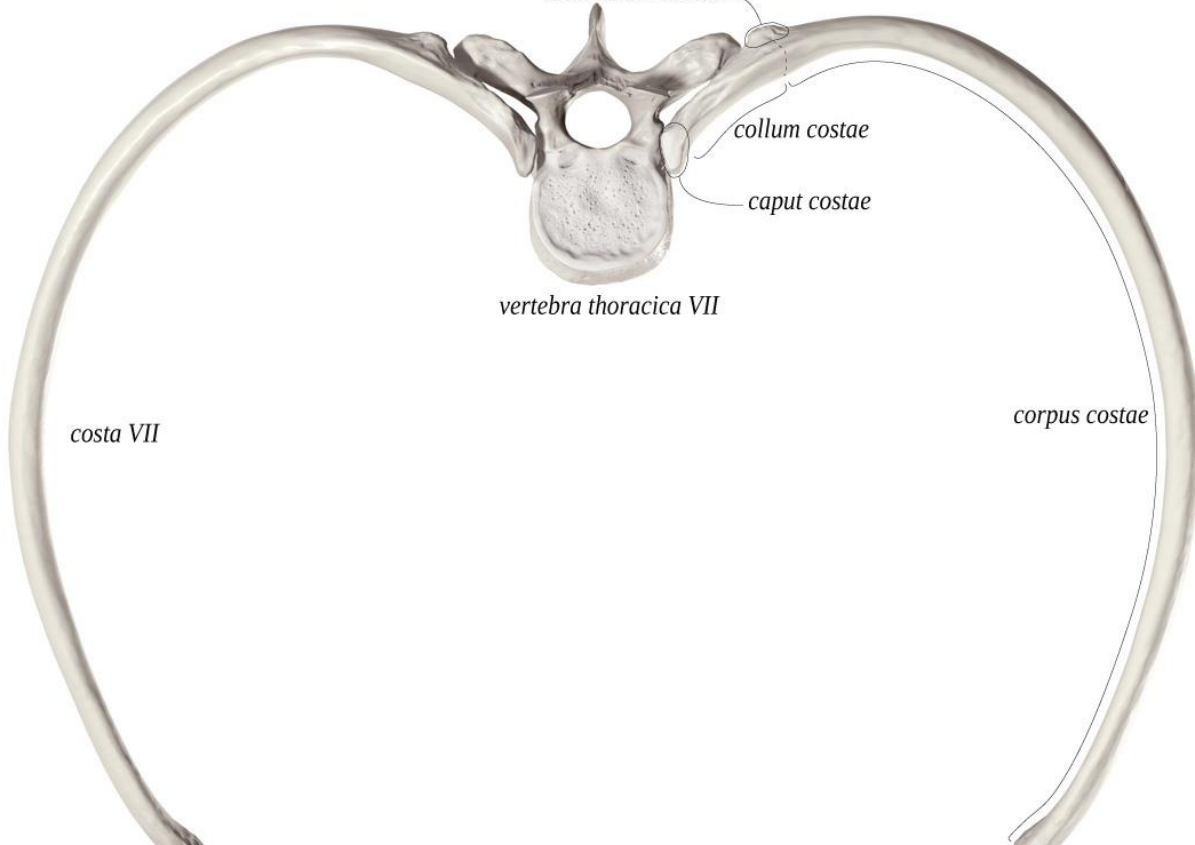

vertebra thoracica IV



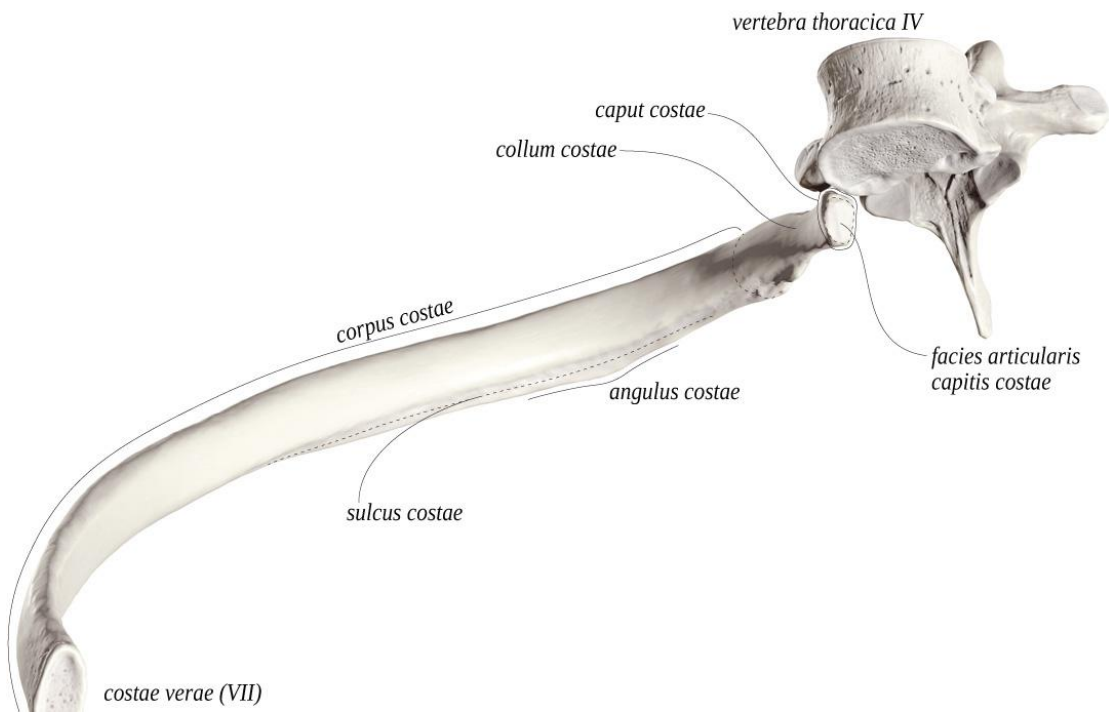

G'ulomov Iqboljon



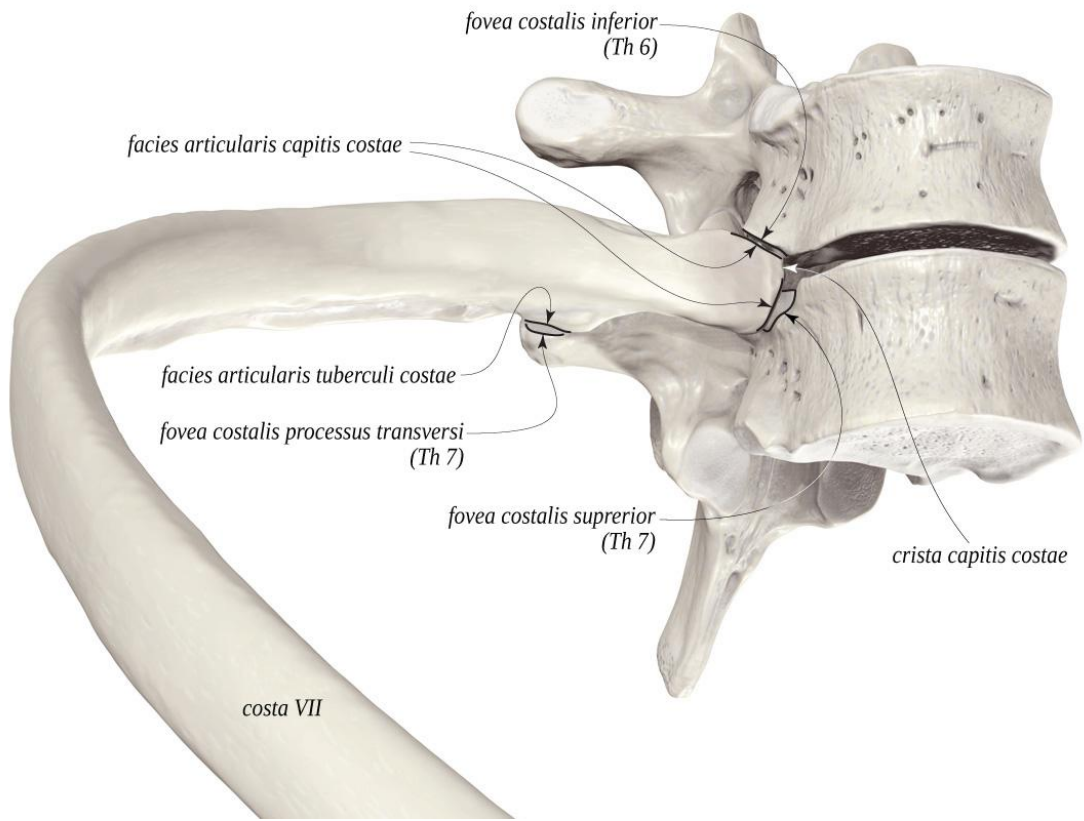

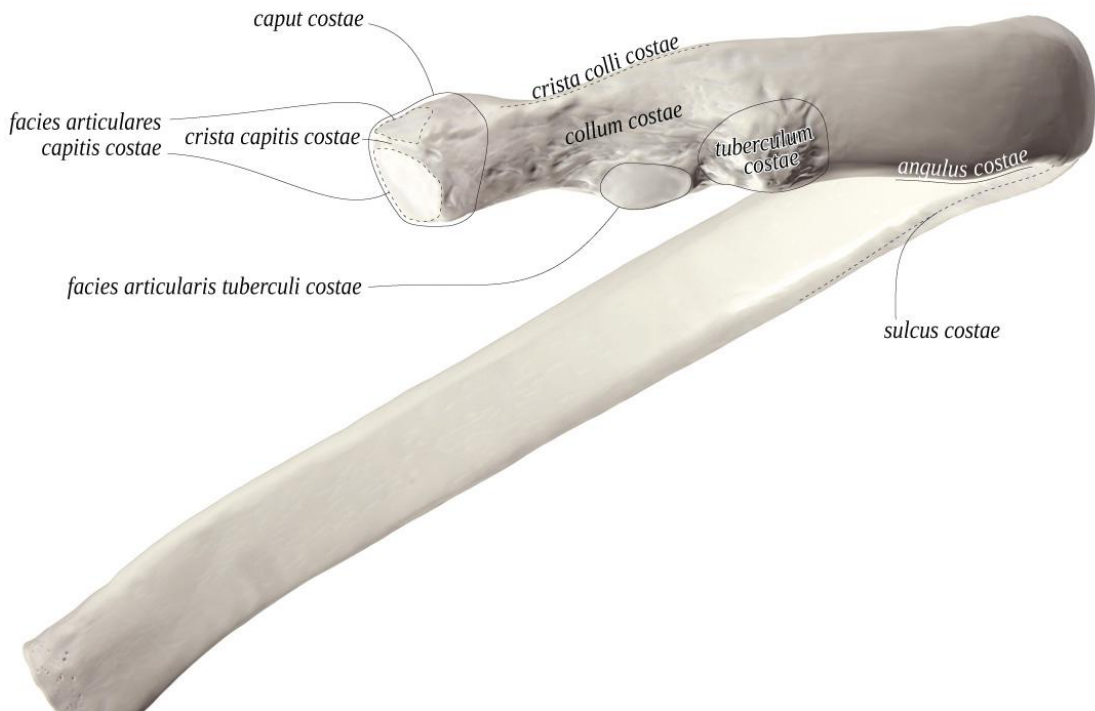

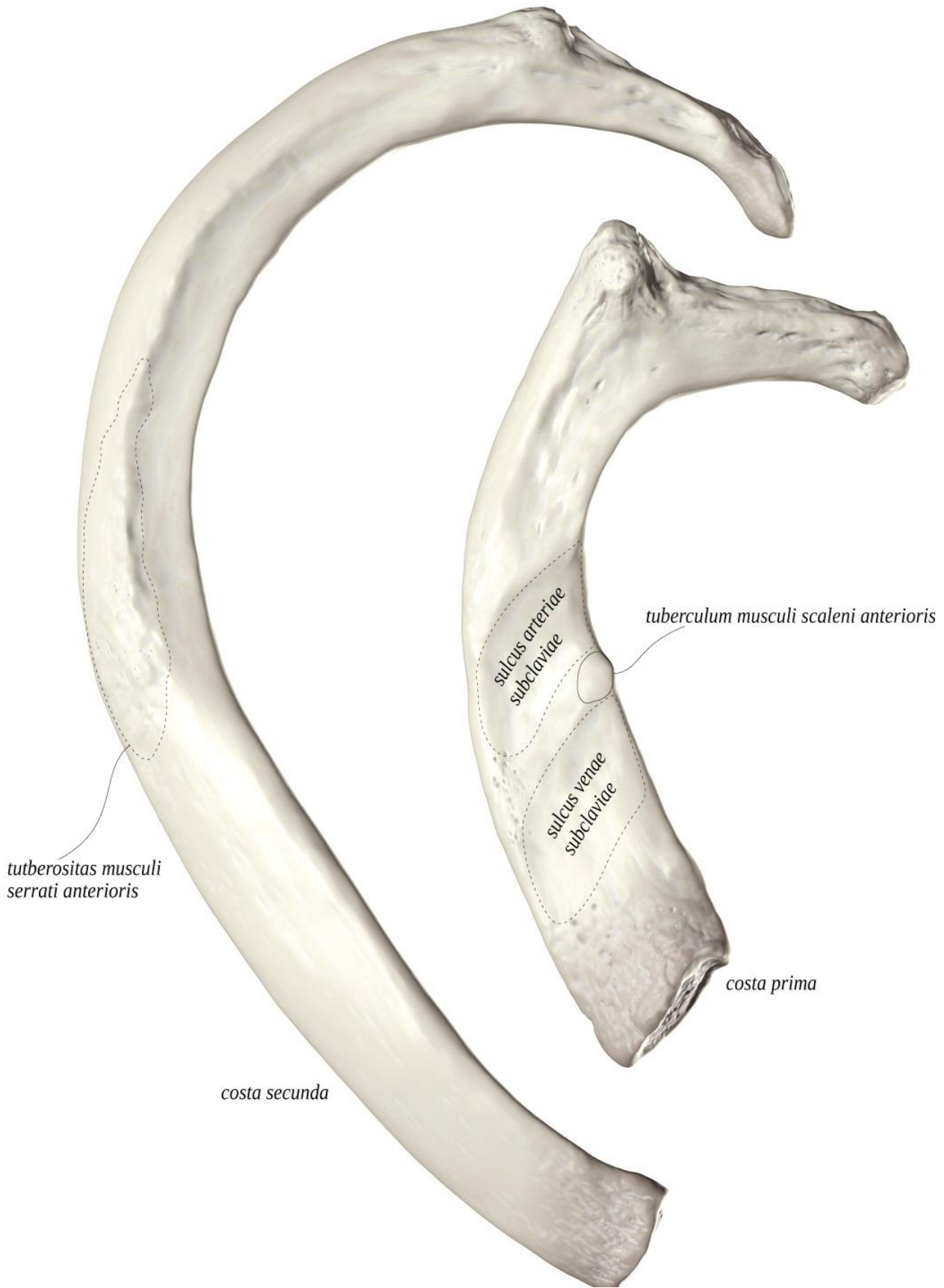

G'ulomov Iqboljon



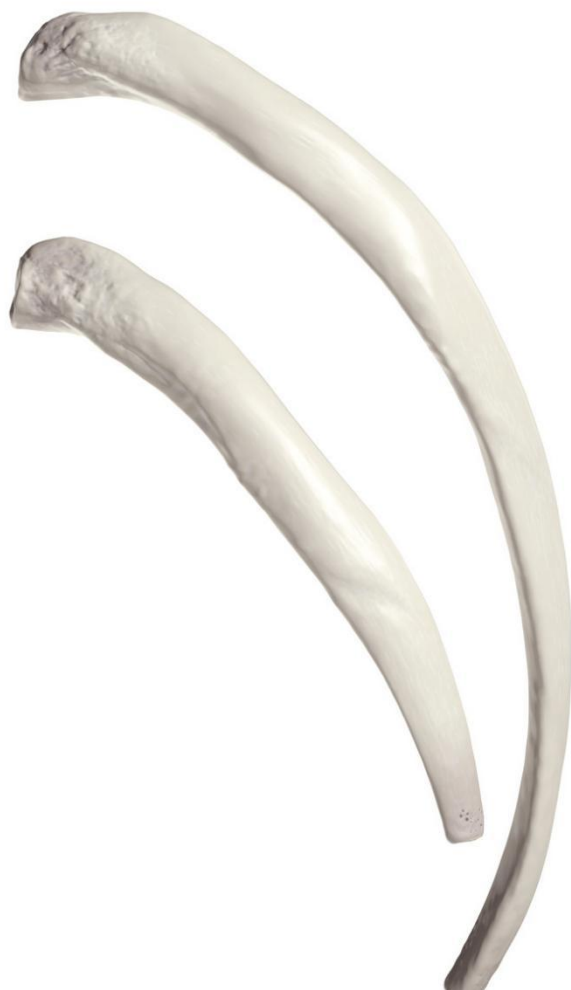

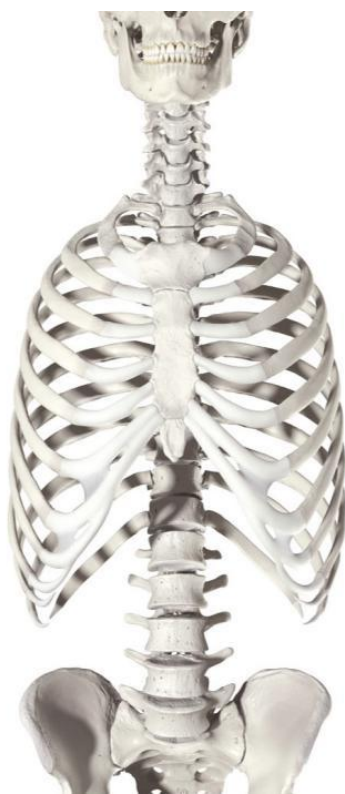

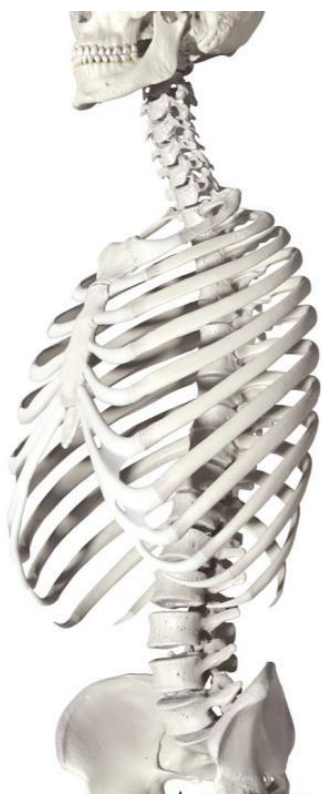

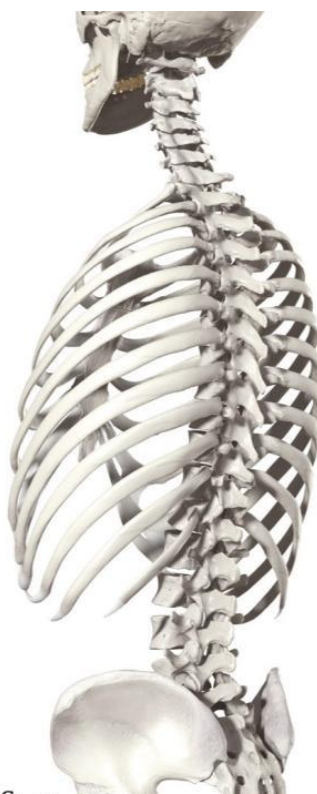

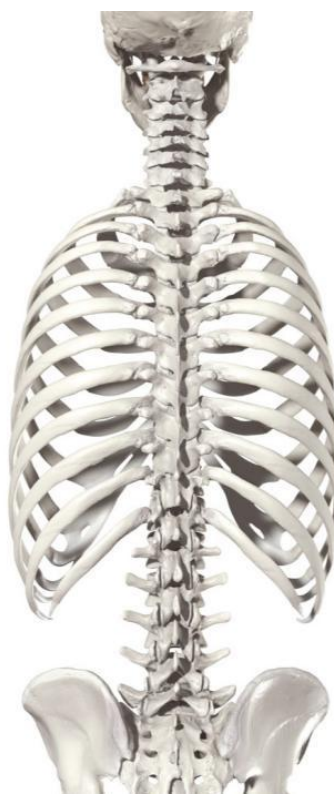

G'ulomov Iqboljon

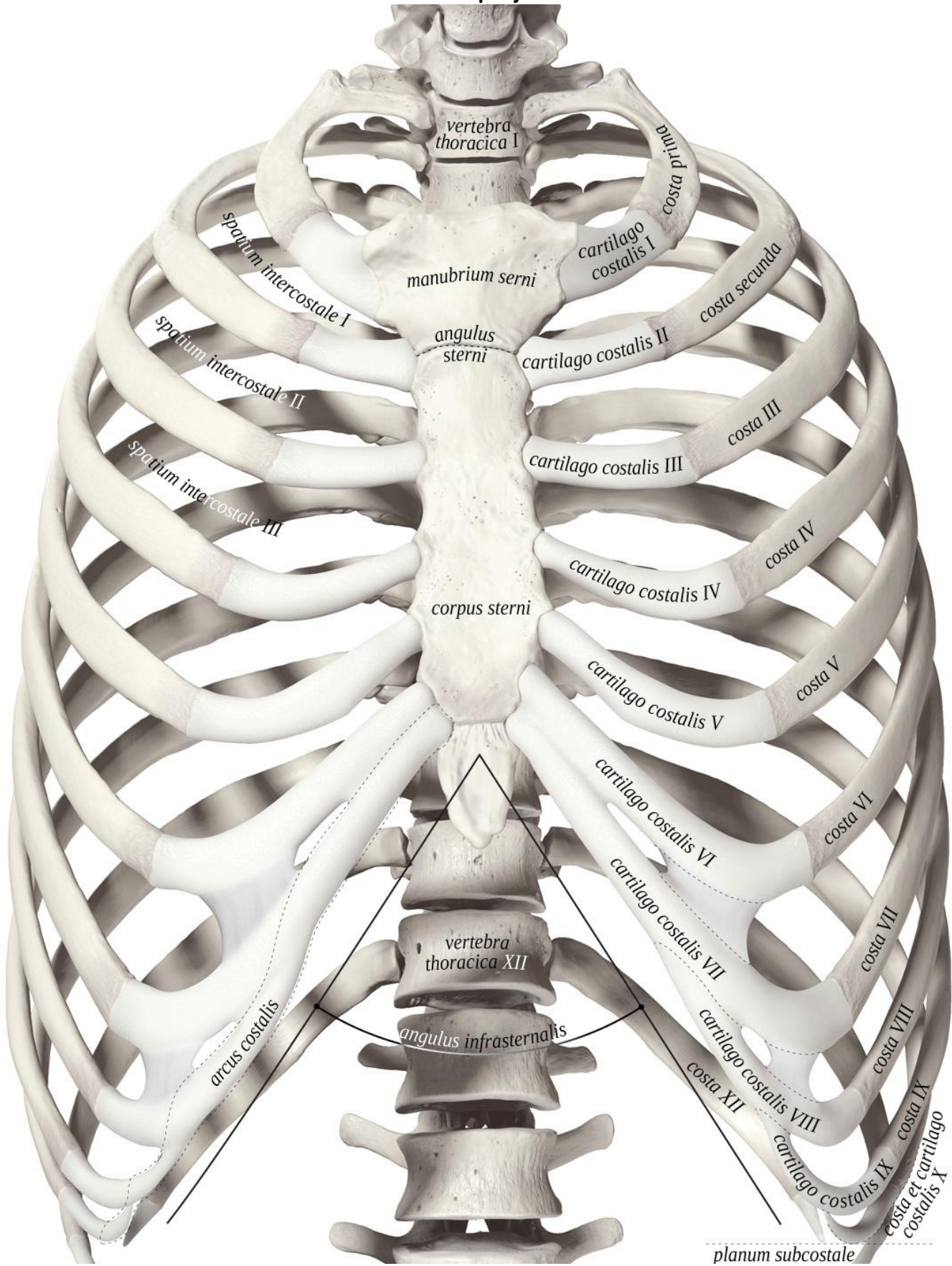

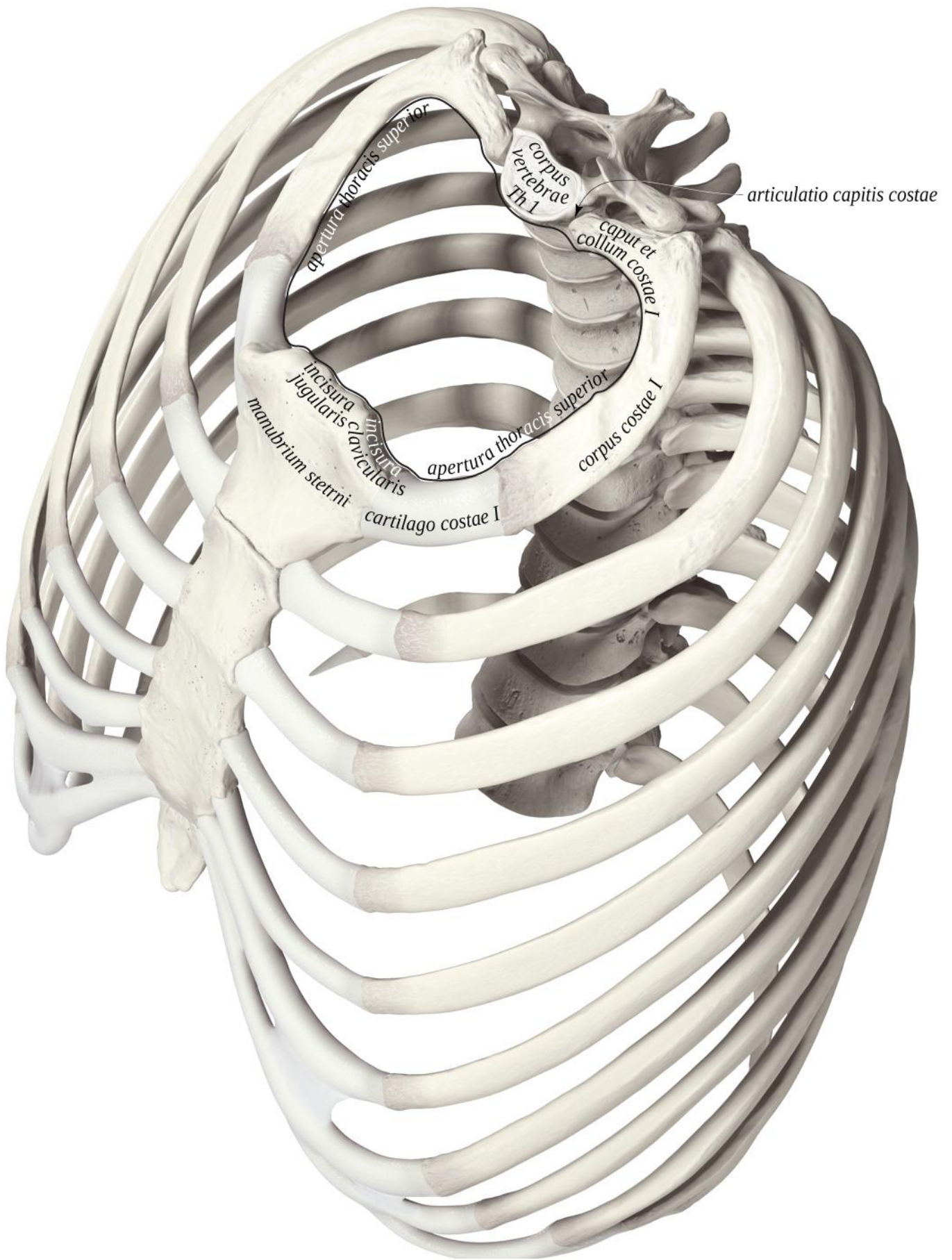

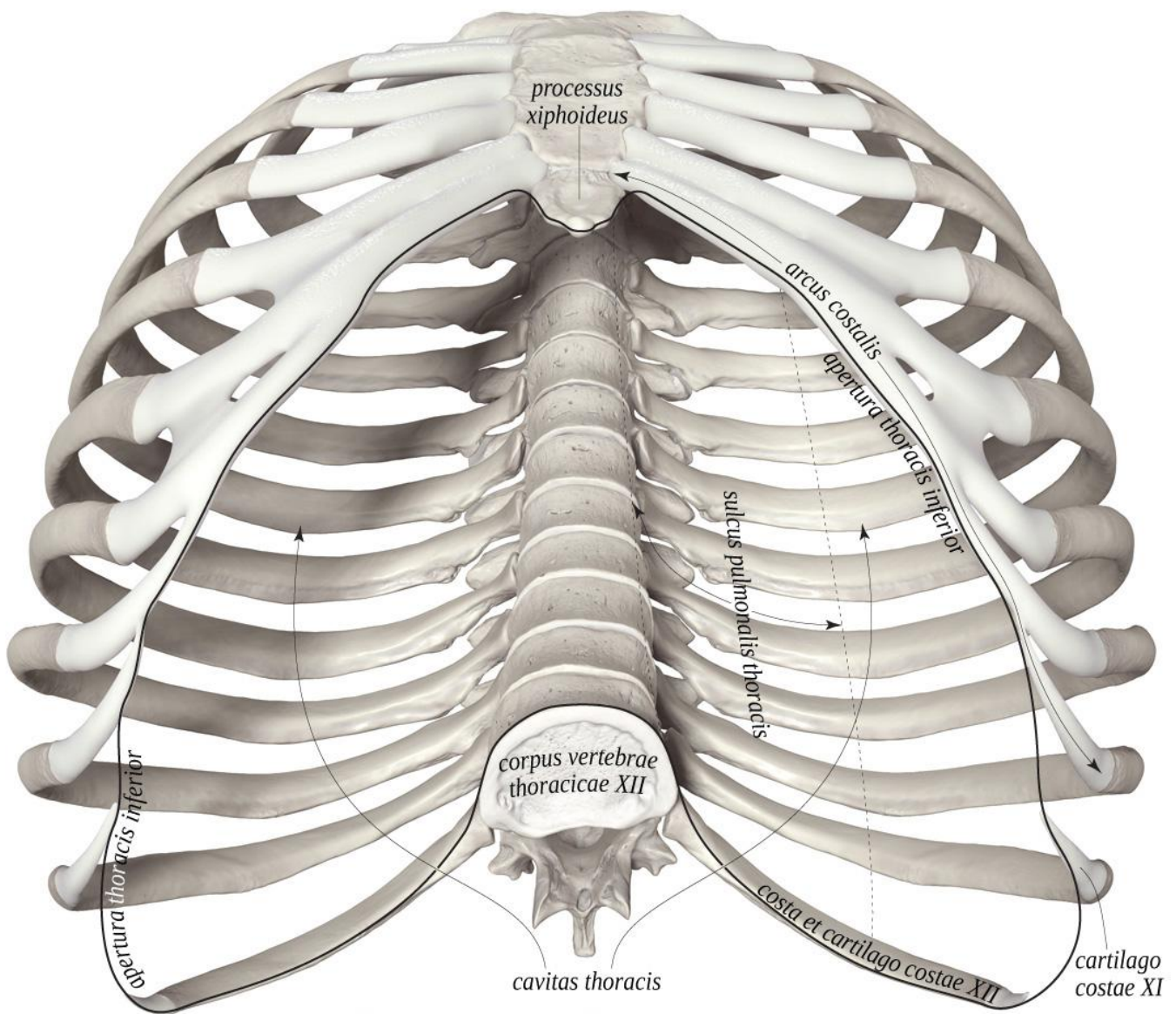

G'ulomov Iqboljon



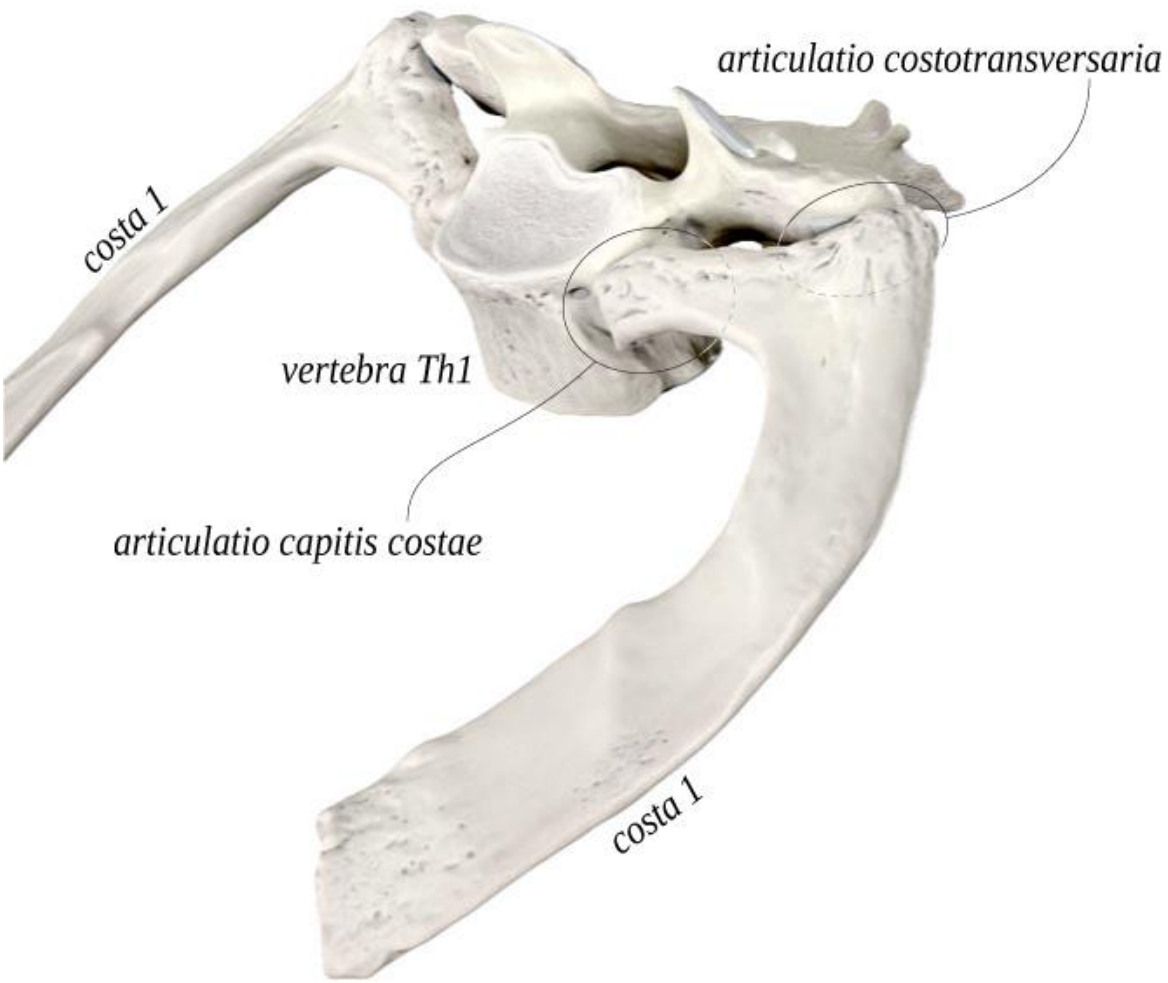

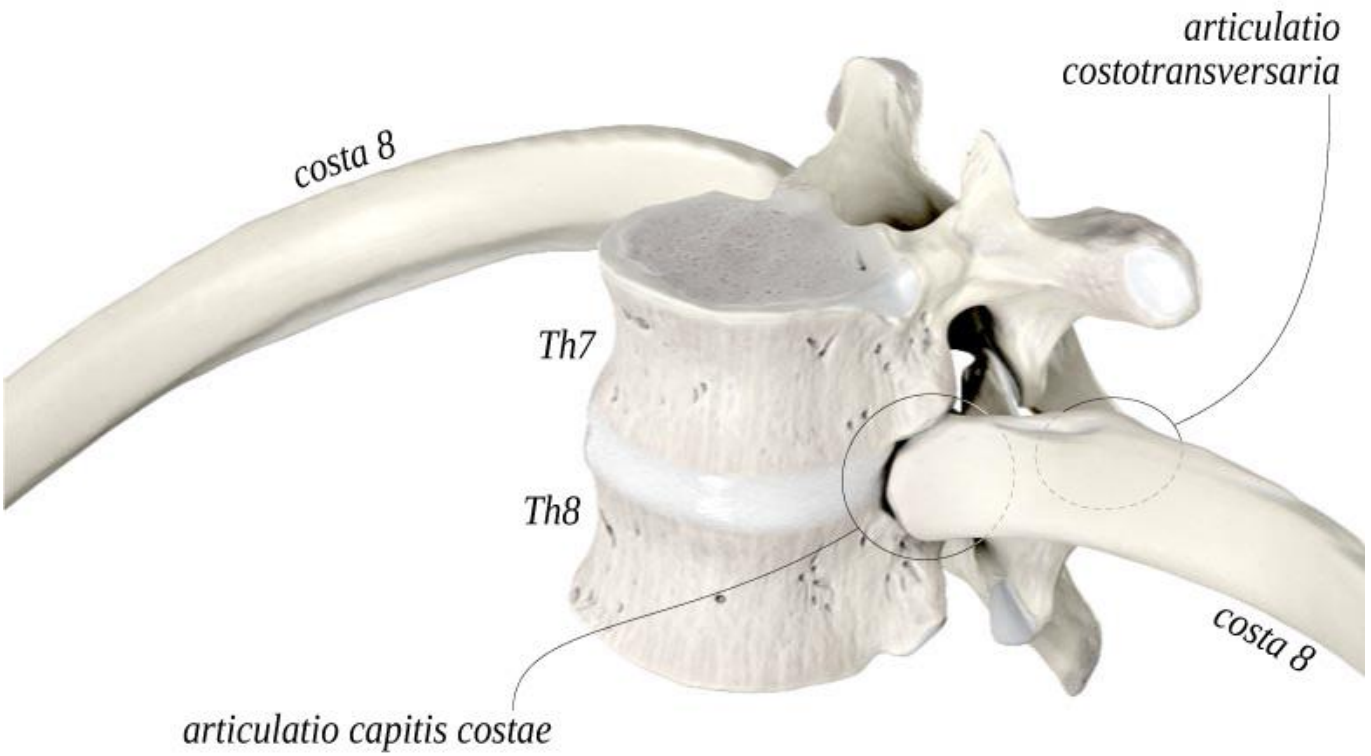

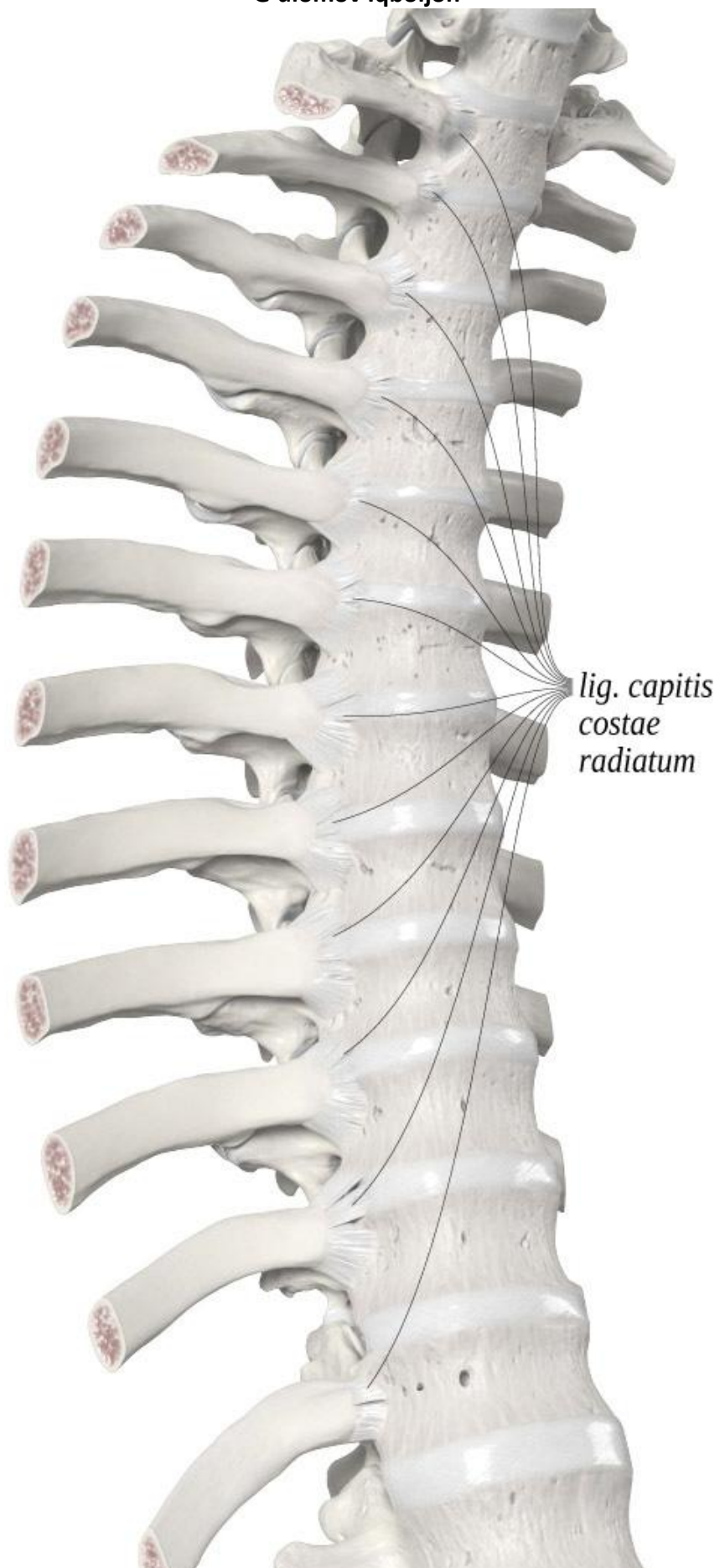

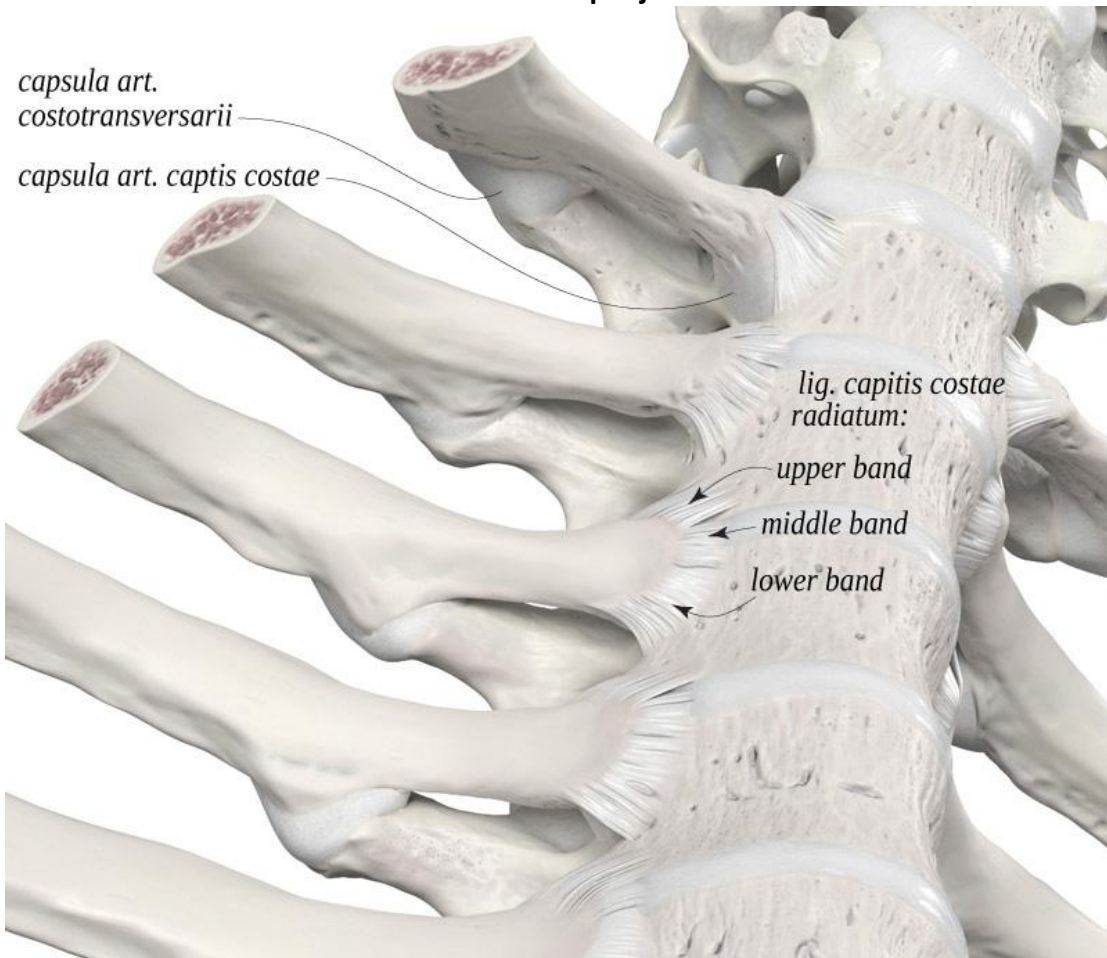

*lig. costotransversarium
laterale*



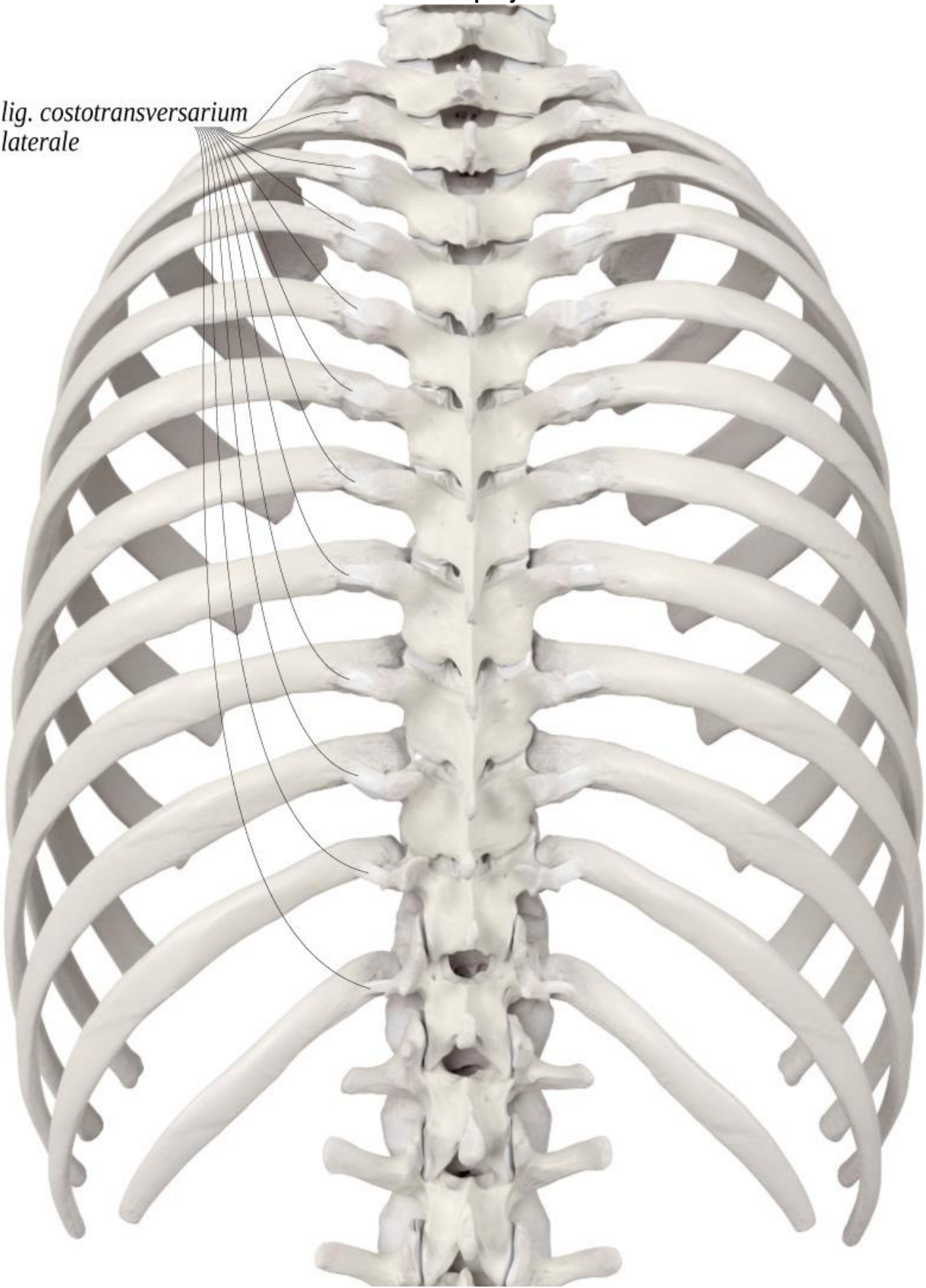

G'ulomov Iqboljon

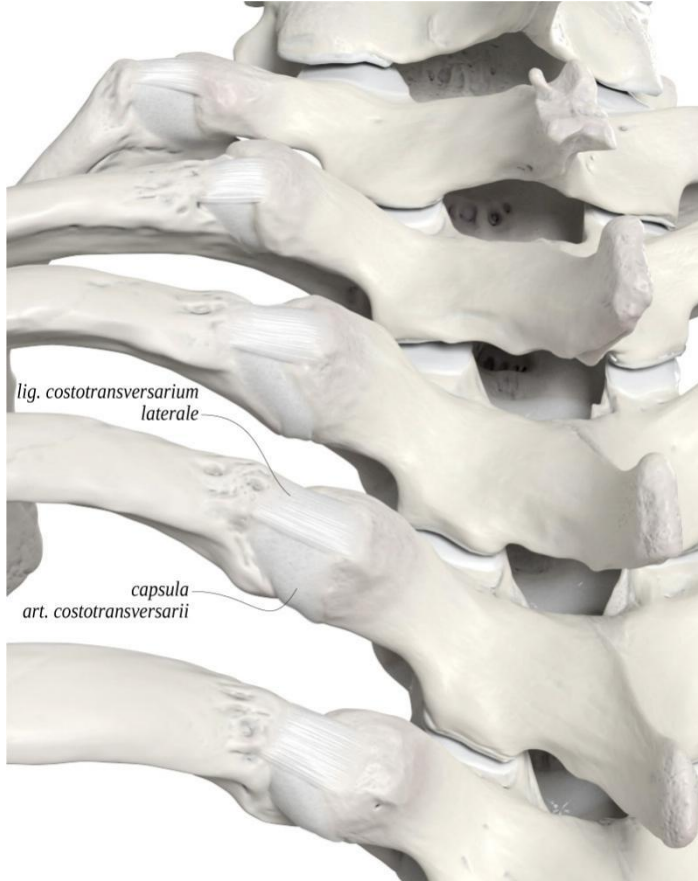

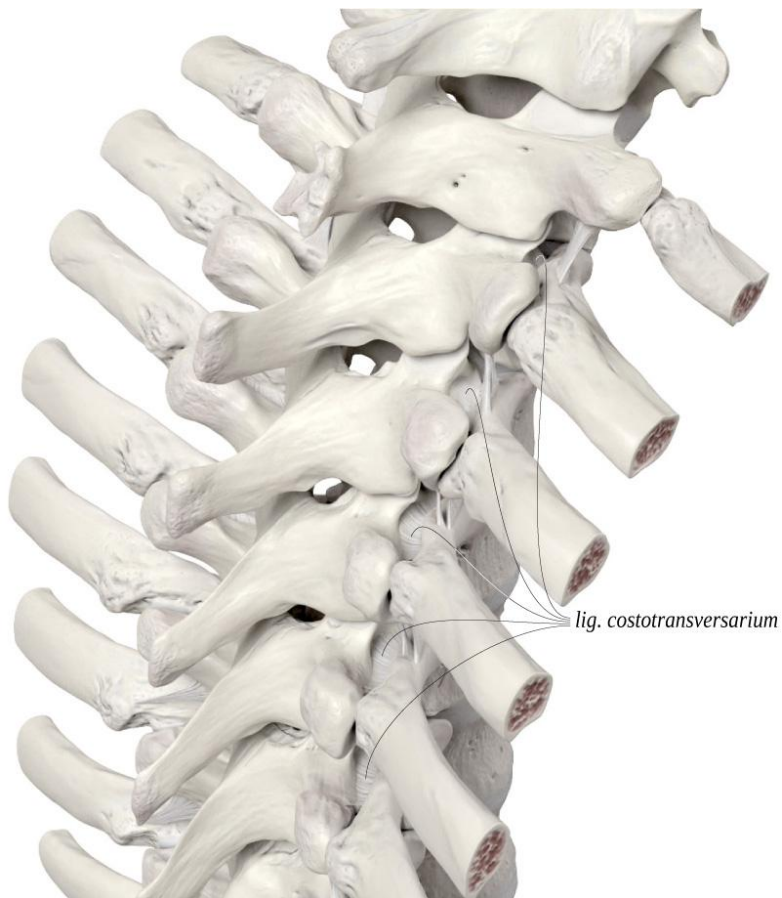

*lig. costotransversarium
superius*

anterior layer

posterior layer



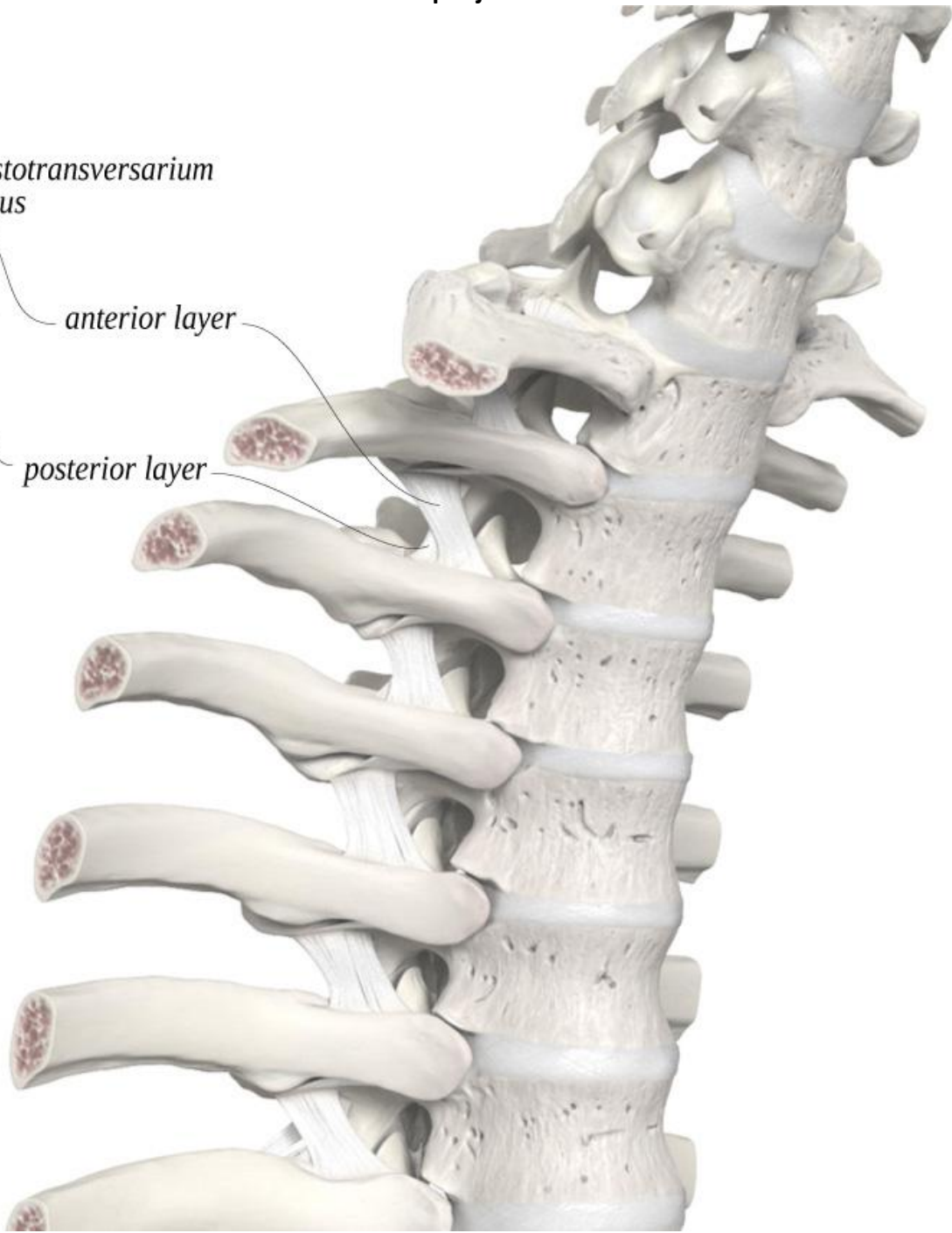

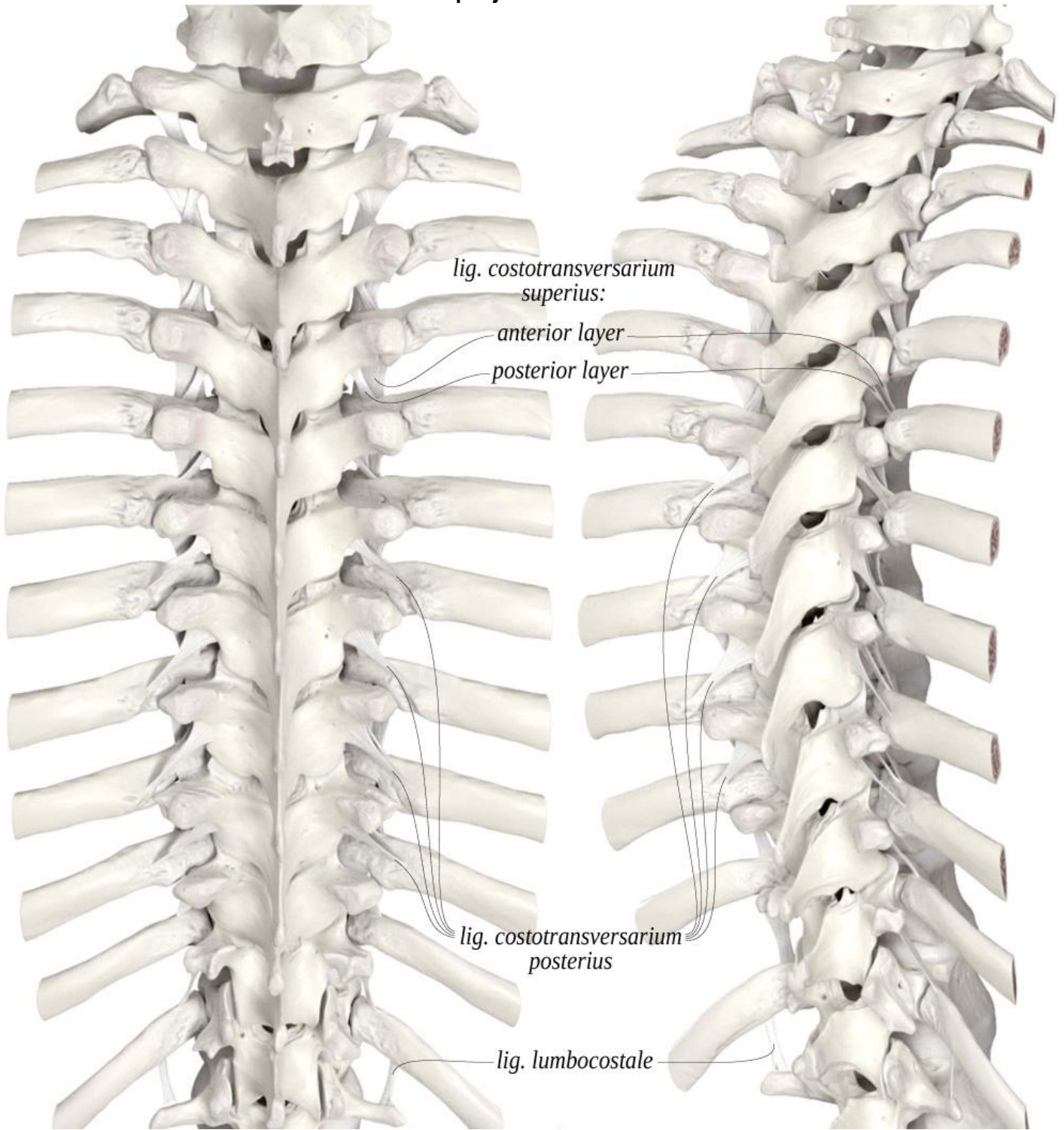

*lig. costotransversarium
inferius*

*lig. costotransversarium
superius*

*lig.
costotransversarium*

lig. lumbocostale



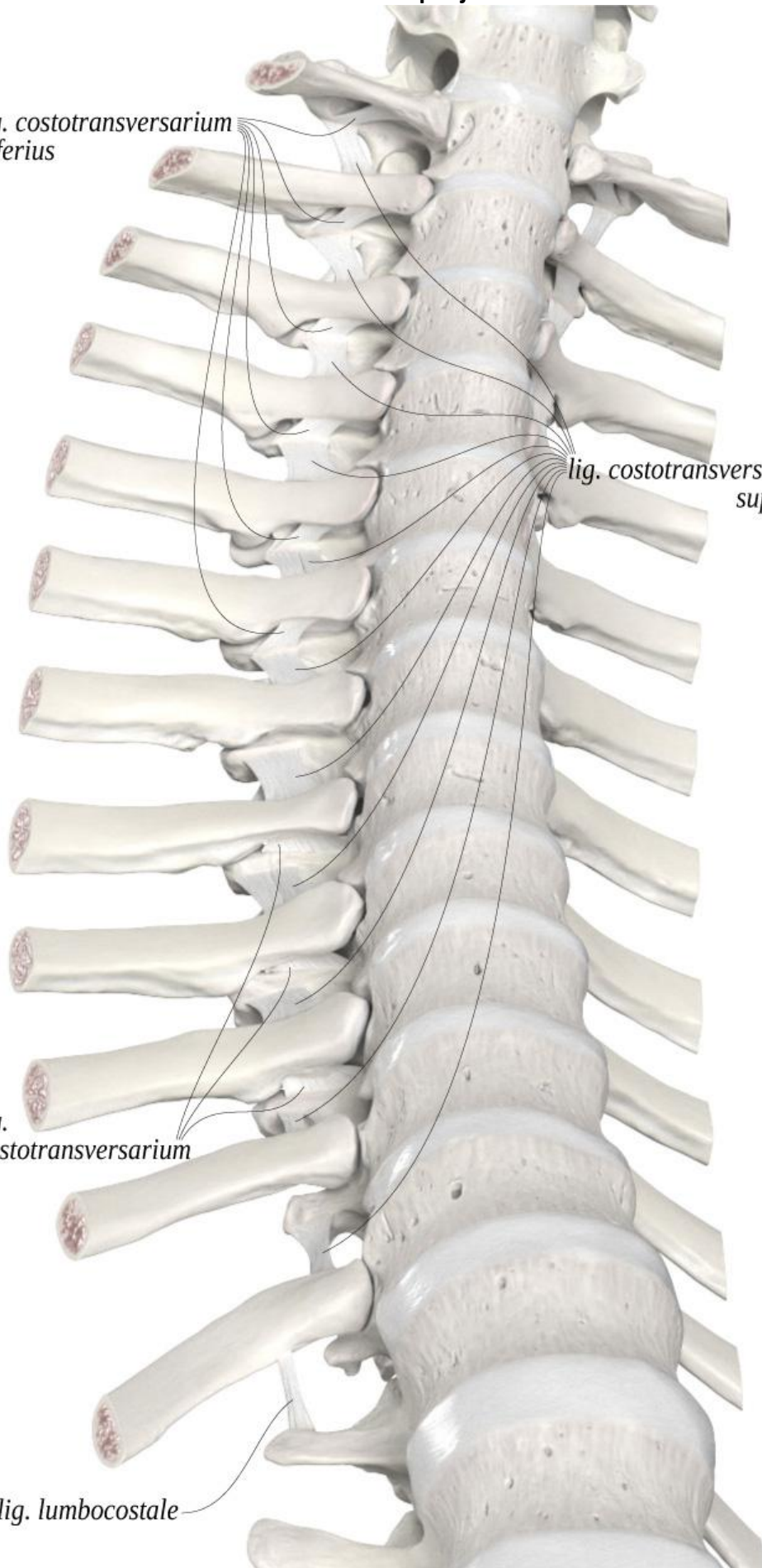

**III BOB YELKA KAMARI SUYAKLARI
O'MROV SUYAGINING TUZILISHI**



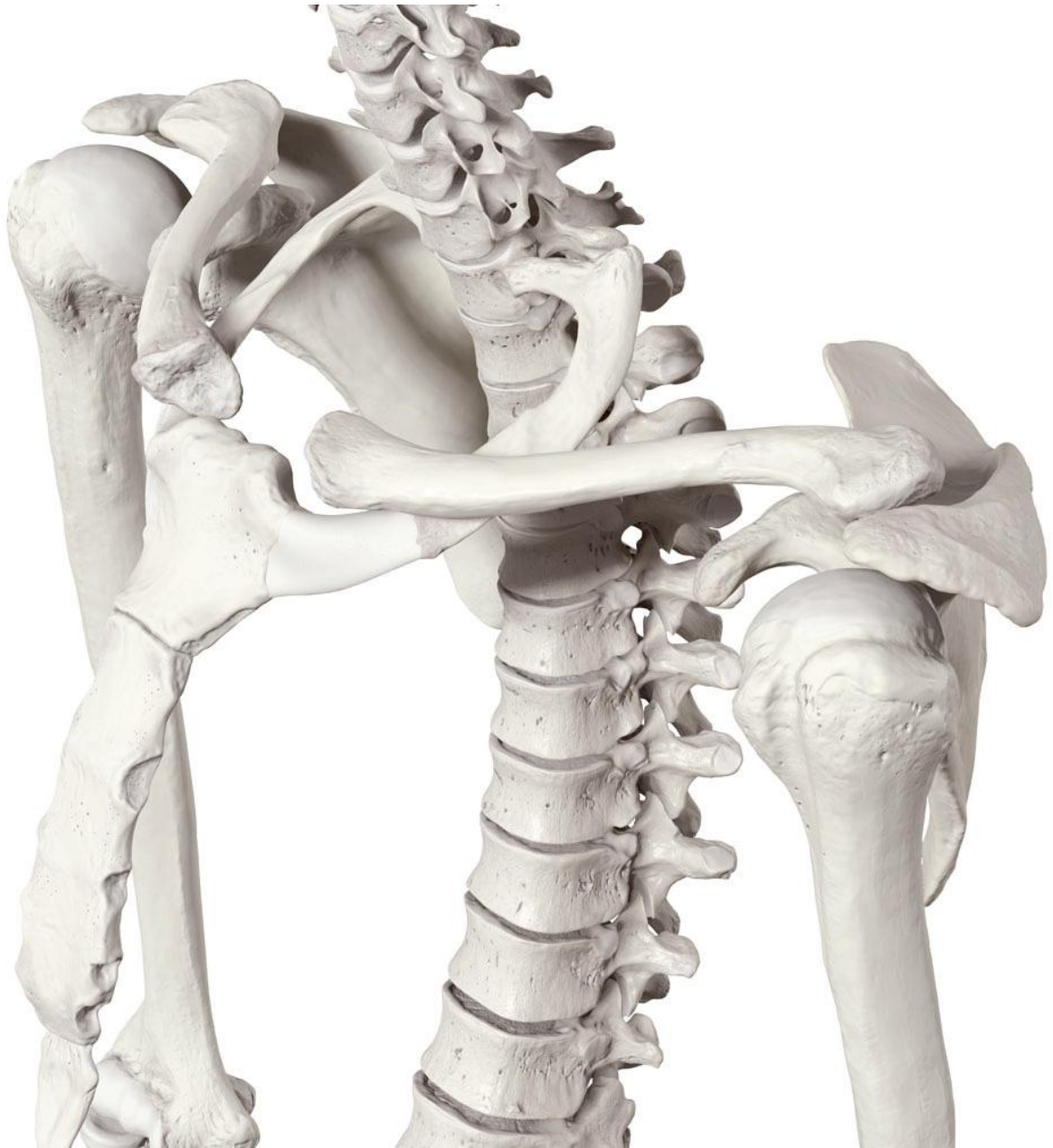

G'ulomov Iqboljon



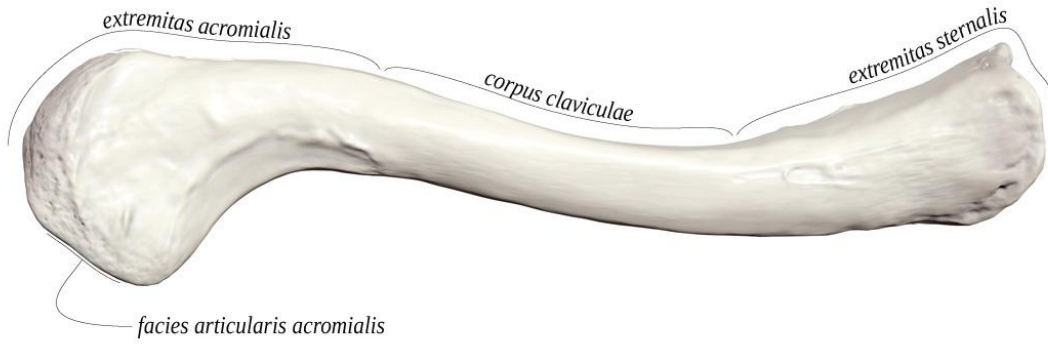

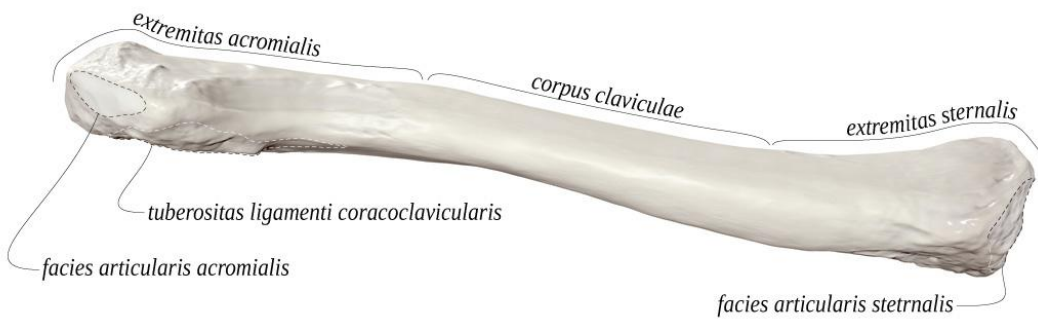

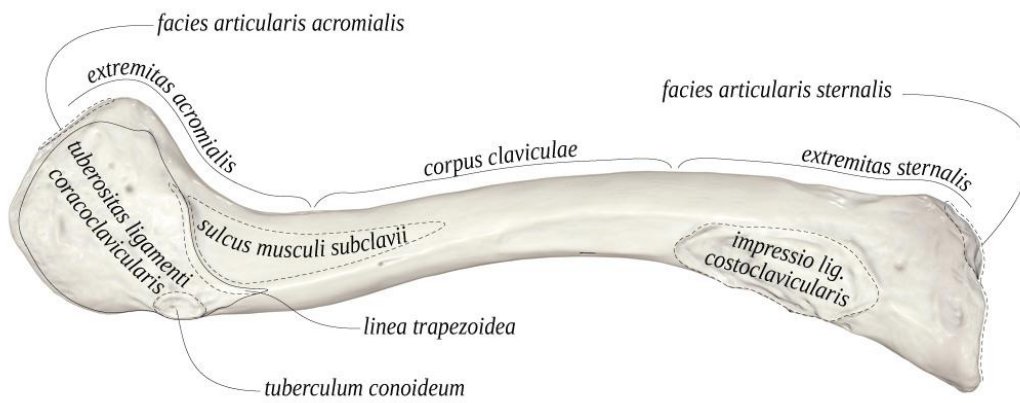

KURAK SUYAGINING TUZILISHI



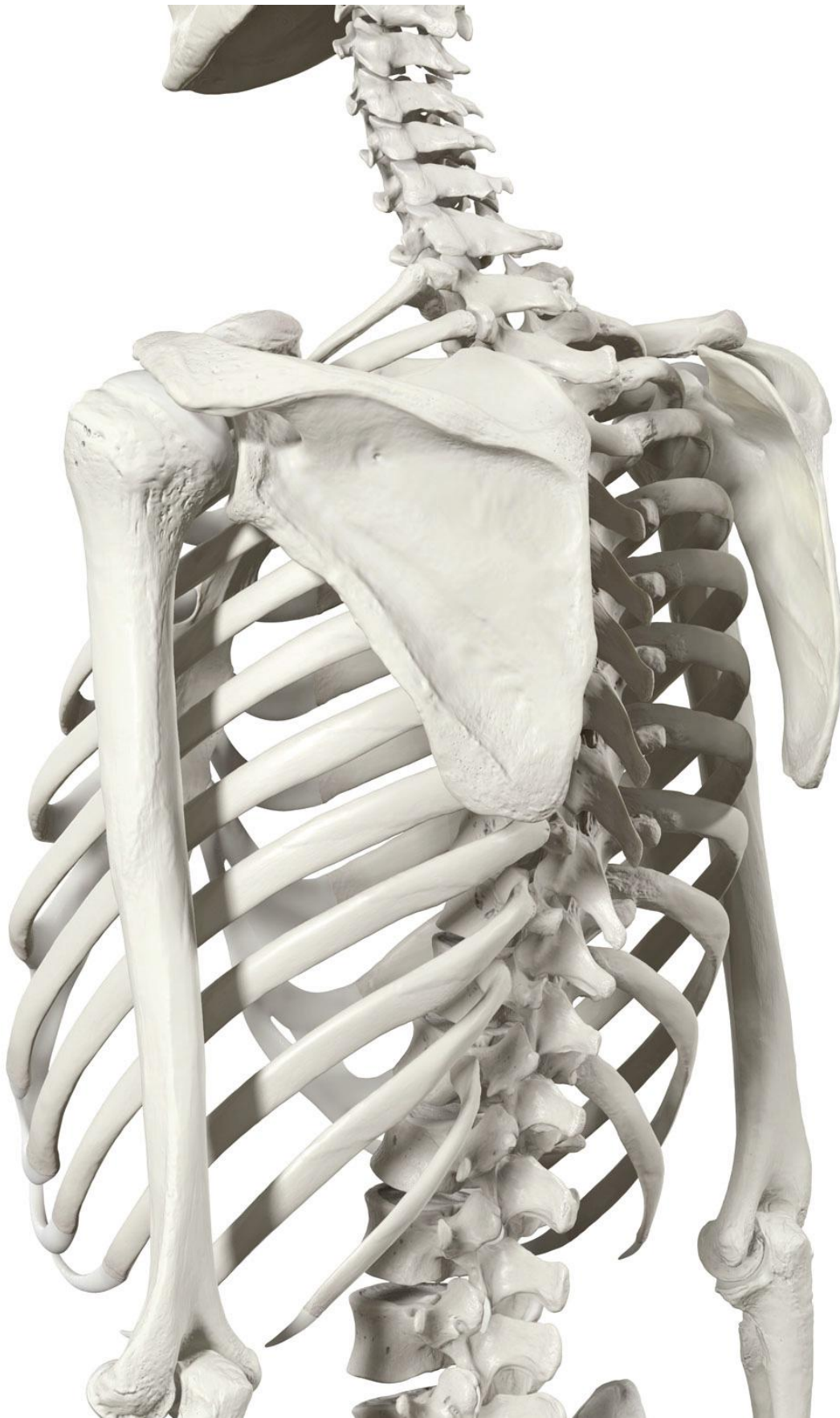

G'ulomov Iqboljon

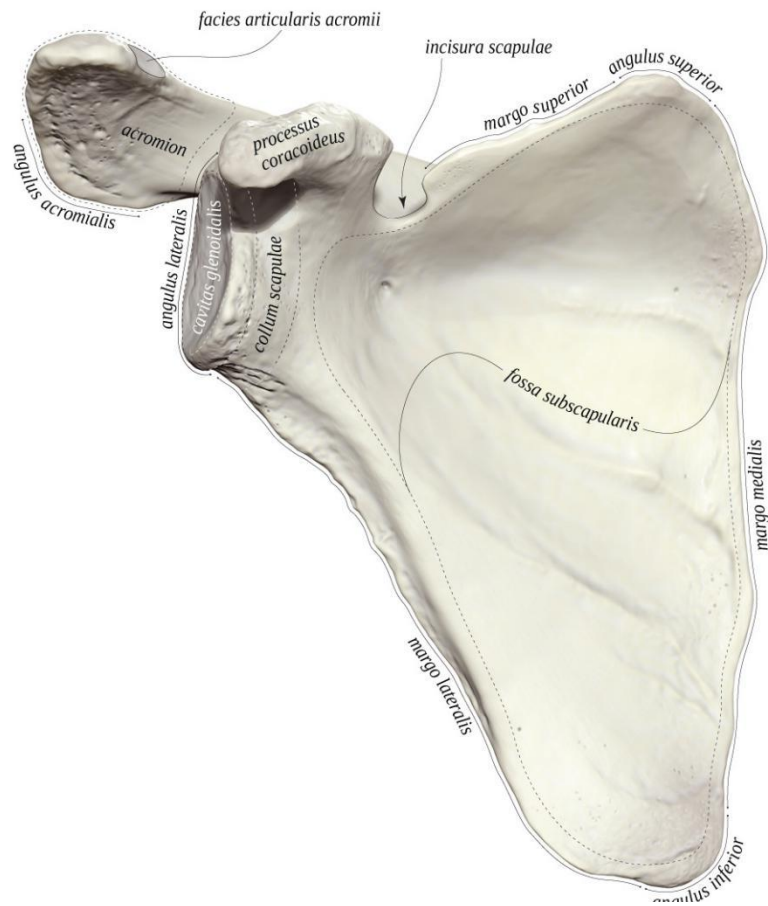

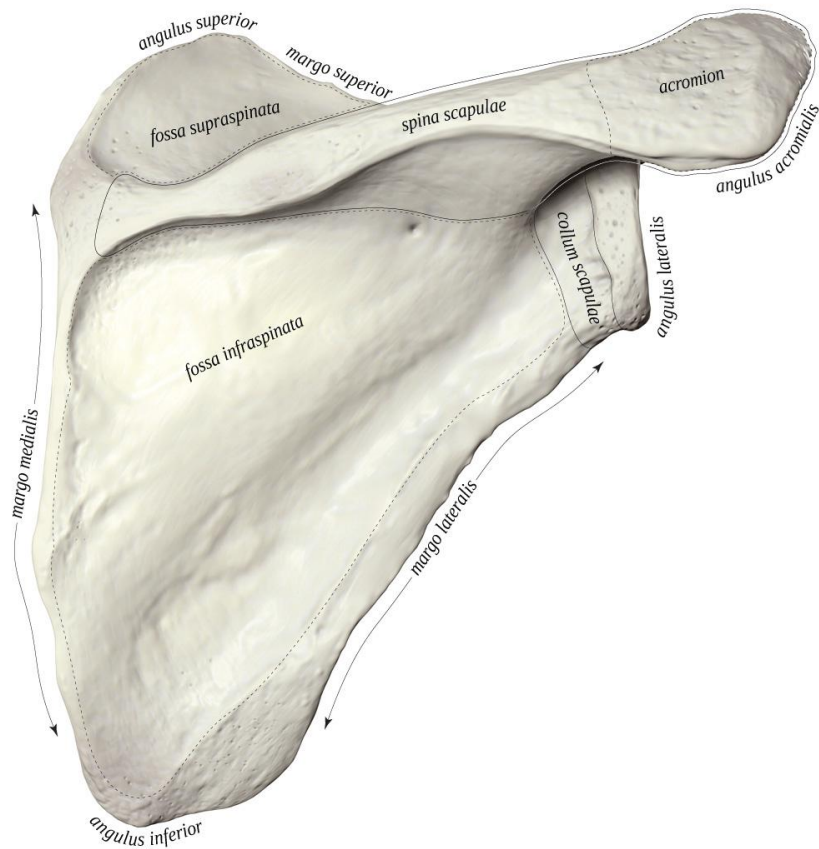

G'ulomov Iqboljon



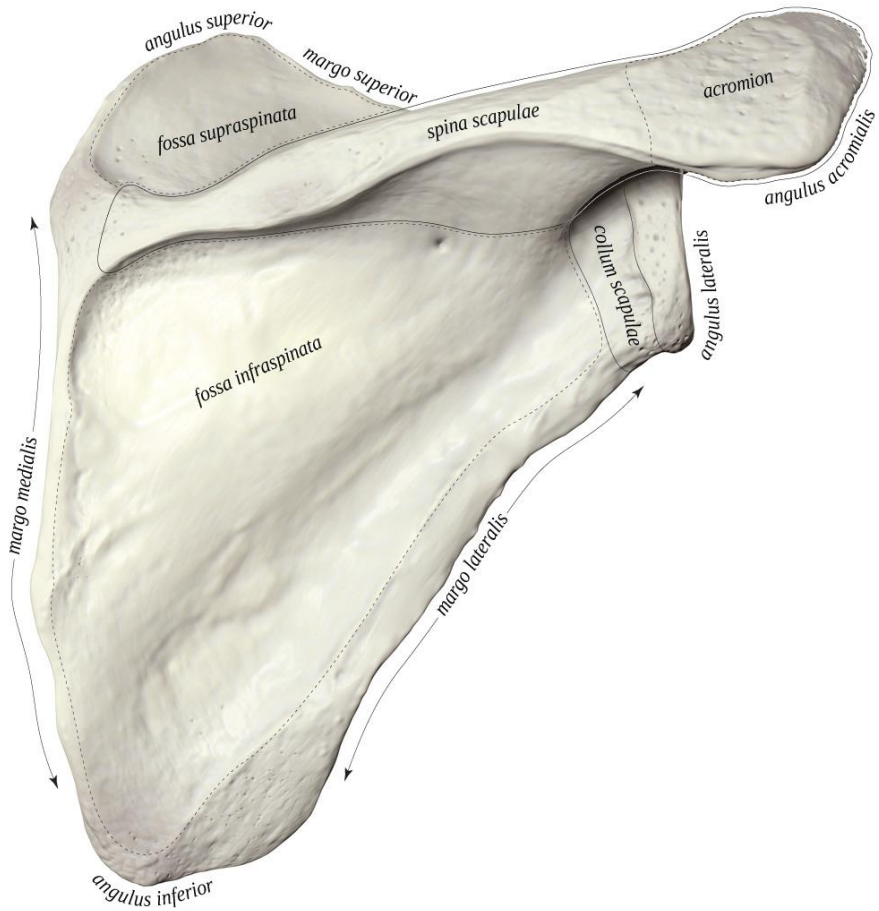

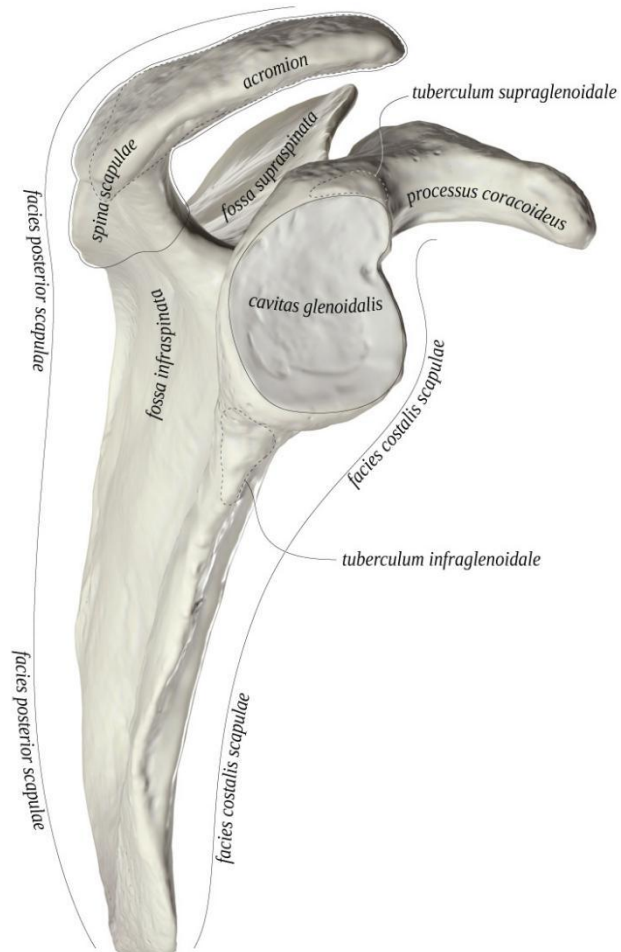

G'ulomov Iqboljon
IV BOB QO'LNING ERKIN SUYAKLARI
YELKA SUYAGINING TUZILISHI



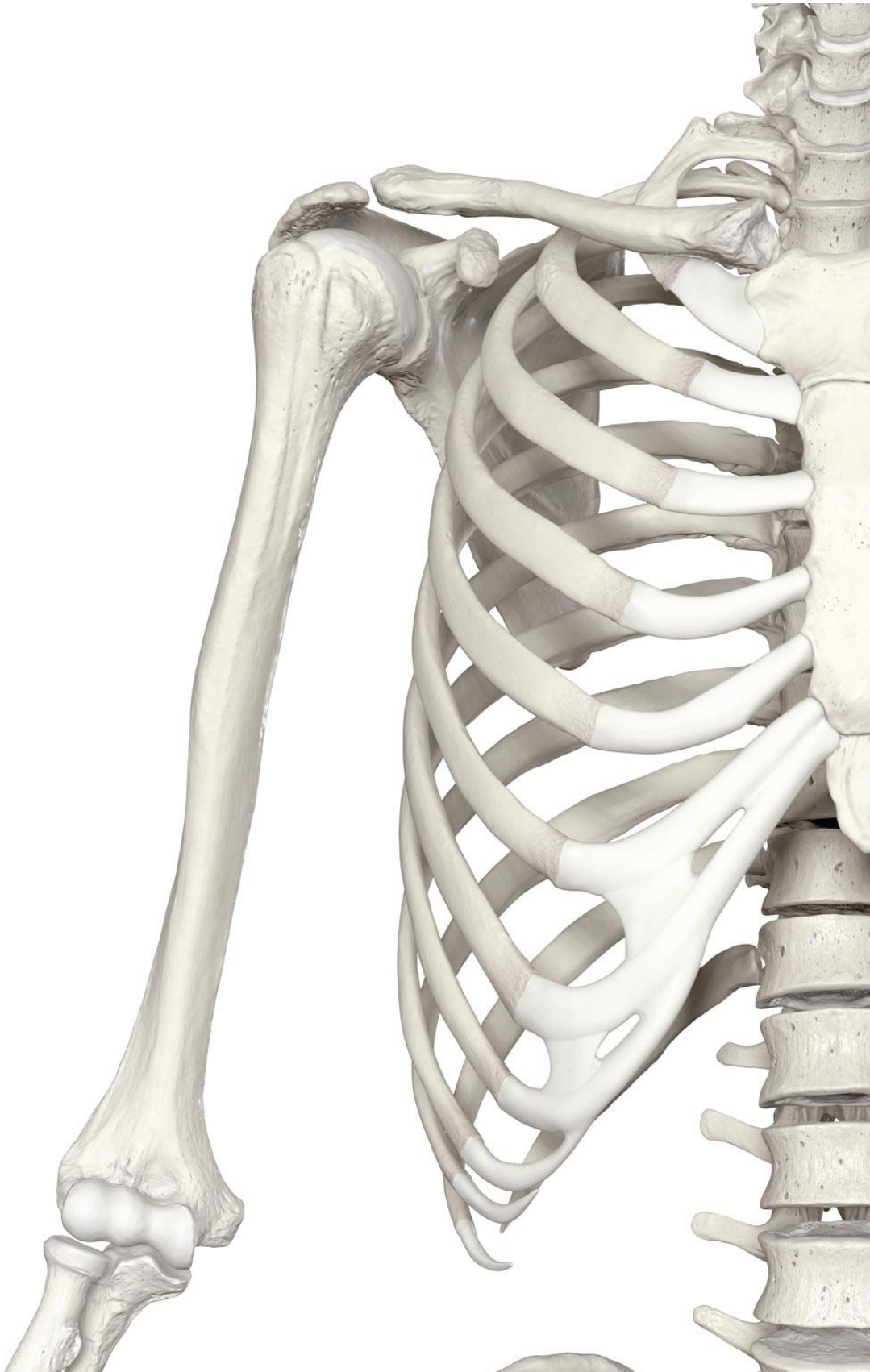

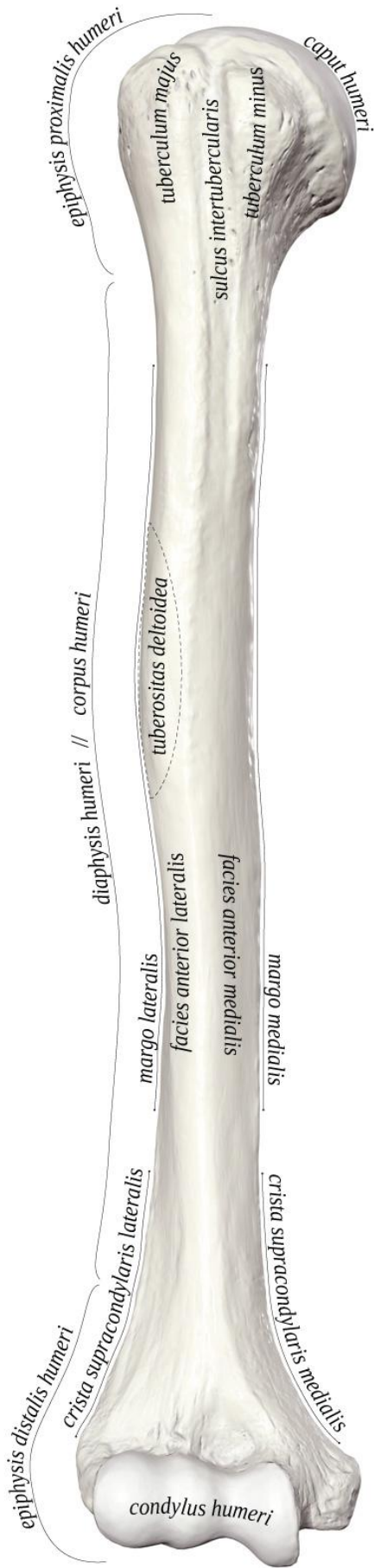

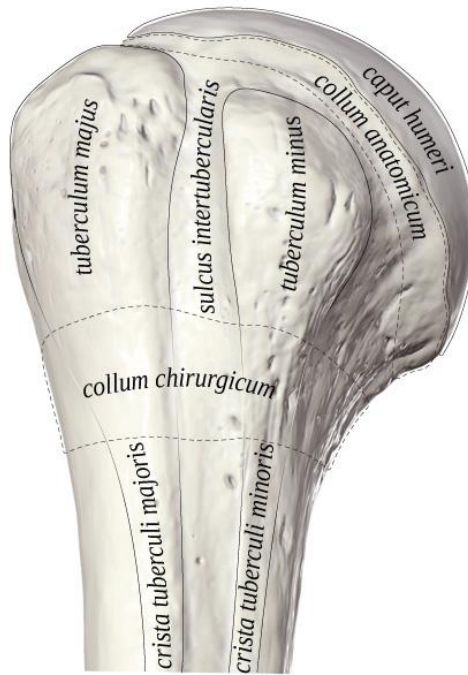

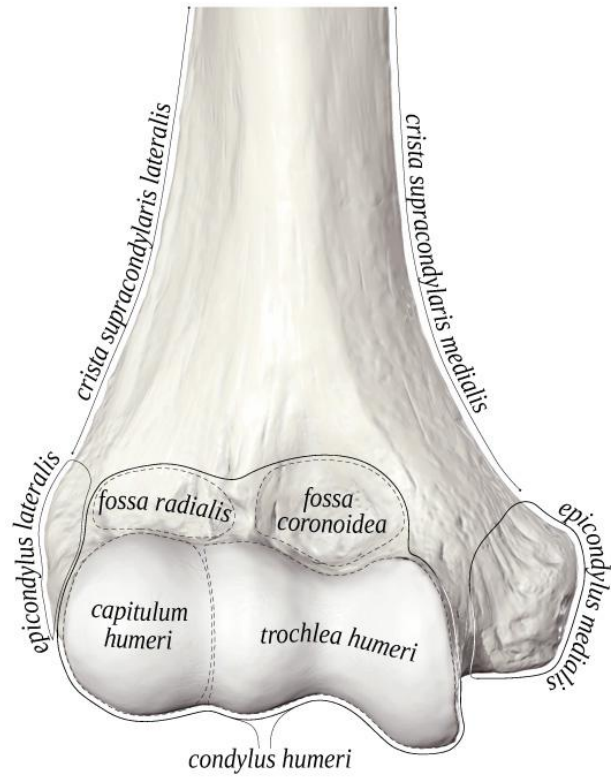

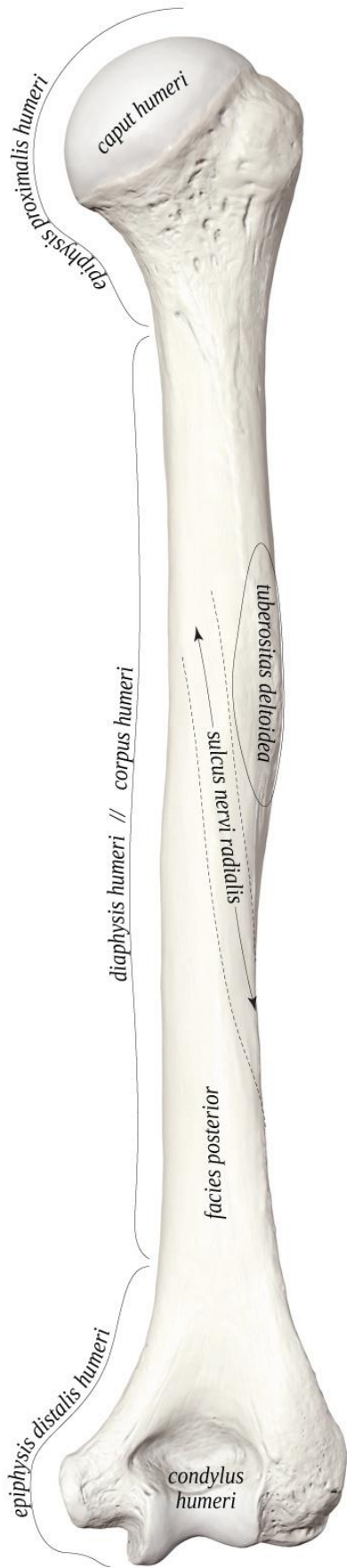

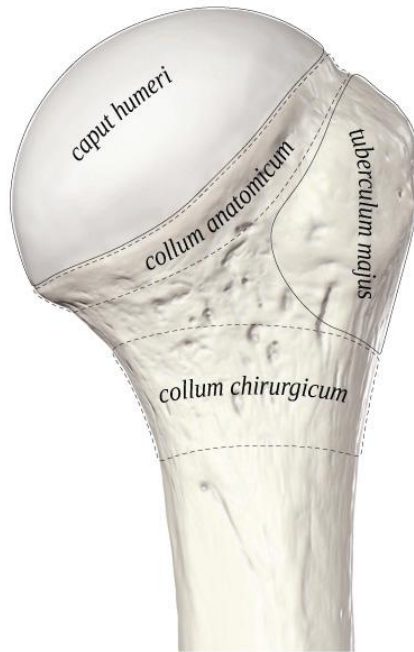

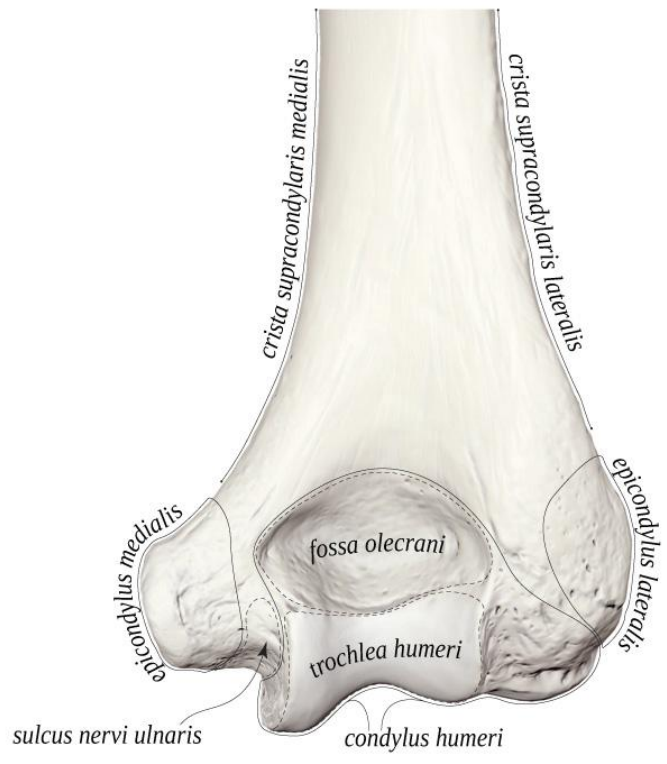

G'ulomov Iqboljon
TIRSAK SUYAGINING TUZILISHI

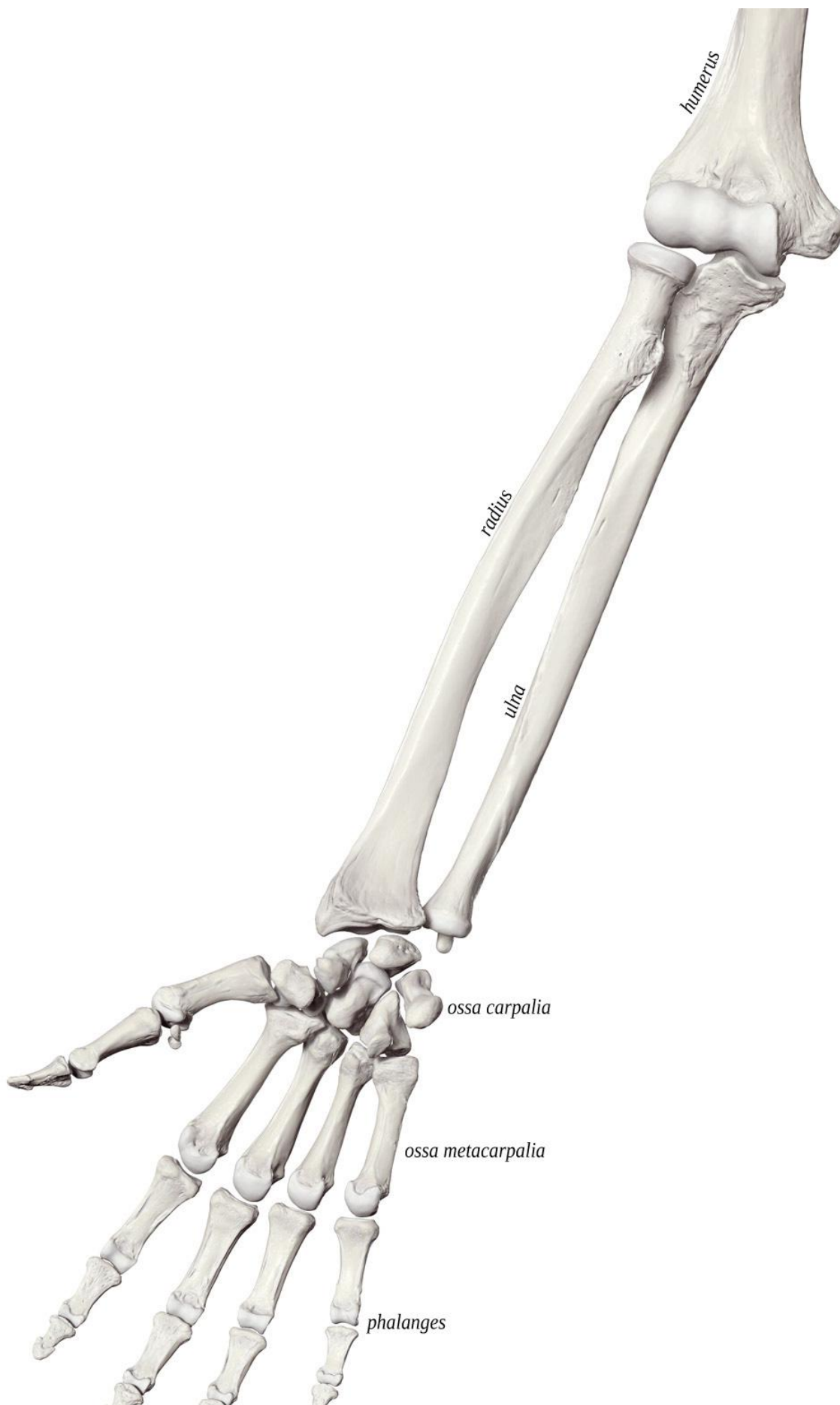

G'ulomov Iqboljon



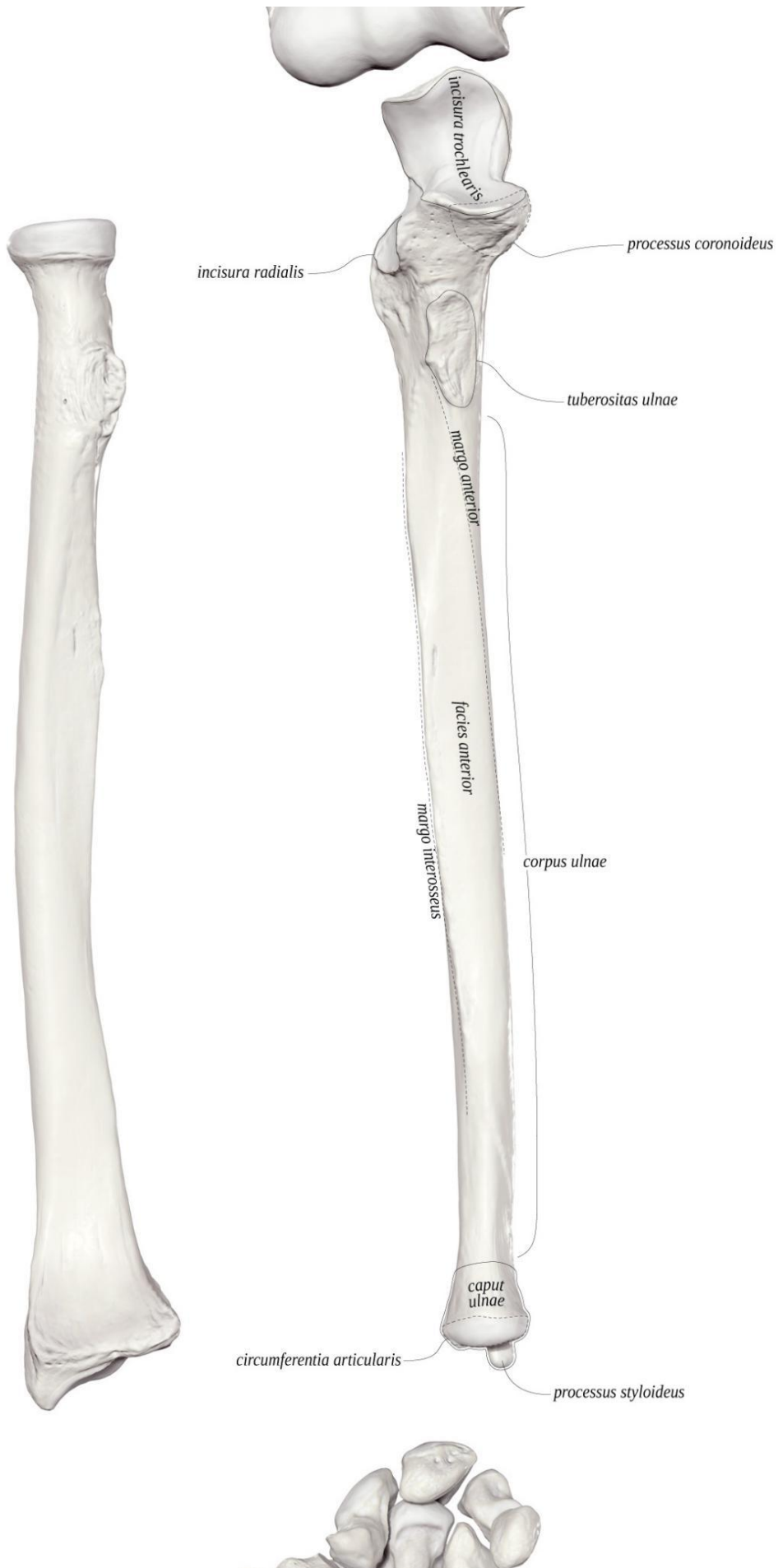

G'ulomov Iqboljon





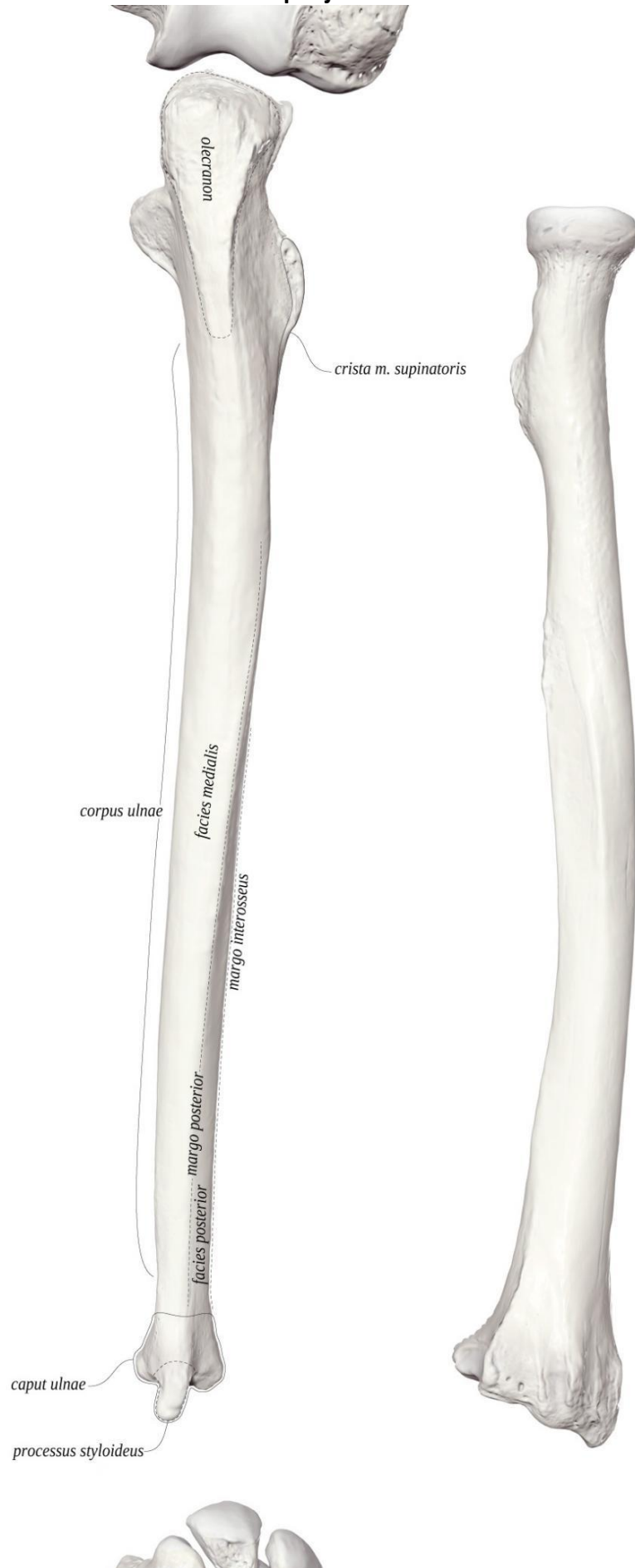

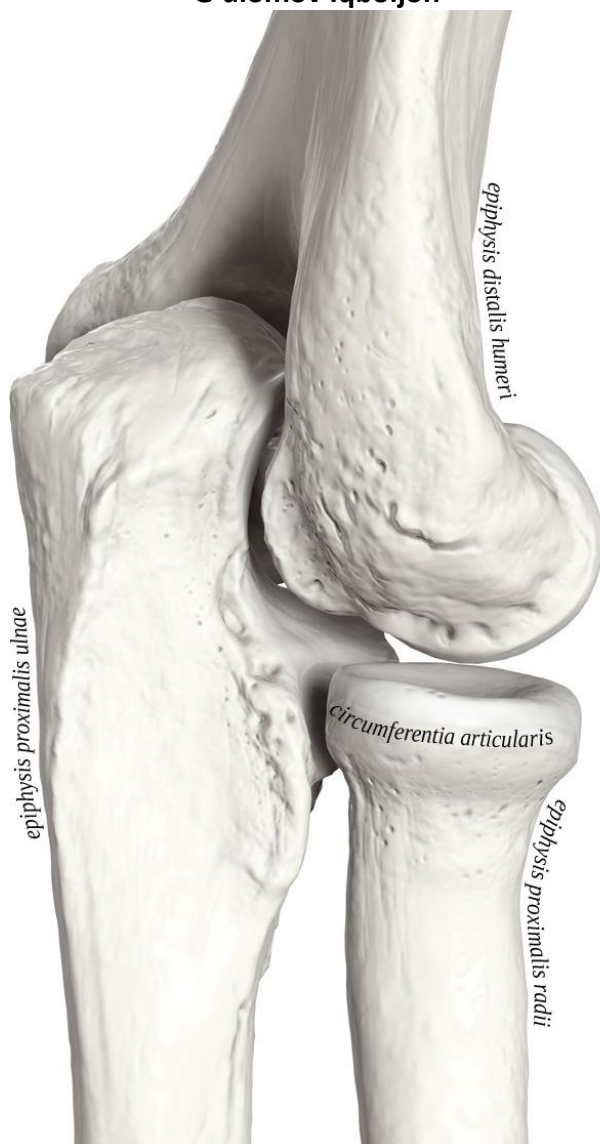

BILAK SUYAGINING TUZILISHI

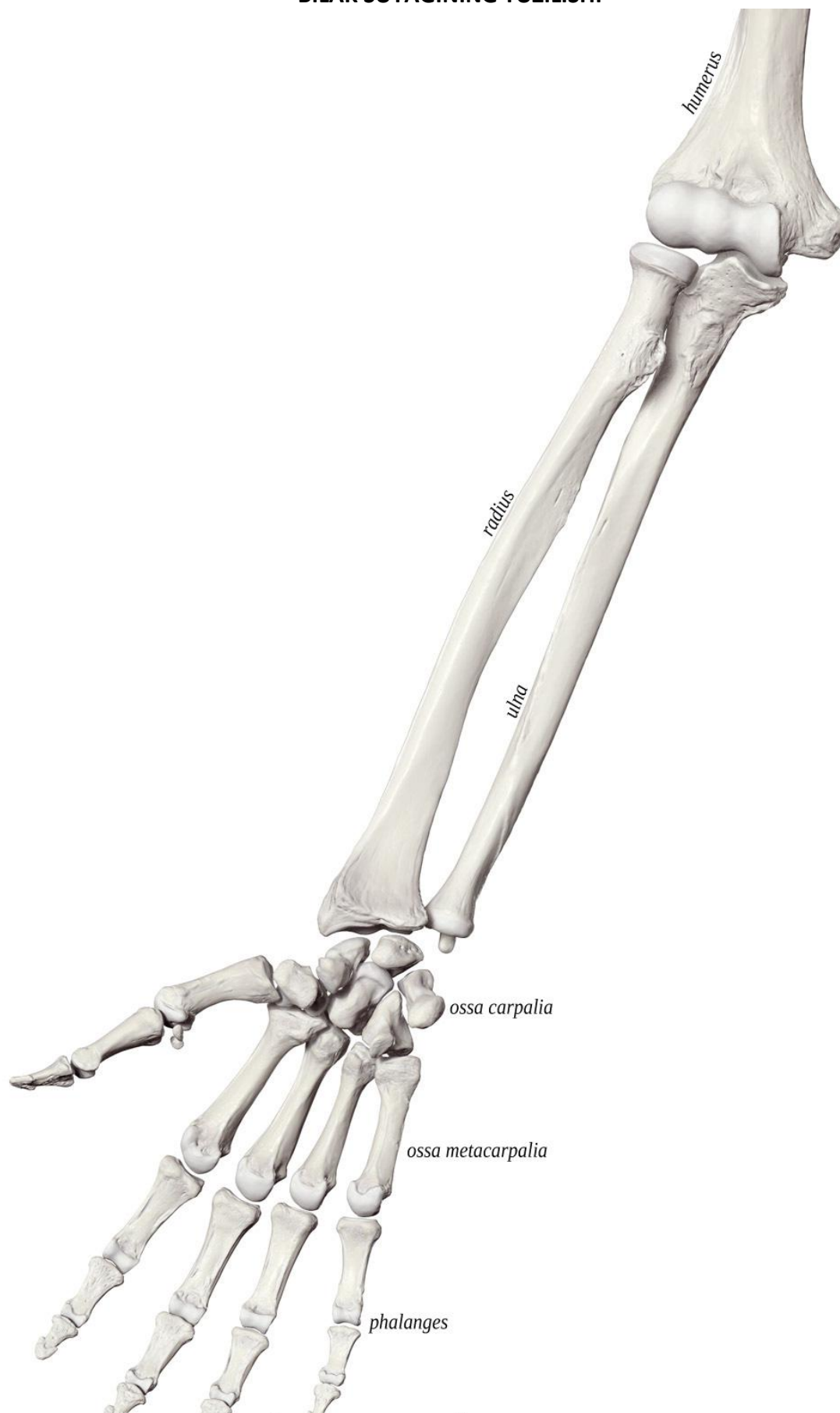

G'ulomov Iqboljon

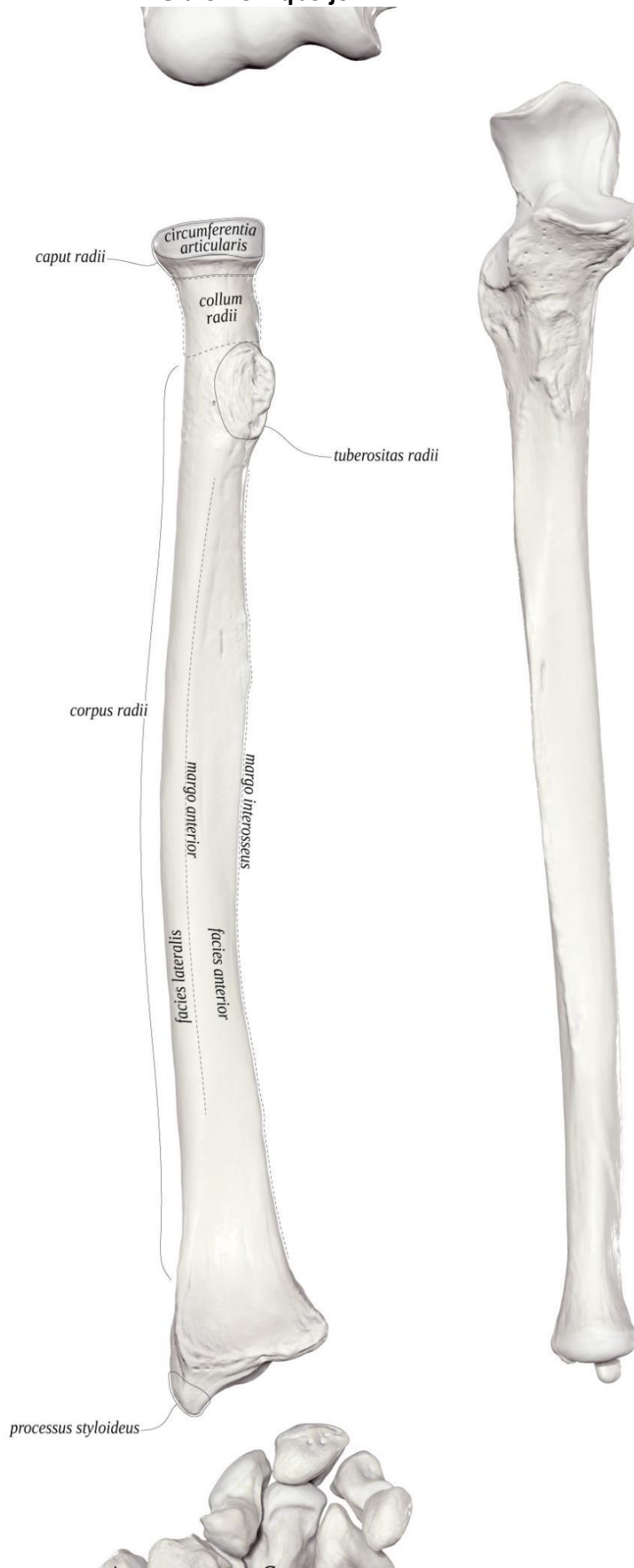

G'ulomov Iqboljon

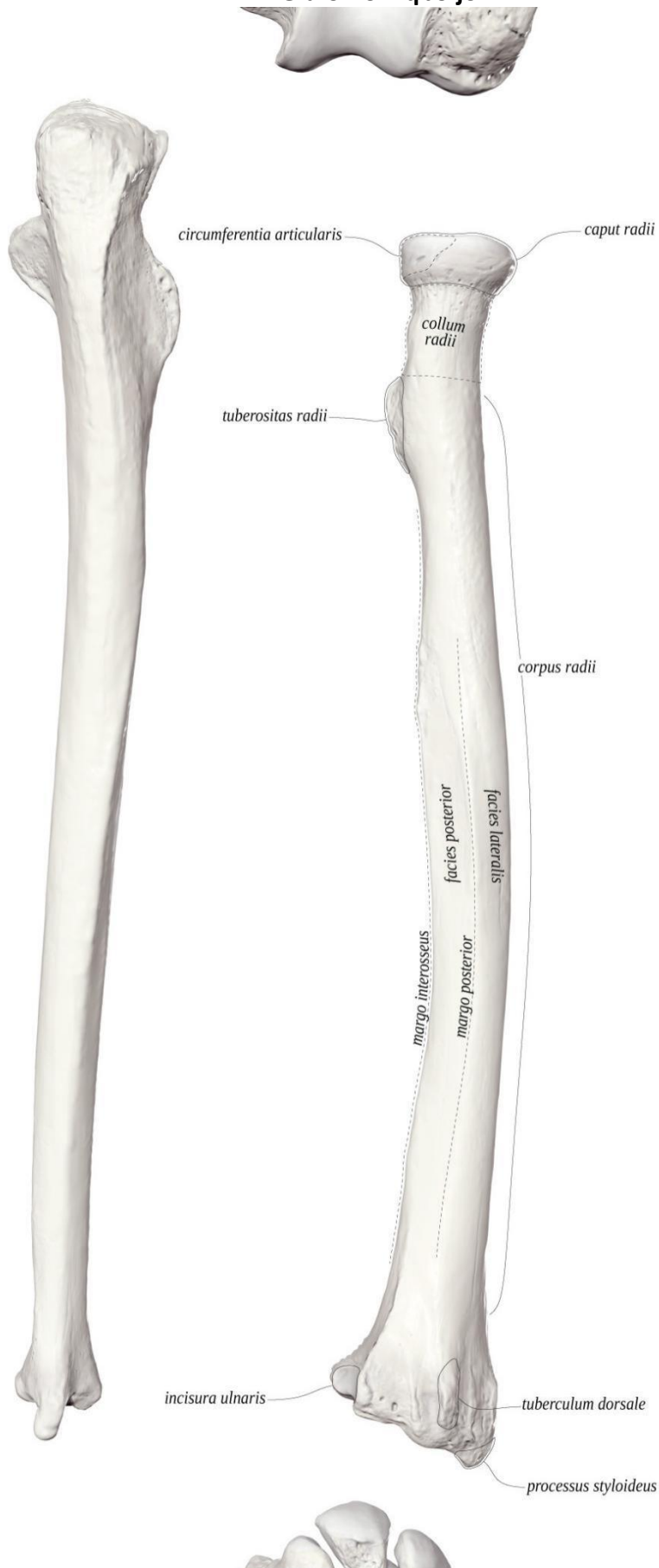

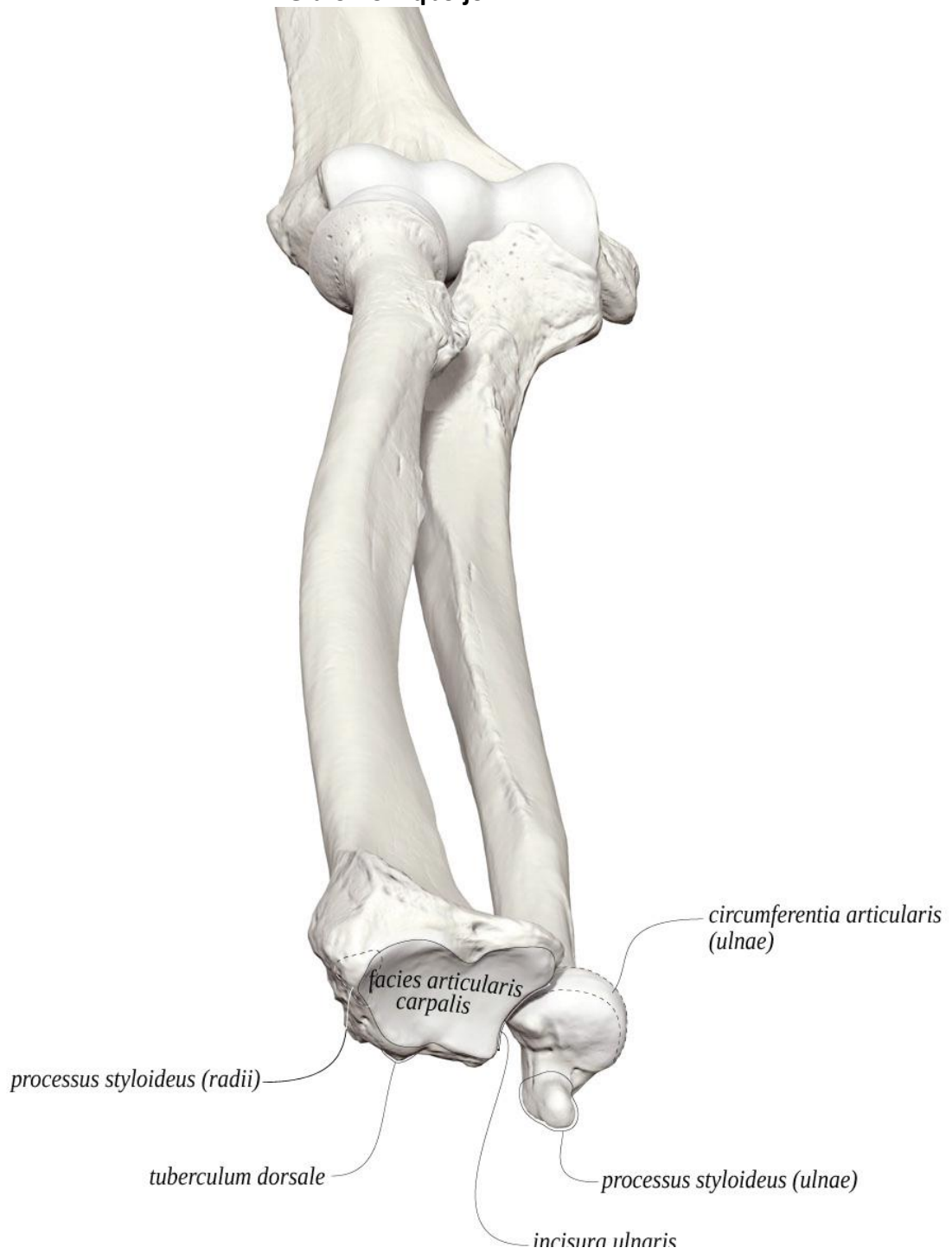

G'ulomov Iqboljon



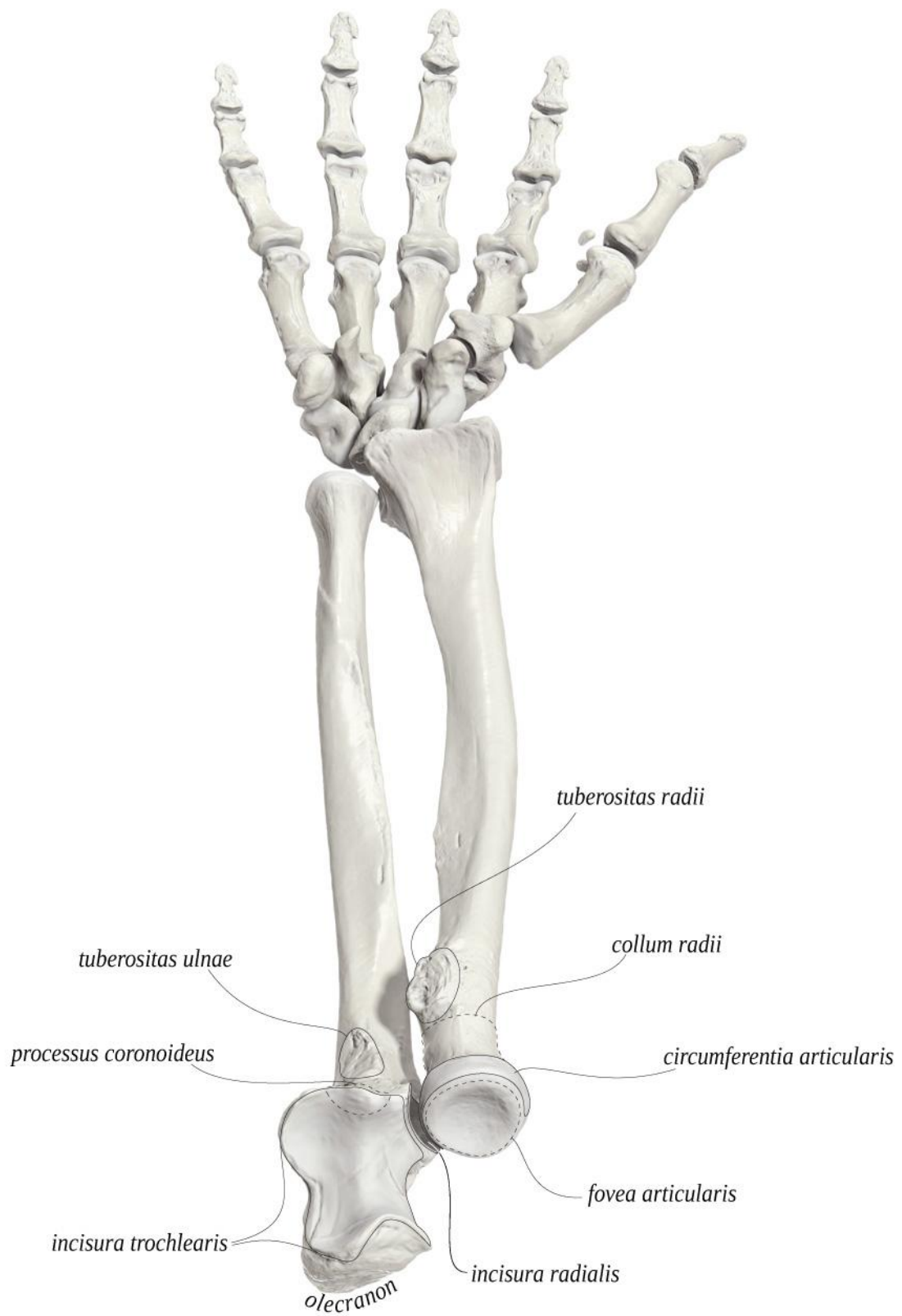

G'ulomov Iqboljon
KAFT SUYAKLARINING TUZILISHI



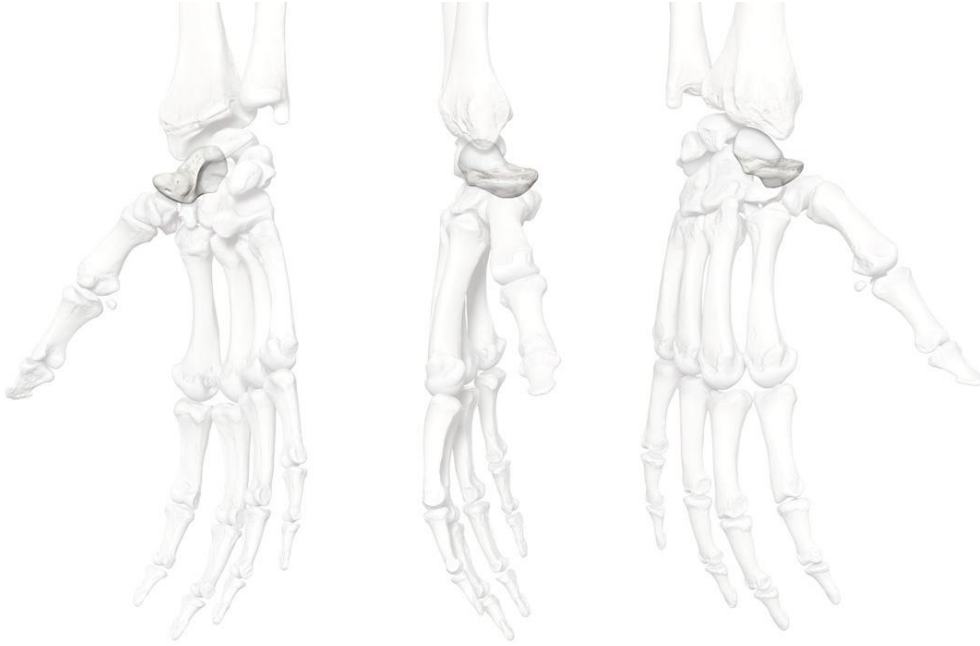

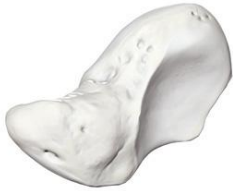

os scaphoideum
oblique palmar view



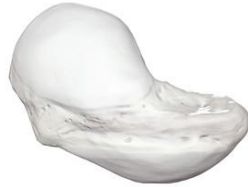

os scaphoideum
lateral view



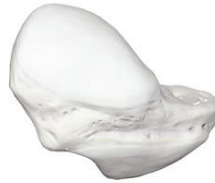

os scaphoideum
oblique dorsal view



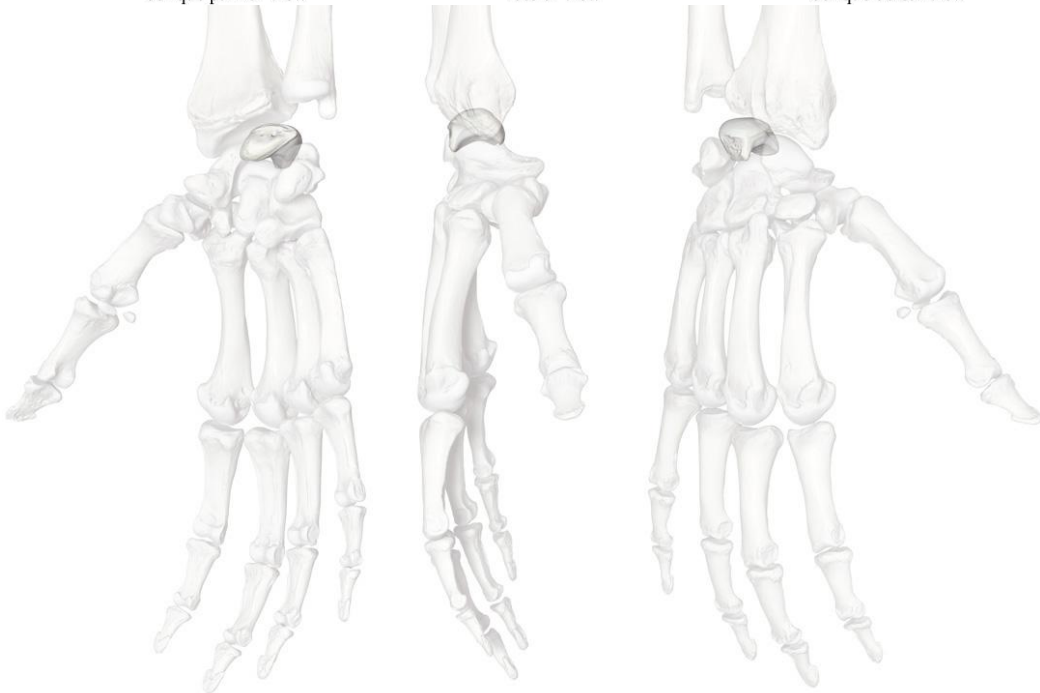

os lunatum
oblique palmar view

os lunatum
lateral view



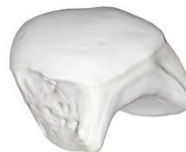

os lunatum
oblique dorsal view

G'ulomov Iqboljon



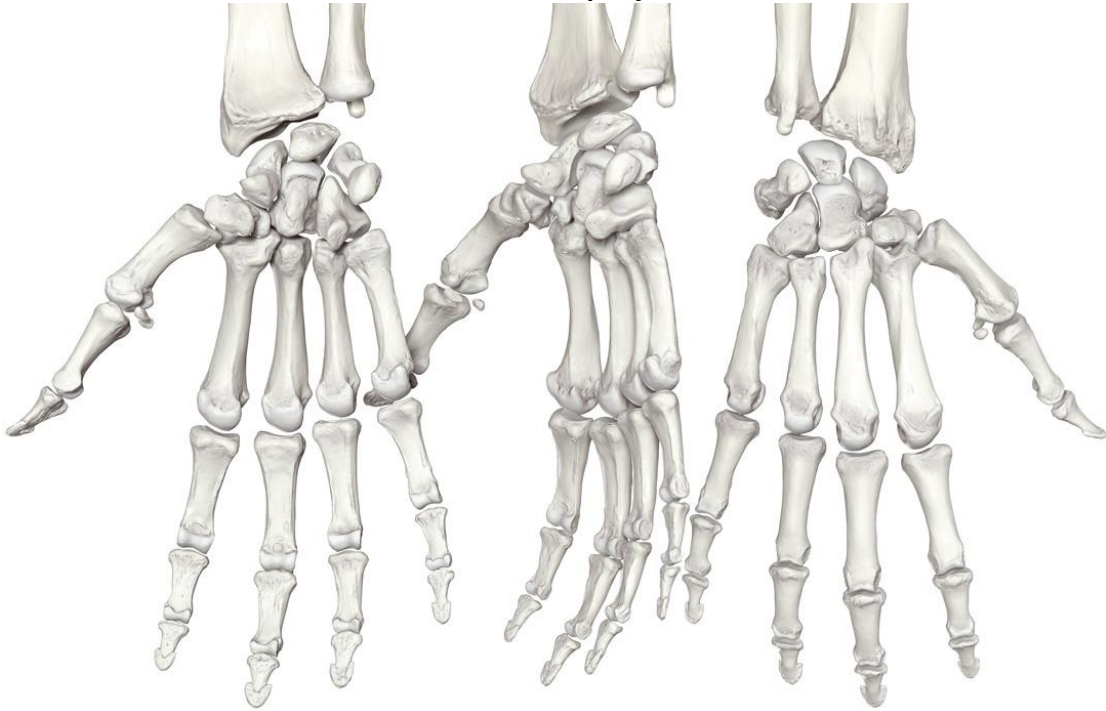

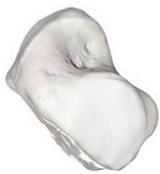

os triquetrum
palmar view



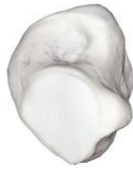

os triquetrum
oblique medial view



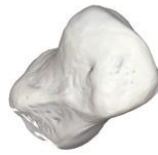

os triquetrum
dorsal view



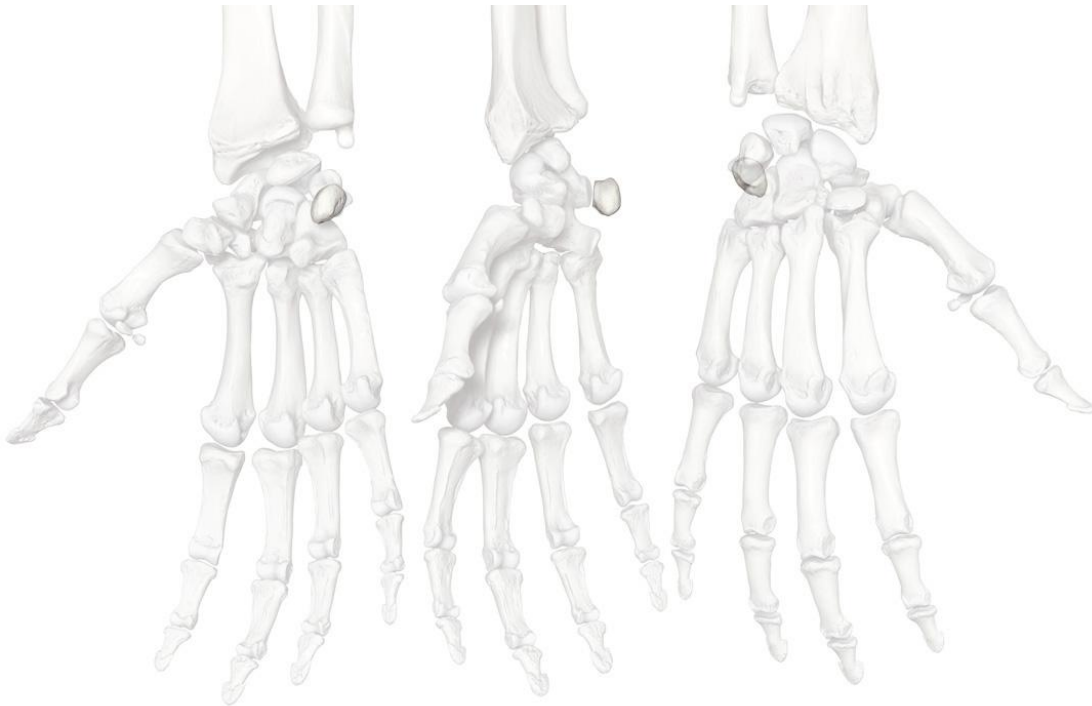

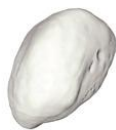

os pisiforme
palmar view



os pisiforme
lateral view



os pisiforme
dorsal view

G'ulomov Iqboljon



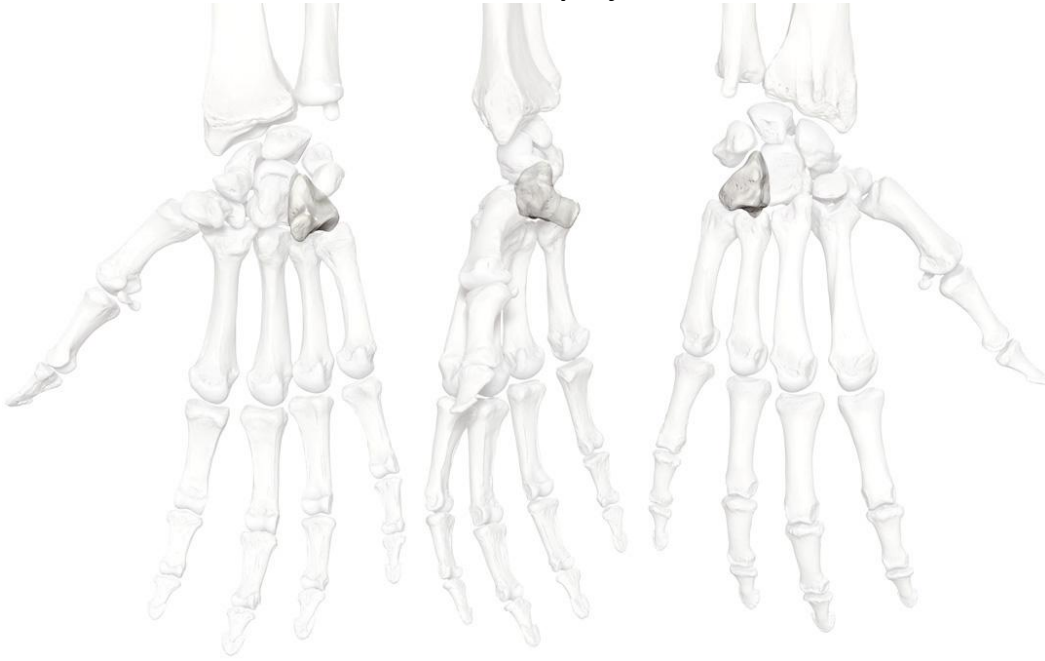

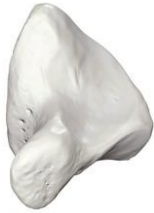

os hamatum
palmar view



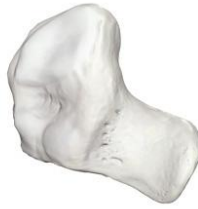

os hamatum
lateral view



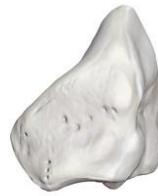

os hamatum
dorsal view



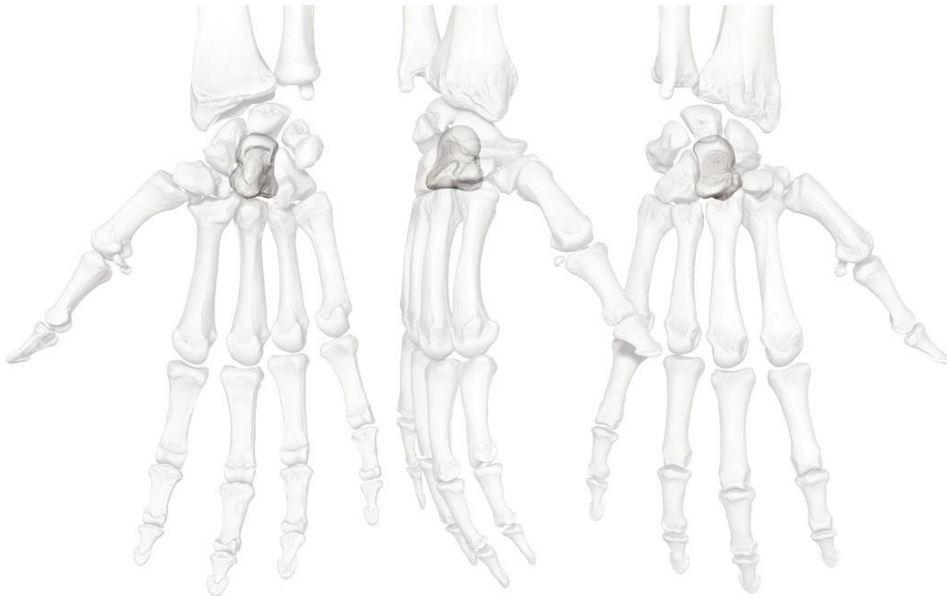

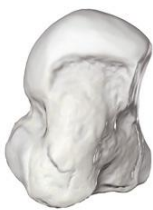

os capitatum
palmar view

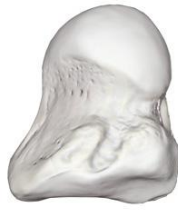

os capitatum
lateral view



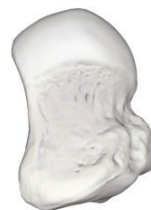

os capitatum
dorsal view

G'ulomov Iqboljon



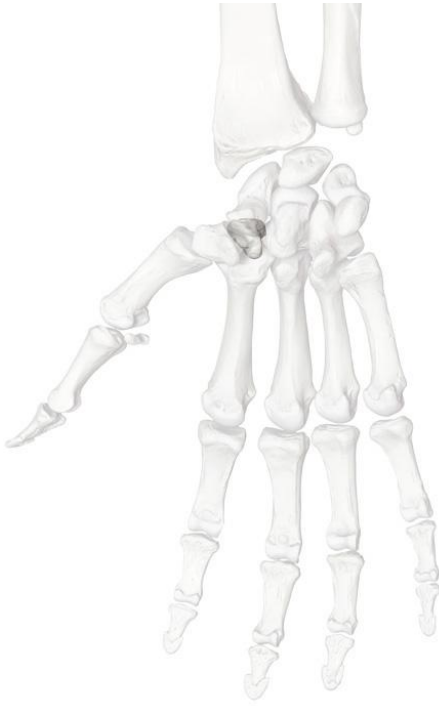

os trapezoideum
palmar view



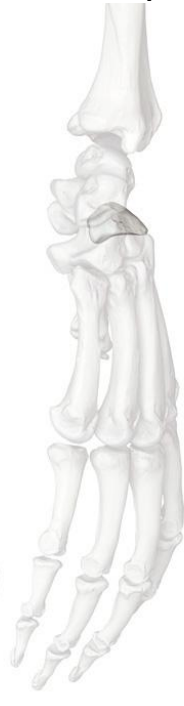

os trapezoideum
medial view



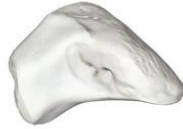

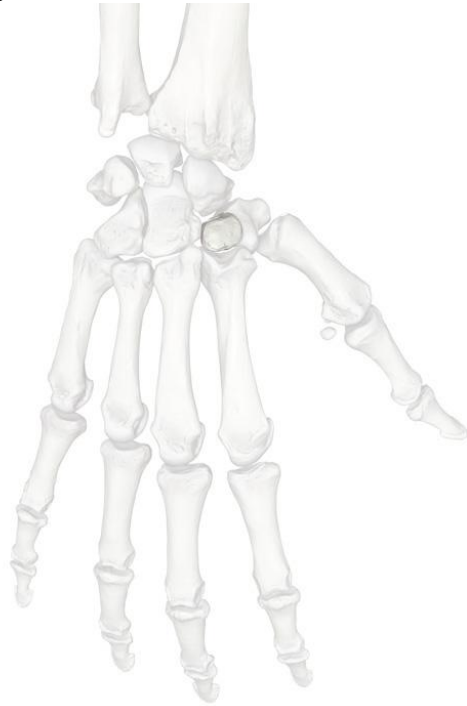

os trapezoideum
dorsal view



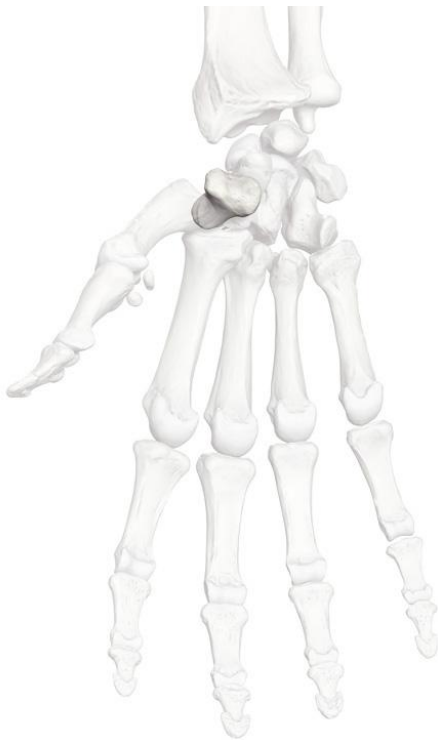

os trapezium
palmar view



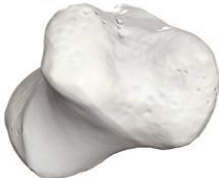

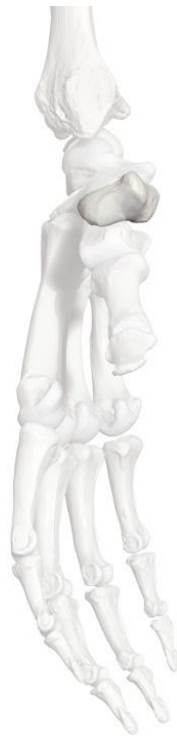

os trapezium
lateral view



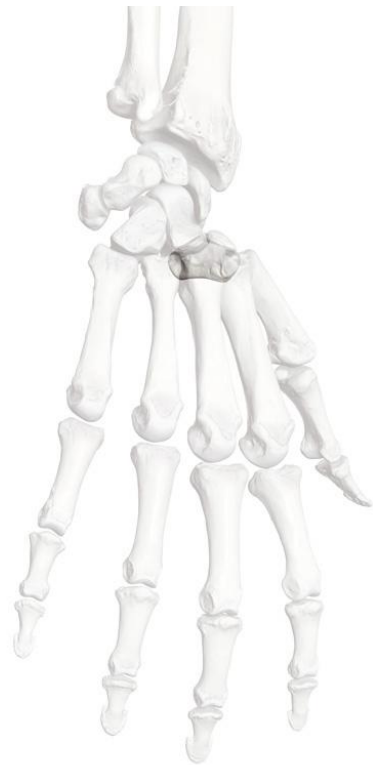

os trapezium
dorsal view



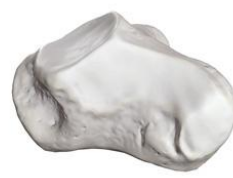

G'ulomov Iqboljon



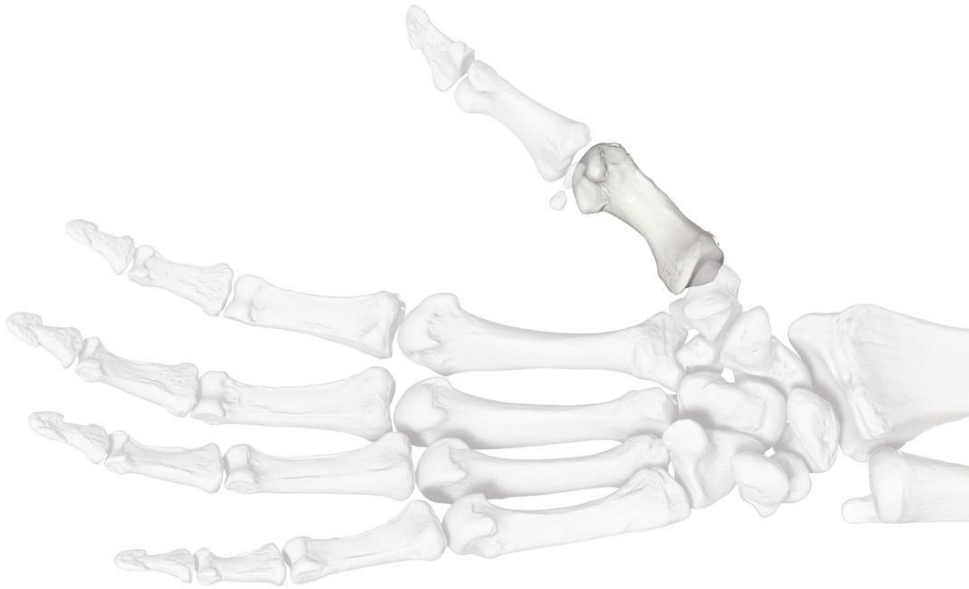

os metacarpale I
palmar view



os metacarpale I
lateral view



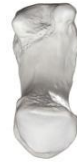

os metacarpale I
oblique palmar view



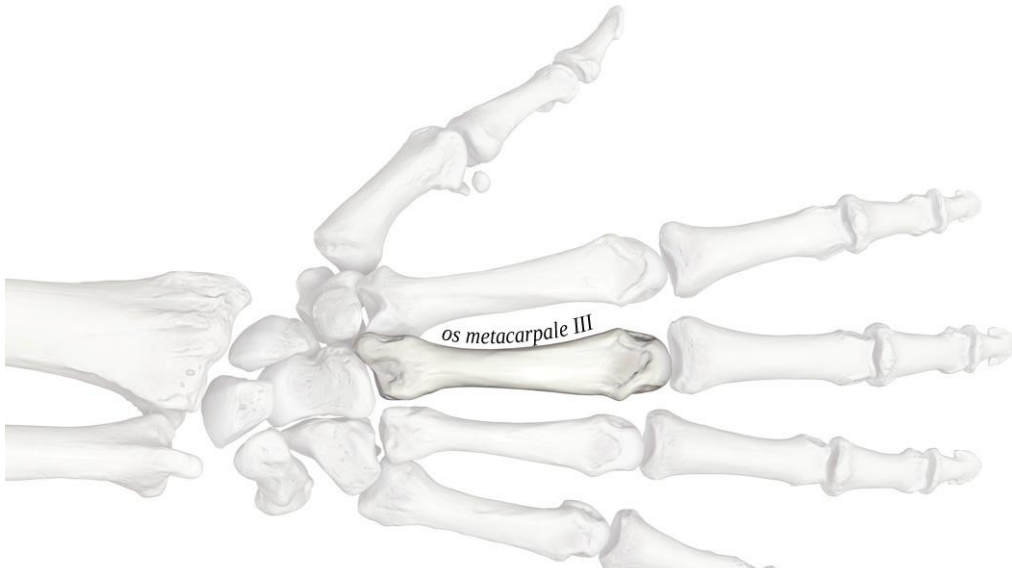

os metacarpale III

os metacarpale III
dorsal view



os metacarpale III
medial view



os metacarpale III
palmar view



G'ulomov Iqboljon



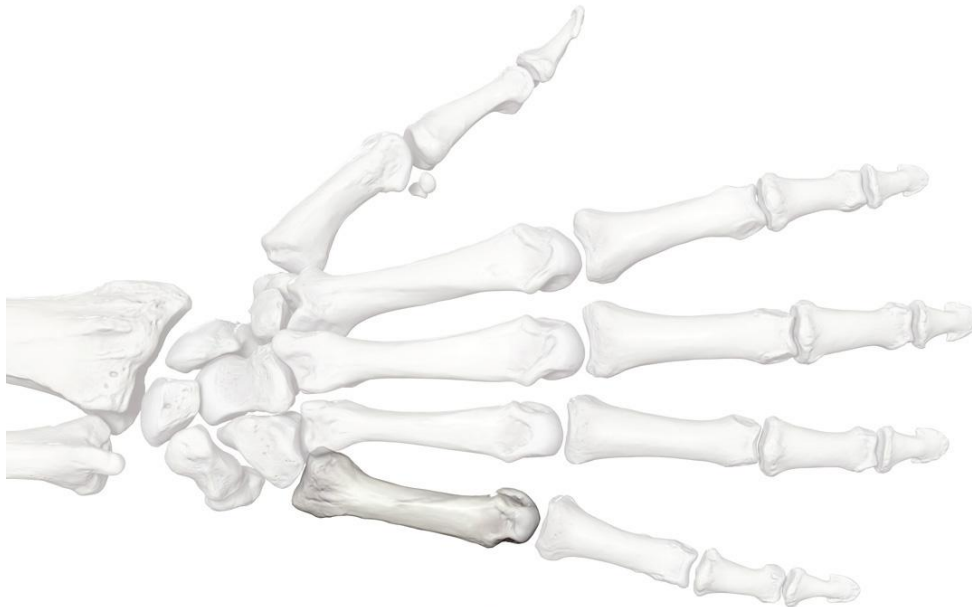

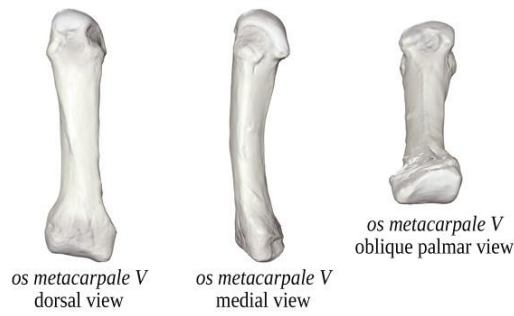

phalanx distalis

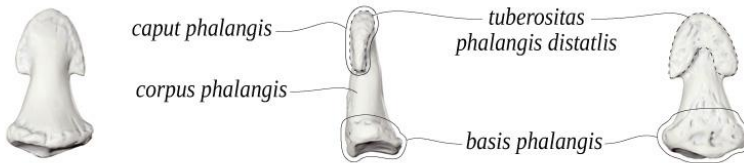

phalanx media

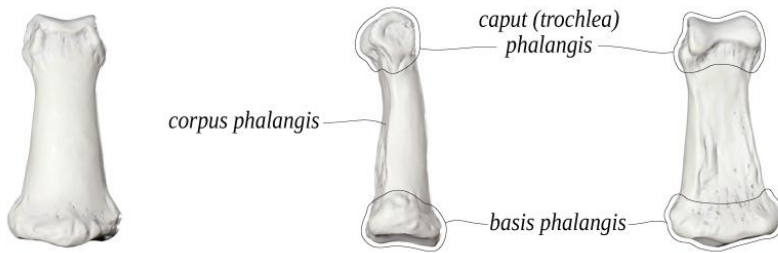

phalanx proximalis

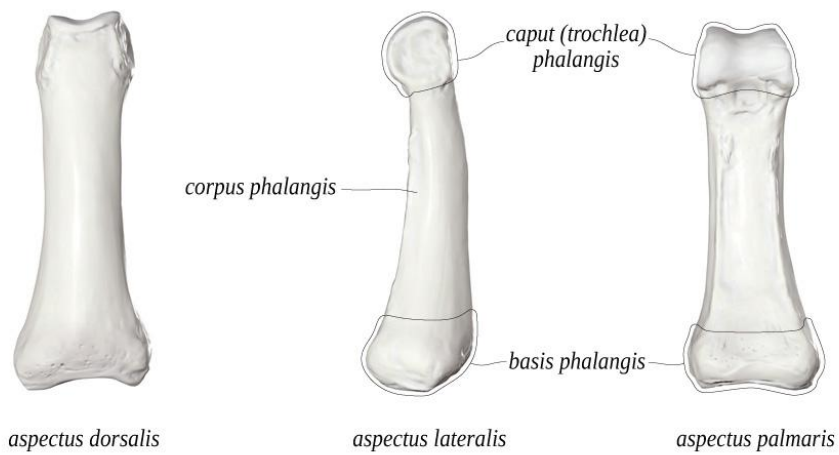

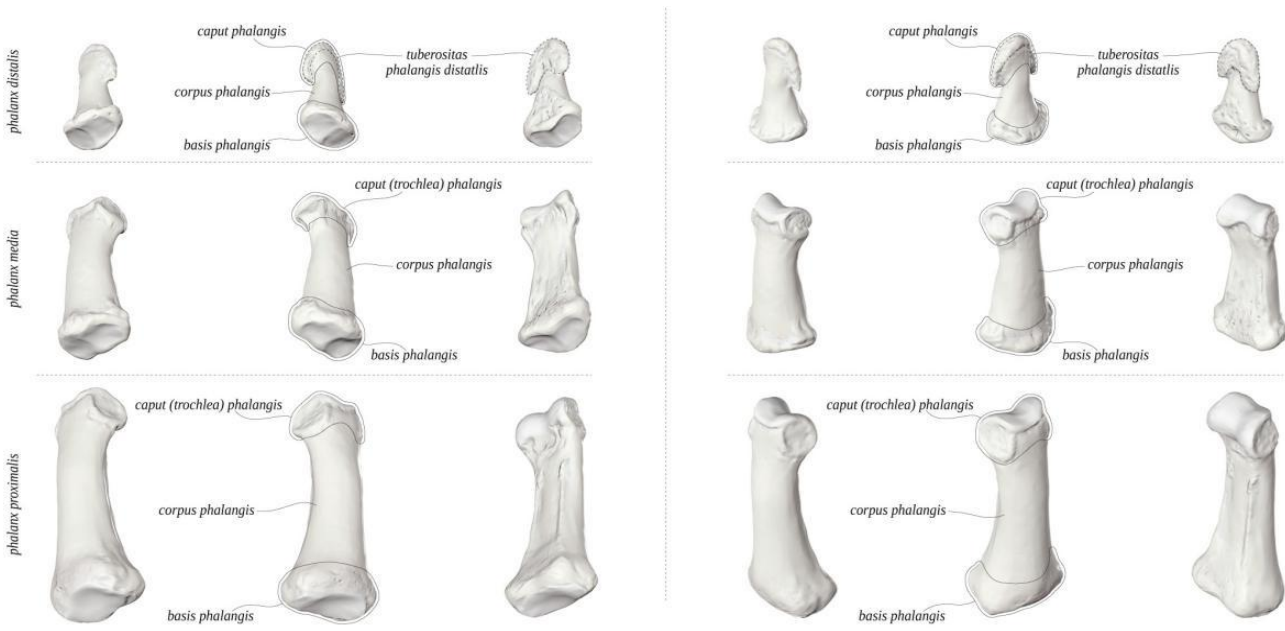

**V BOB OYOQ KAMARI SUYAKLARI
CHANOQ SUYAGINING TUZILISHI**

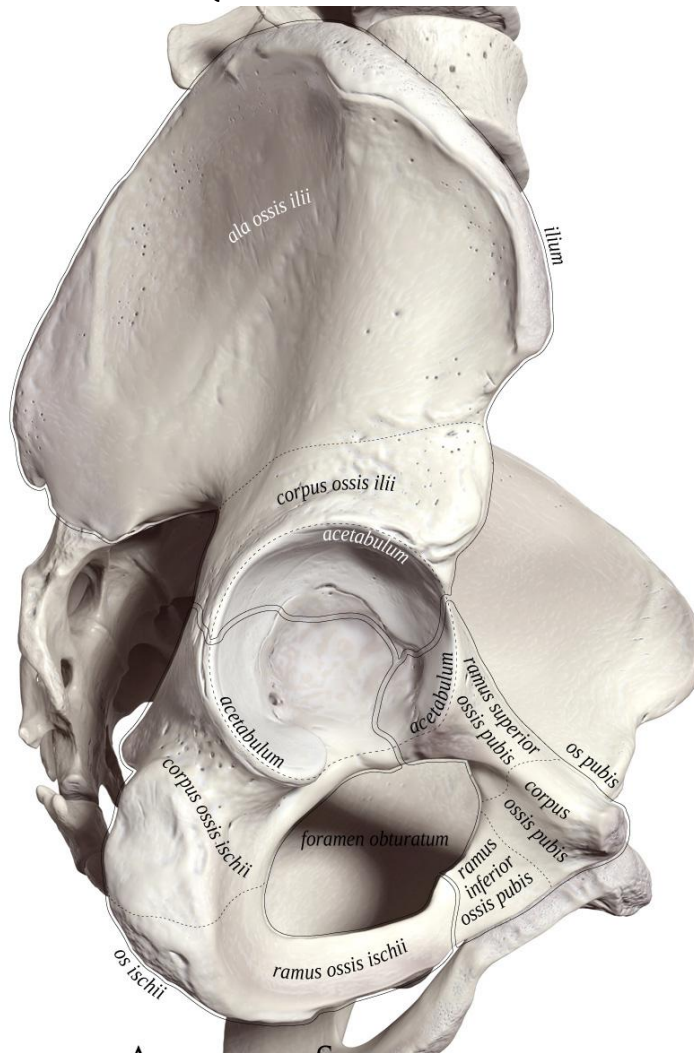

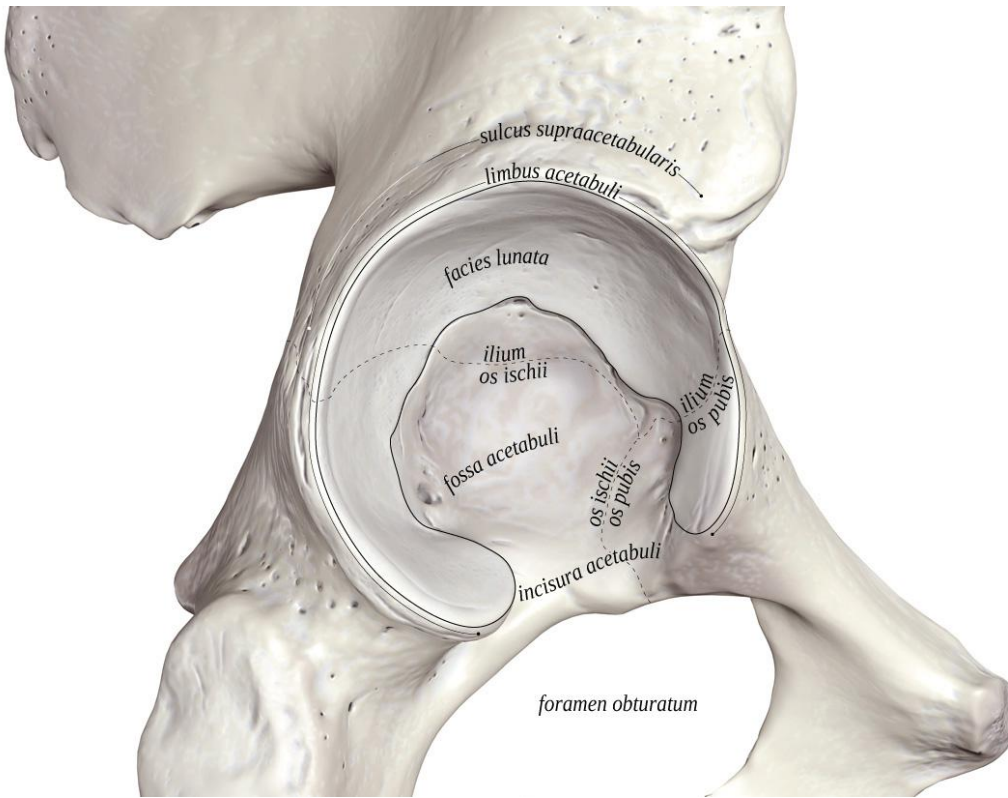

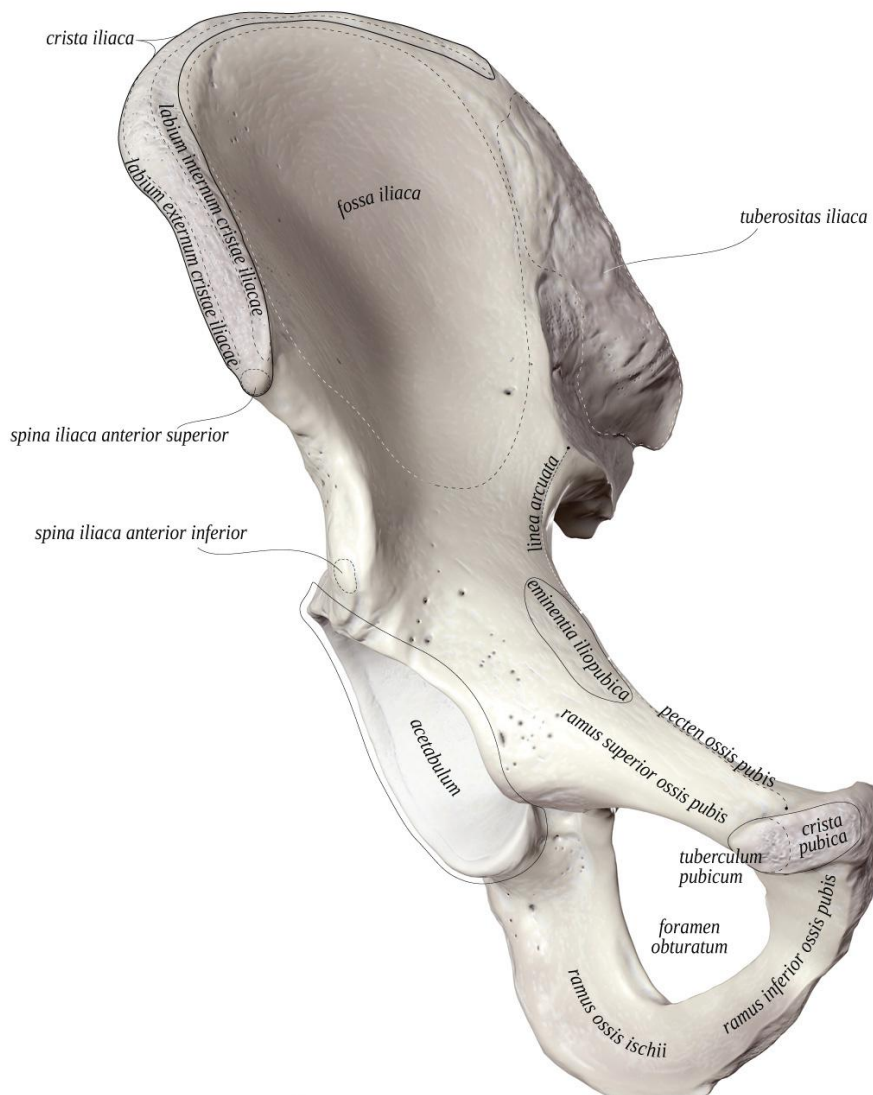

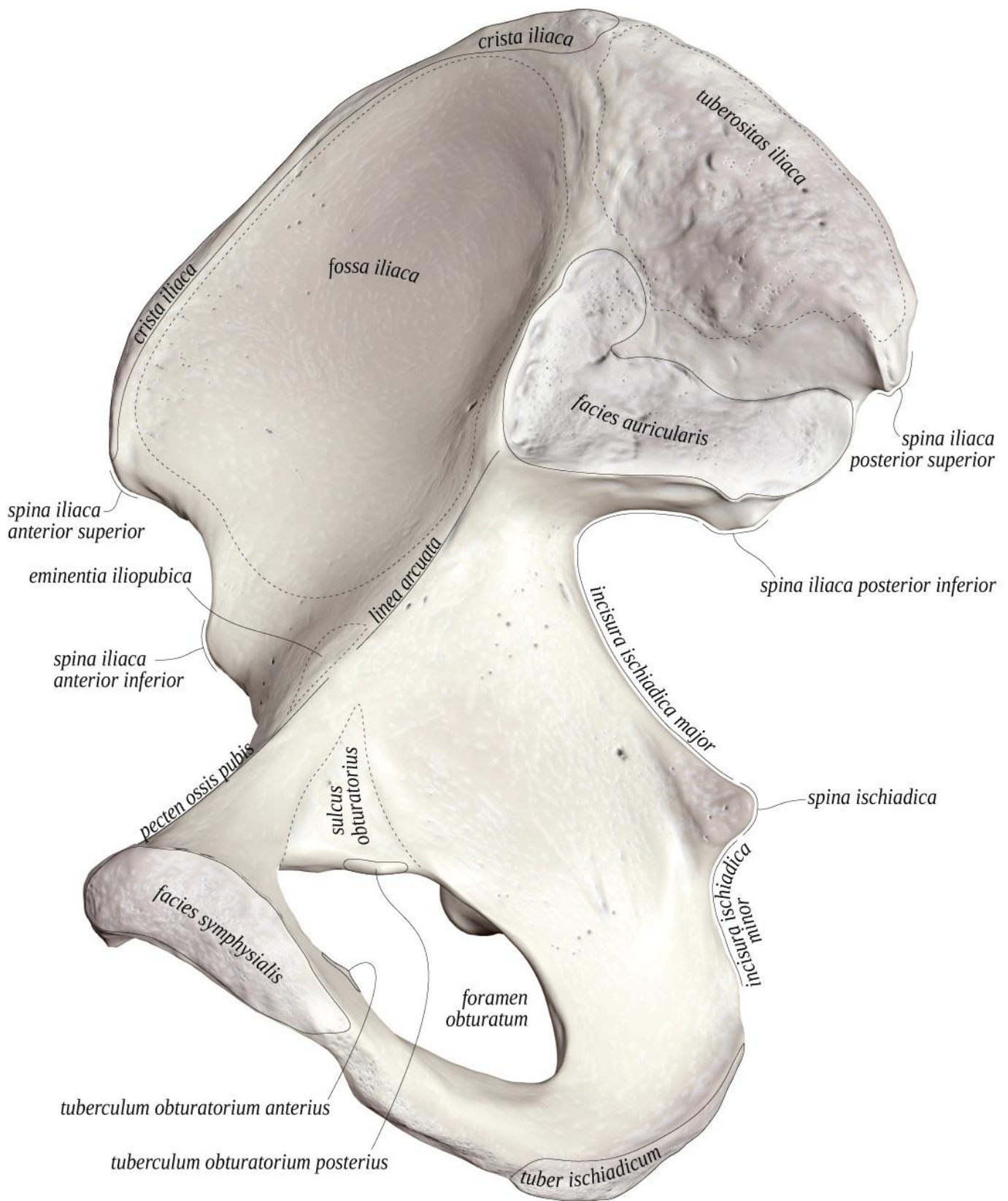

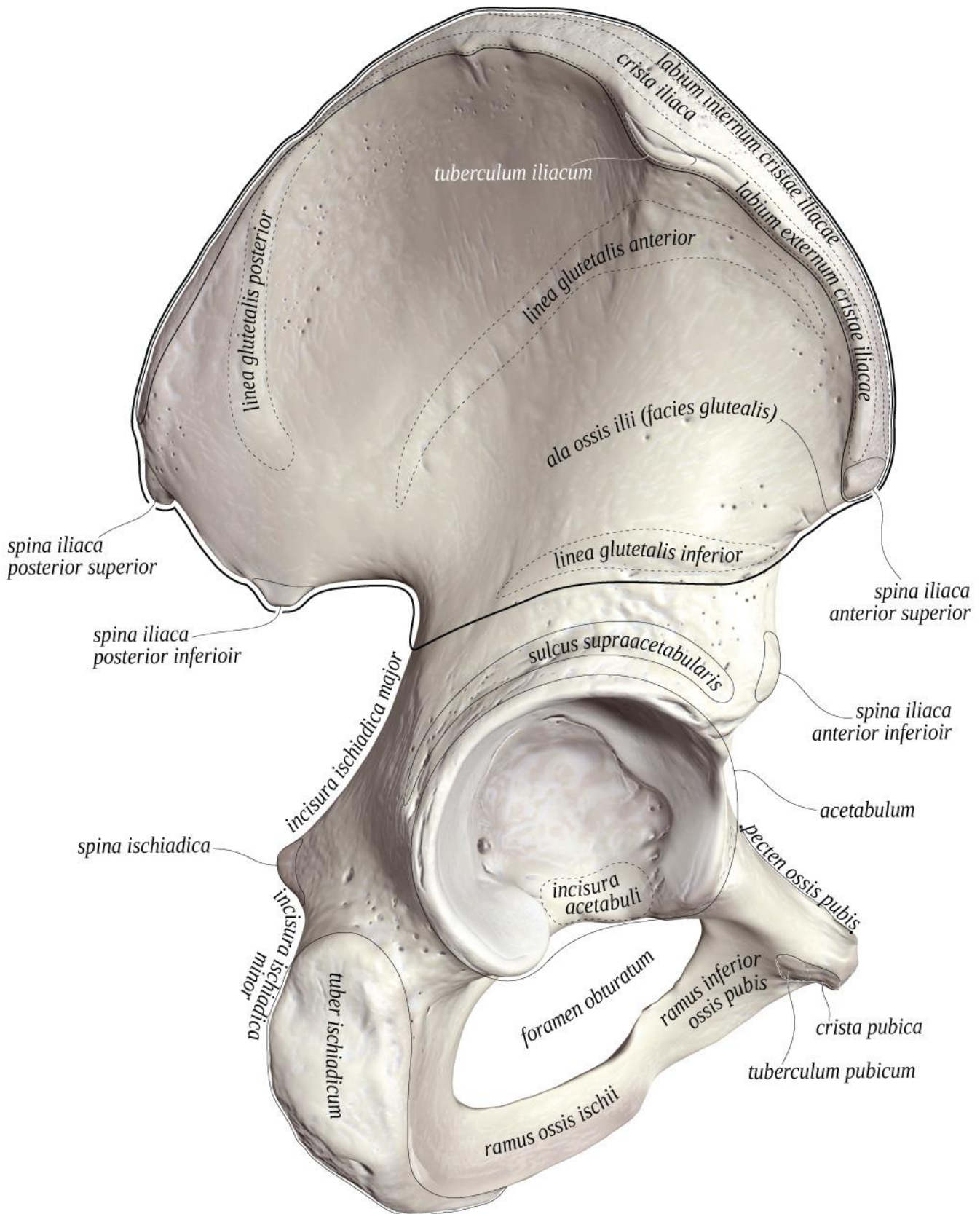

G'ulomov Iqboljon

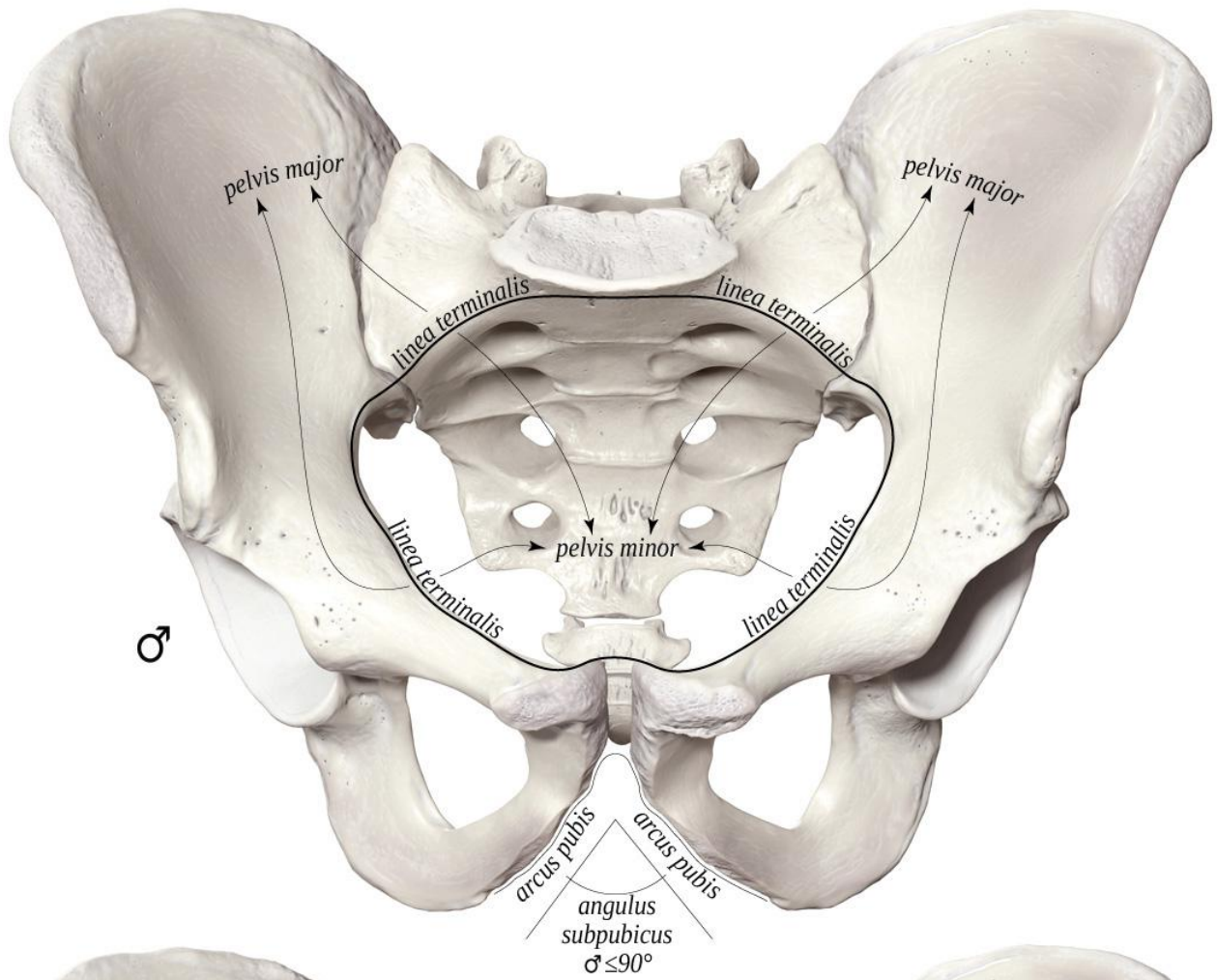

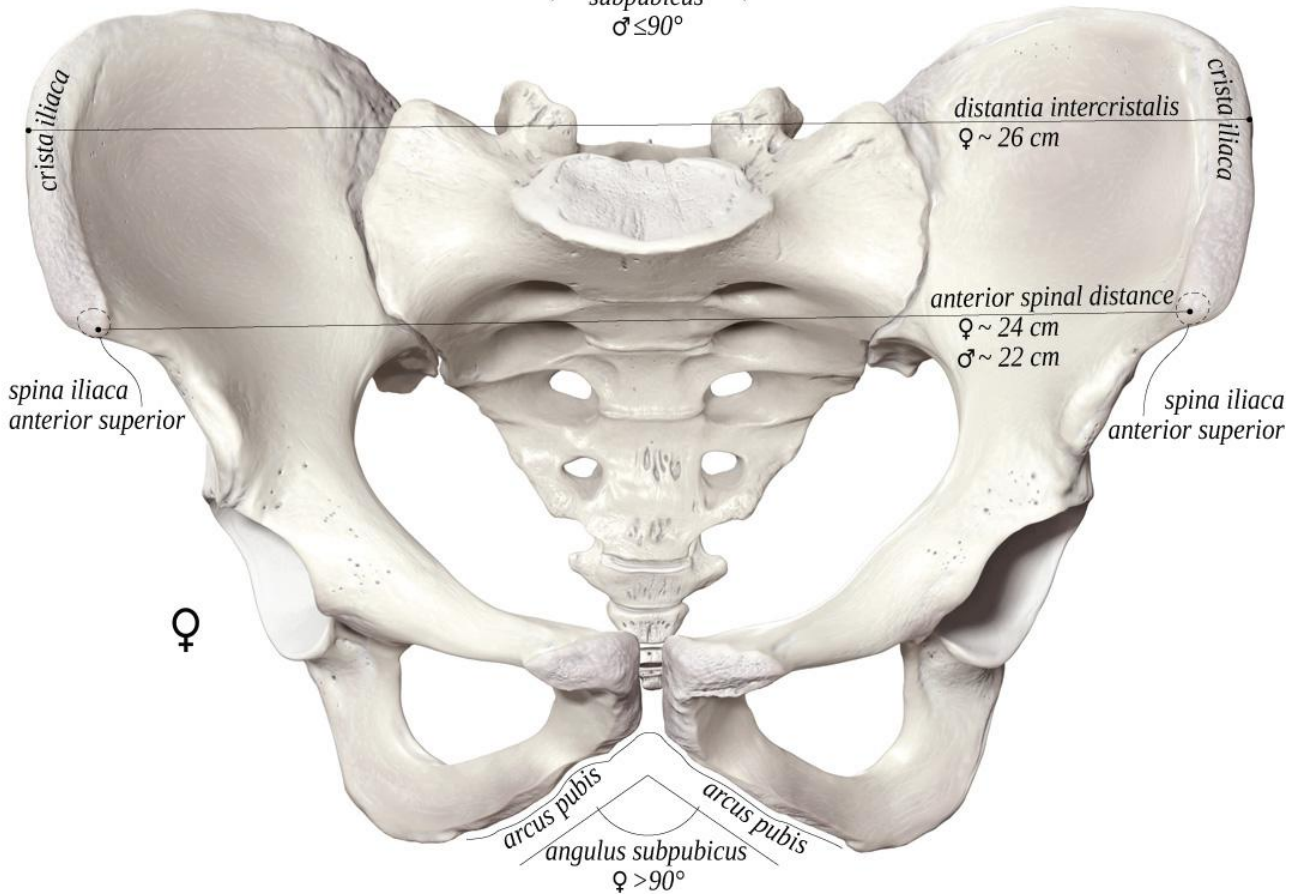

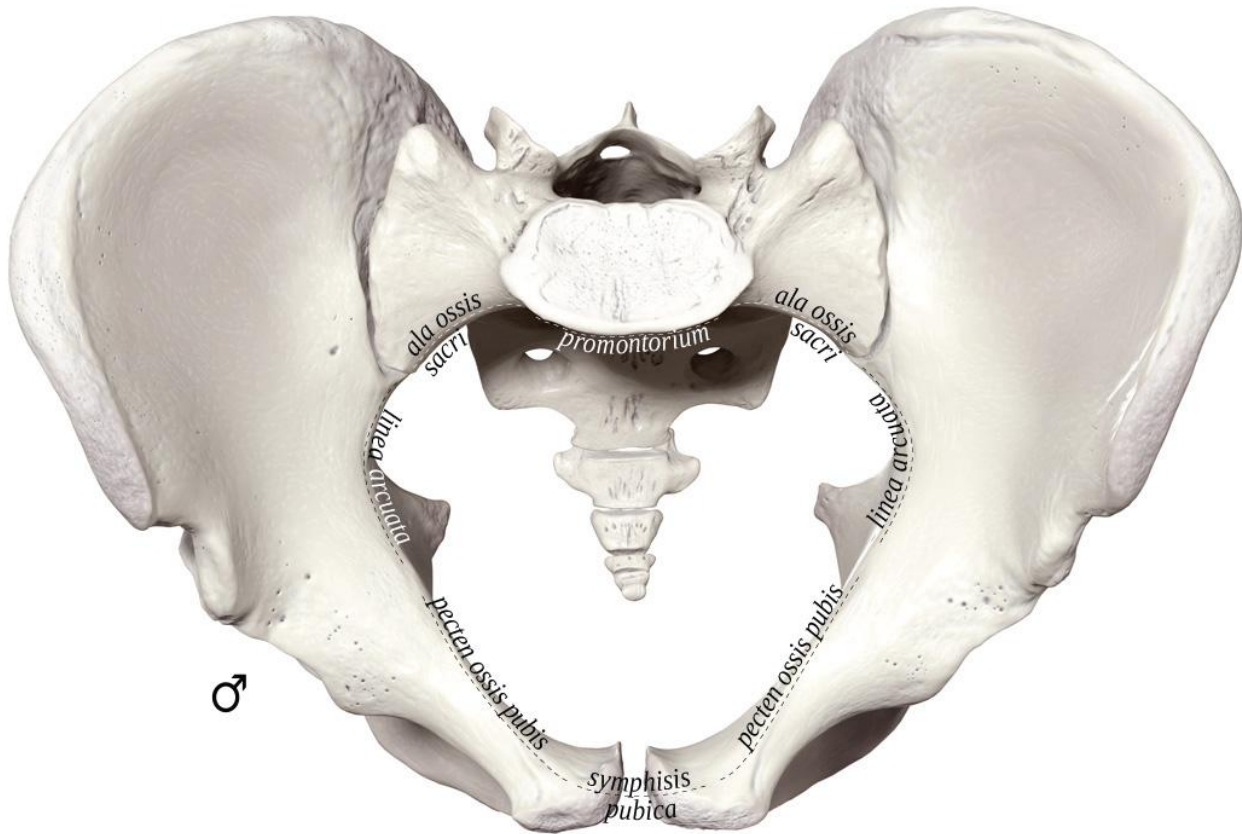

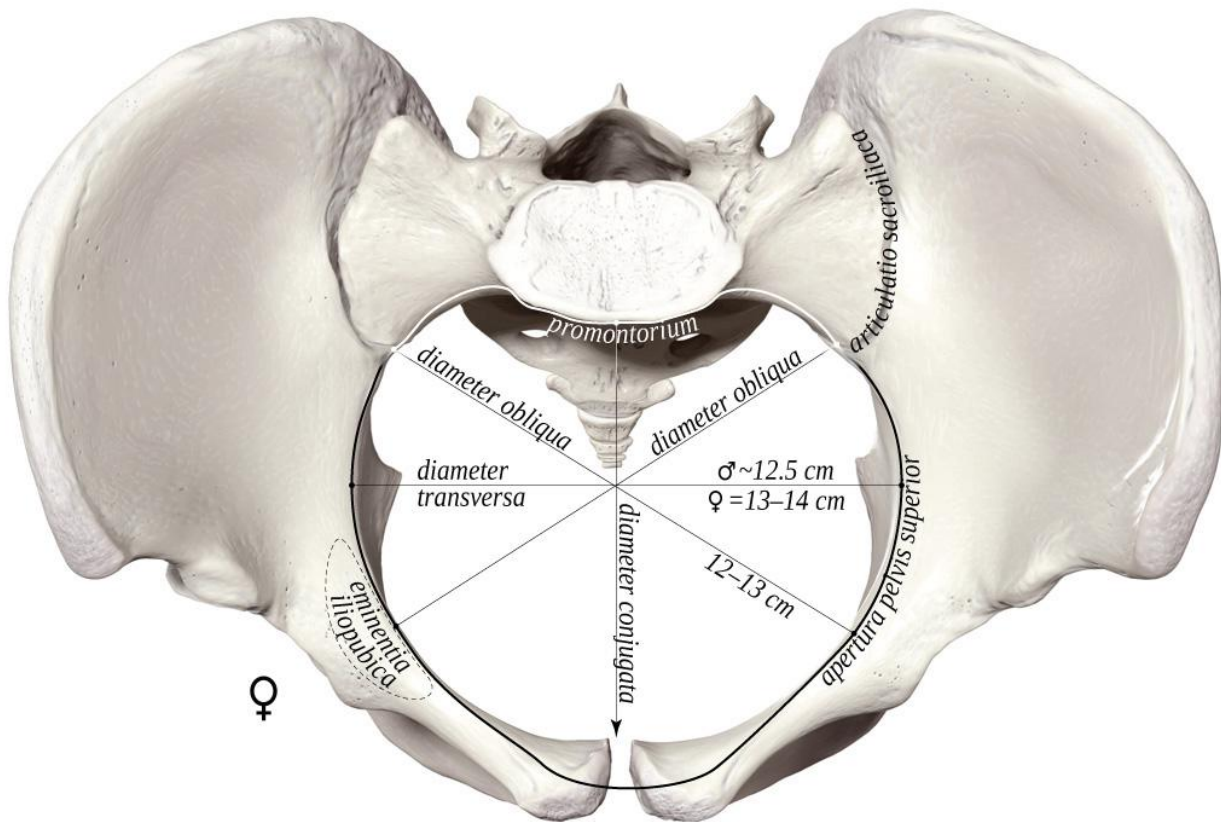

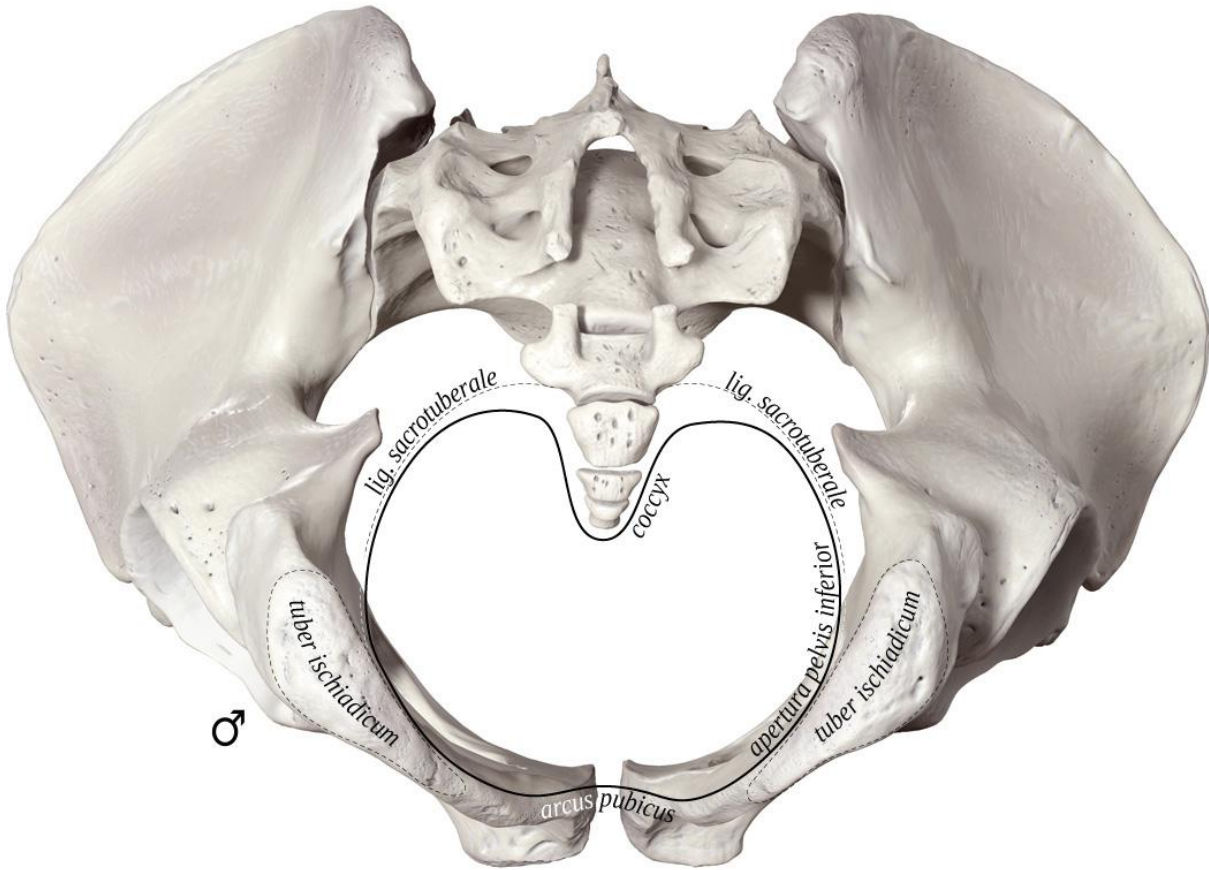

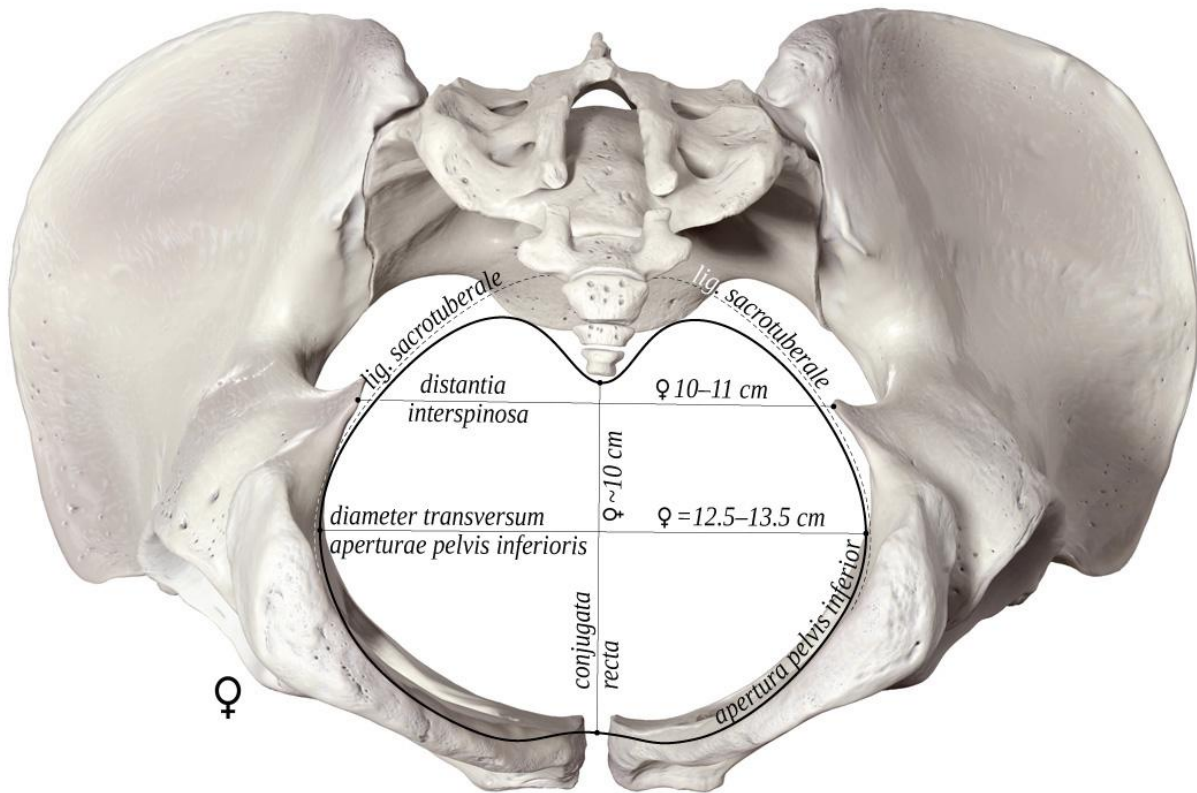

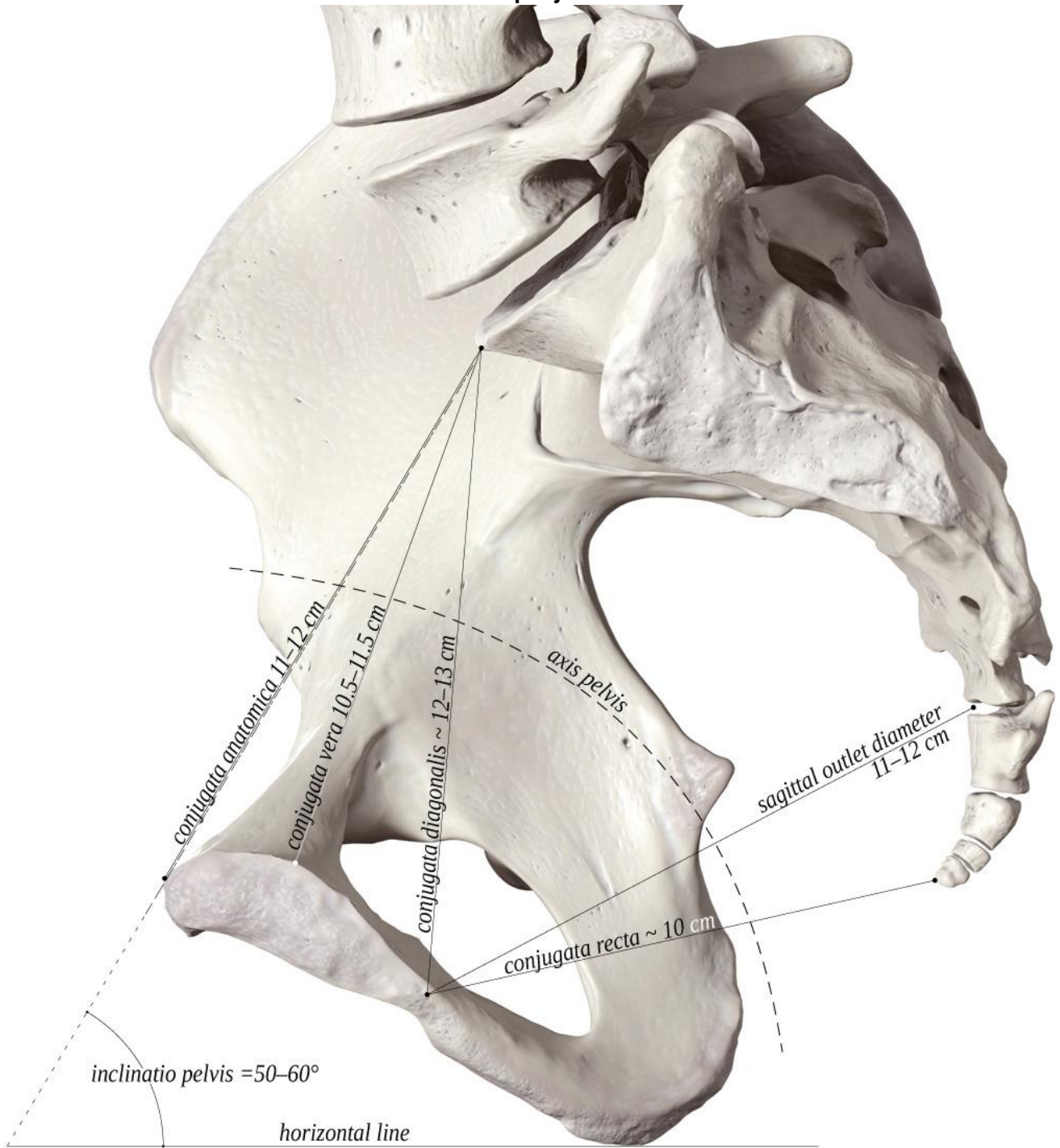

VI BOB OYOQNING ERKIN SUYAKLARI
SON SUYAGINING TUZILISHI

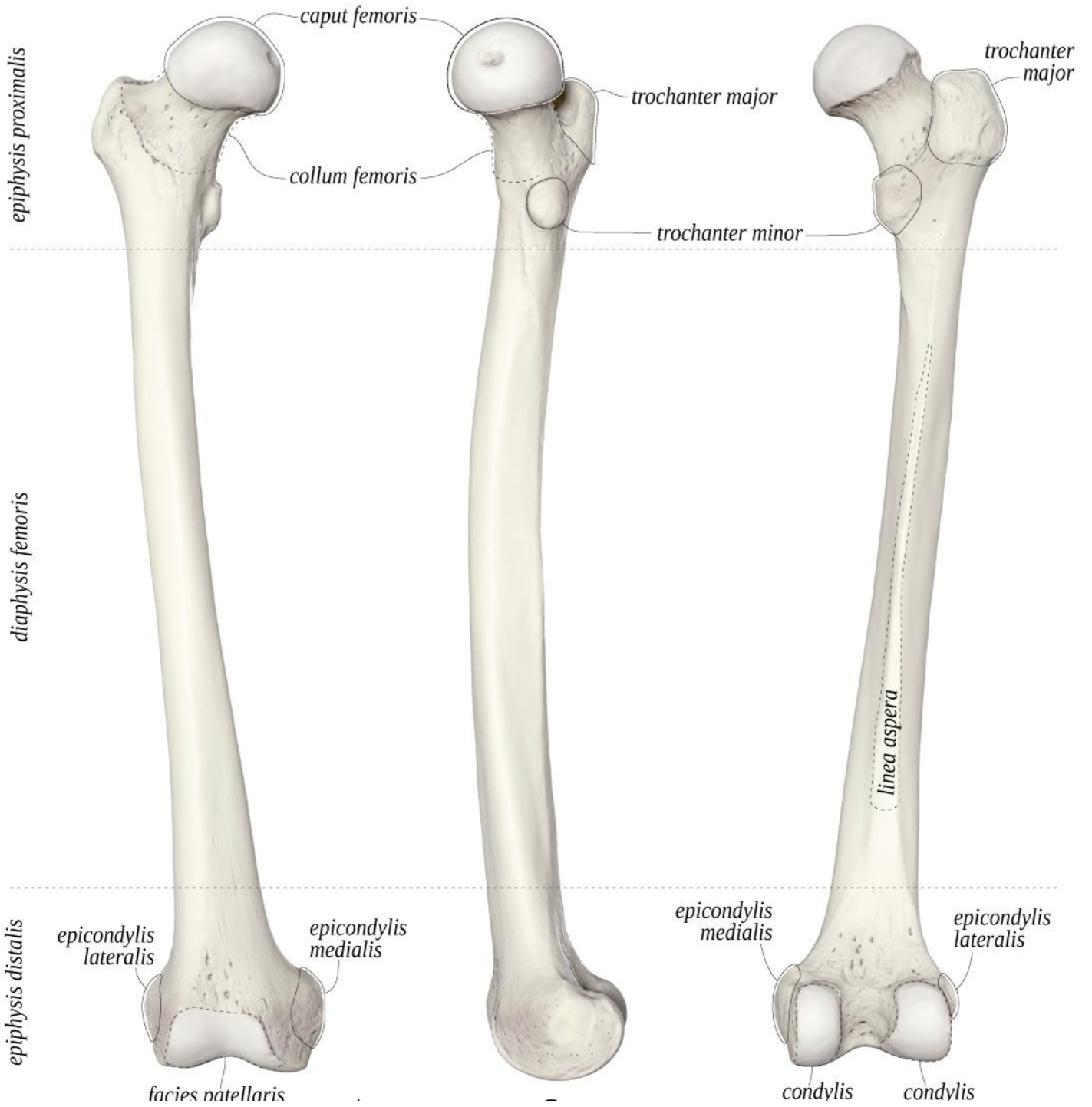

G'ulomov Iqboljon

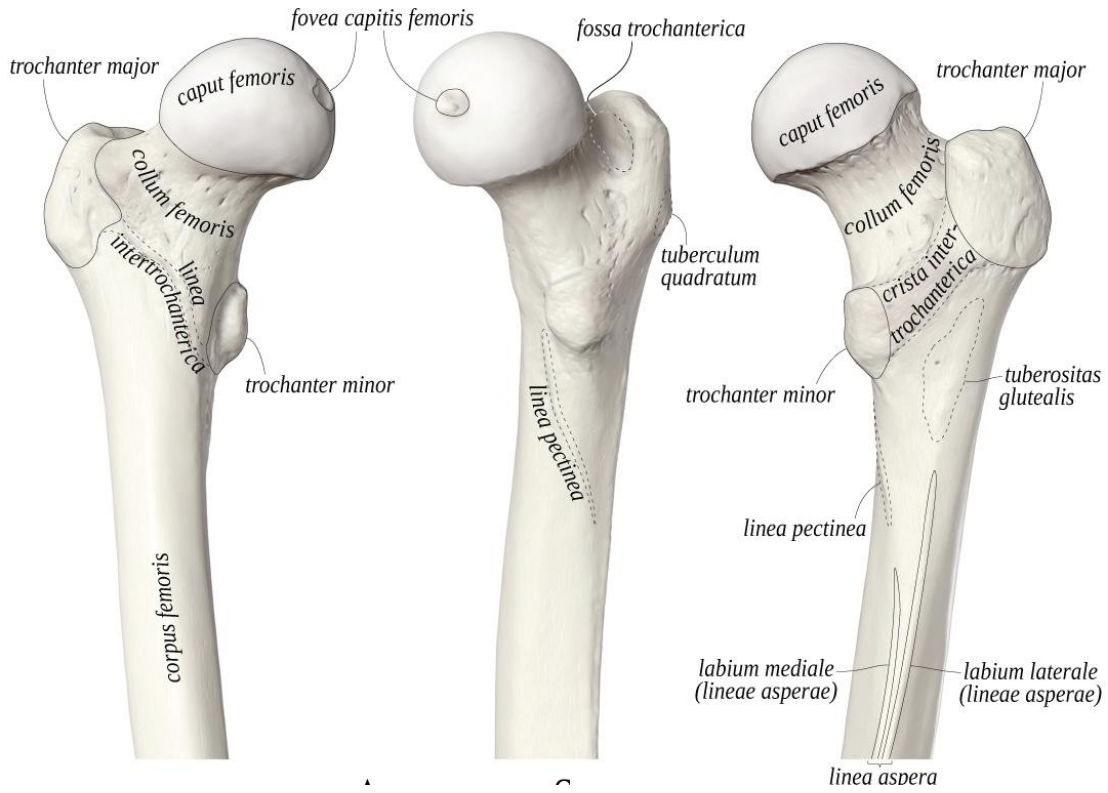

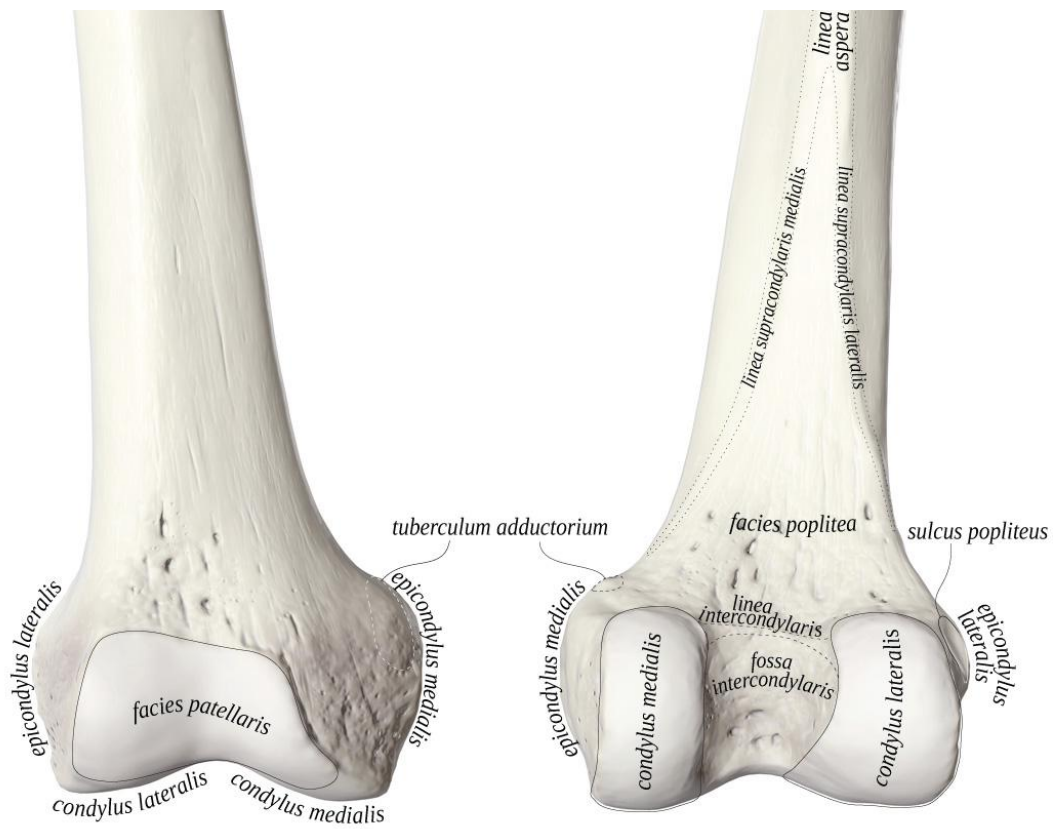

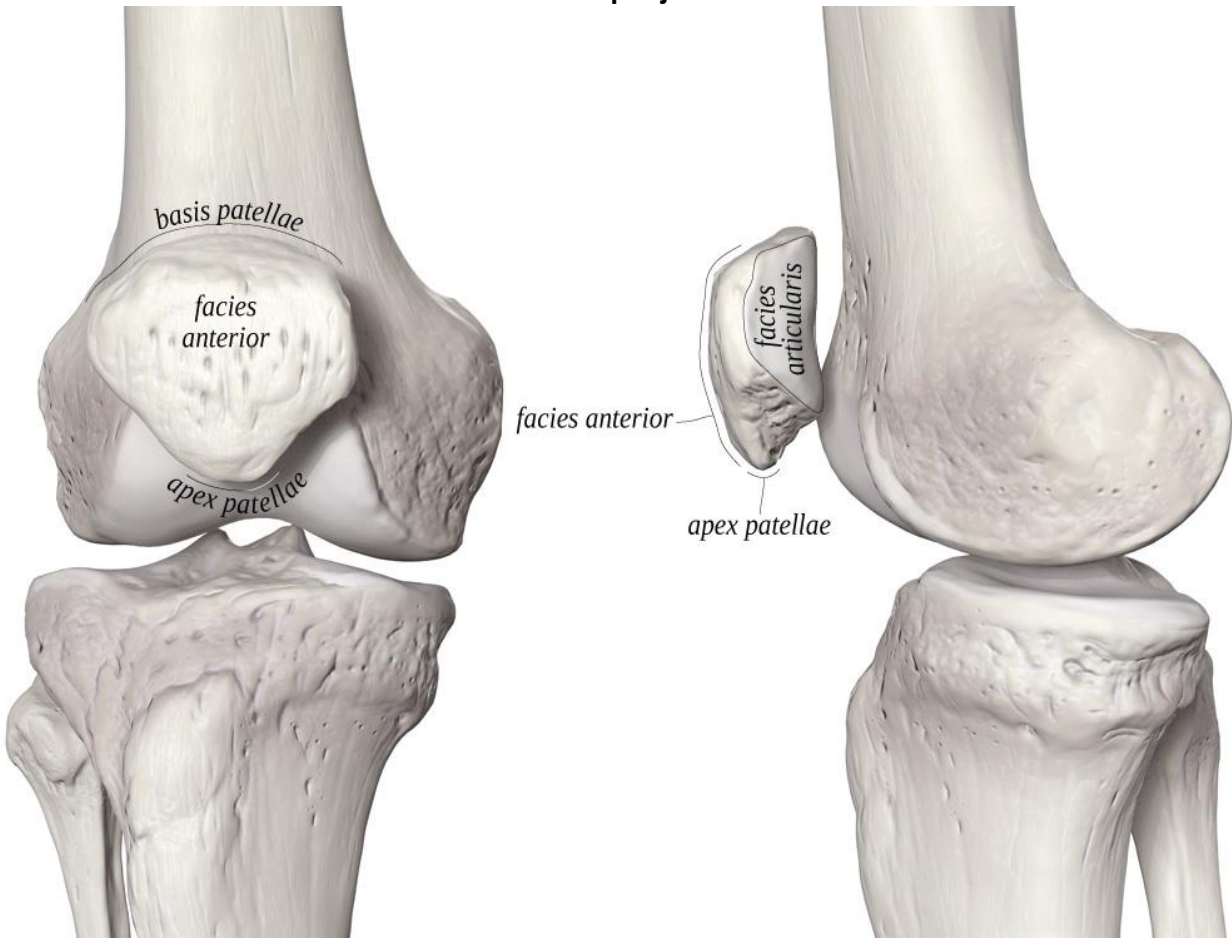

KATTA BOLDIR SUYAGINING TUZILISHI



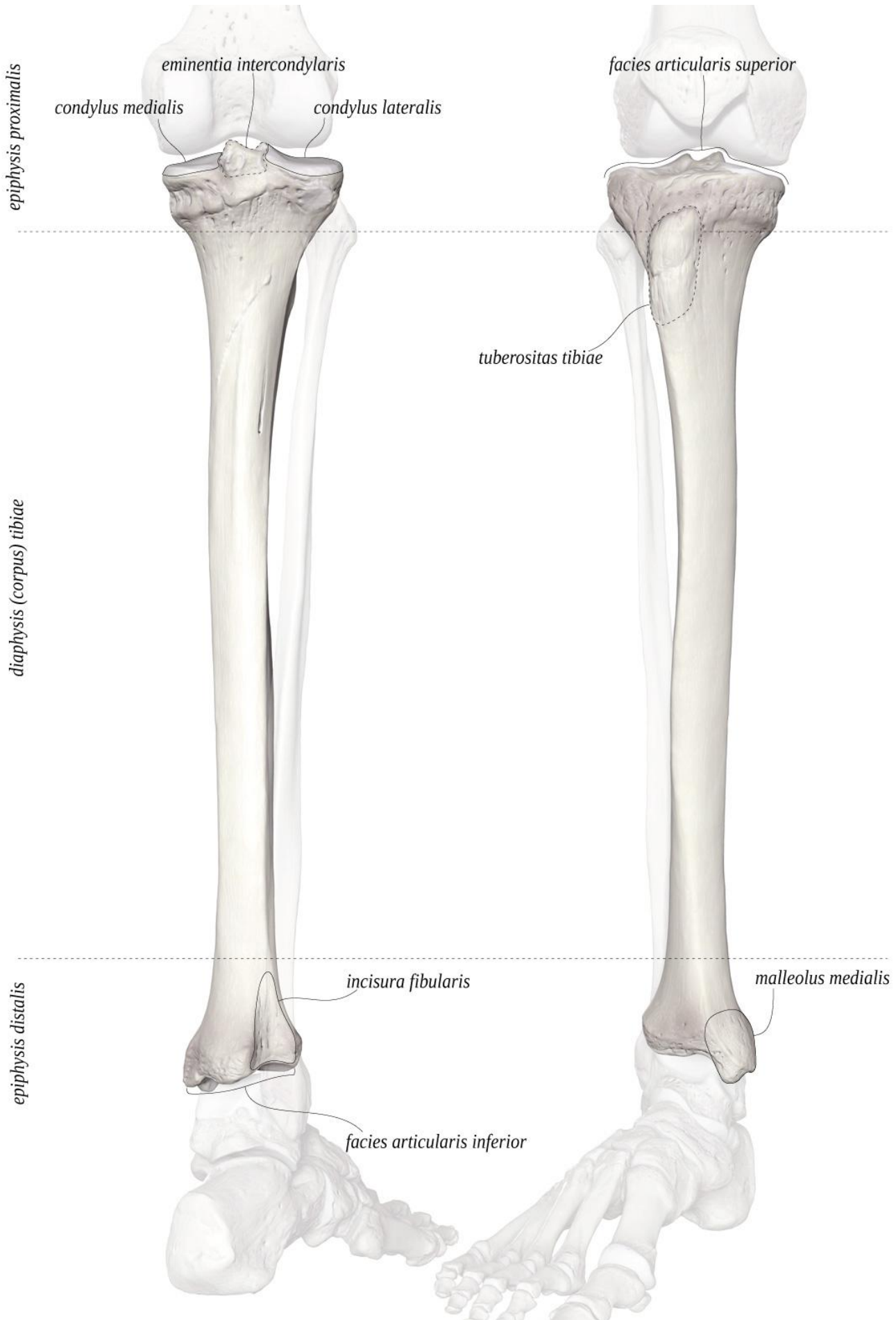

G'ulomov Iqboljon

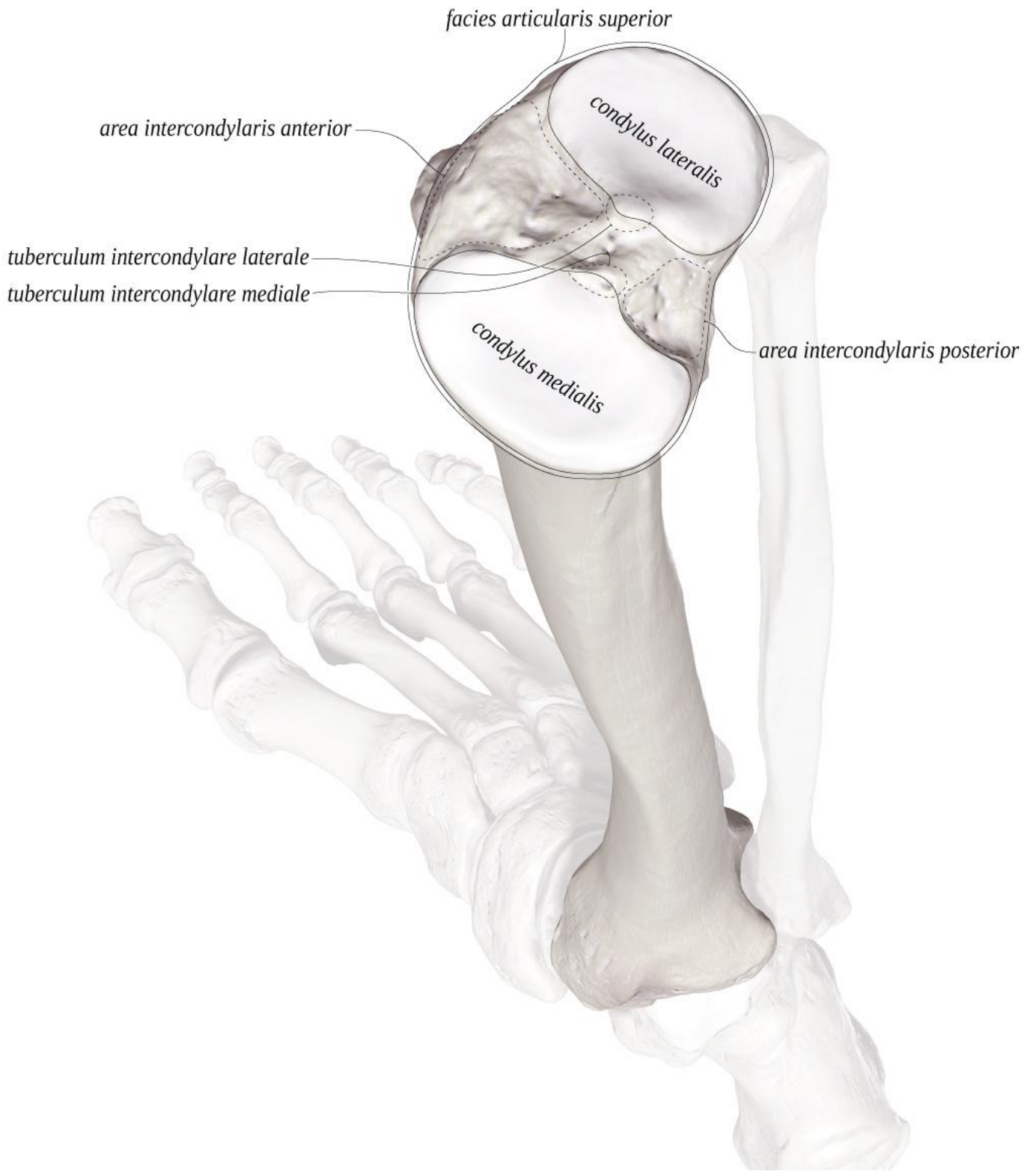

G'ulomov Iqboljon

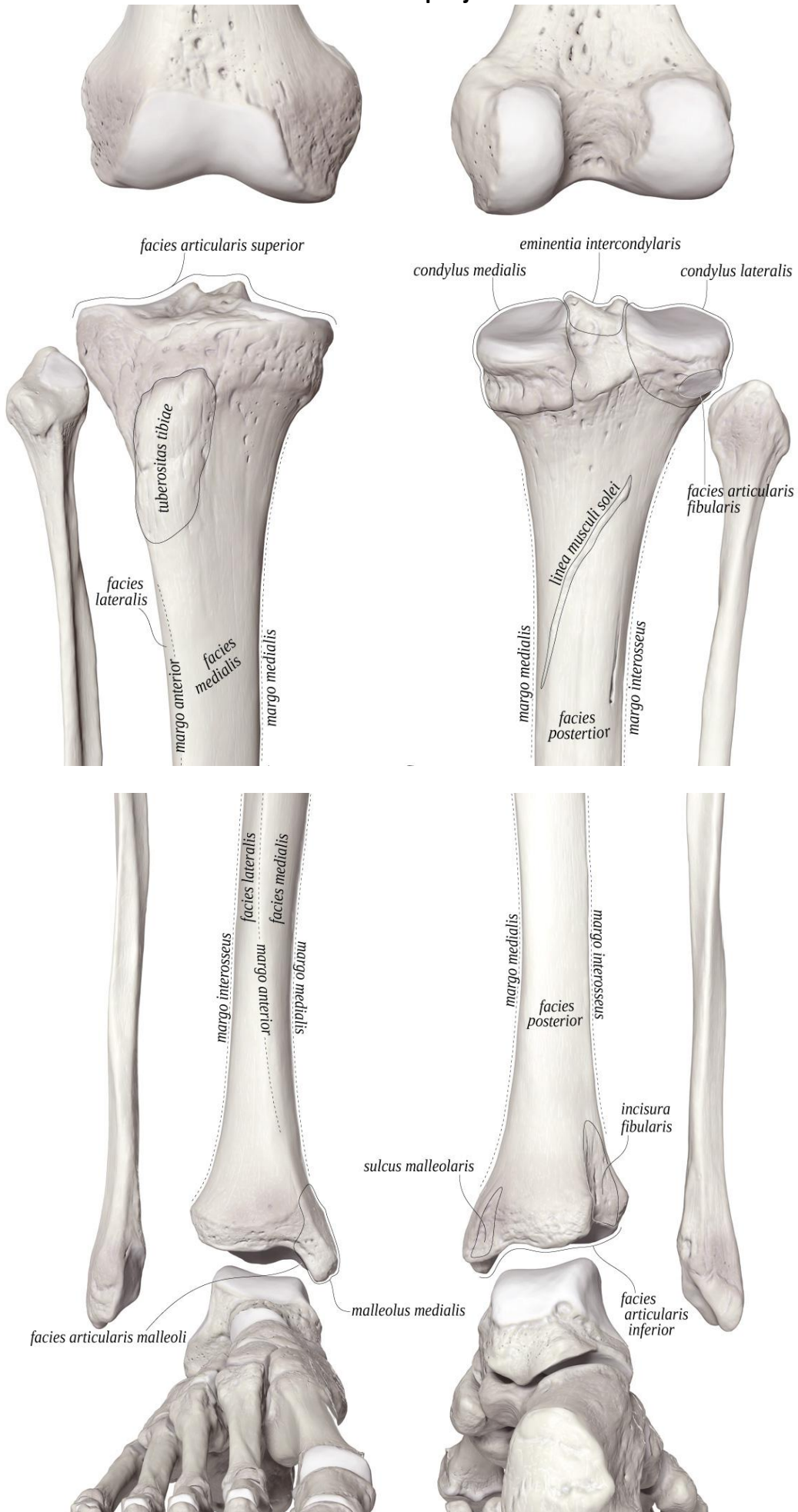

G'ulomov Iqboljon
KICHIK BOLDIR SUYAGINING TUZILISHI





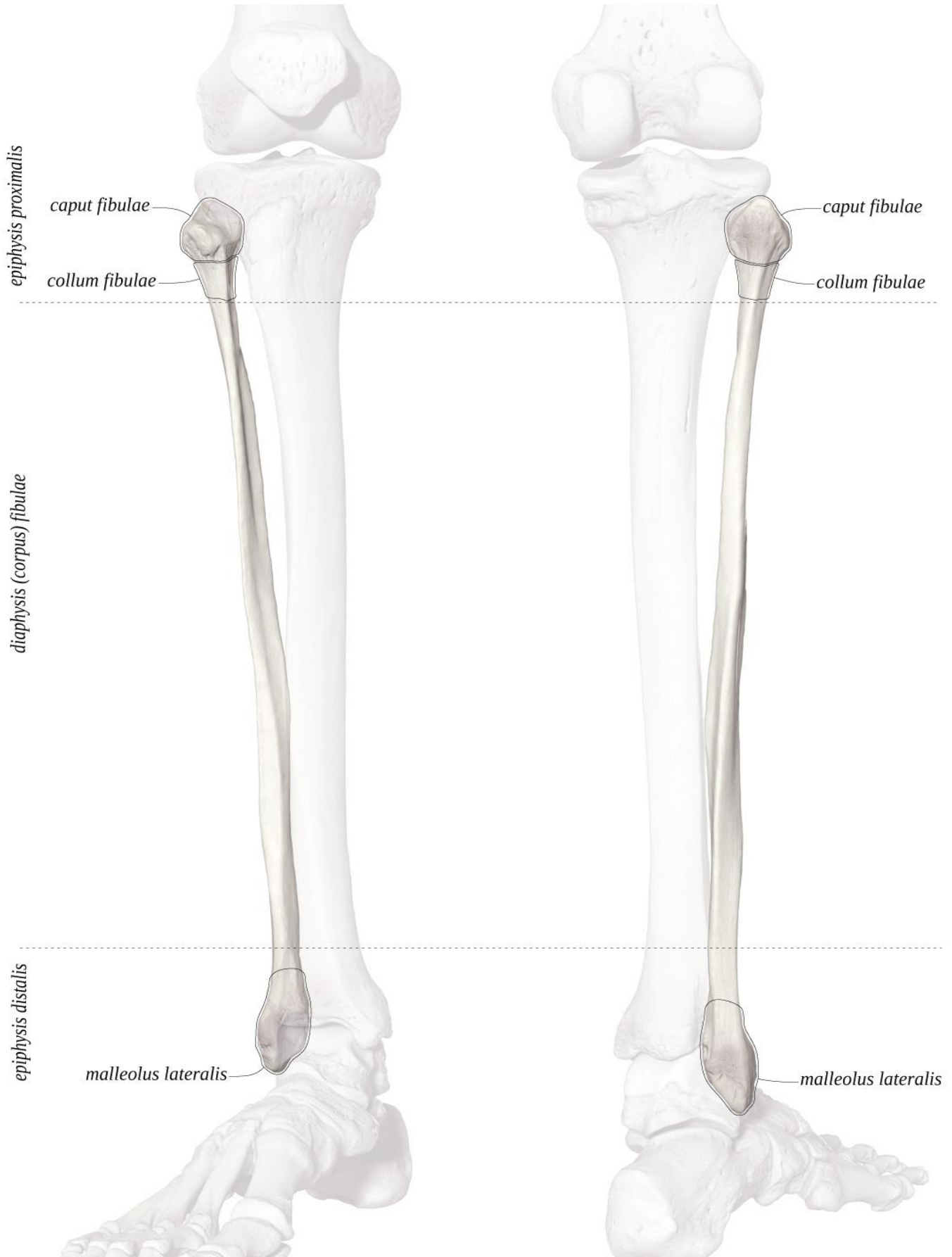

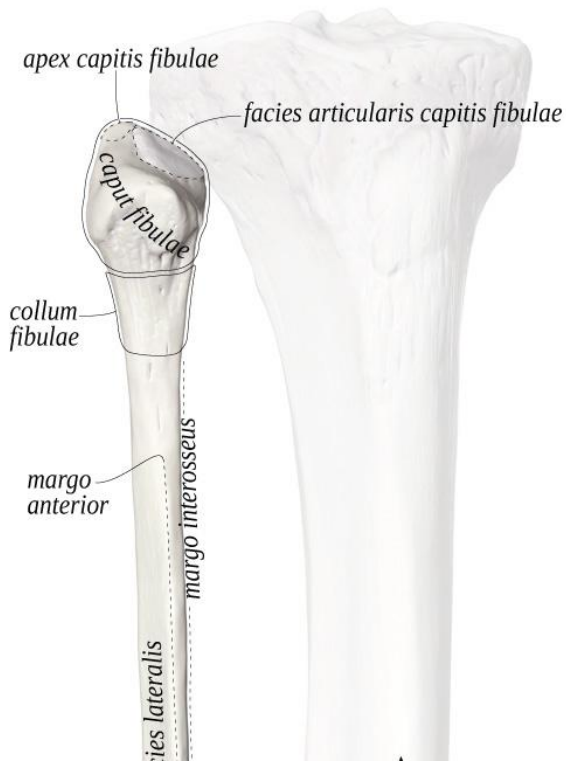

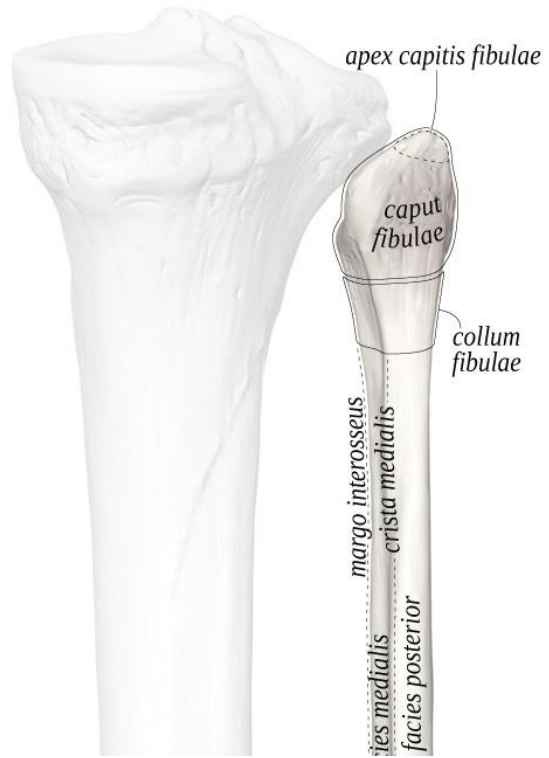

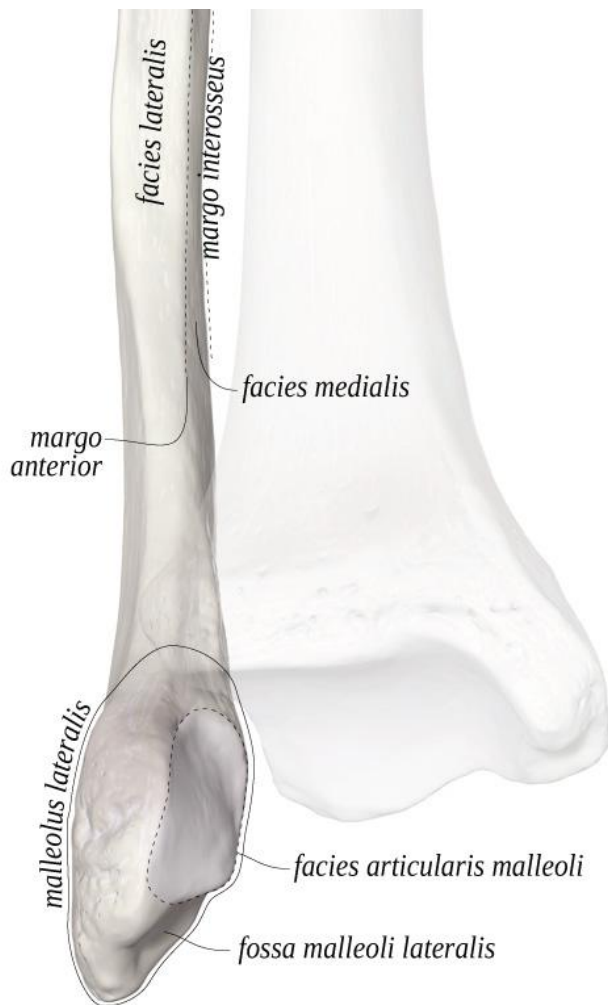

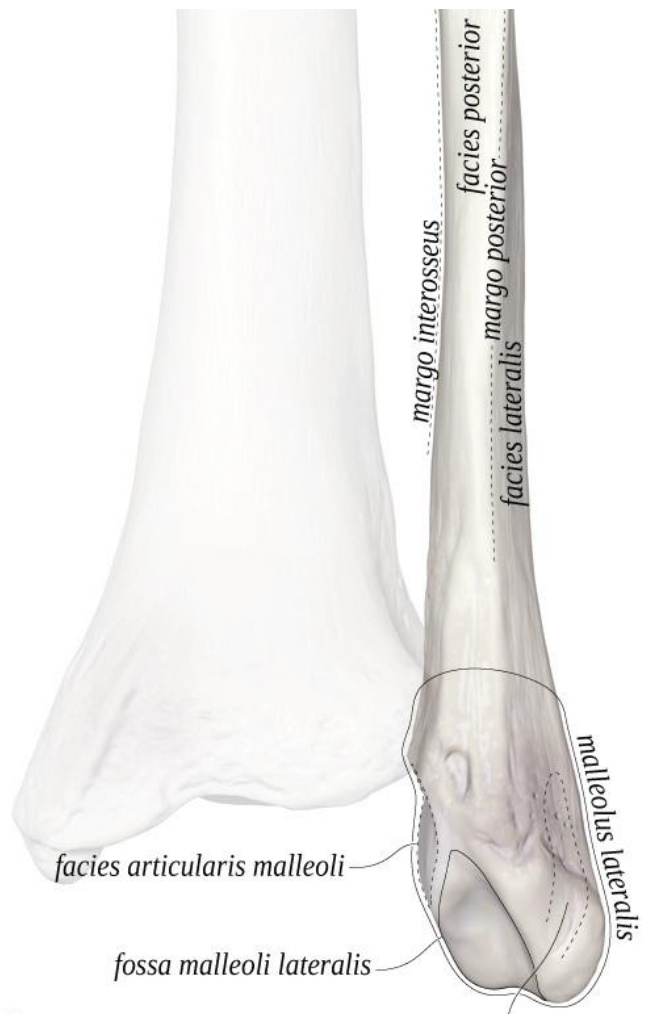

G'ulomov Iqboljon
OYOQ KAFTI SUYAGLARINING TUZILISHI





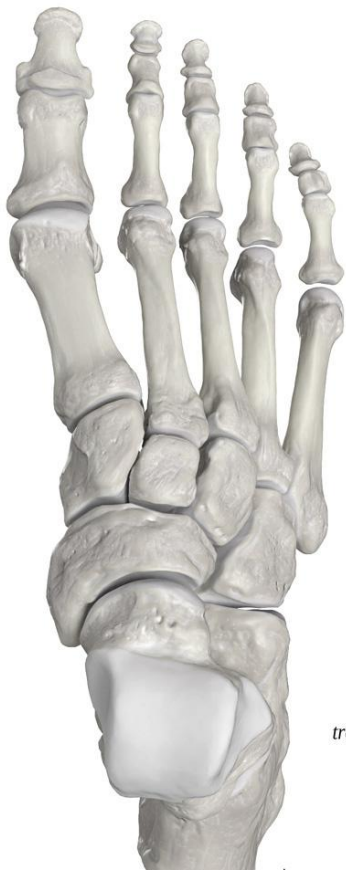

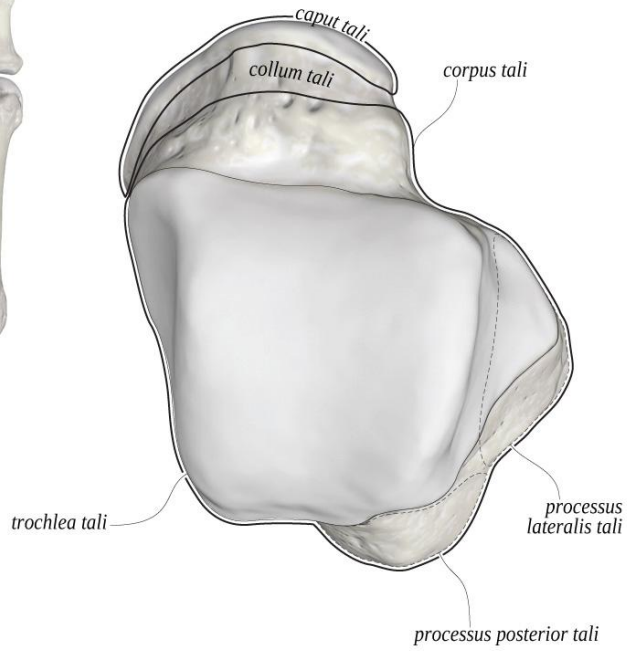

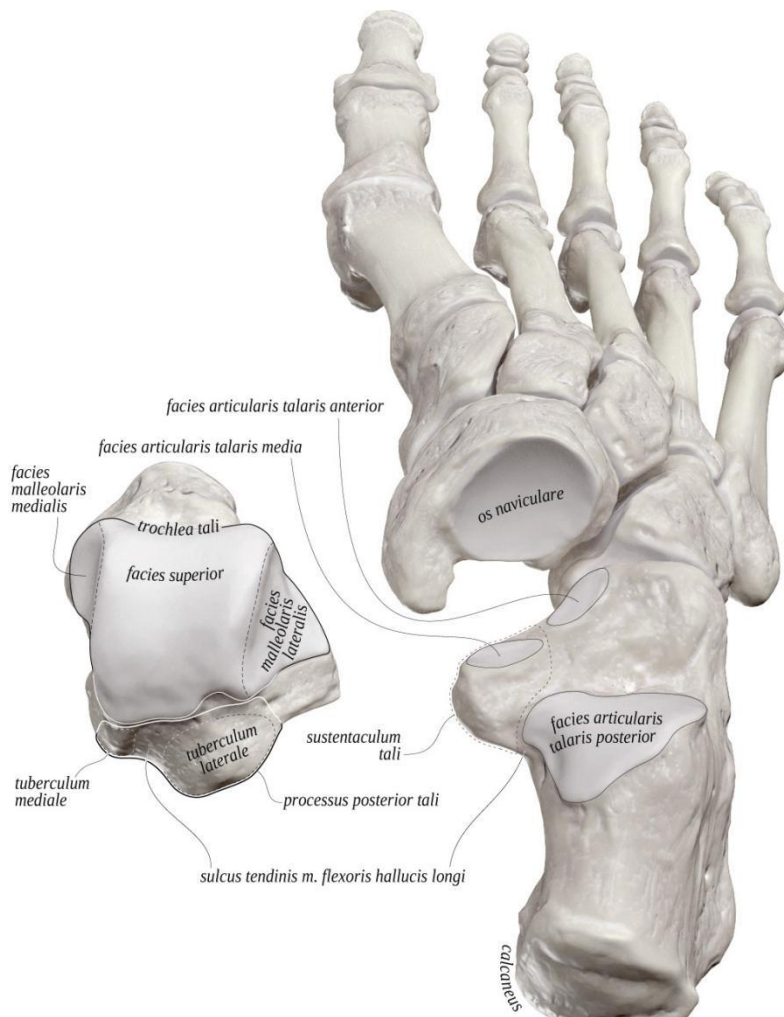

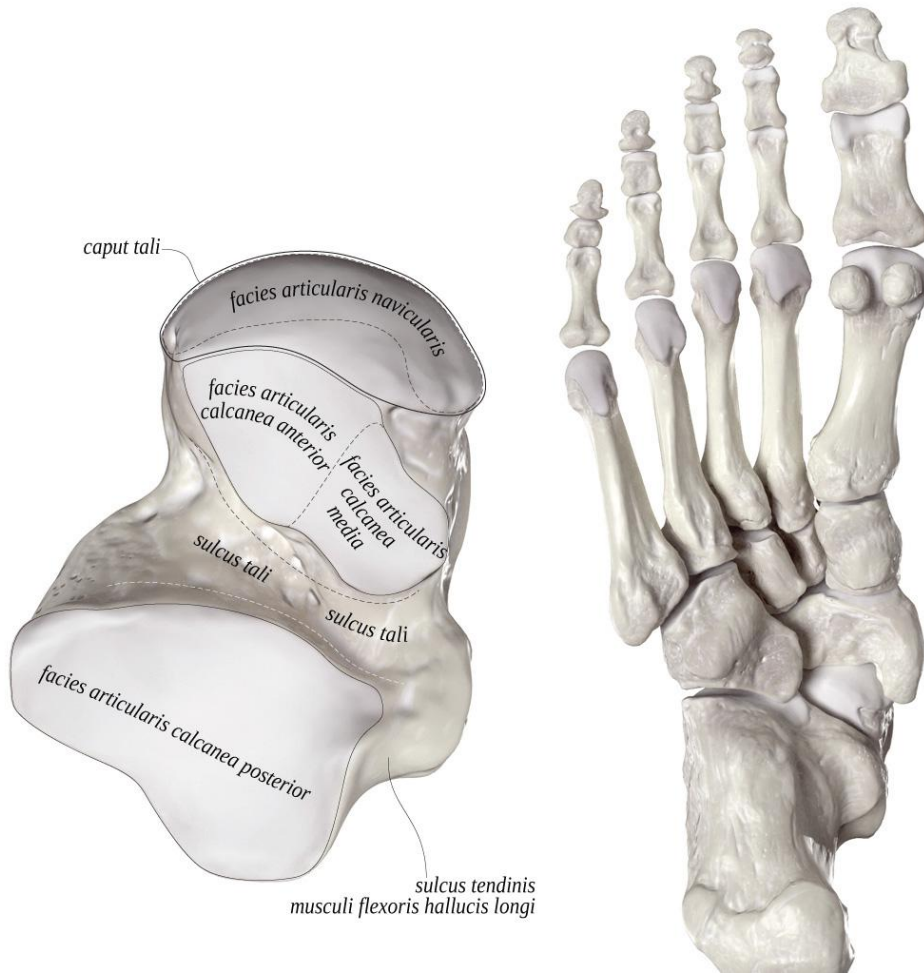

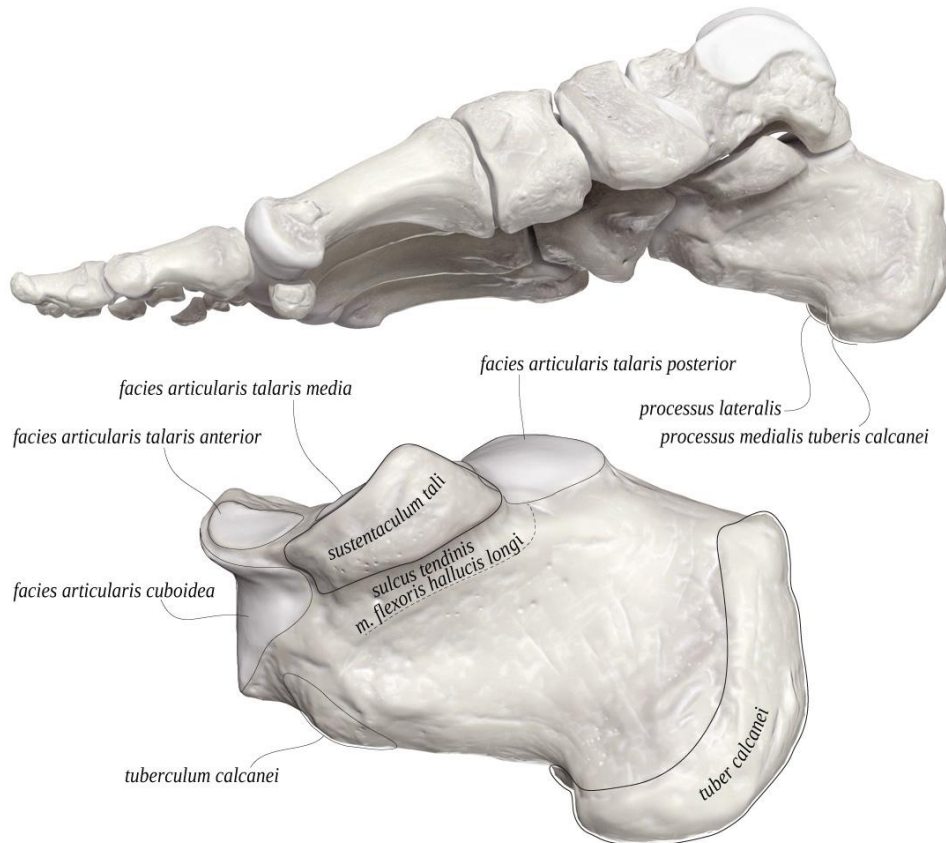

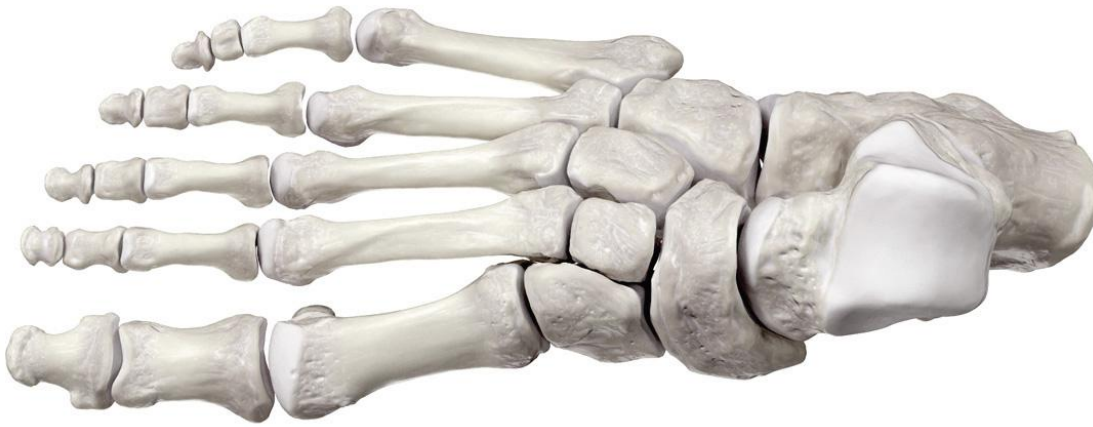

facies articularis cuboidea

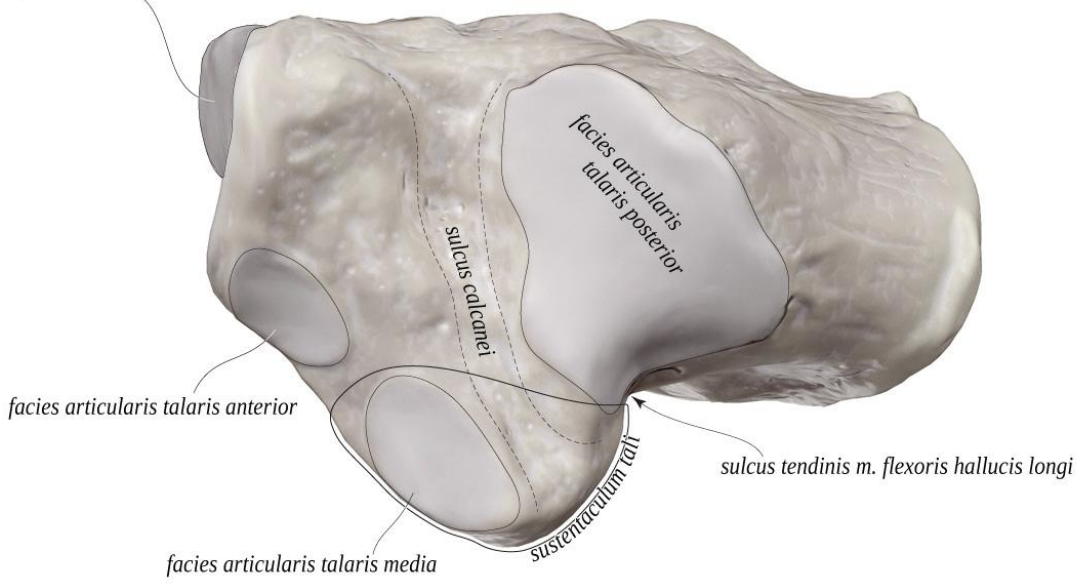

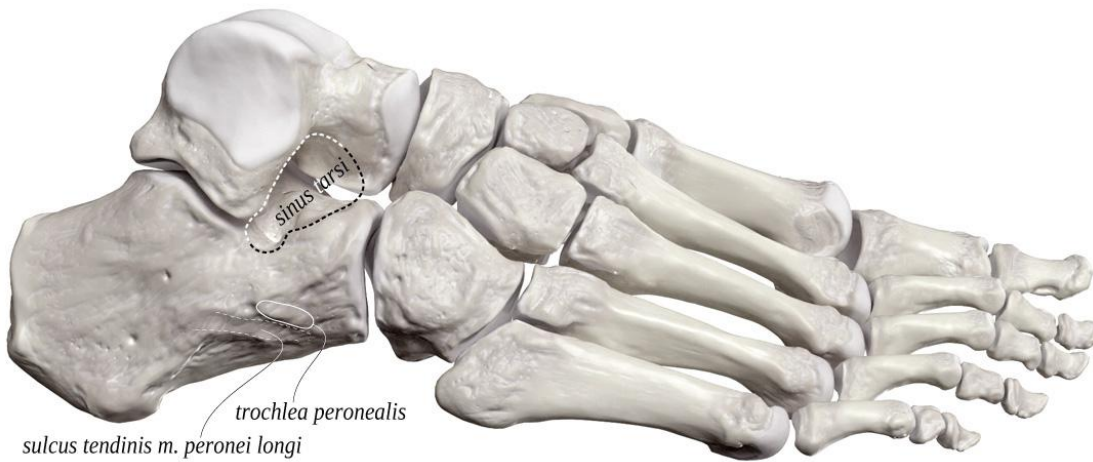

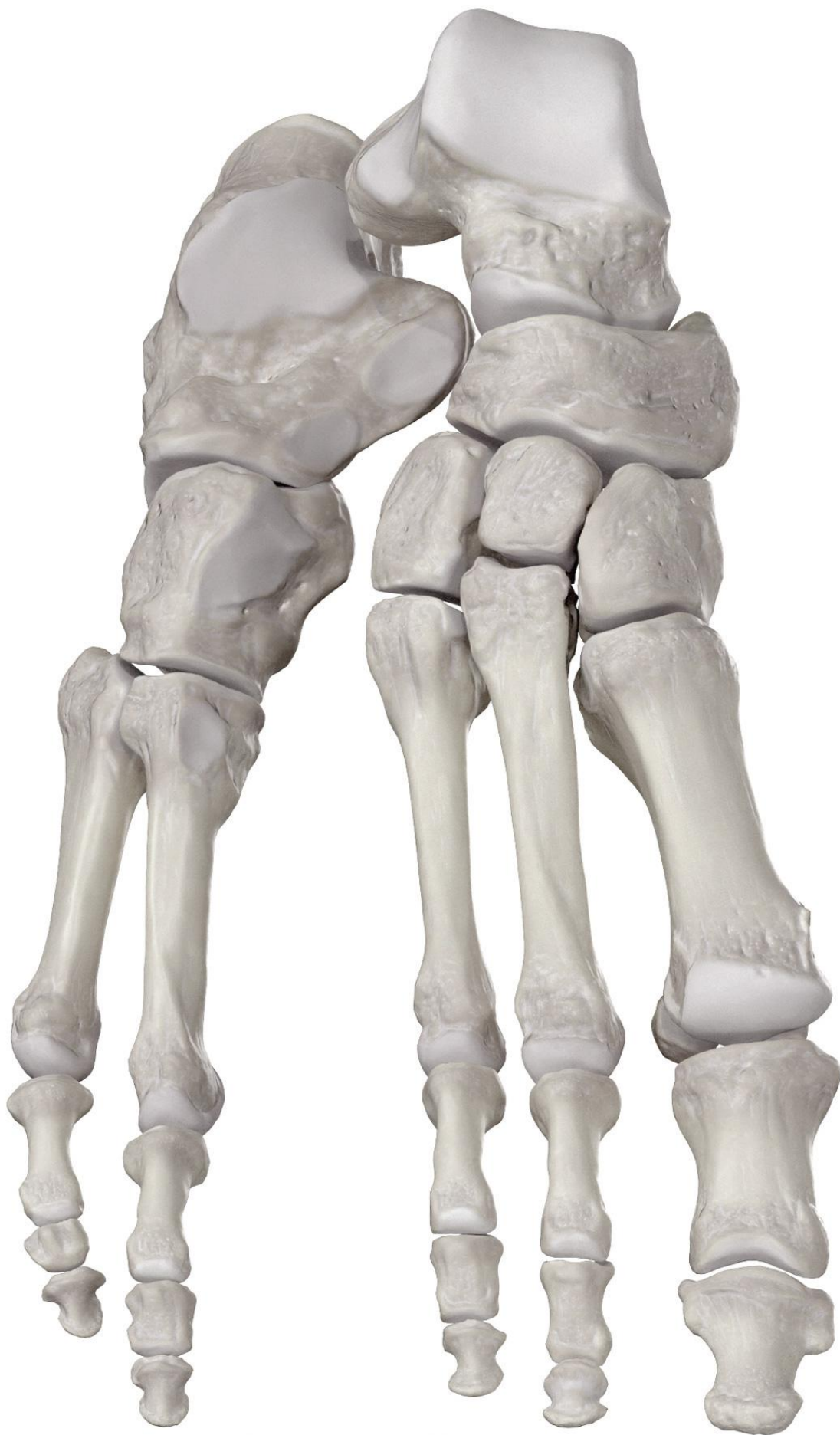

G'ulomov Iqboljon

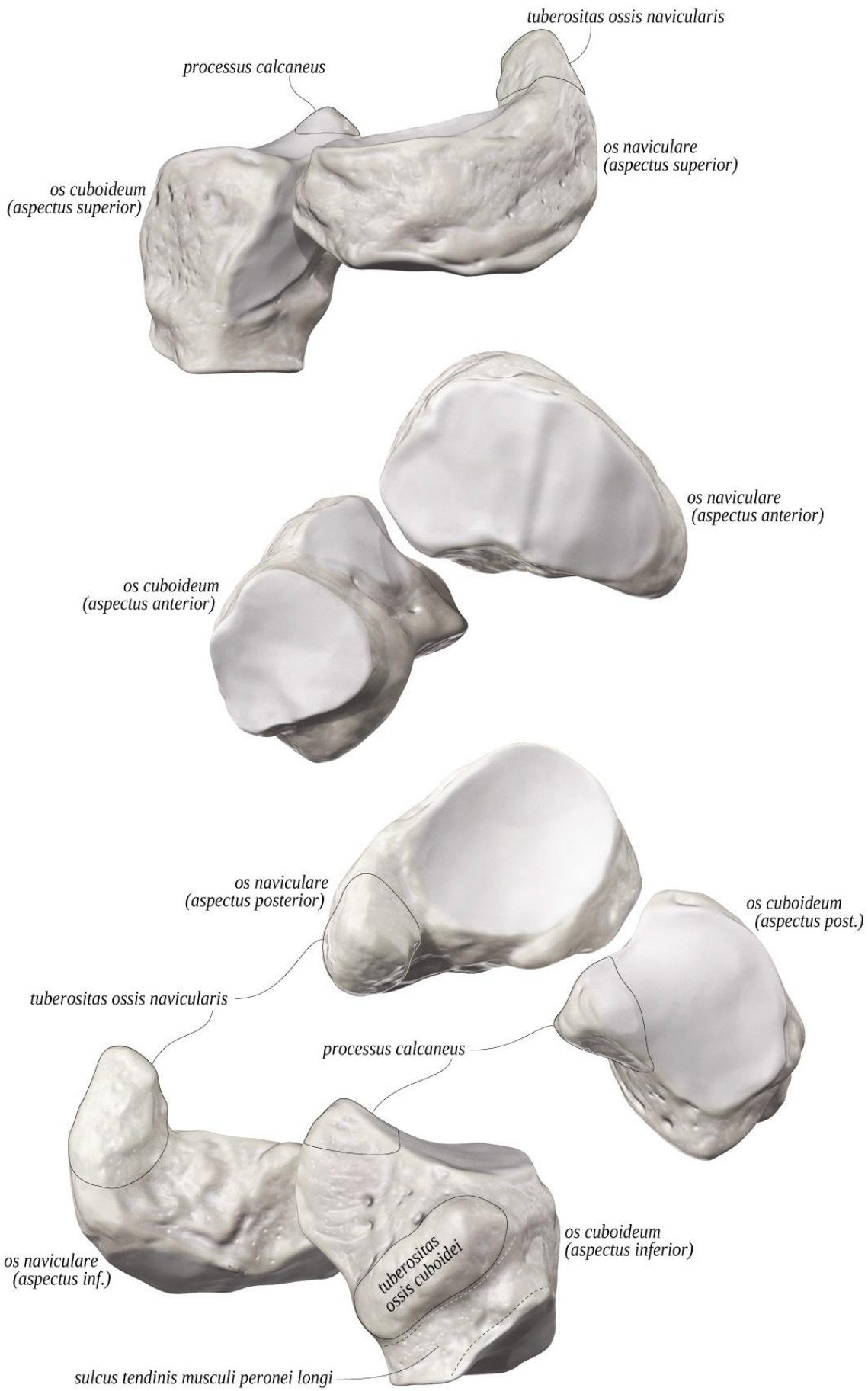

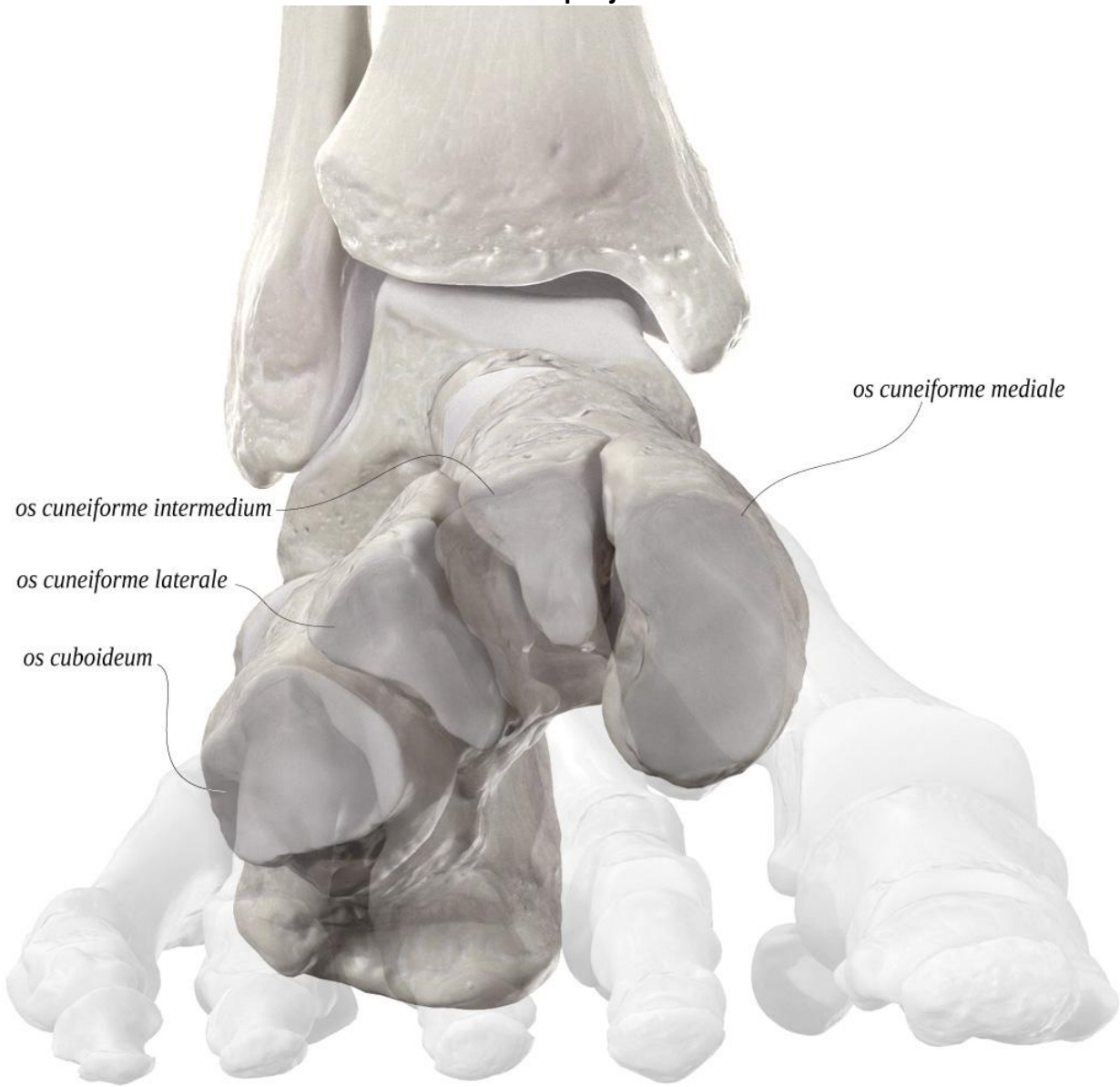

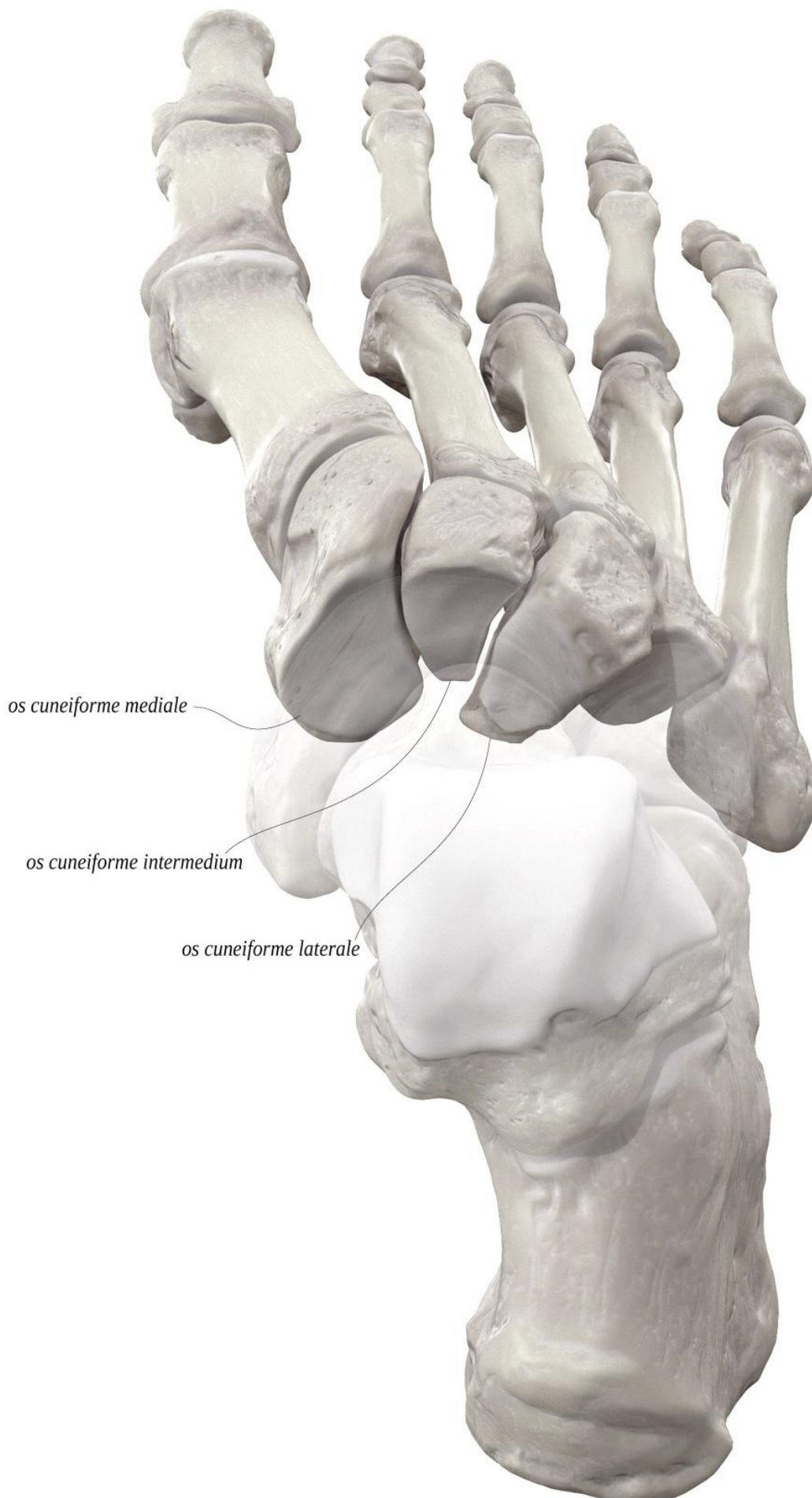

G'ulomov Iqboljon





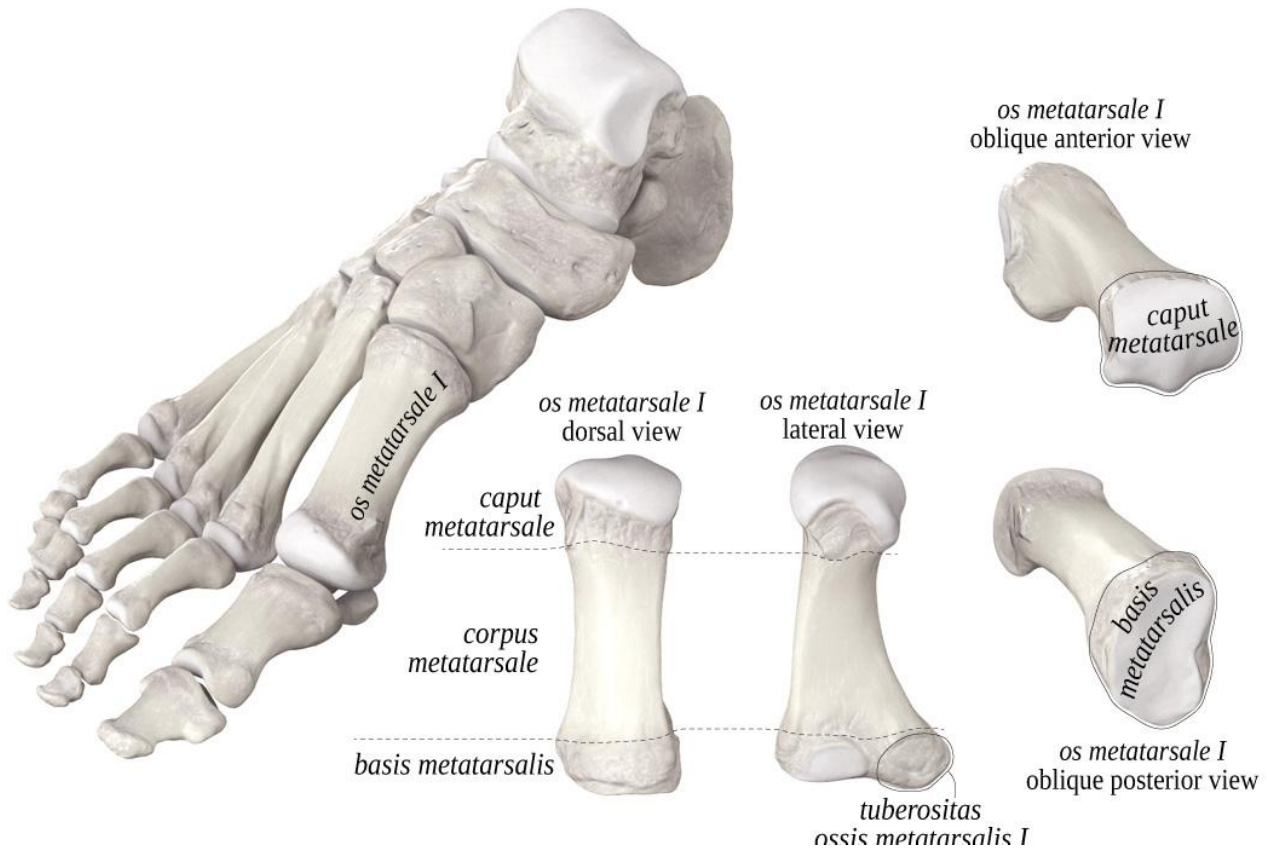

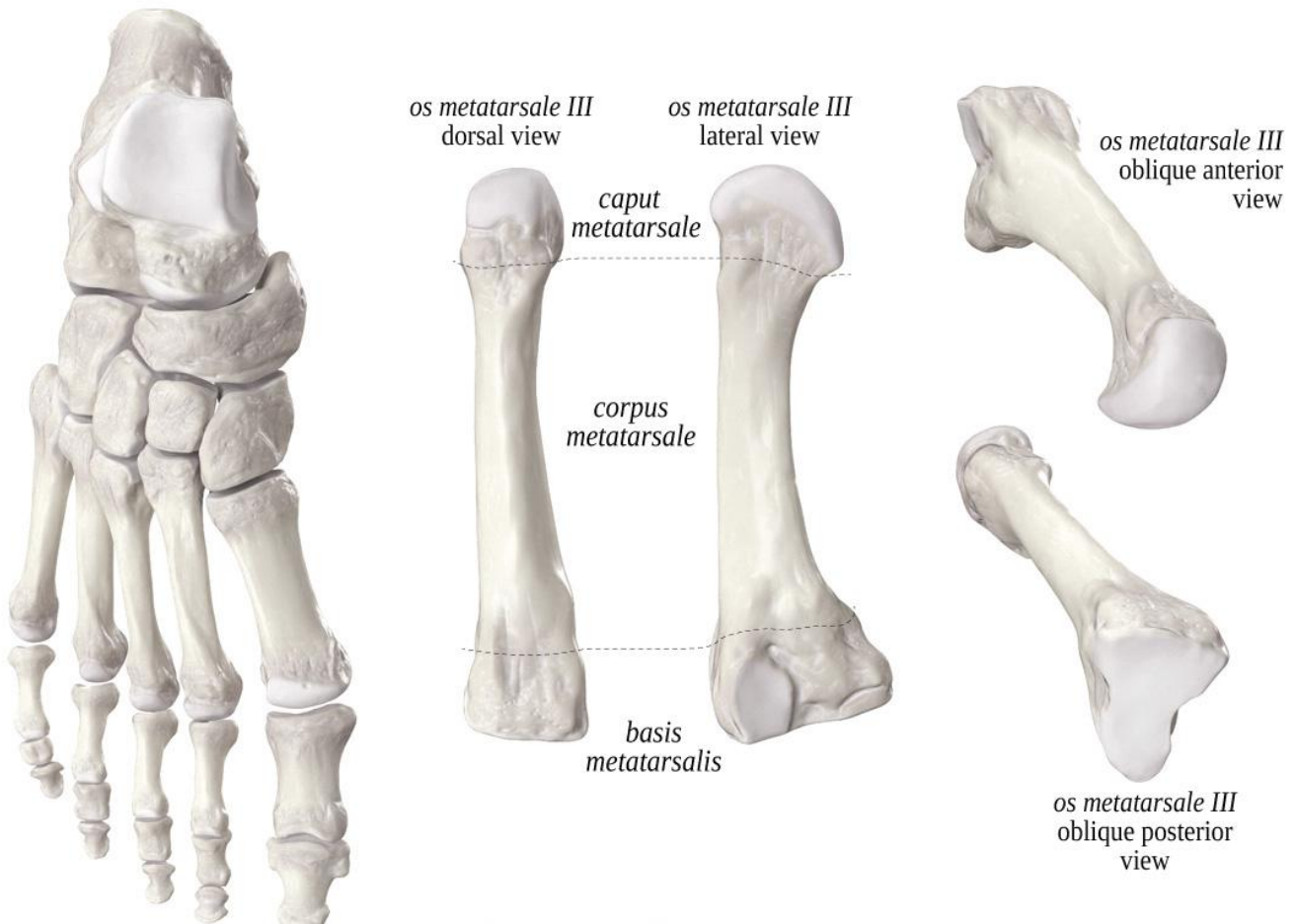

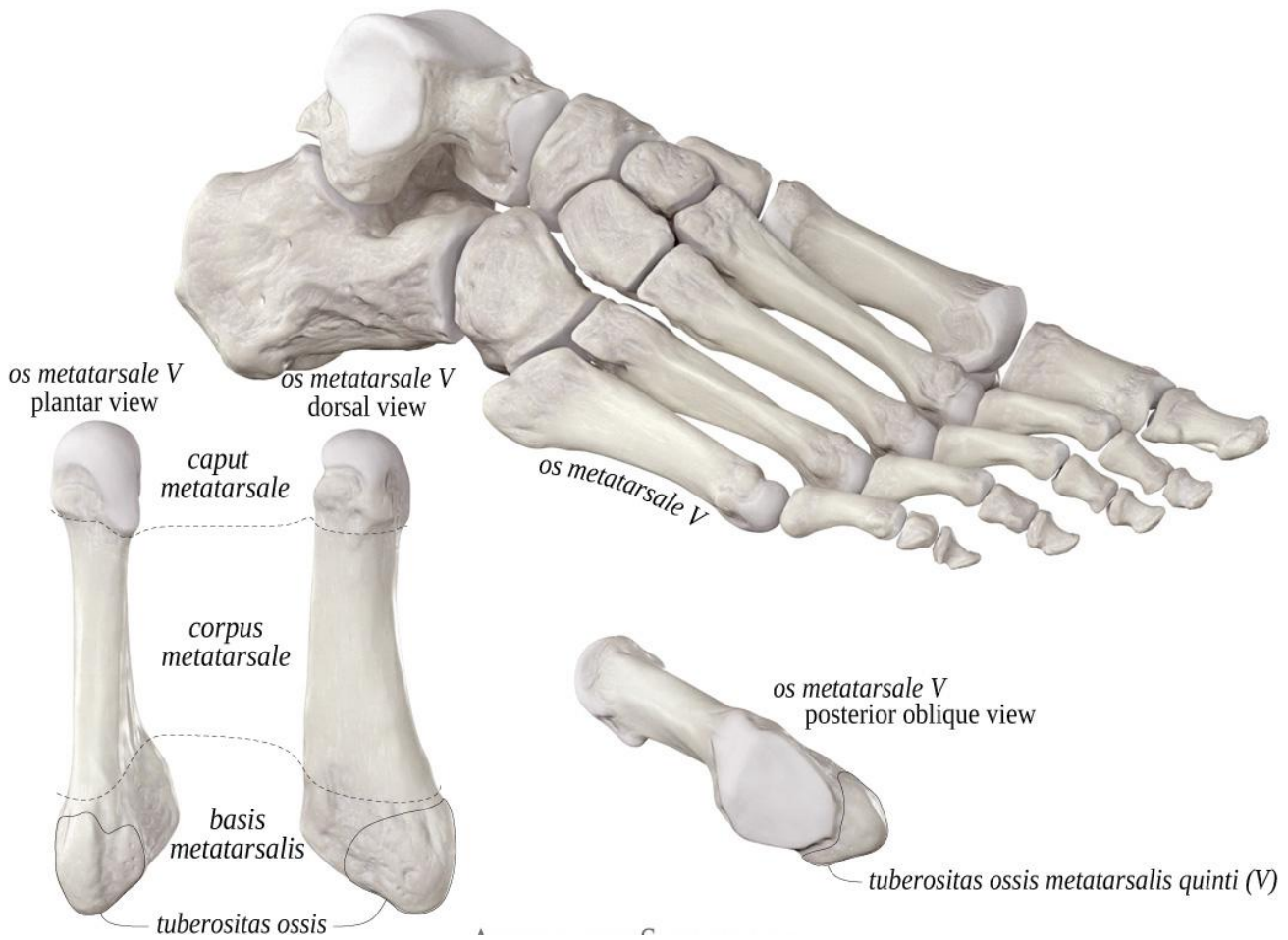

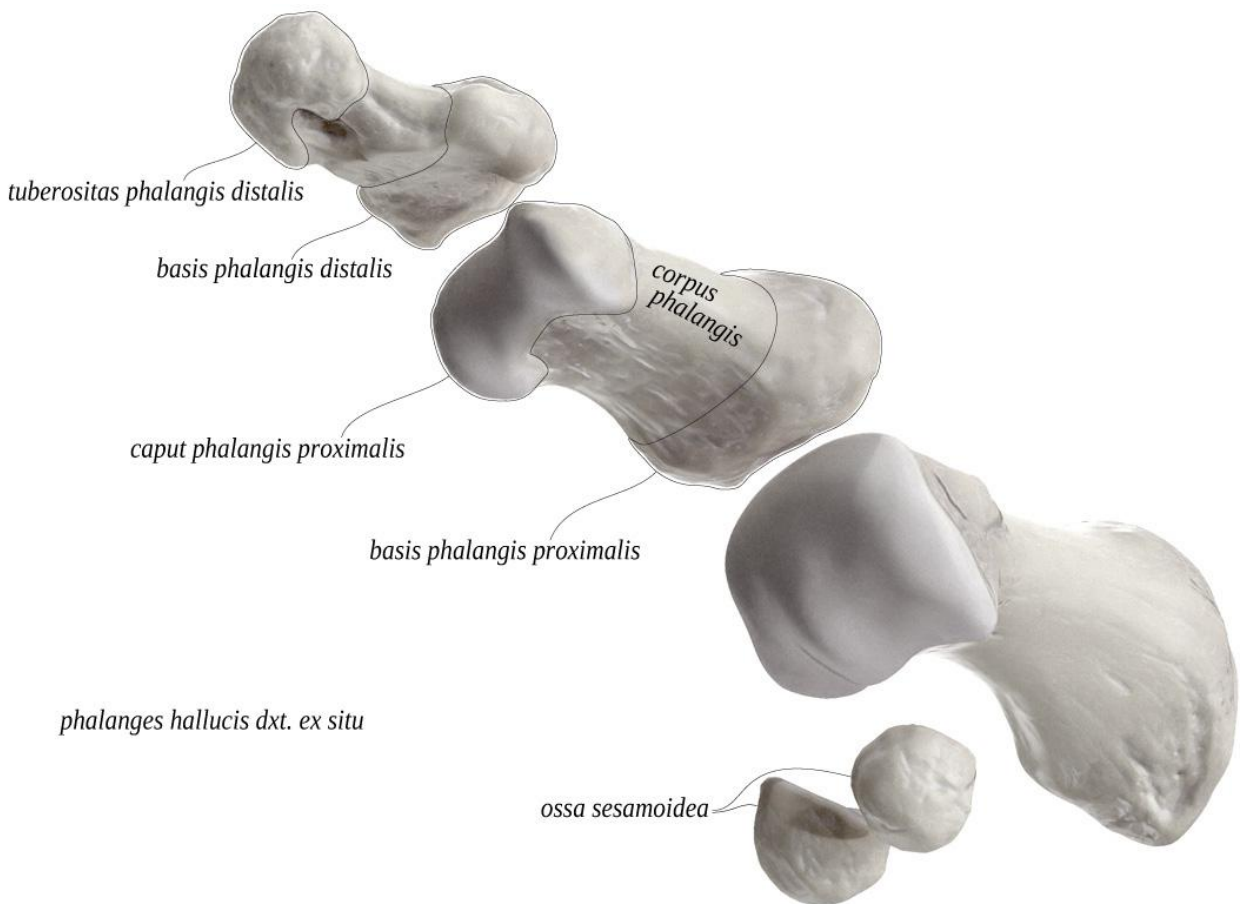

G'ulomov Iqboljon



phalanx distalis



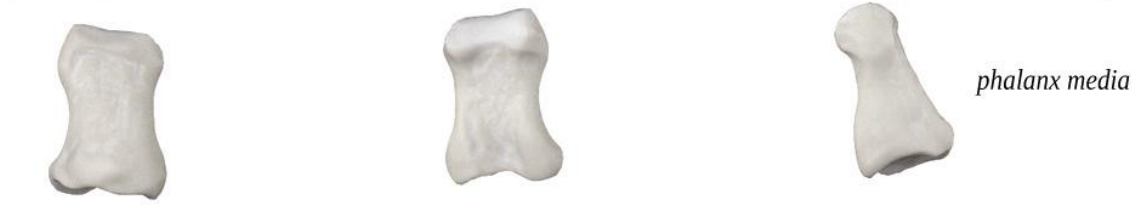

phalanx media



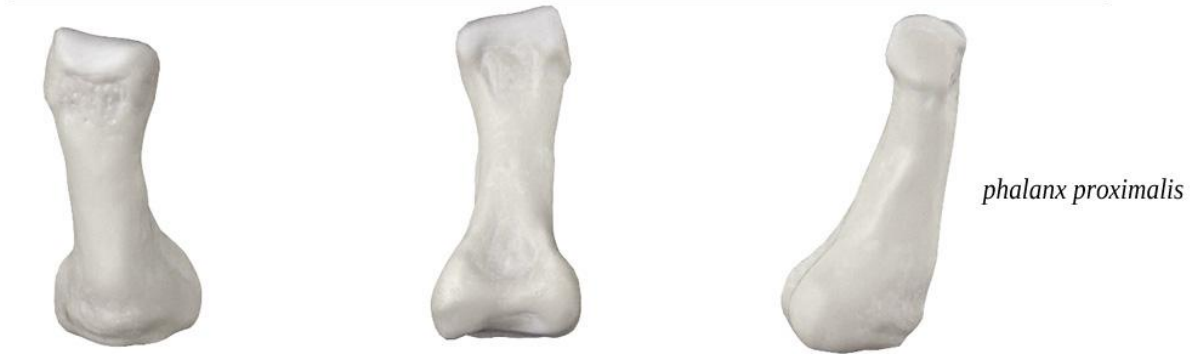

phalanx proximalis



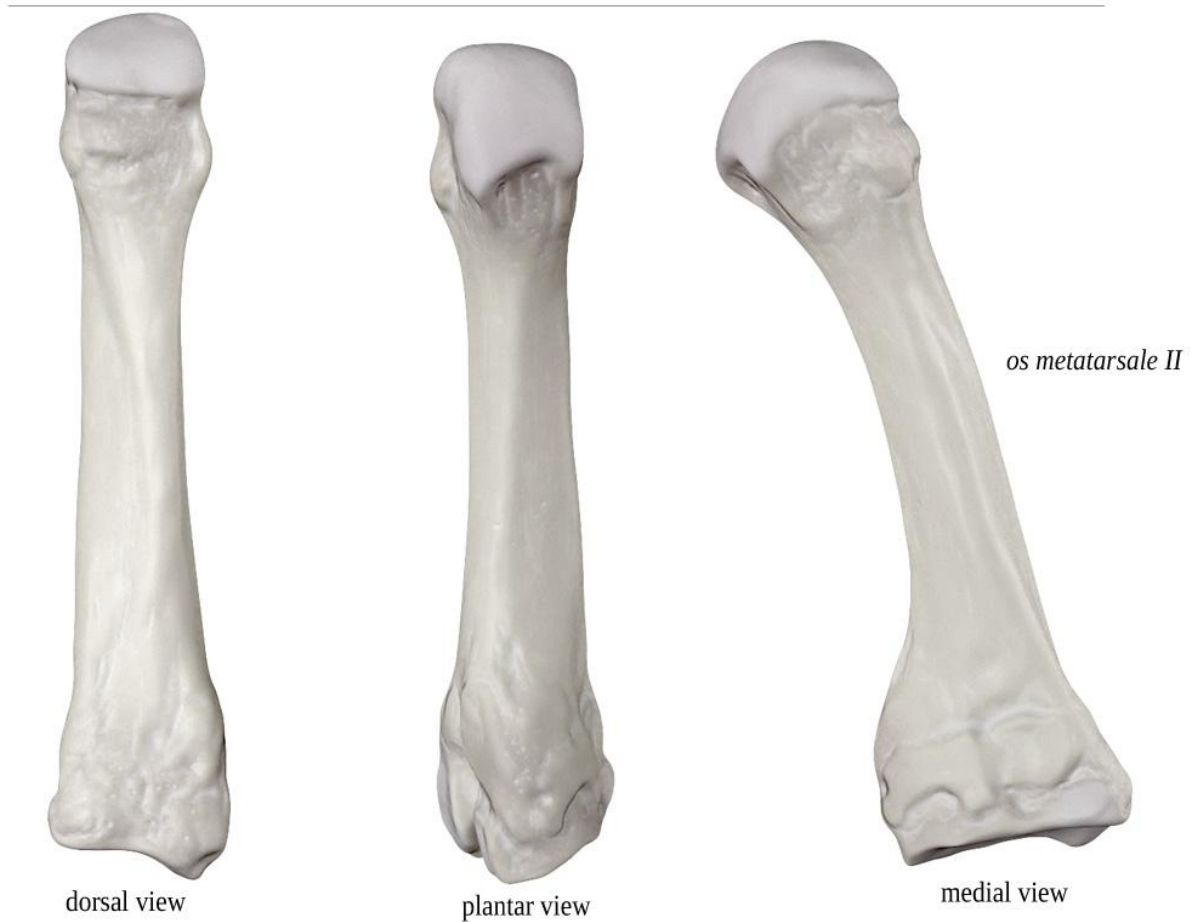

os metatarsale II

dorsal view

plantar view

medial view

G'ulomov Iqboljon
VII BO'LIM KALLA SKELETI
ENSA SUYAGINING TUZILISHI



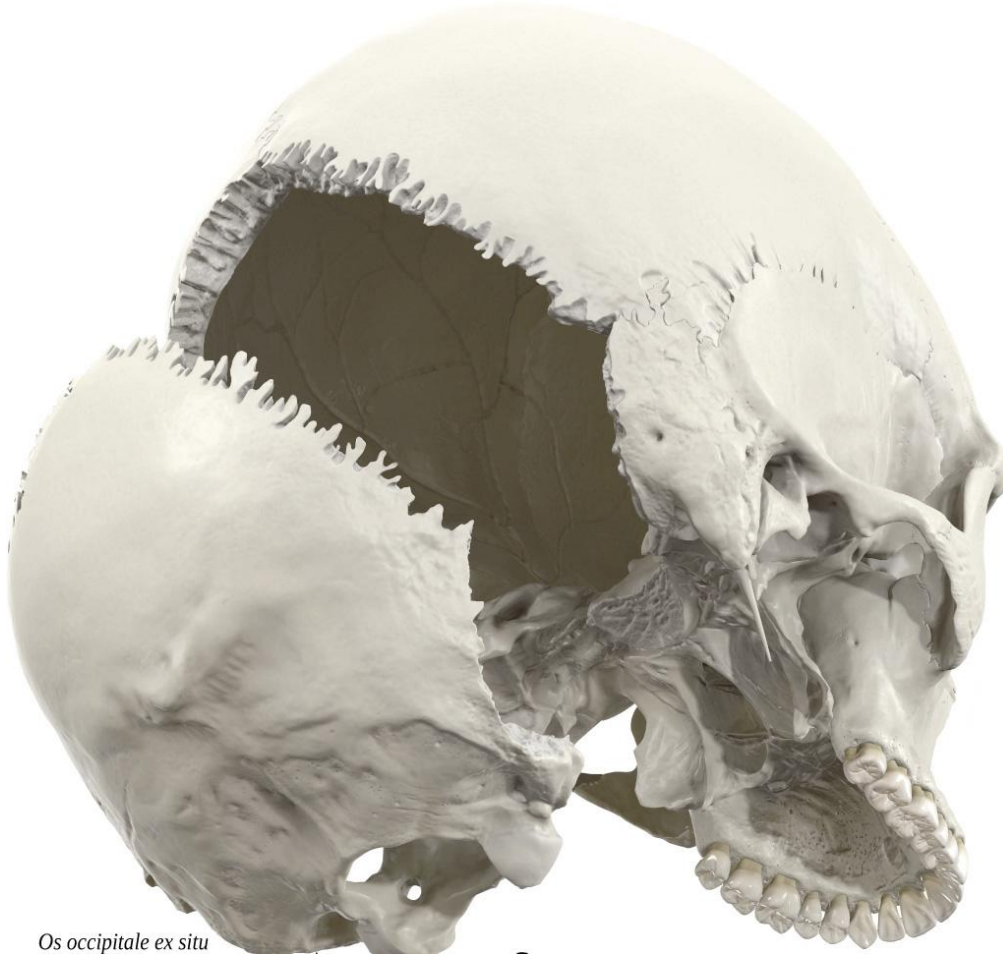

Os occipitale ex situ



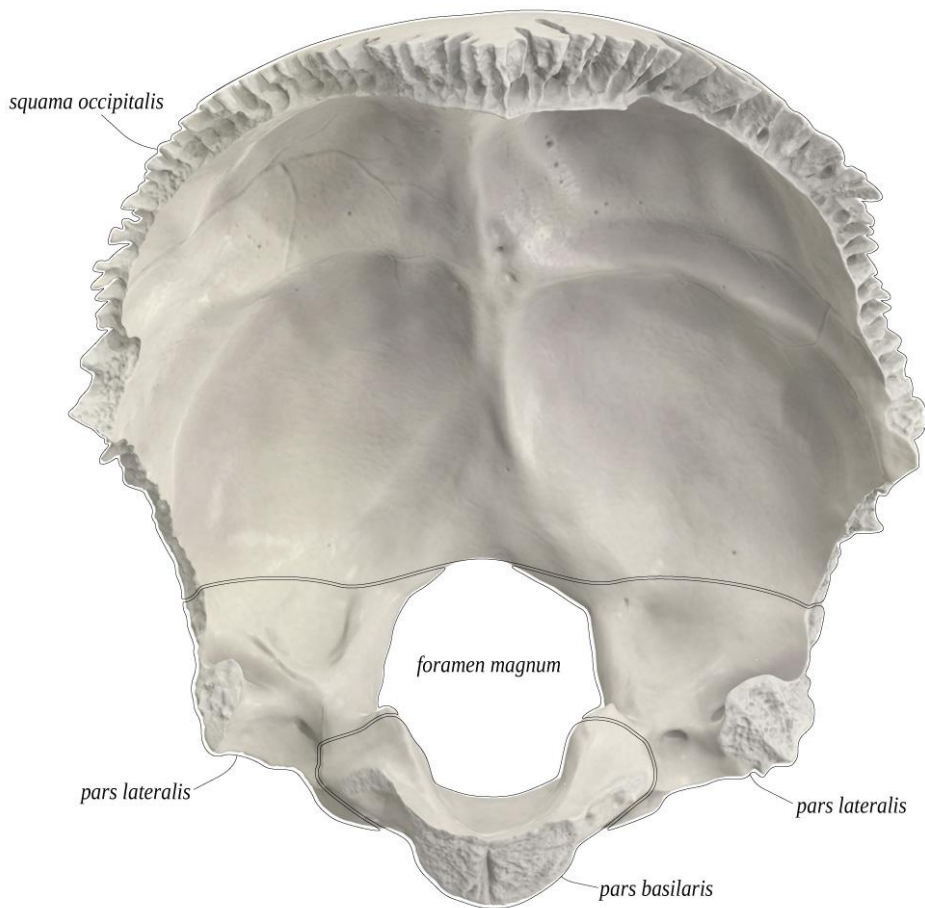

G'ulomov Iqboljon



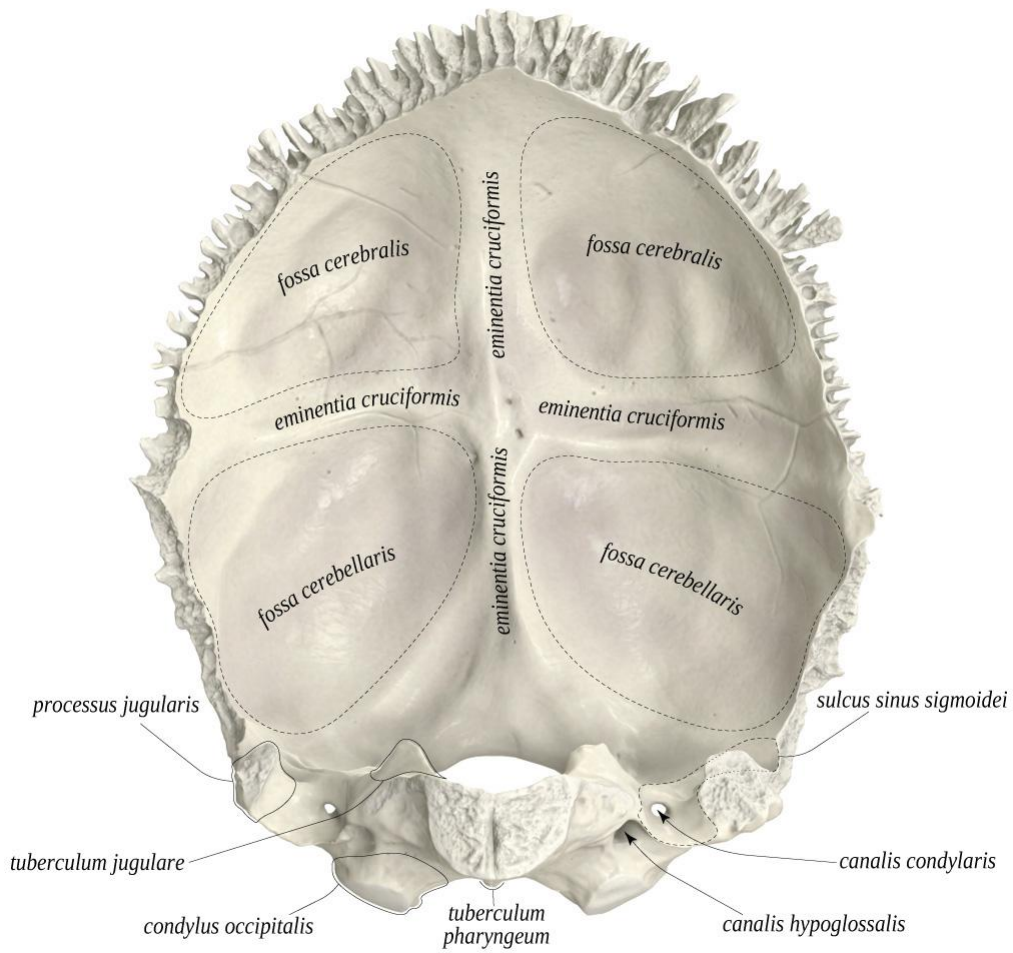

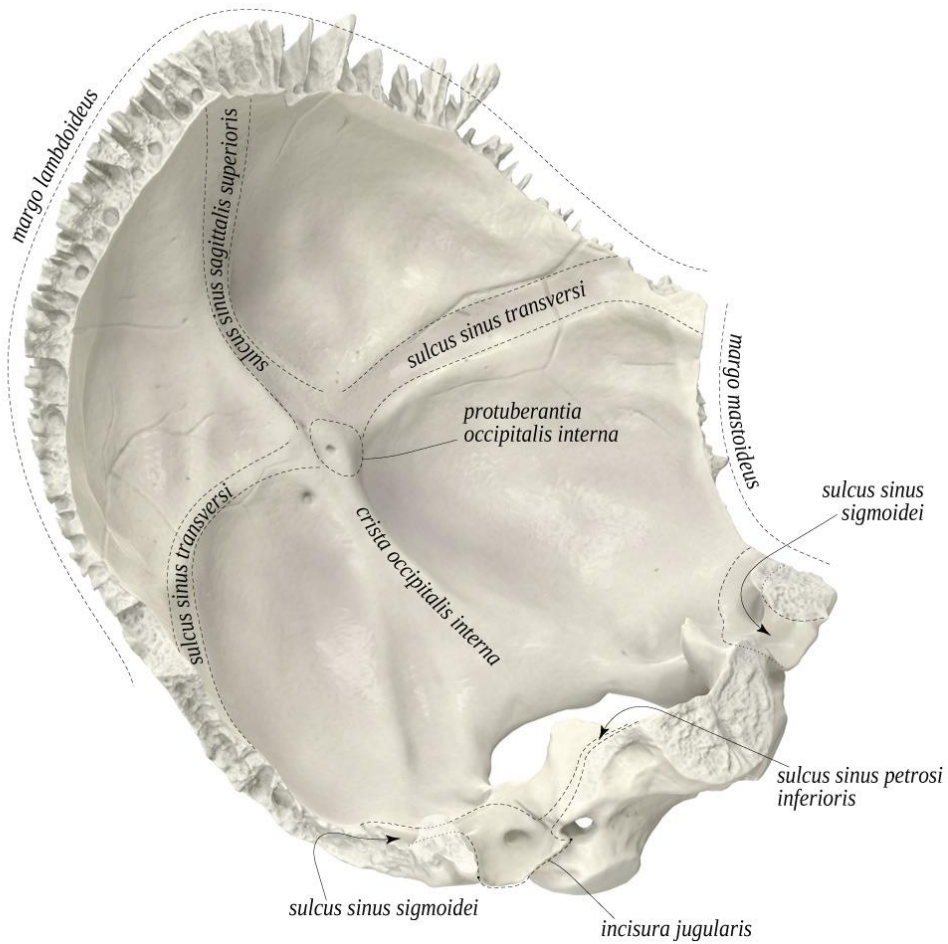

G'ulomov Iqboljon

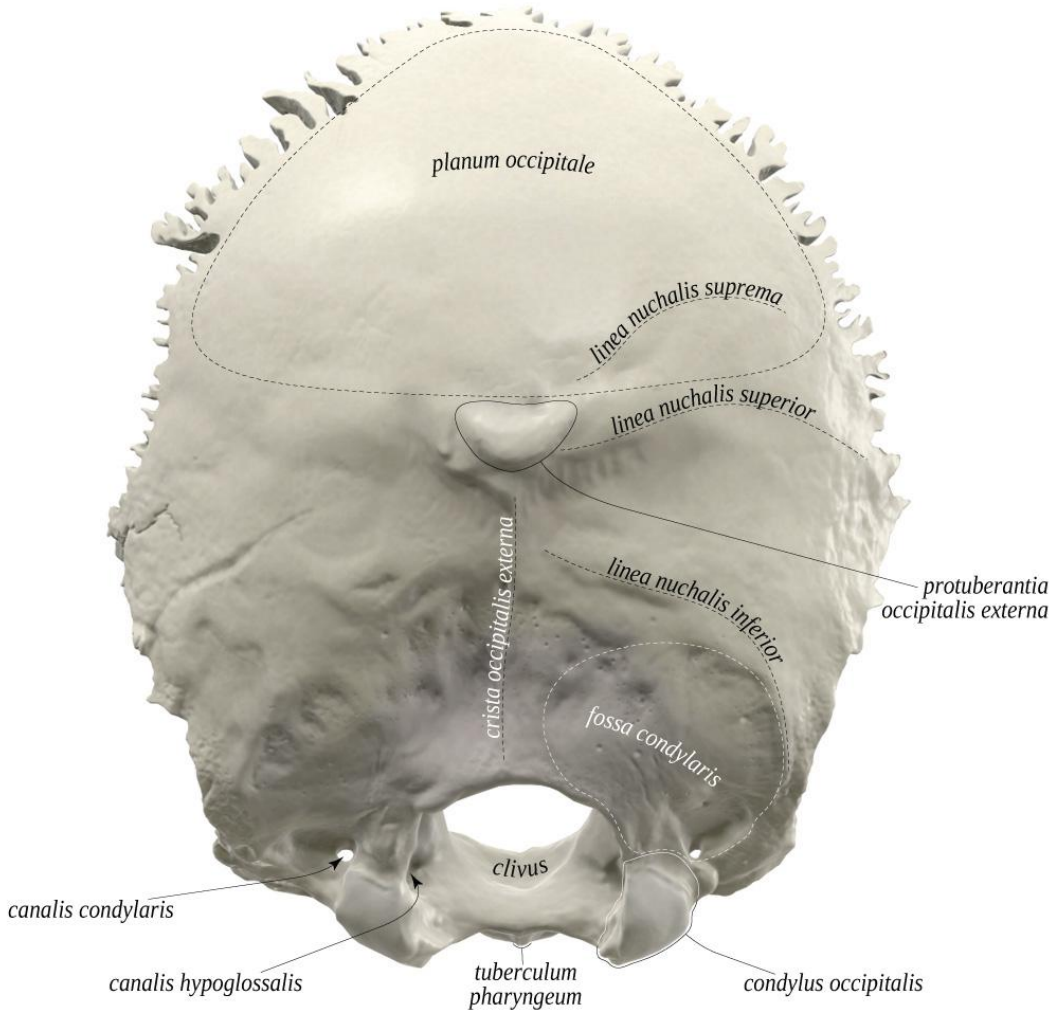

TEPA SUYAGINING TUZILISHI

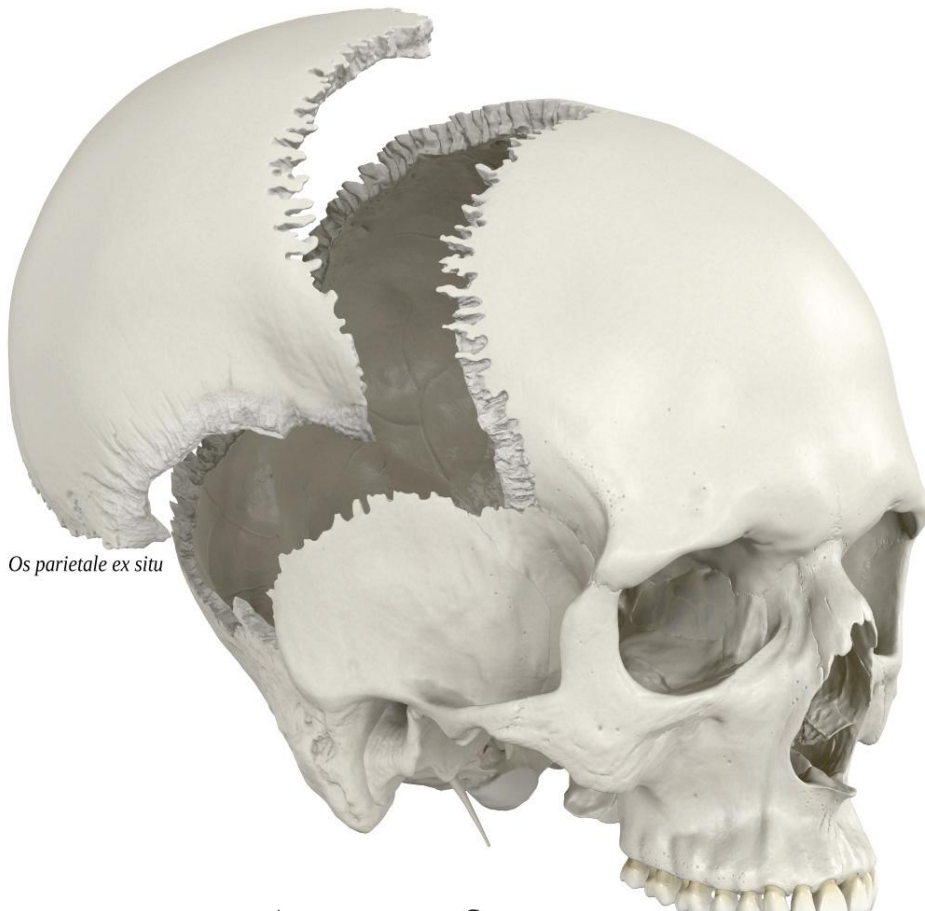

G'ulomov Iqboljon

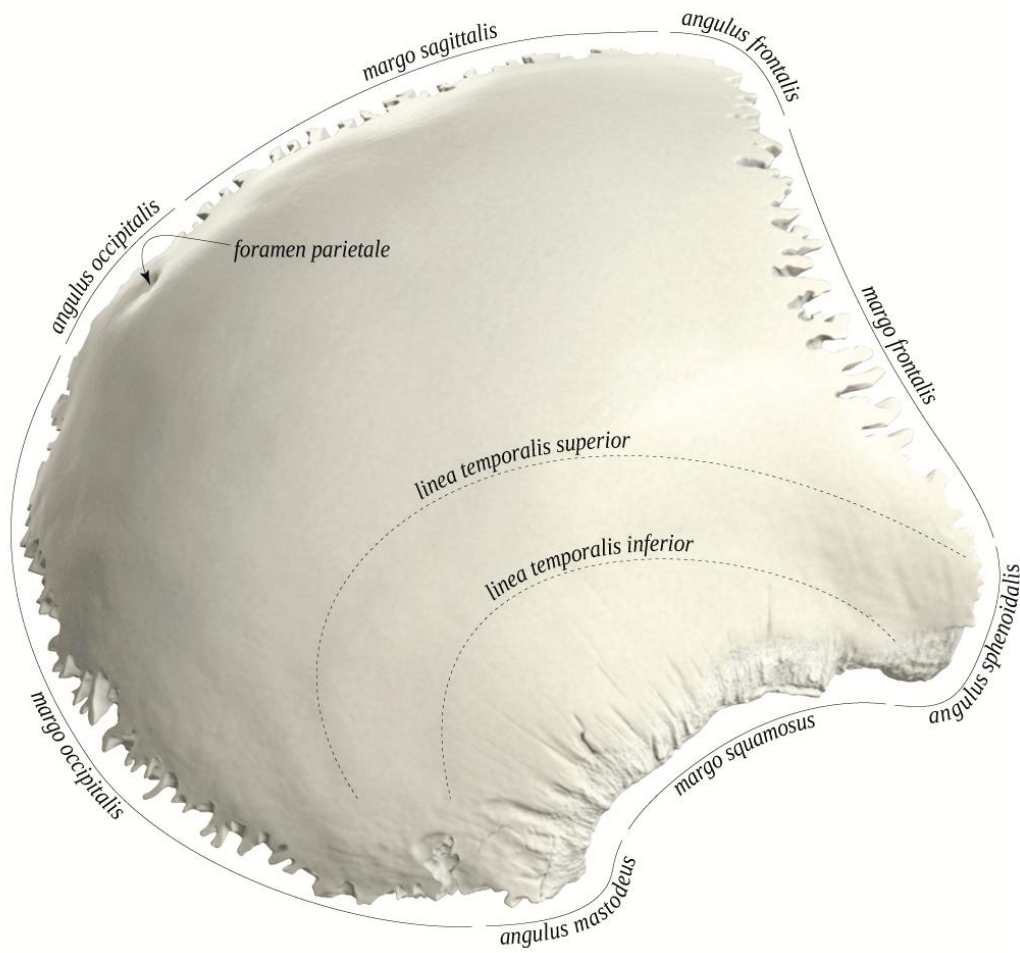

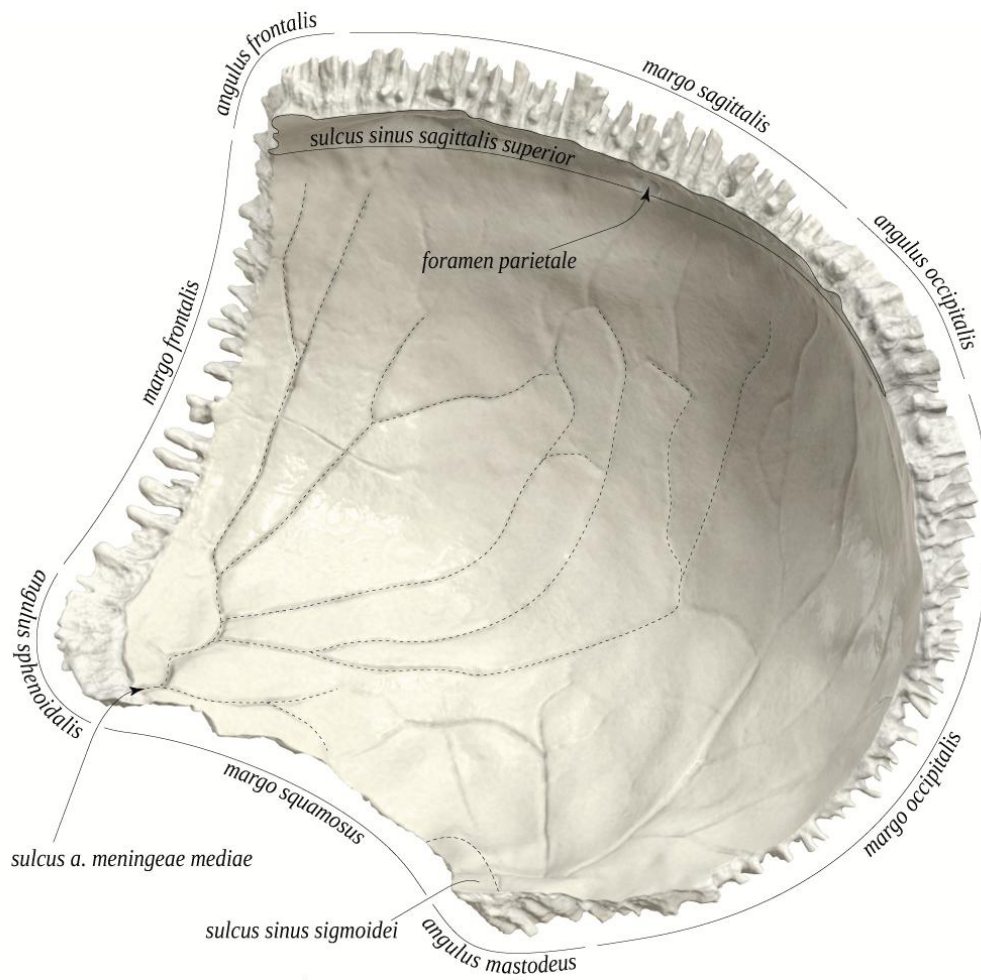

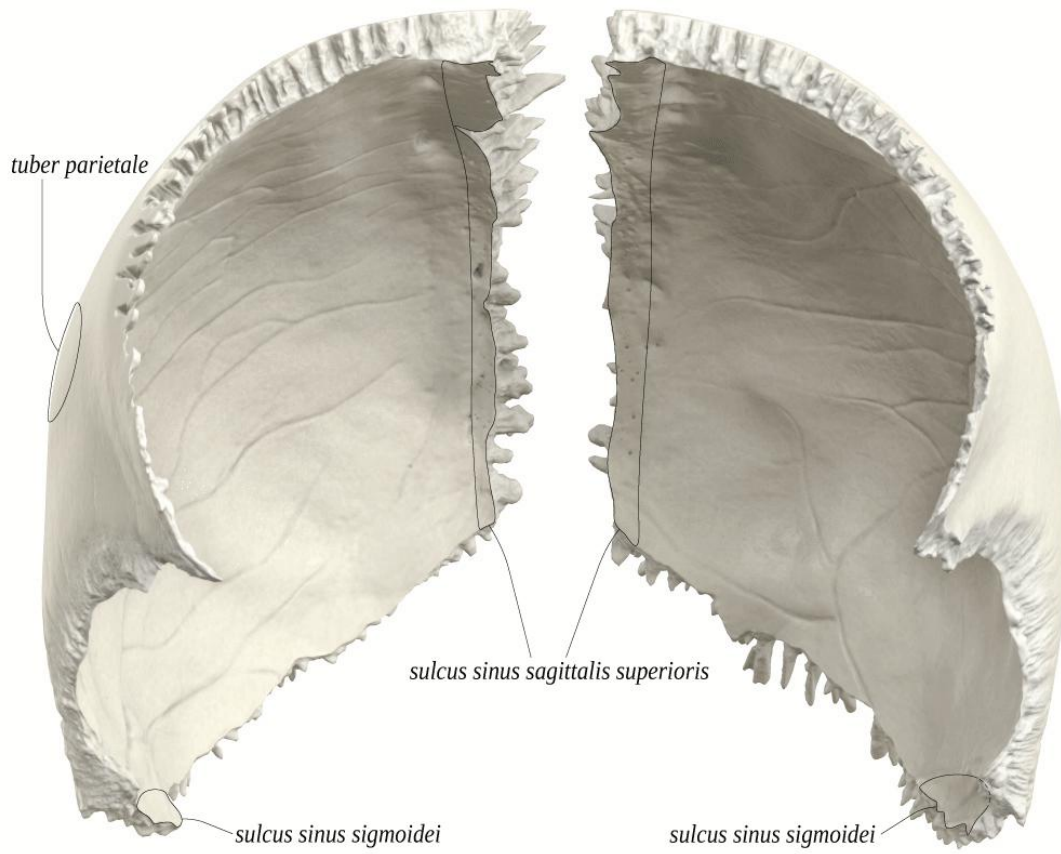

PESHONA SUYAGINING TUZILISHI



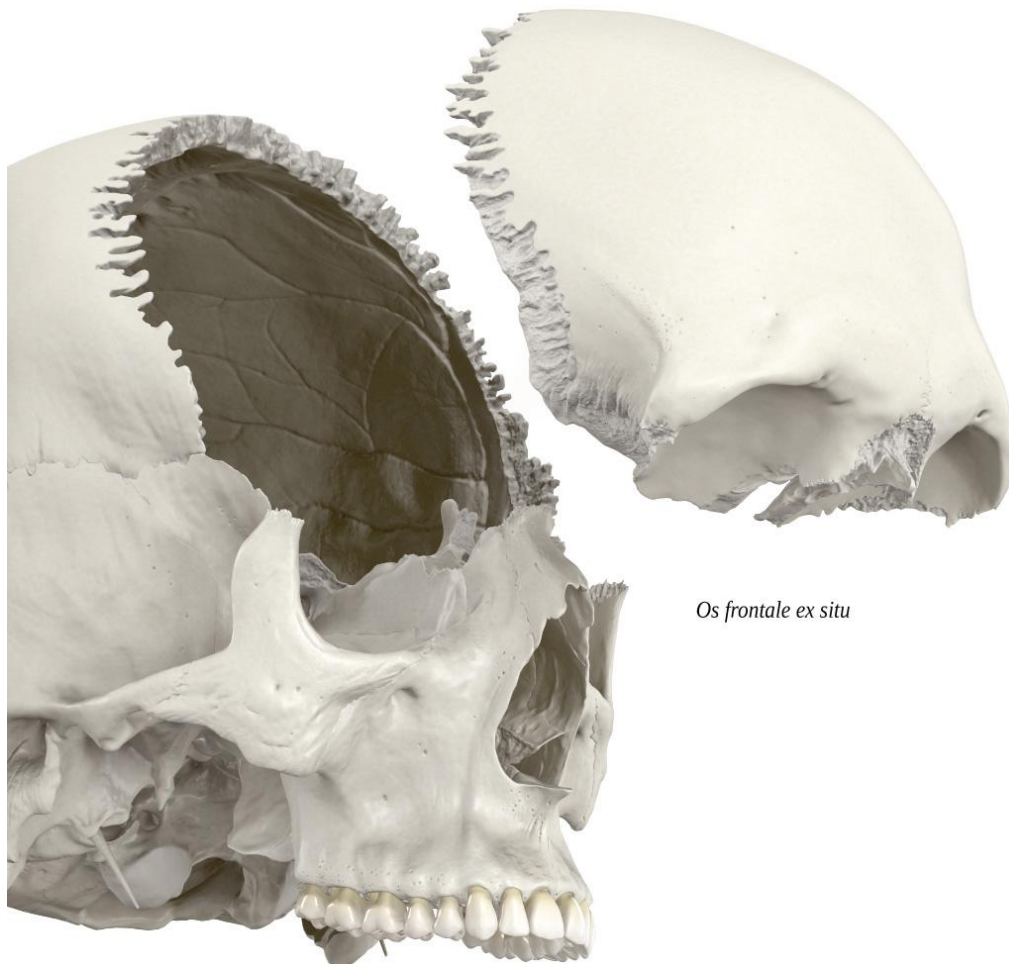

G'ulomov Iqboljon



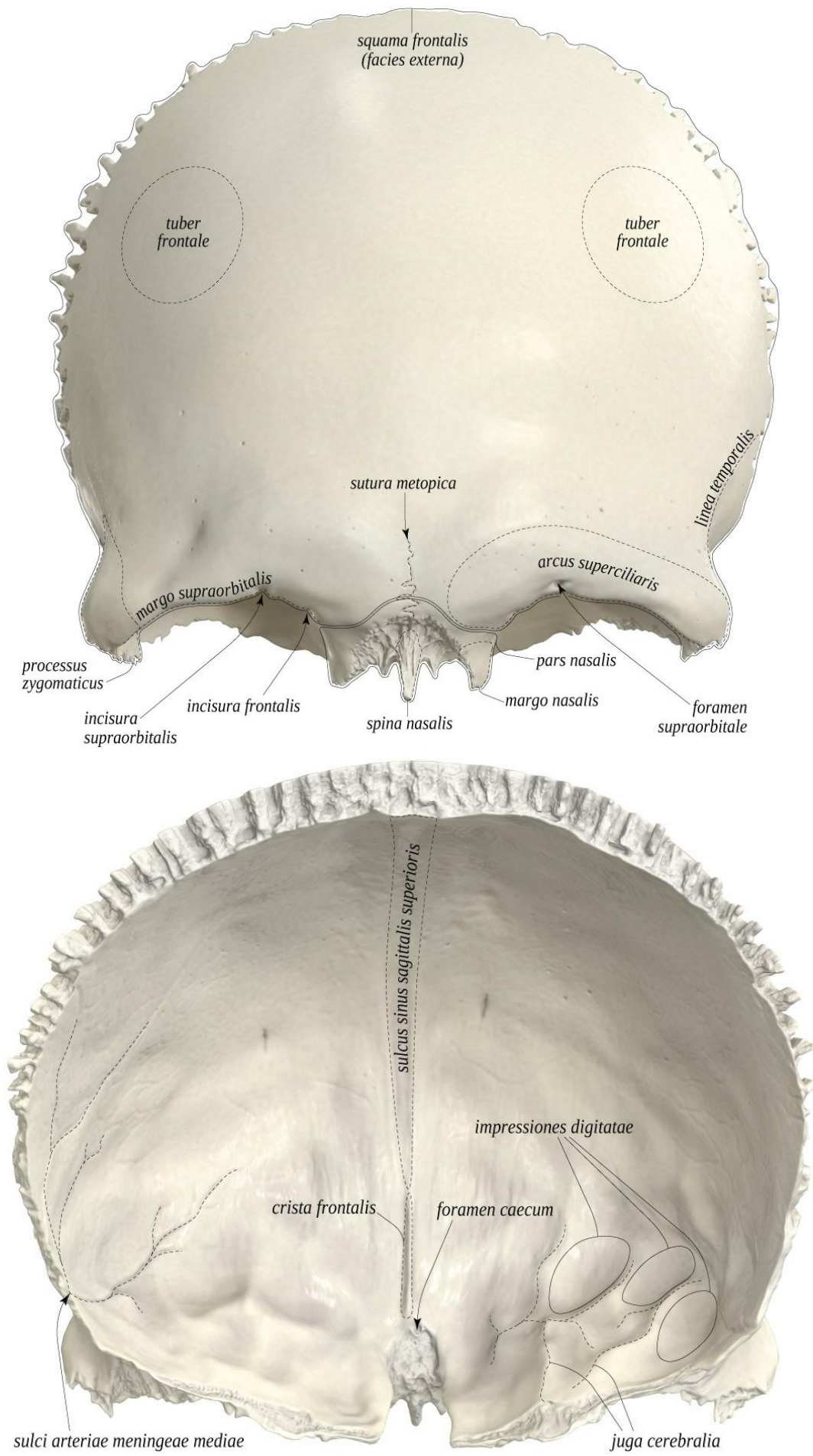

G'ulomov Iqboljon



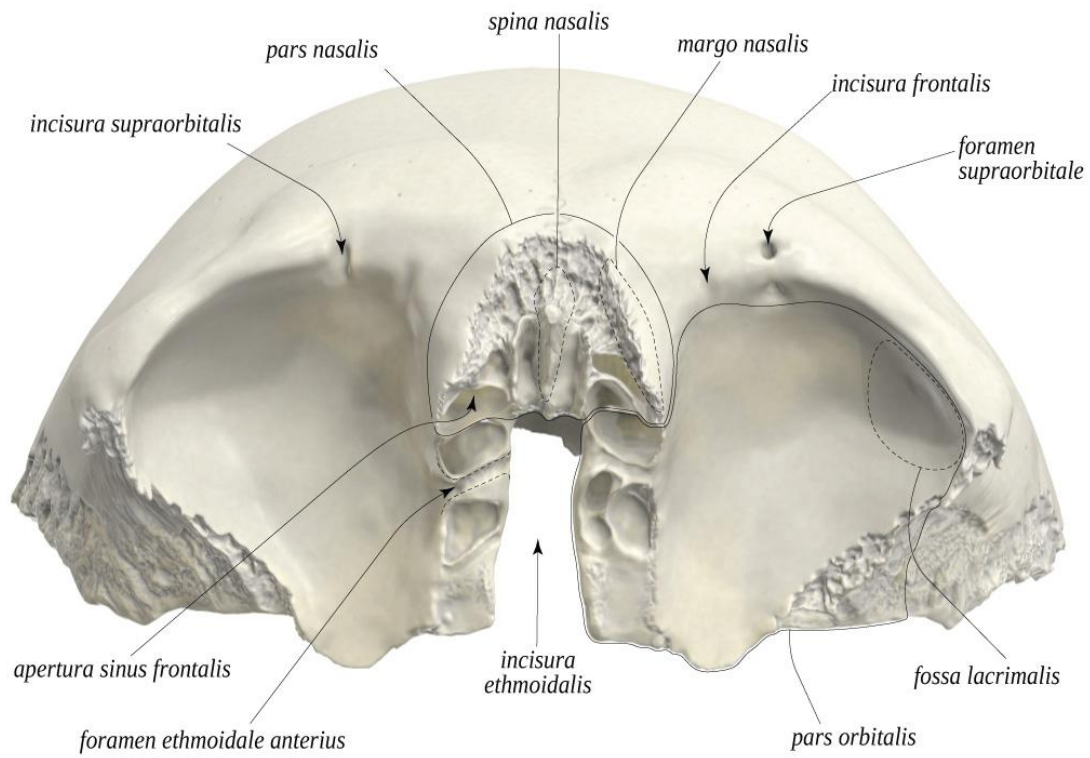

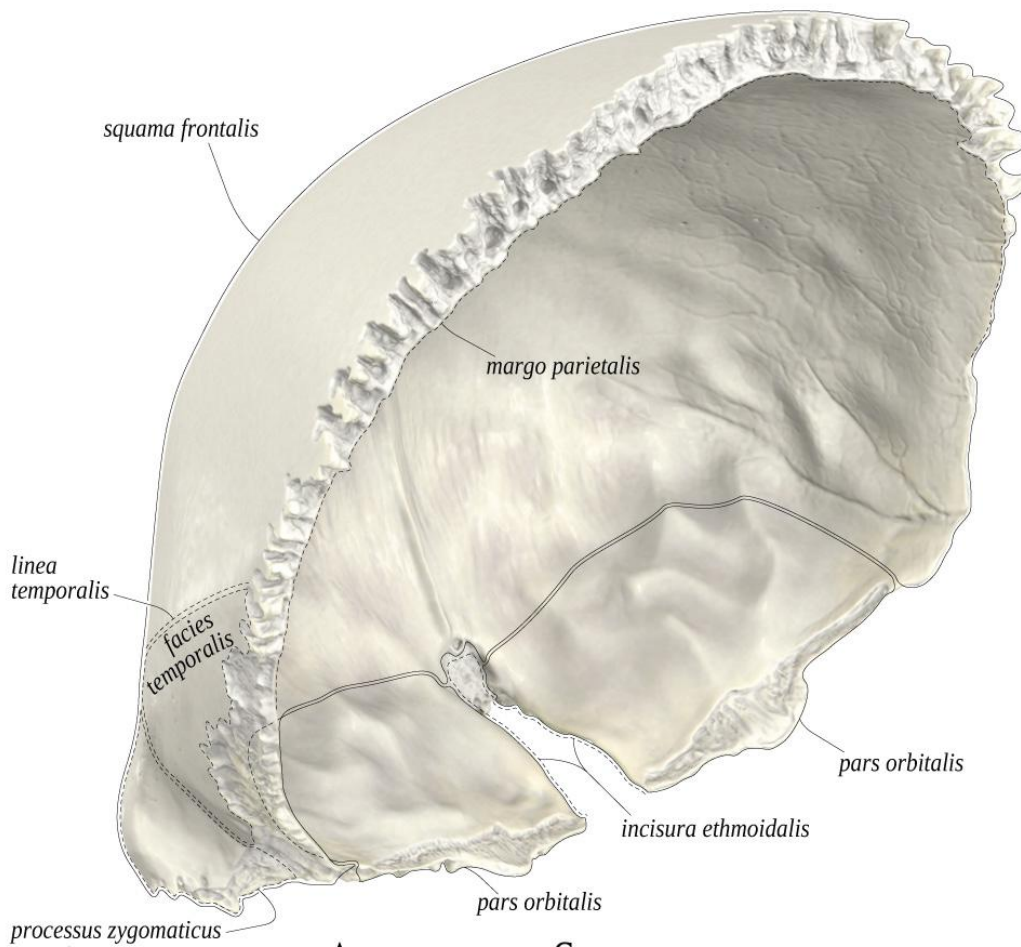

G'ulomov Iqboljon
CHAKKA SUYAGINING TUZILISHI



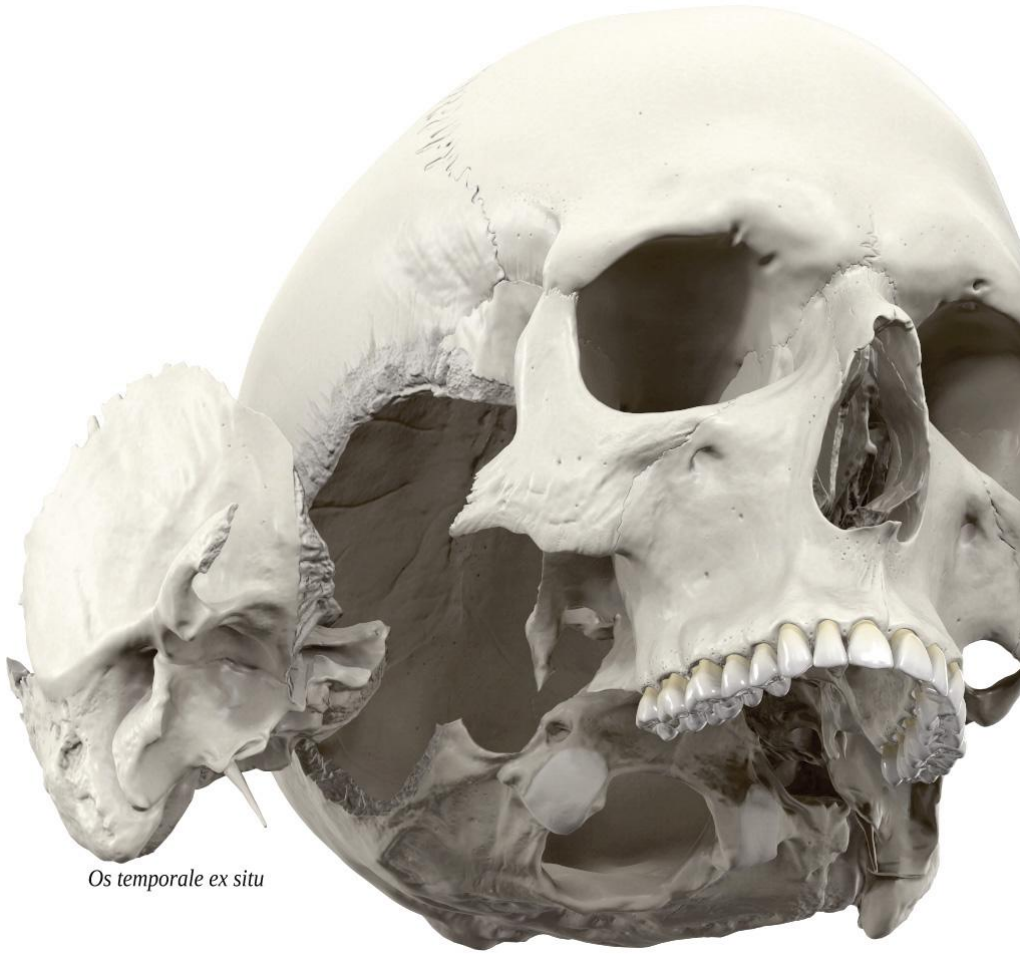

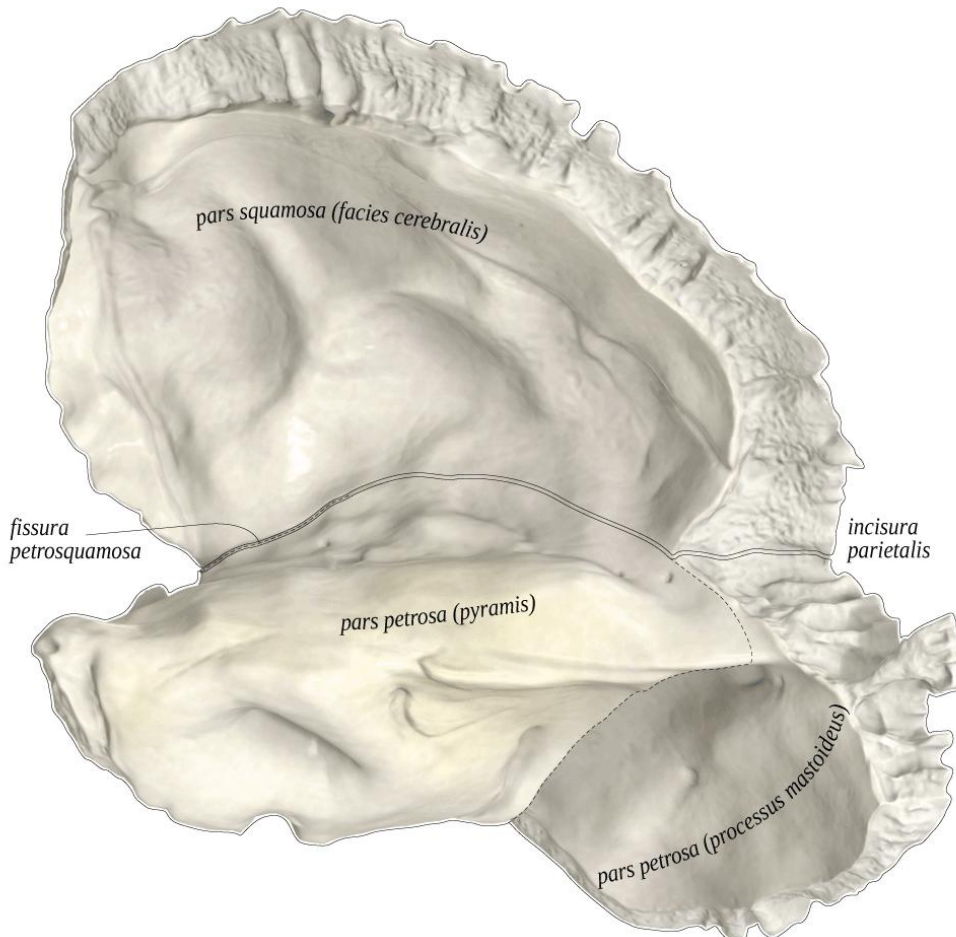

G'ulomov Iqboljon

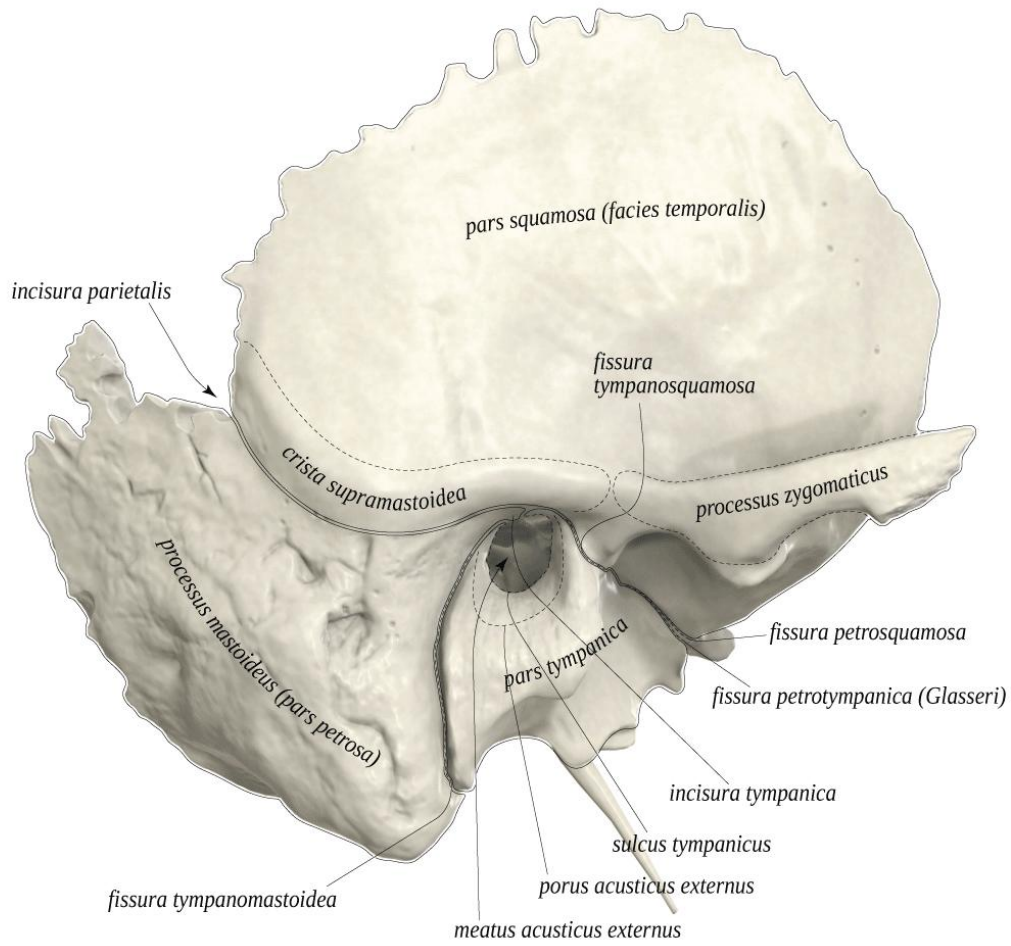

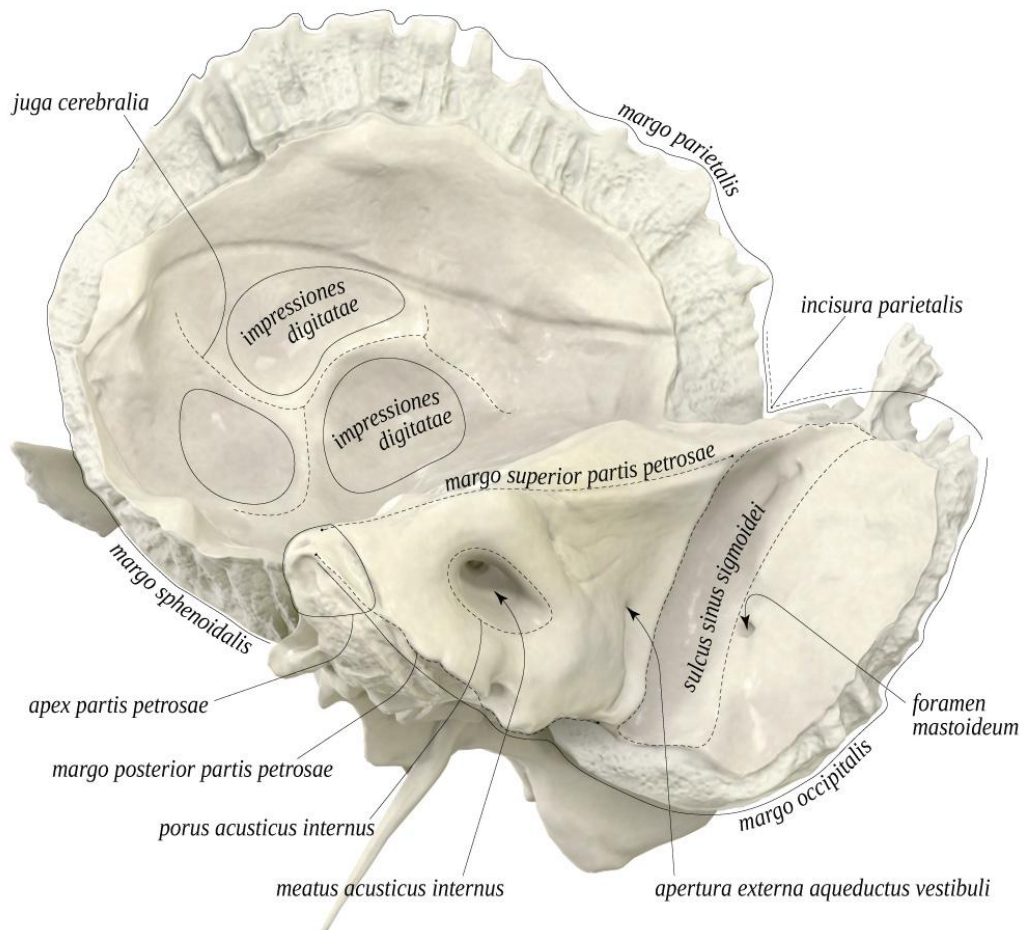

G'ulomov Iqboljon



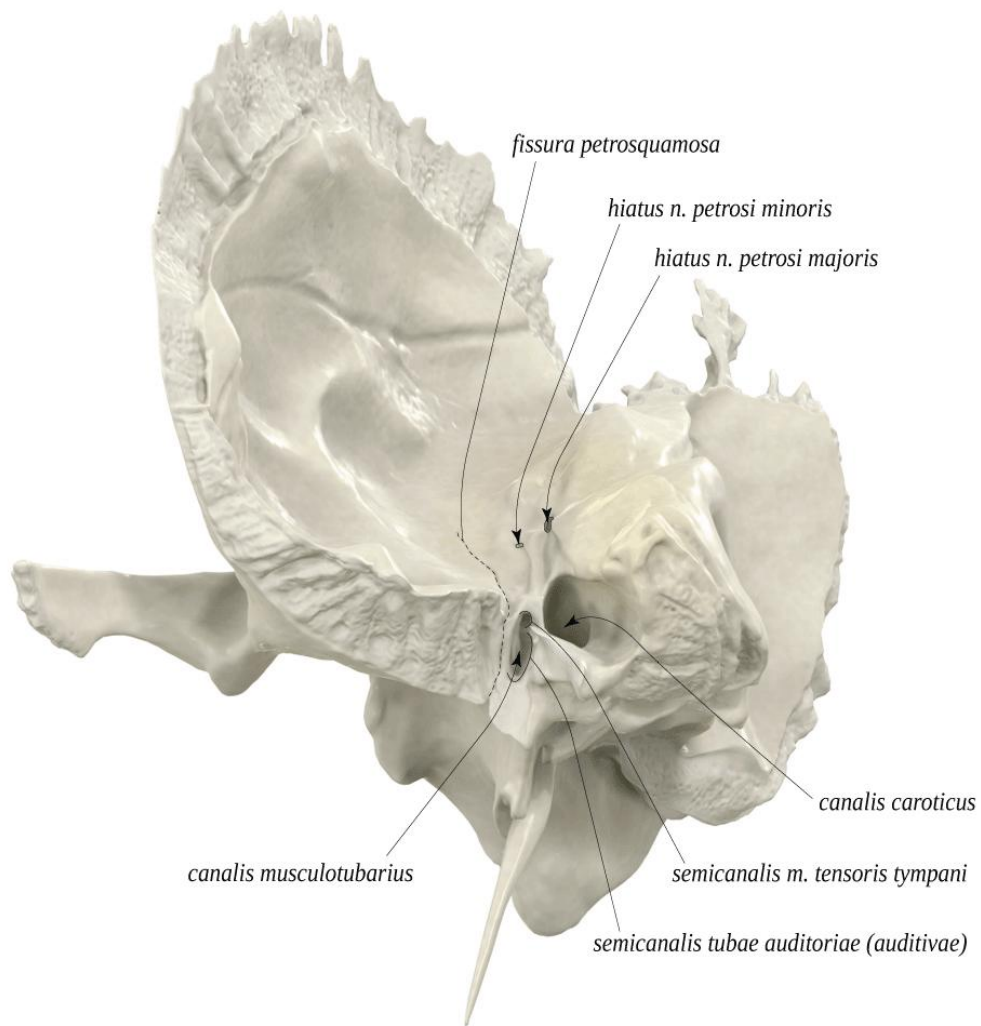

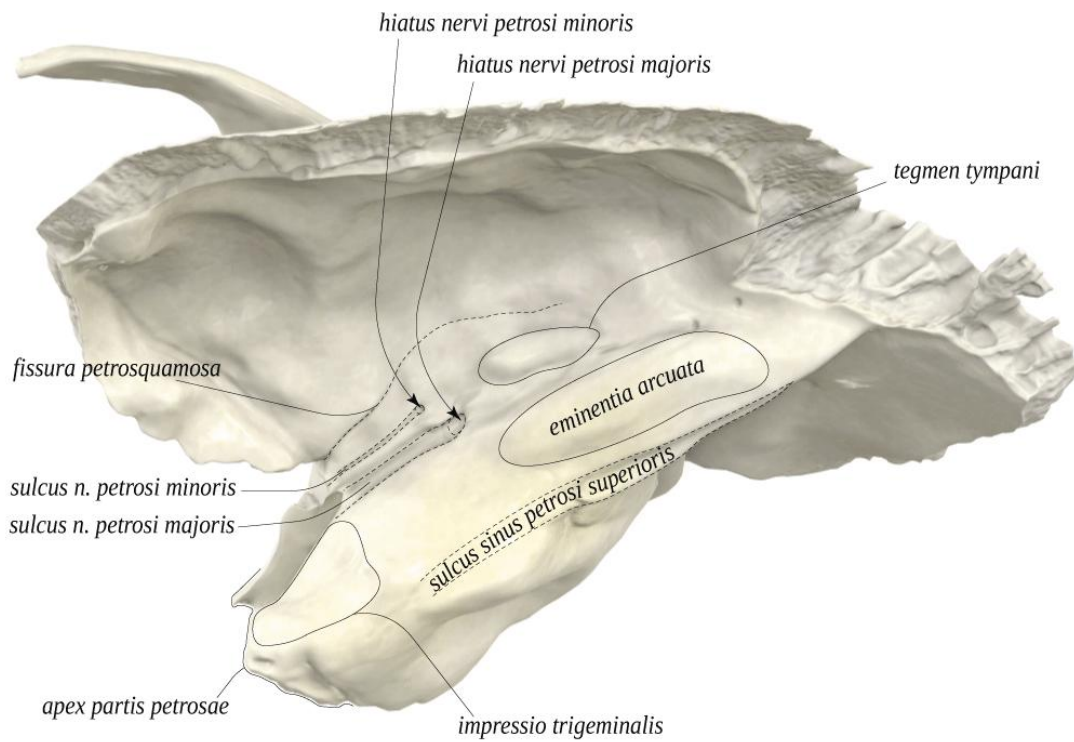

G'ulomov Iqboljon

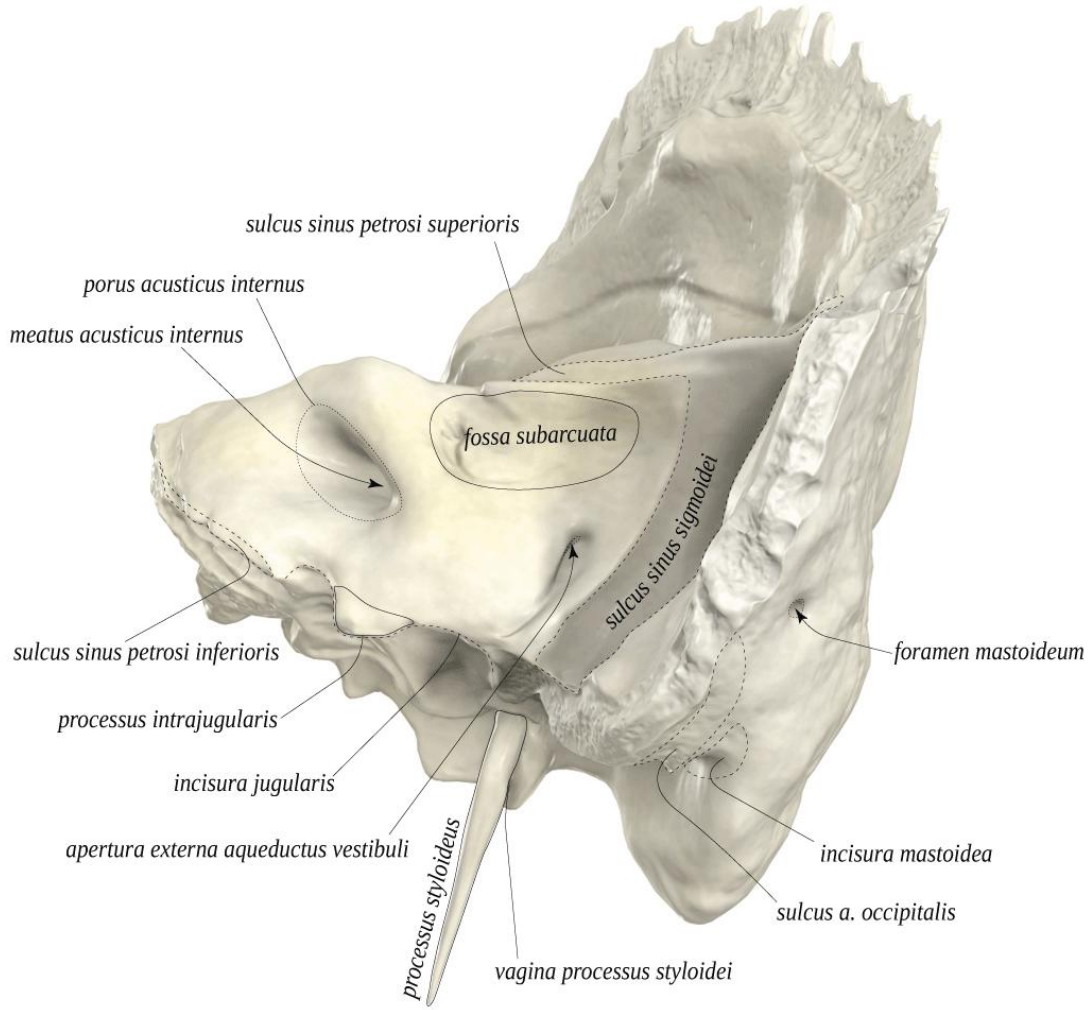

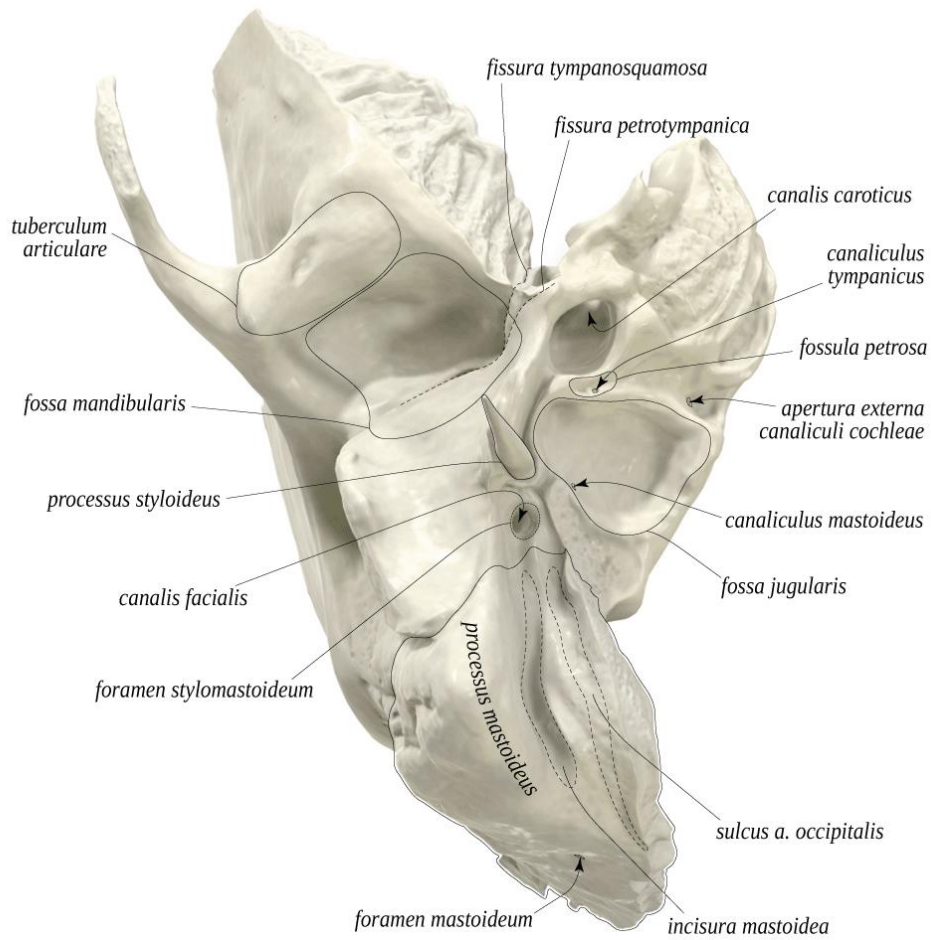

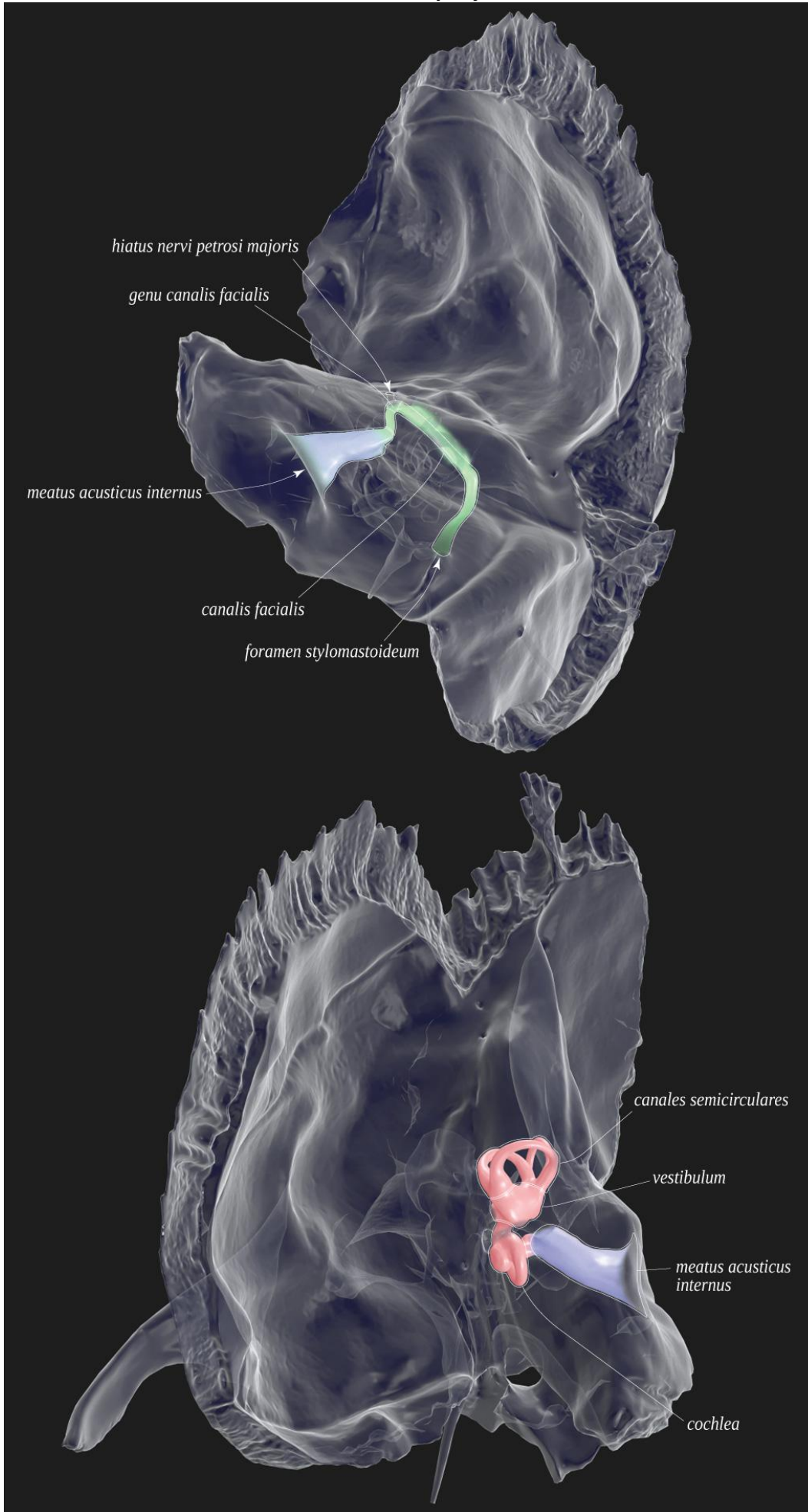

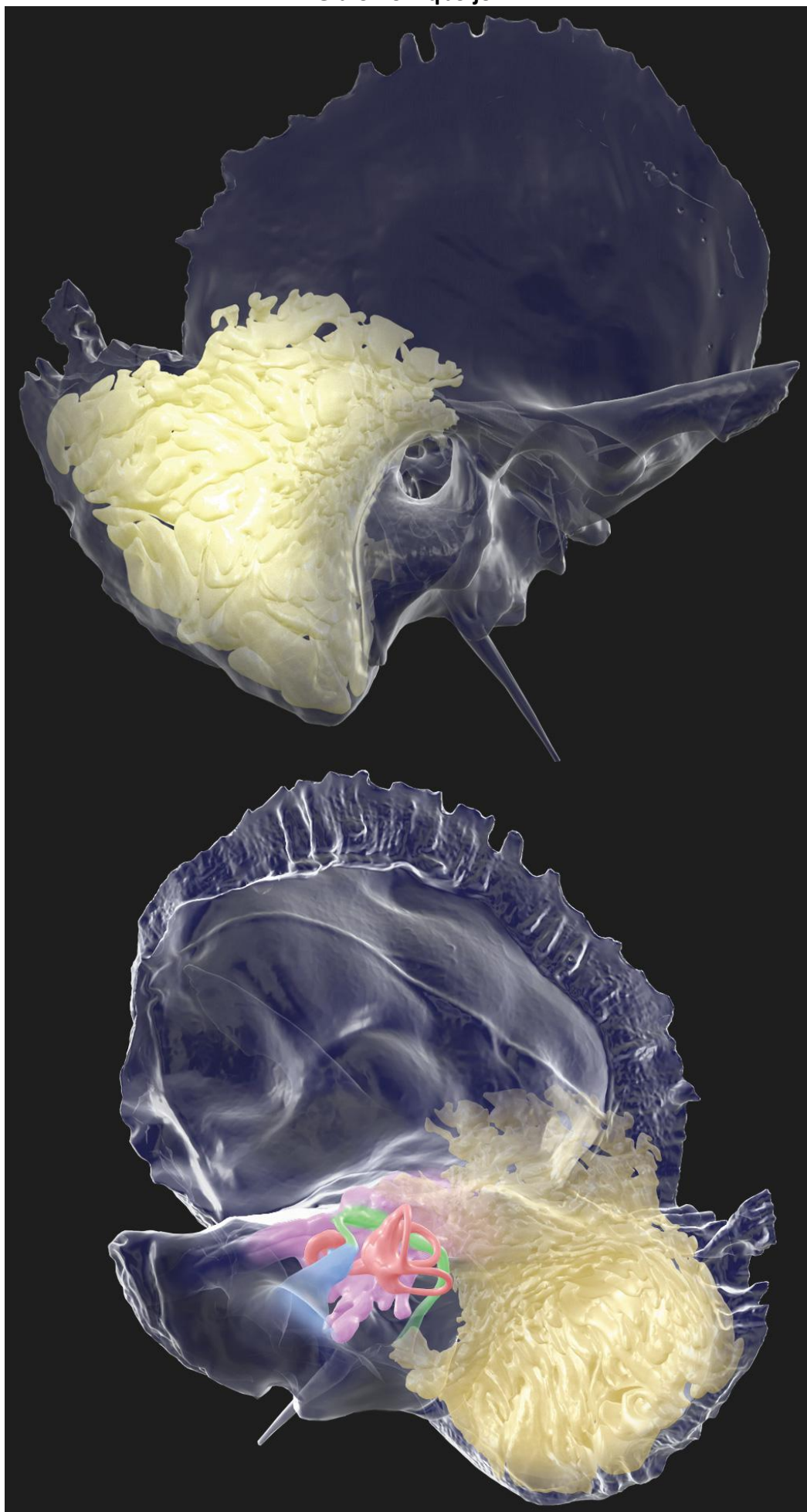

G'ulomov Iqboljon
PONASIMON SUYAKNING TUZILISHI





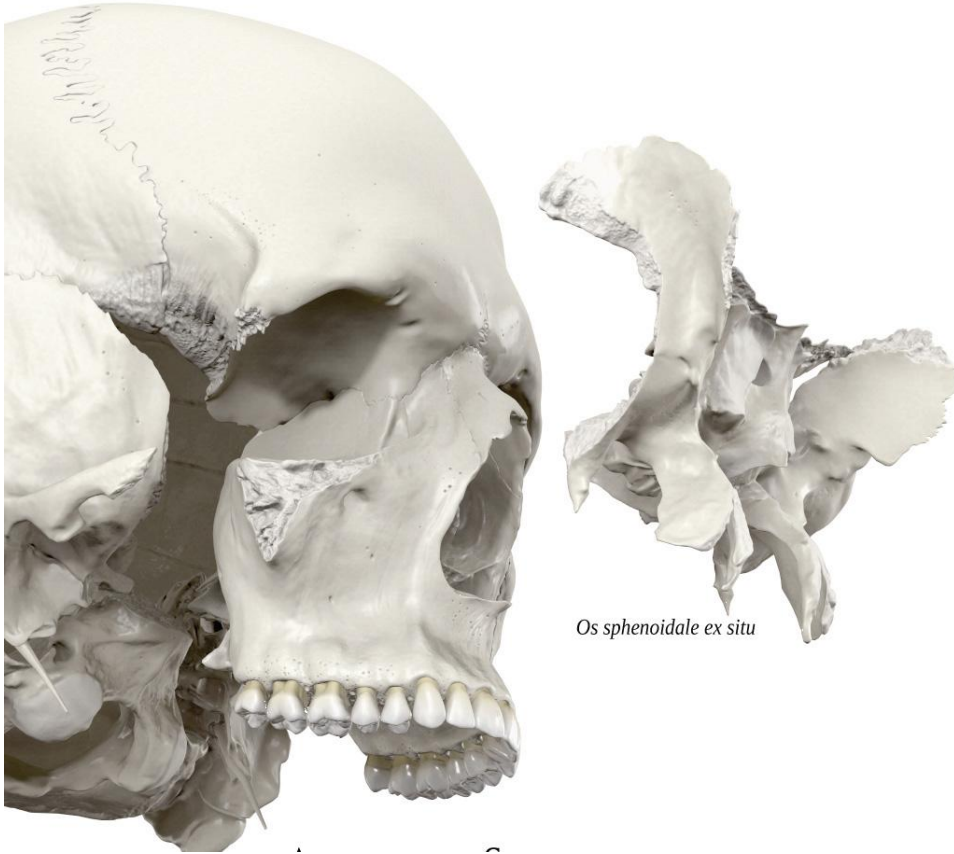

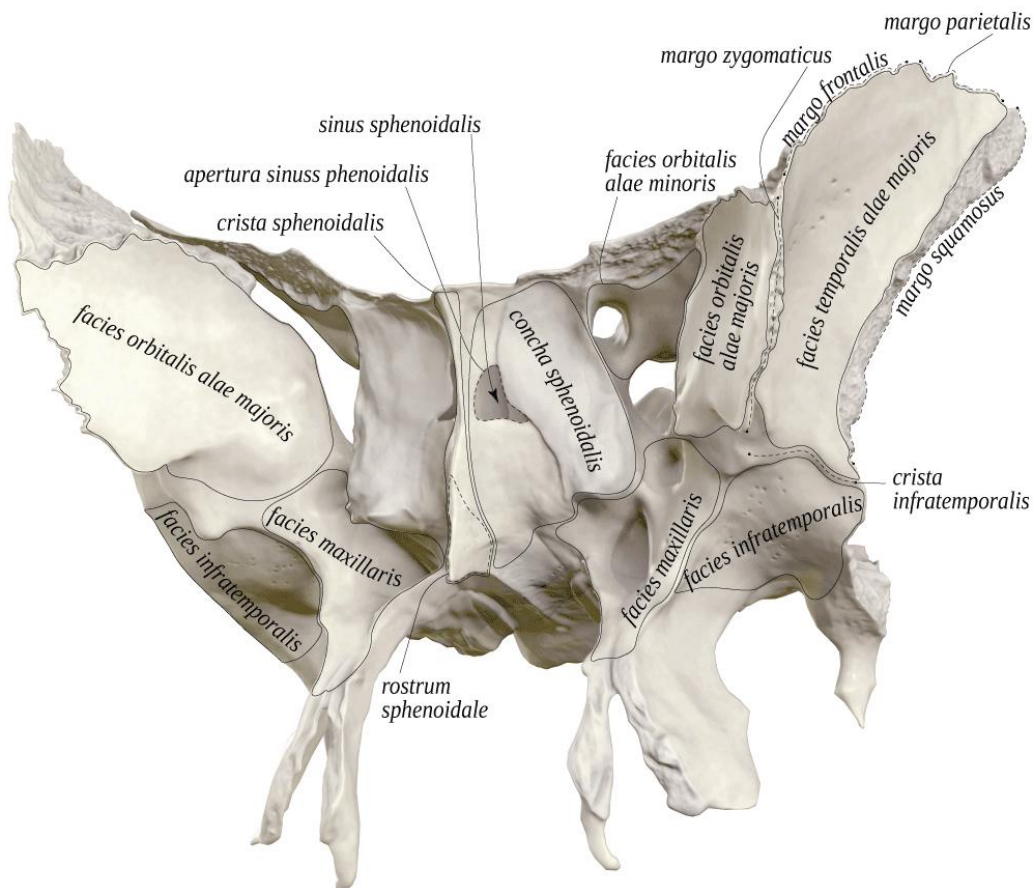

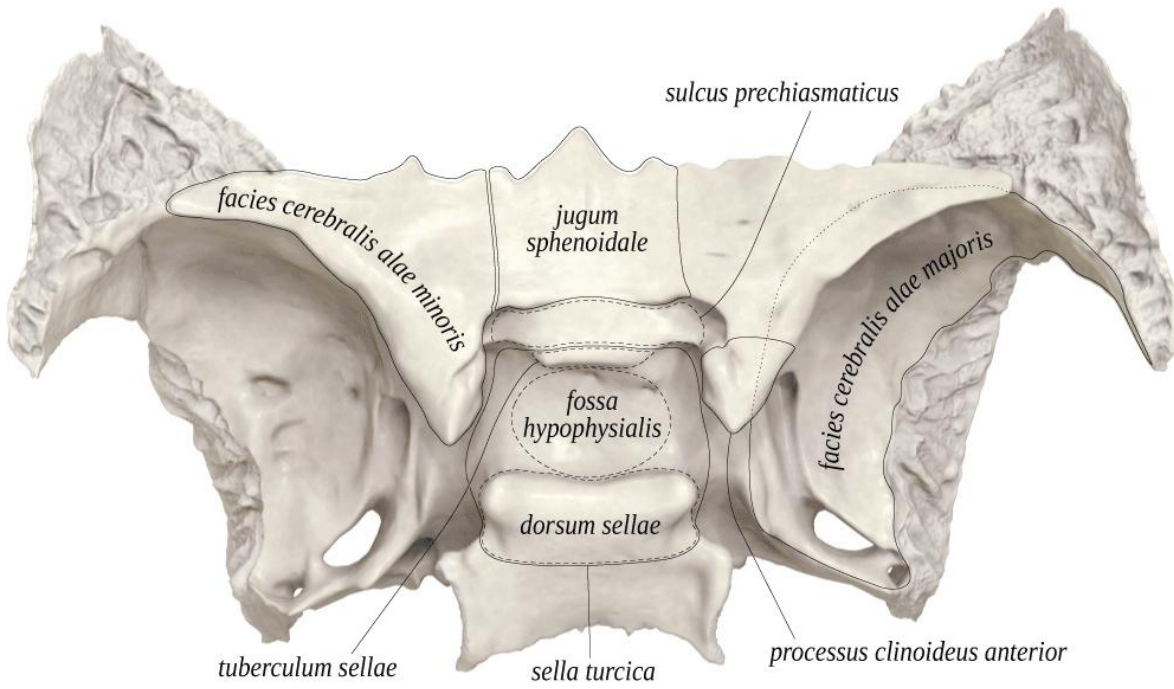

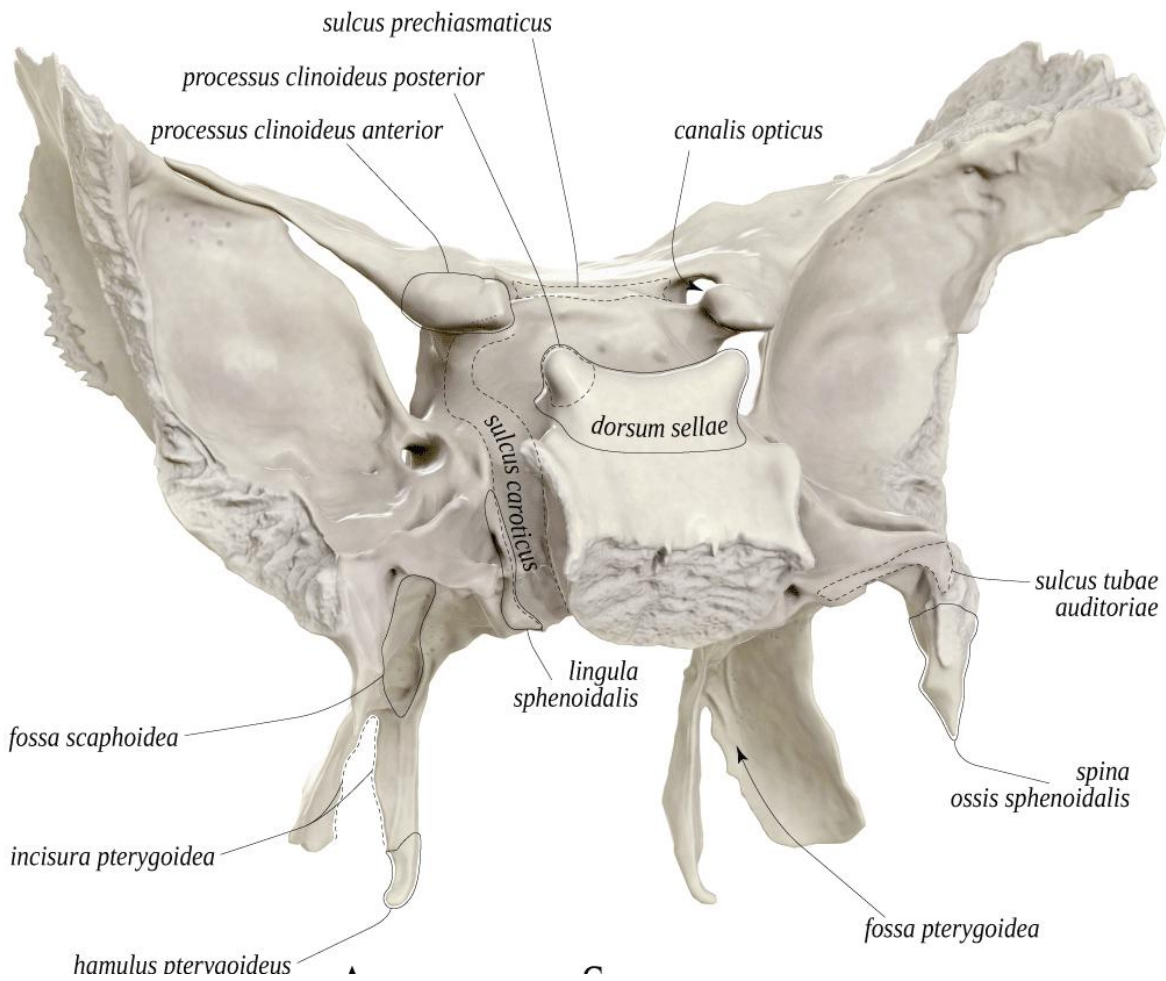

G'ulomov Iqboljon

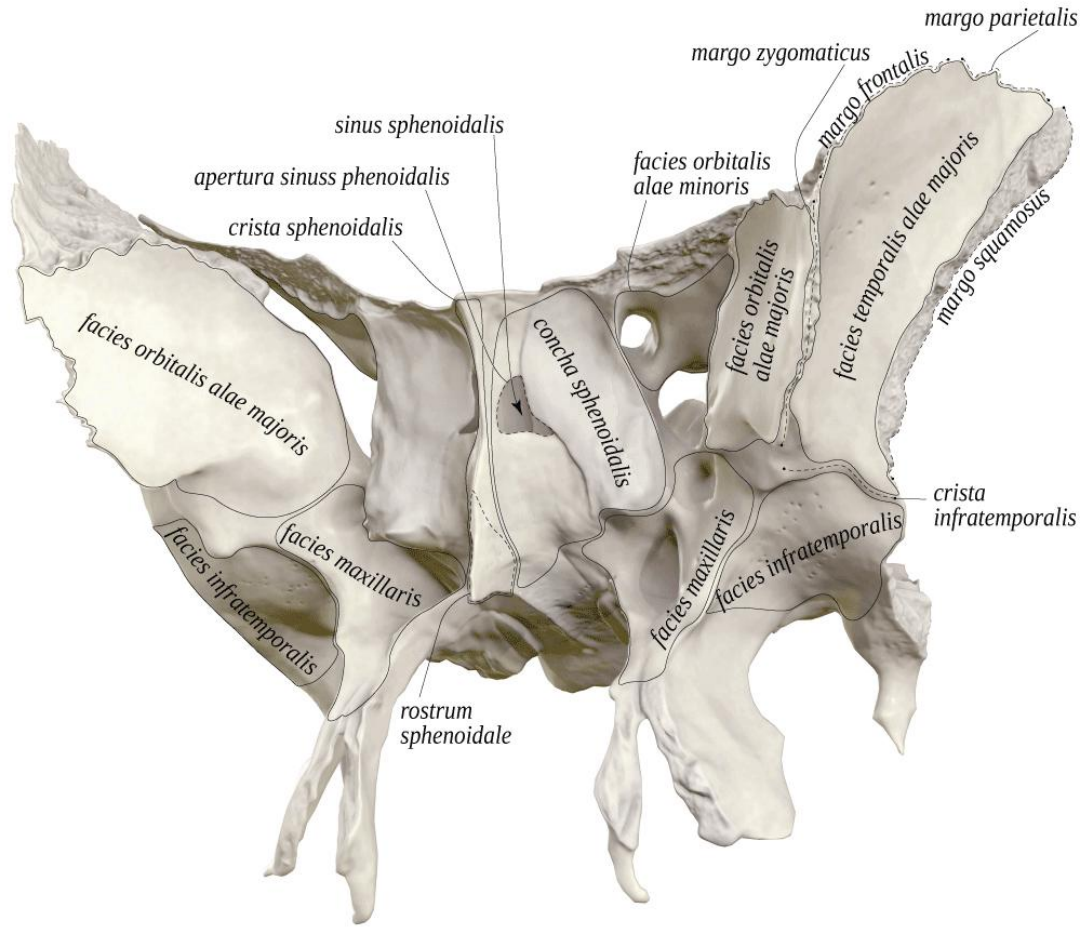

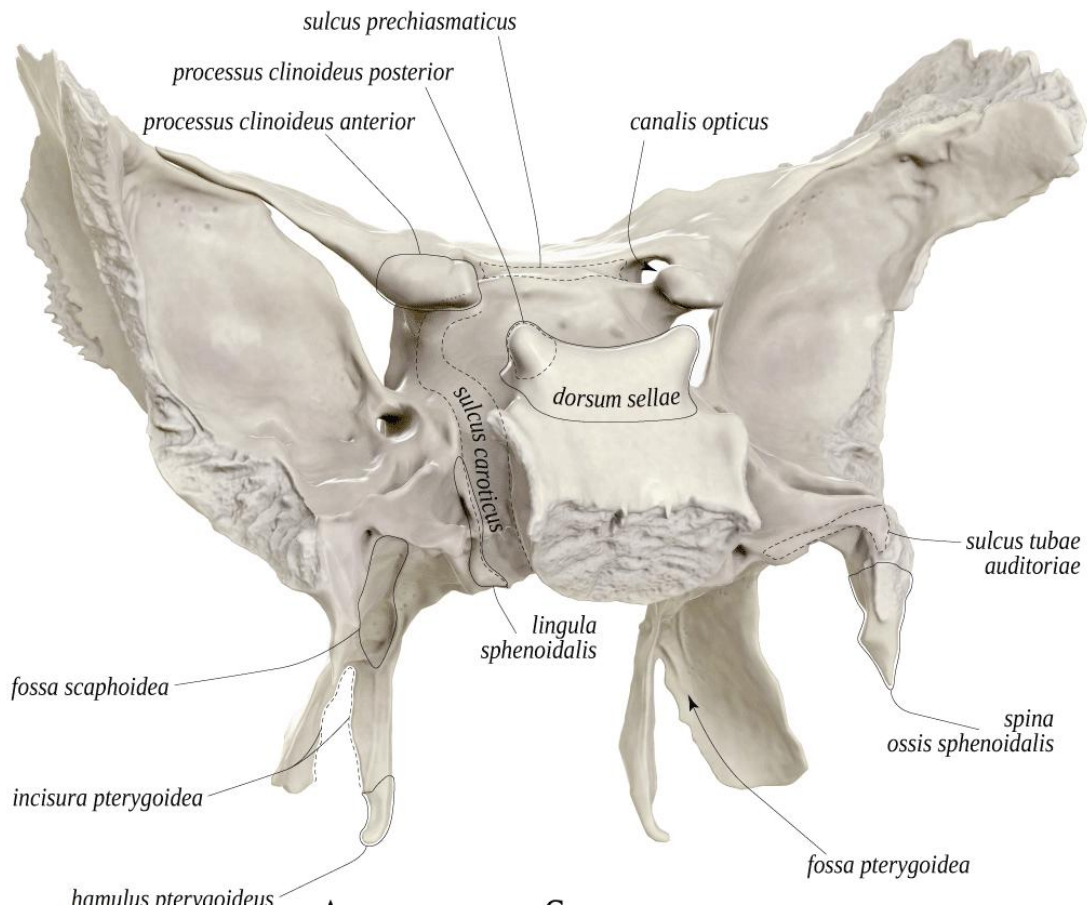

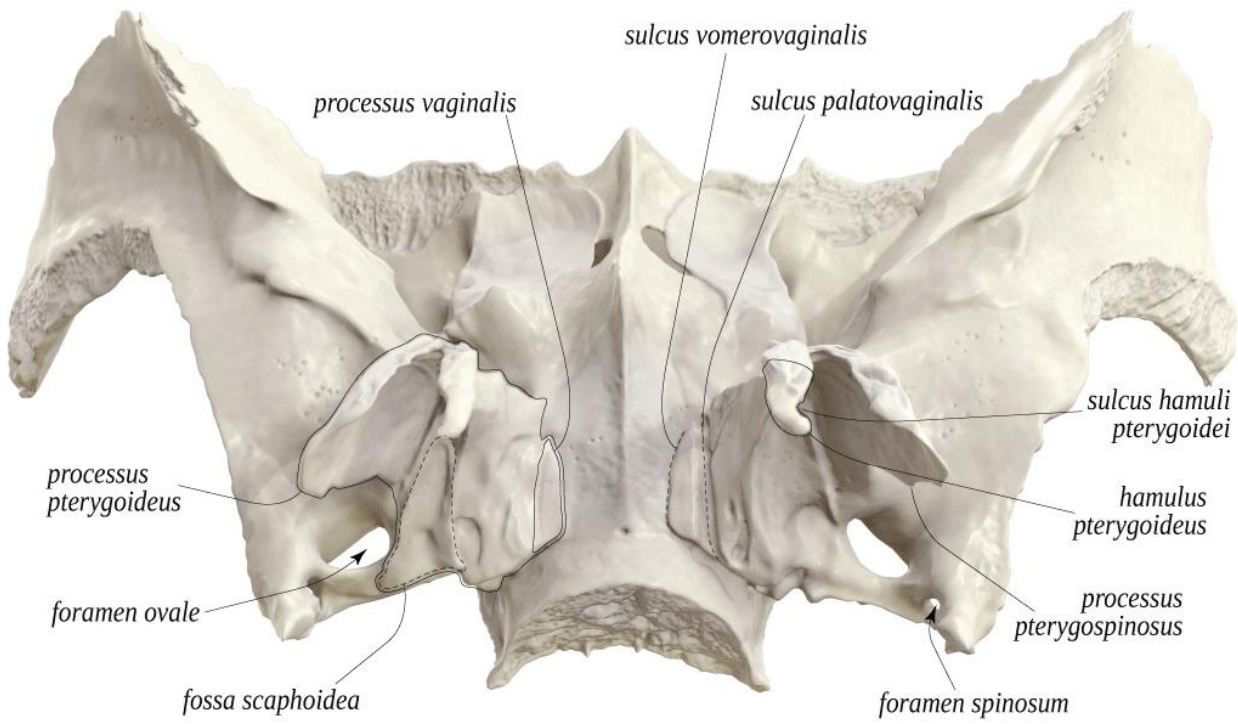

G'ALVIRSIMON SUYAKNING TUZILISHI

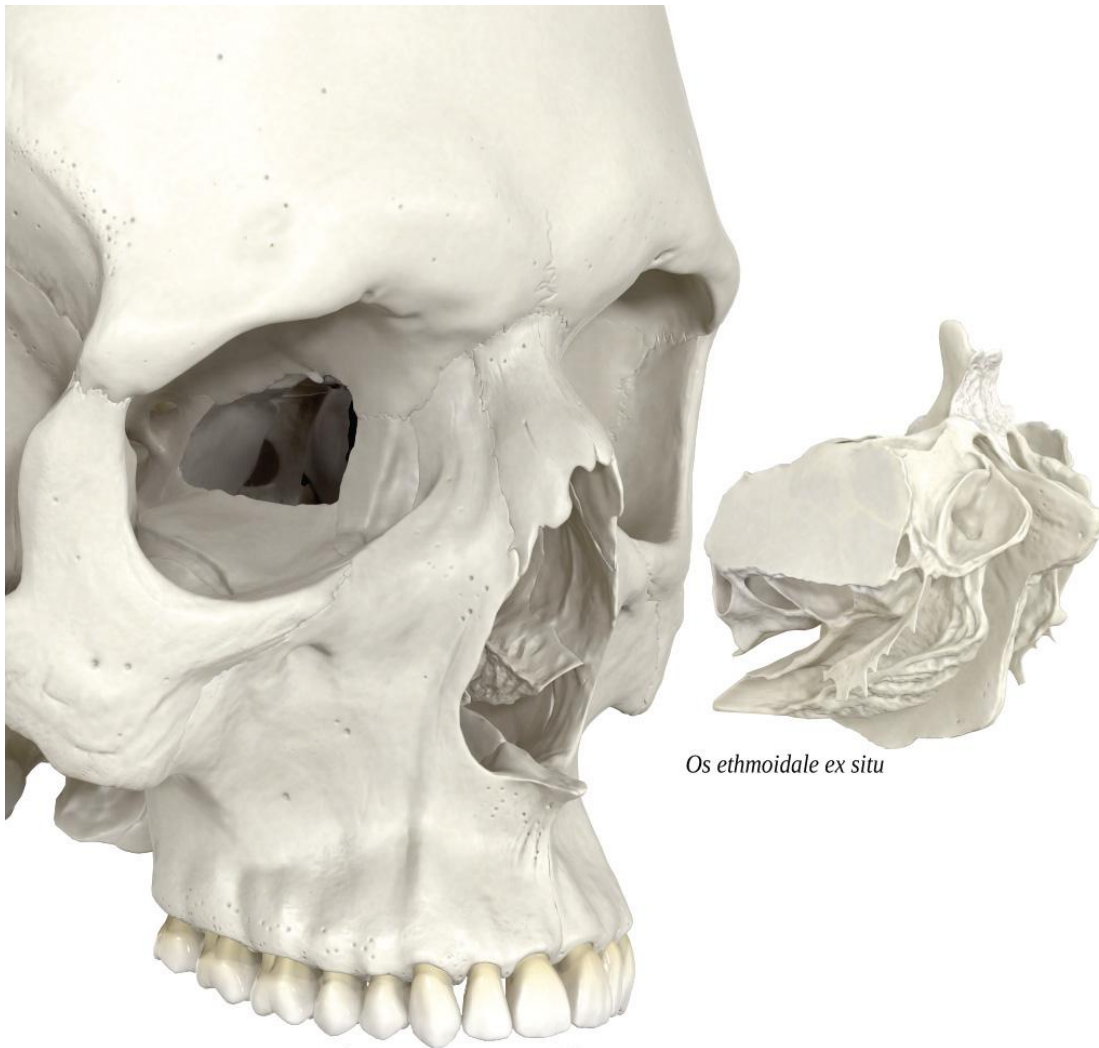

G'ulomov Iqboljon



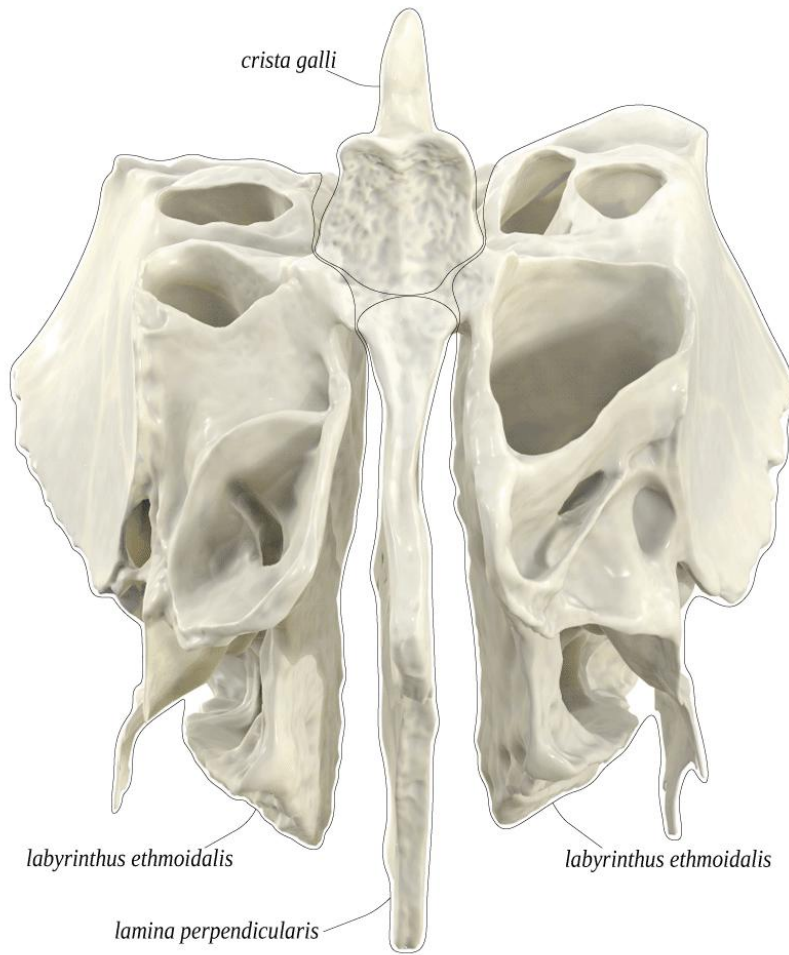

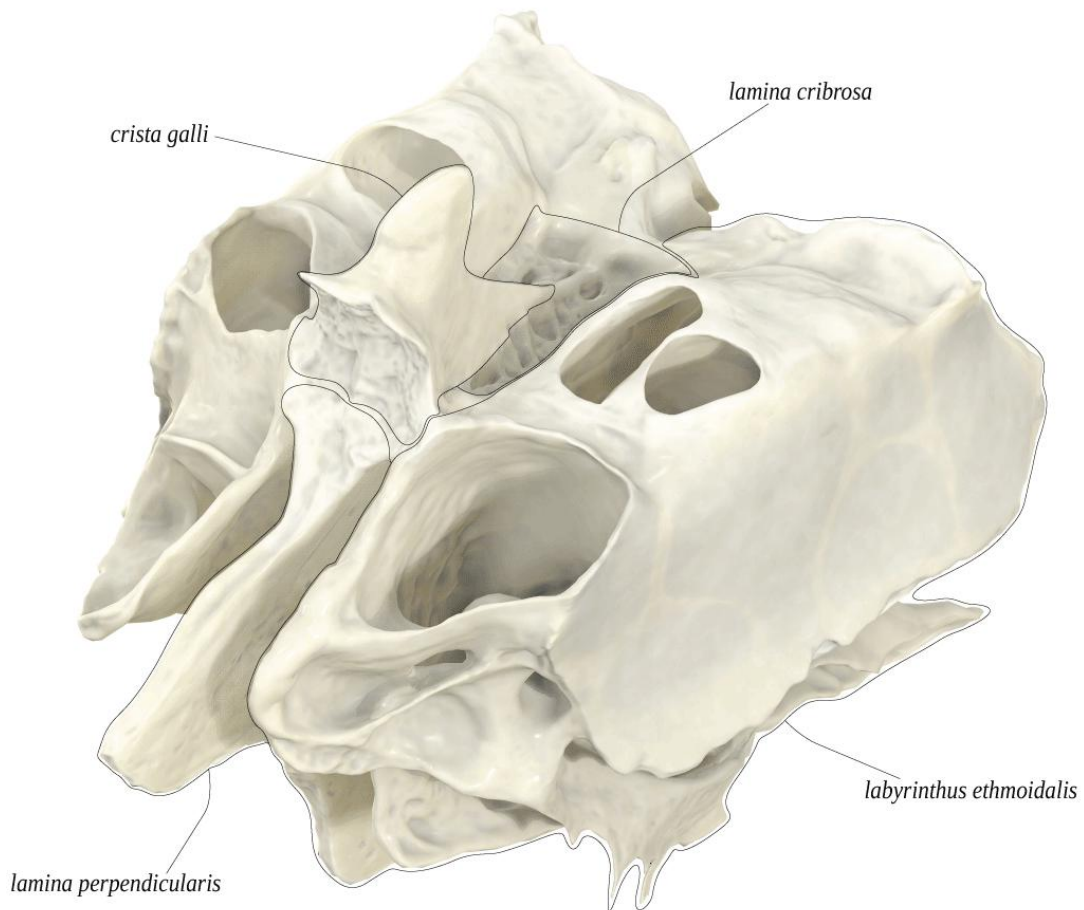

G'ulomov Iqboljon

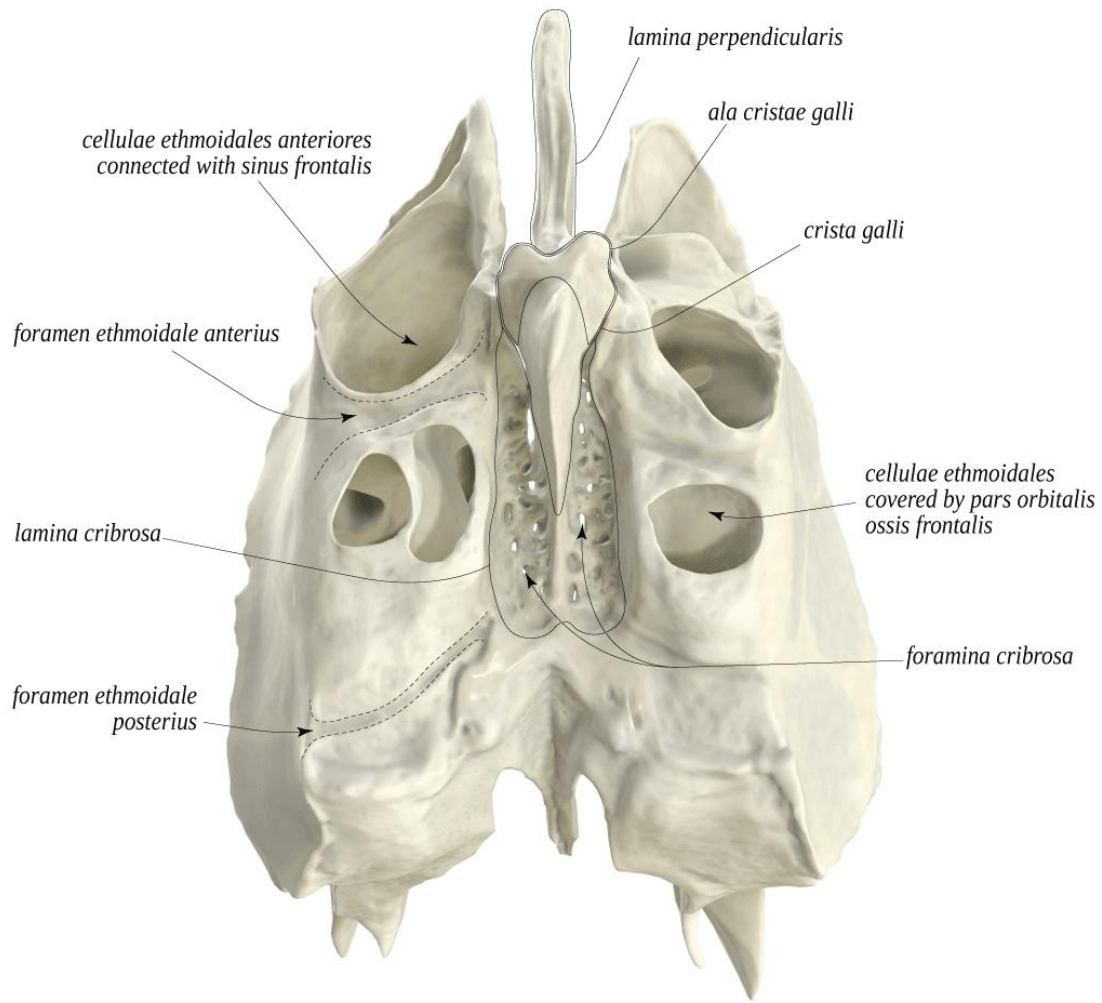

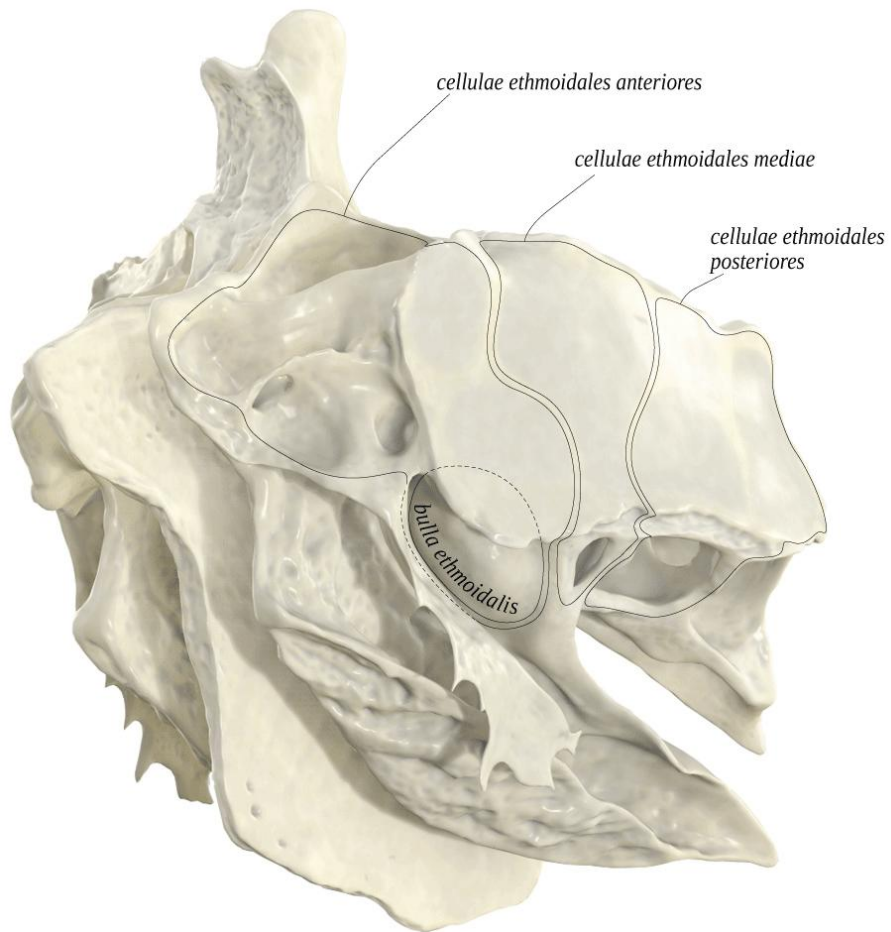

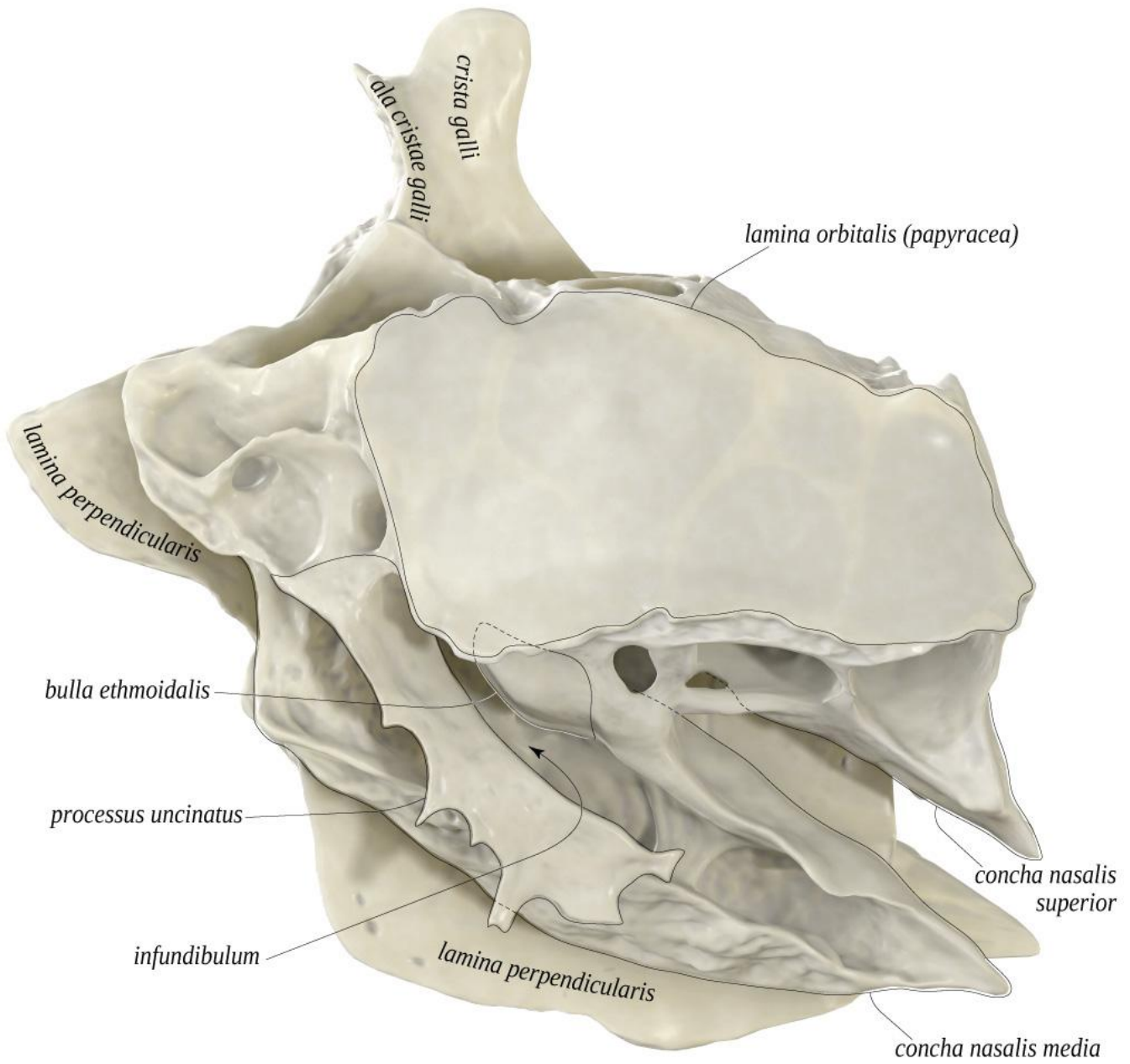

G'ulomov Iqboljon
KALLA SKELETINING KOMPLEKS TUZILISHI





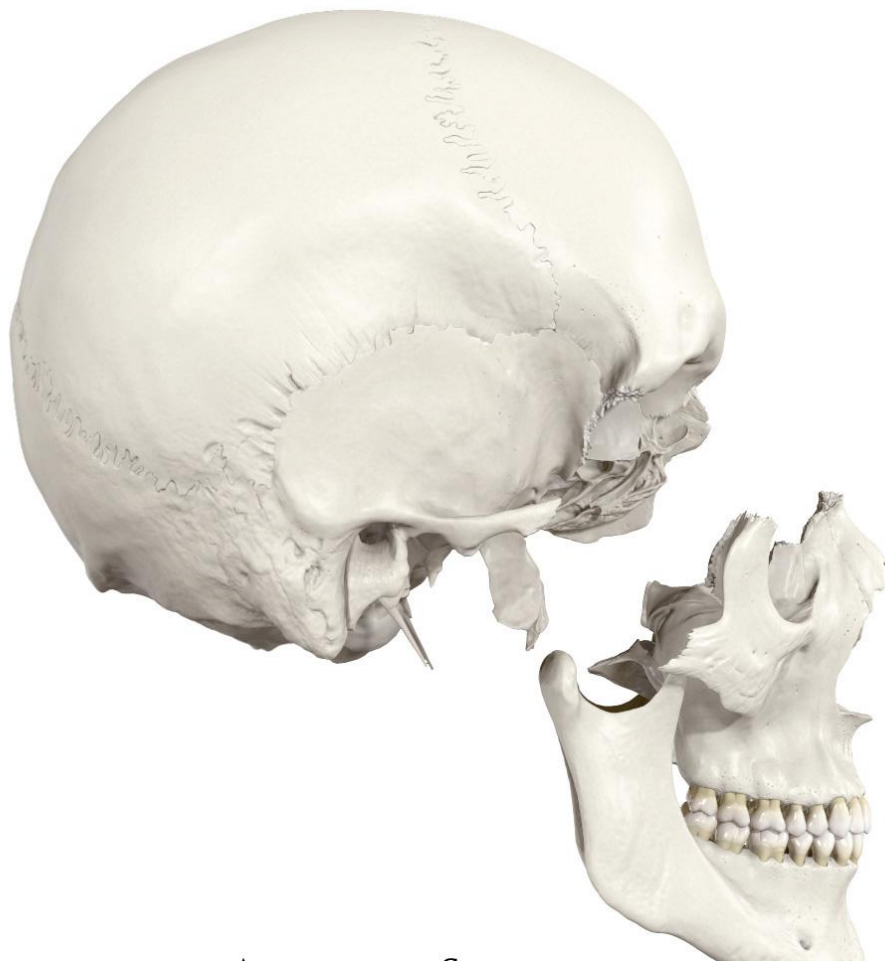

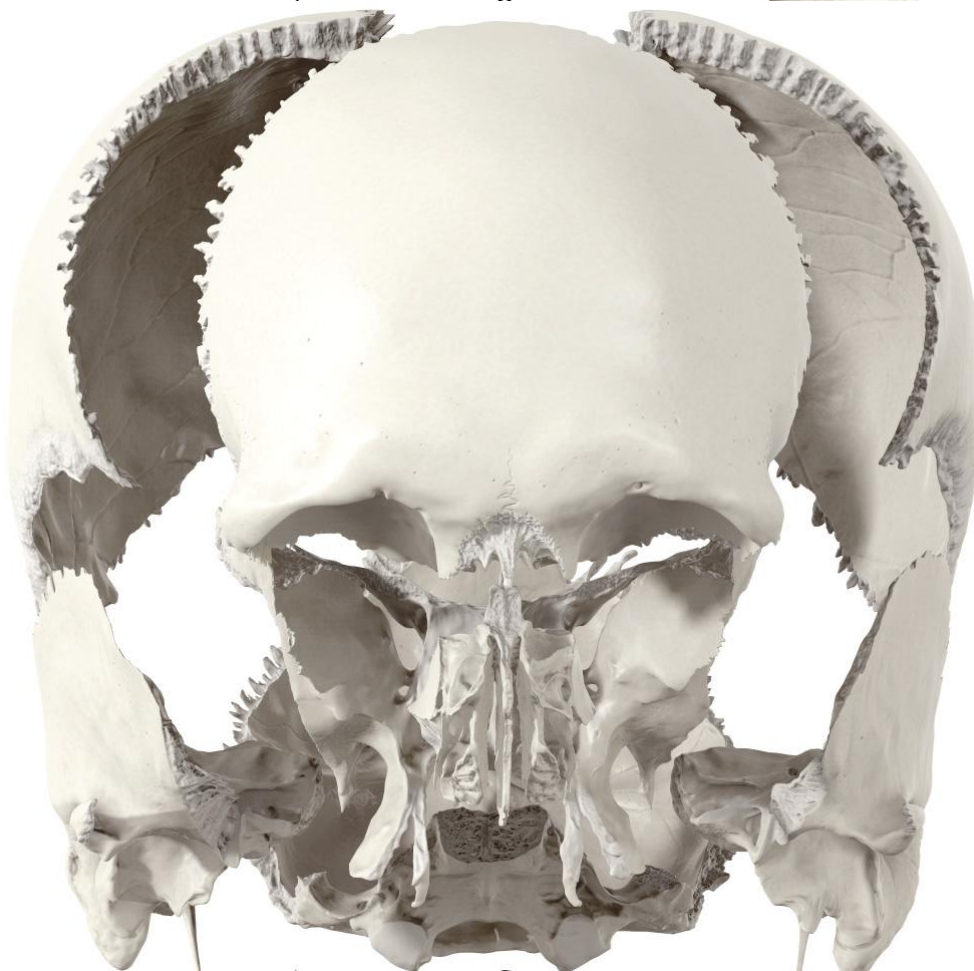

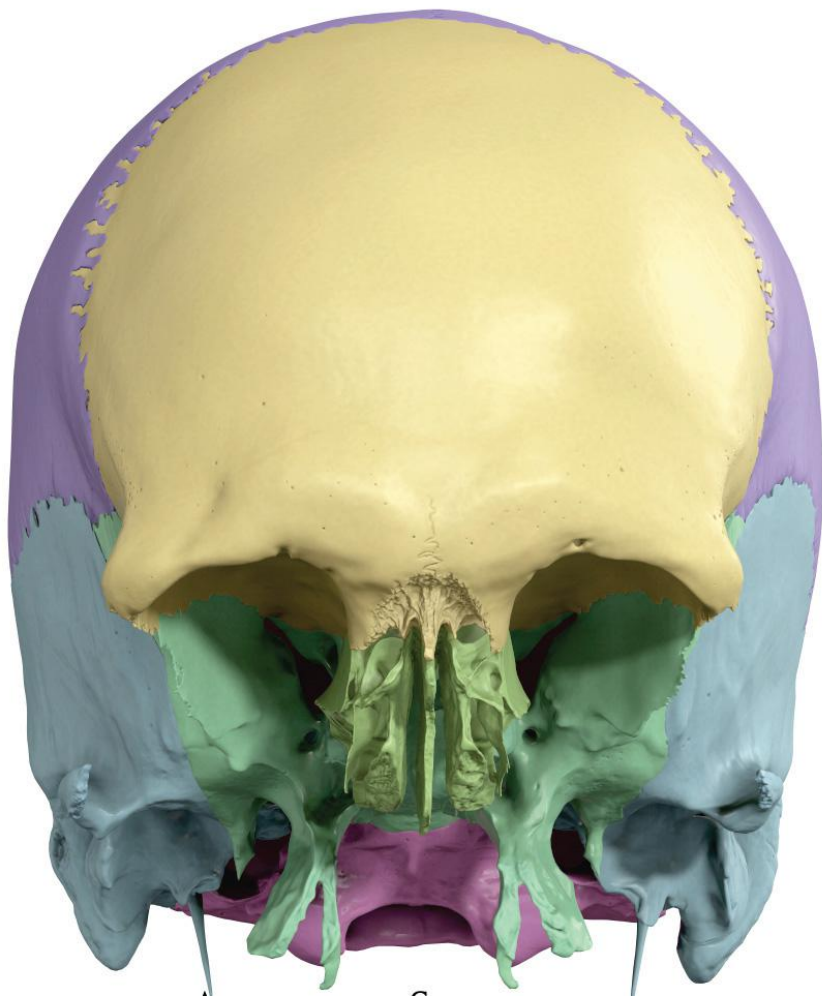

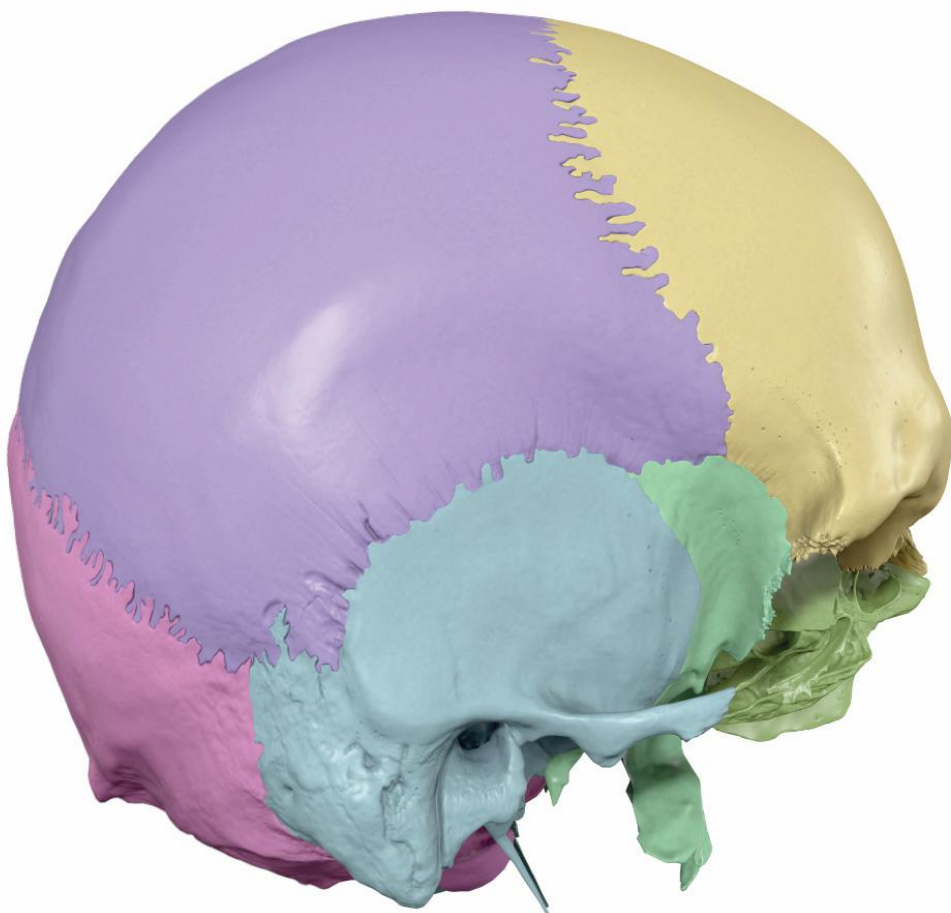

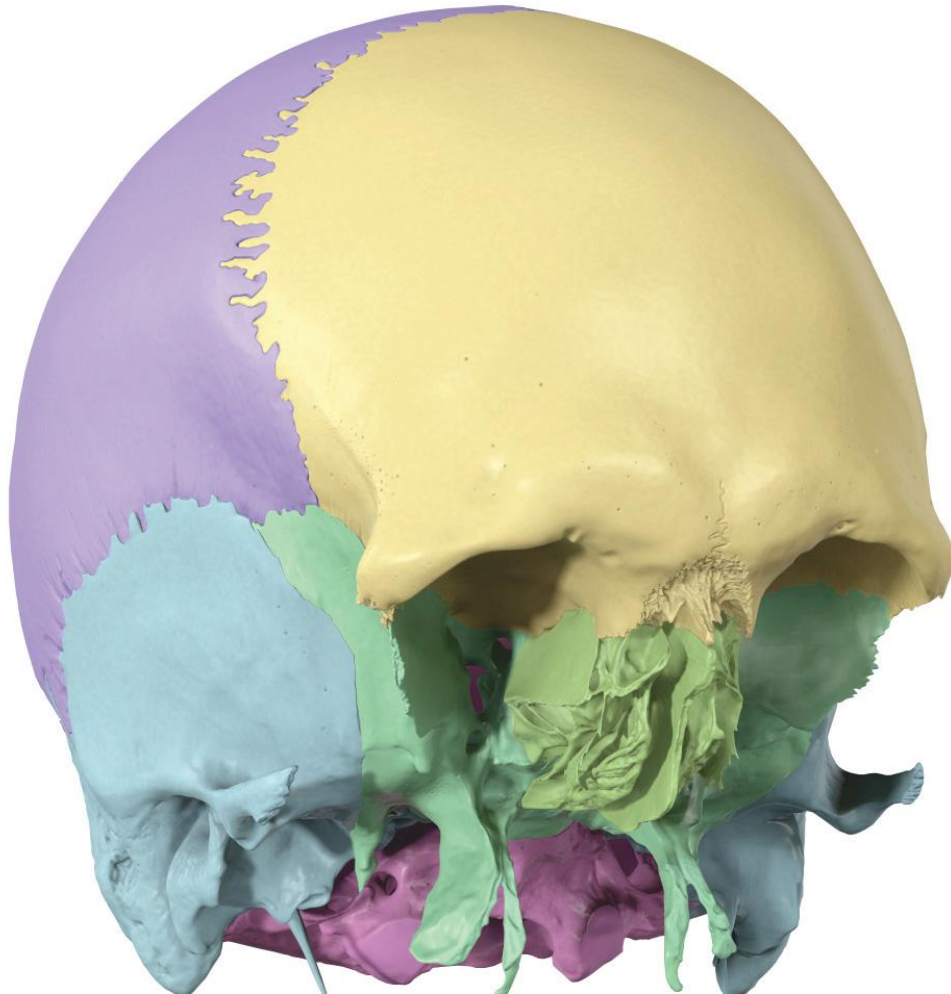

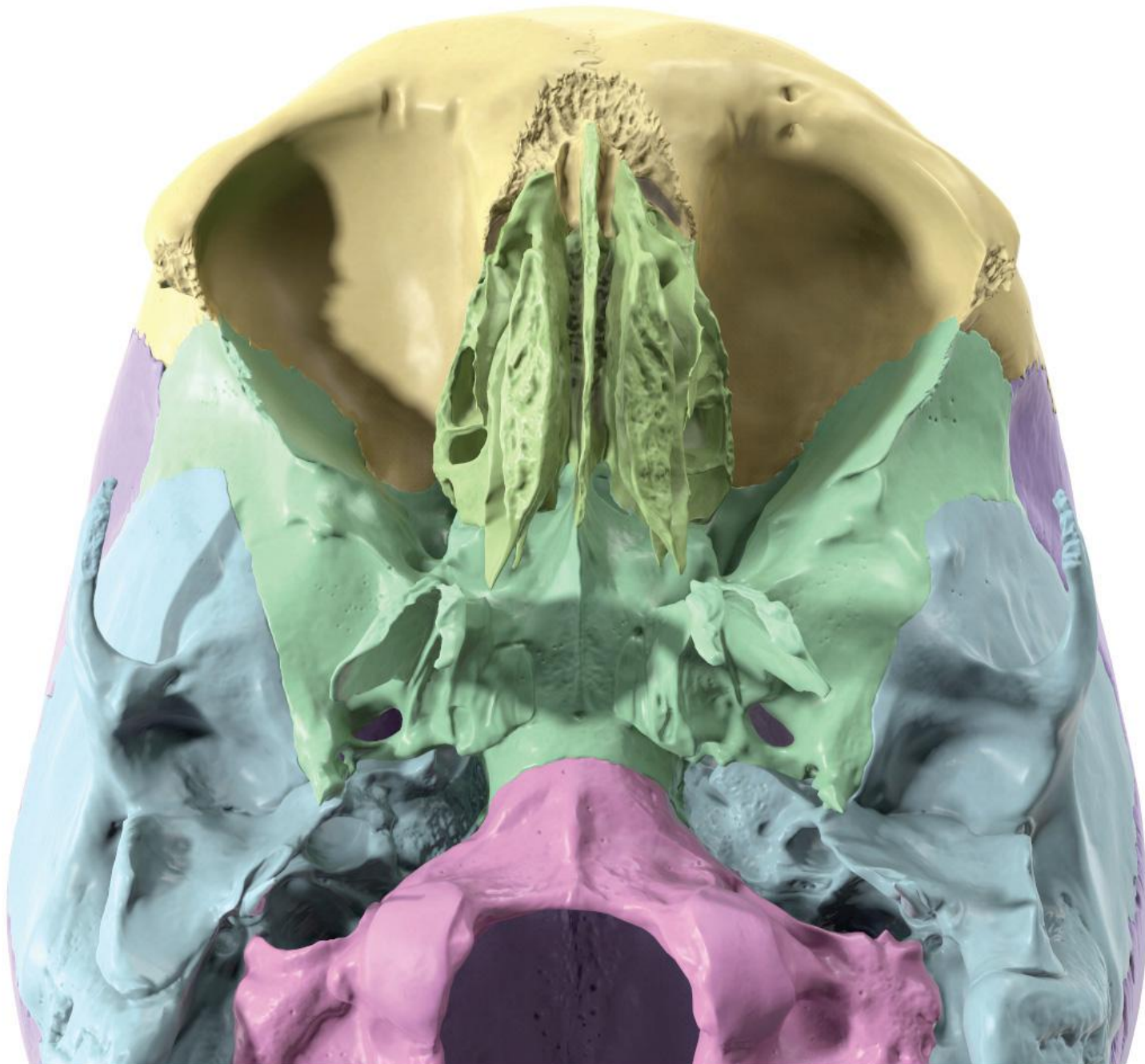

G'ulomov Iqboljon
BURUN SUYAGINING TUZILISHI



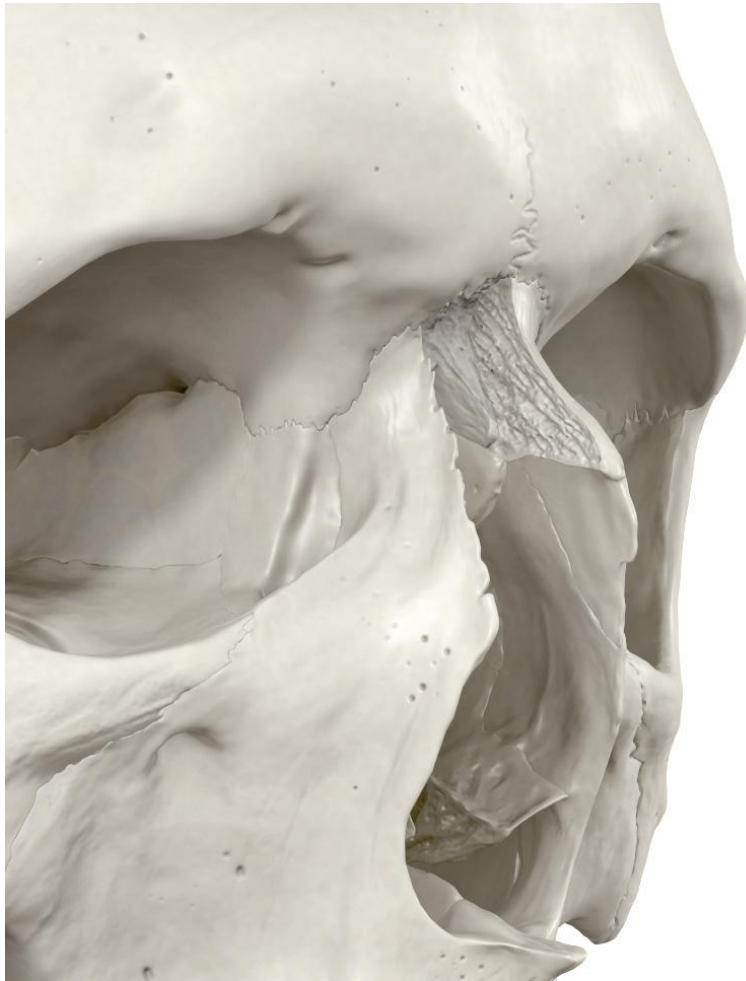

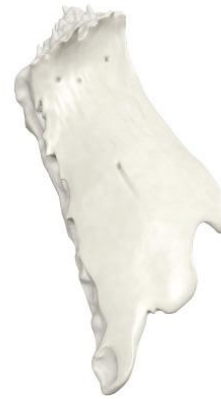

Os nasale dxt. ex situ



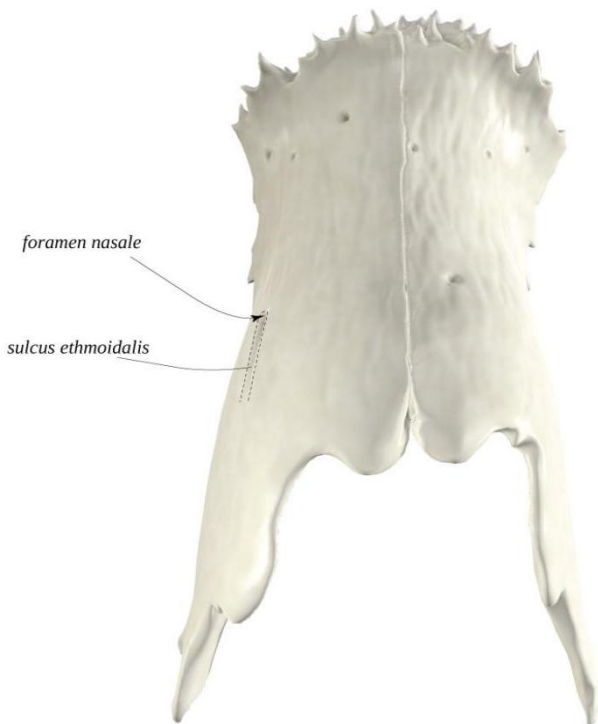

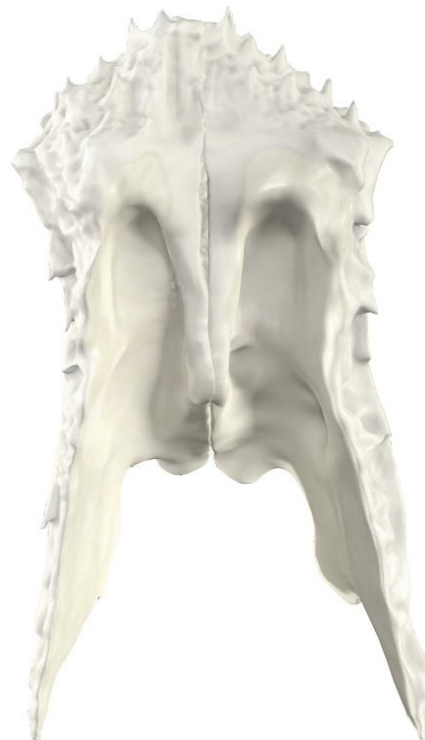

G'ulomov Iqboljon
YUQORI JAG' SUYAGINING TUZILISHI



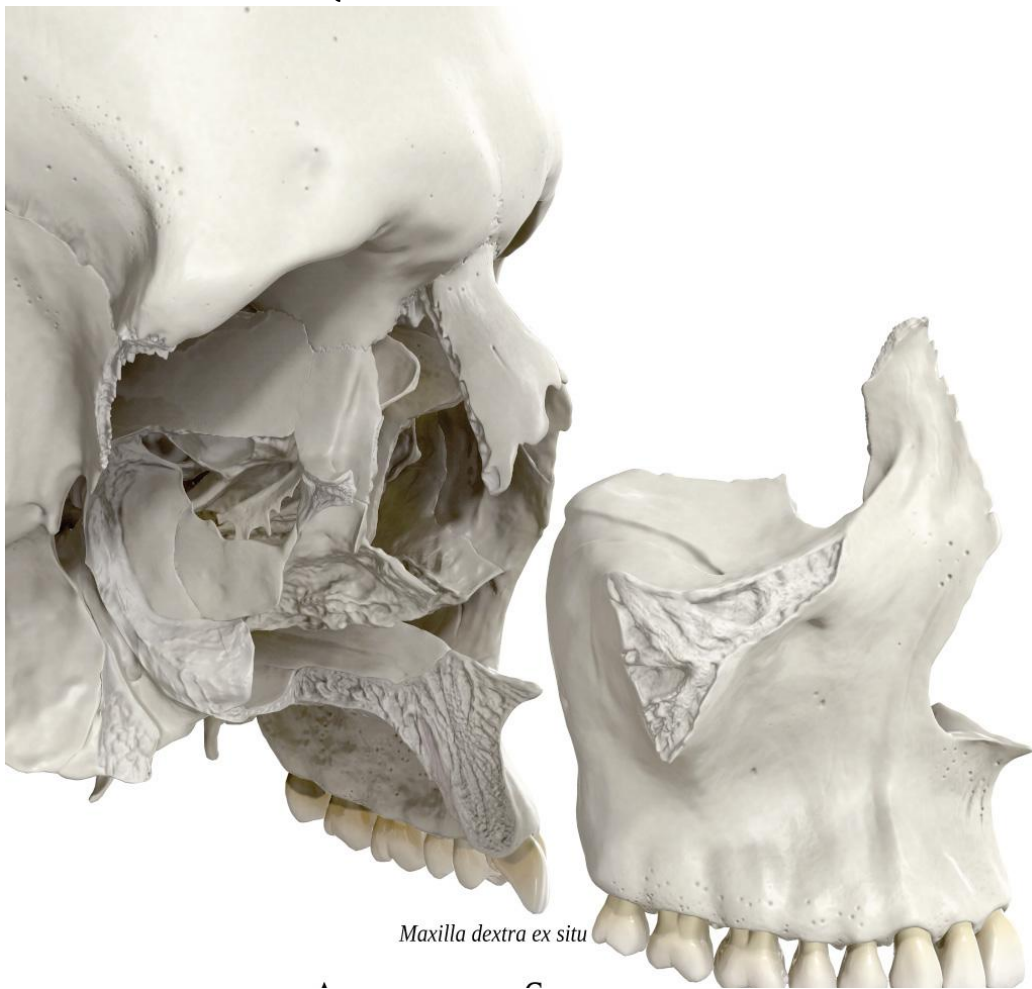

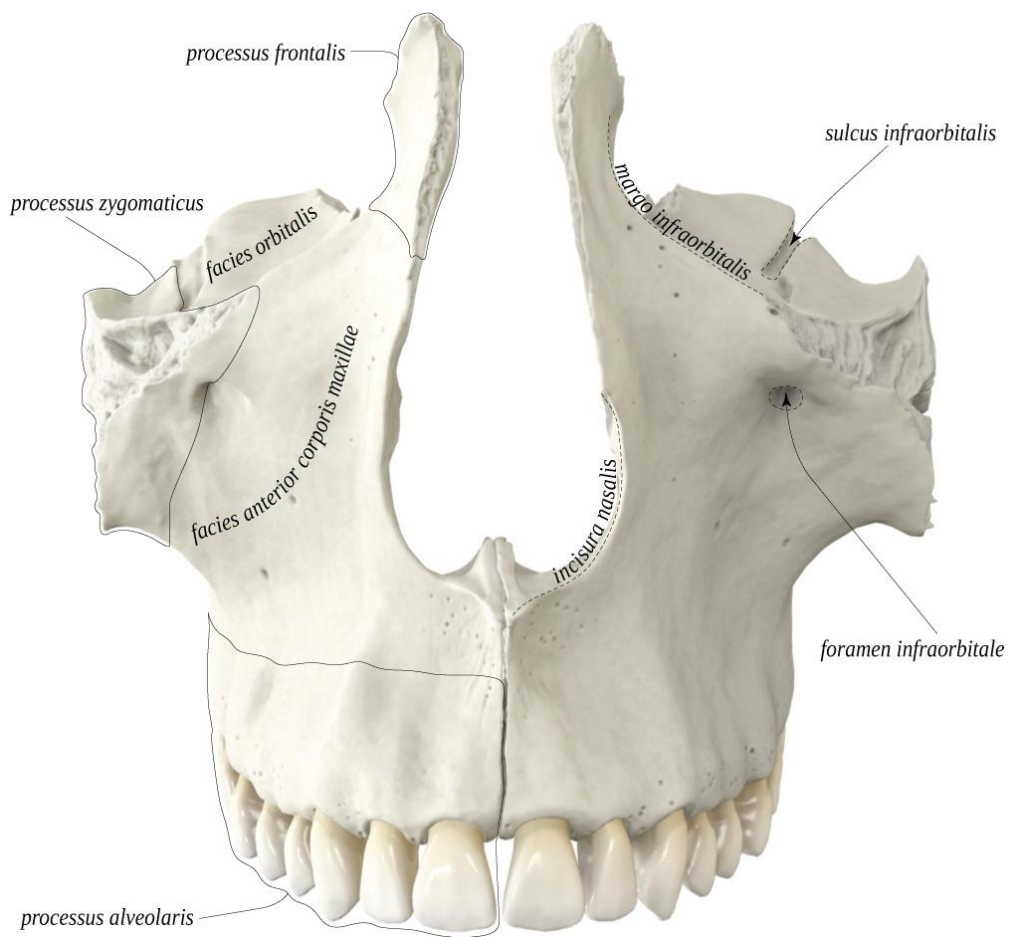

G'ulomov Iqboljon



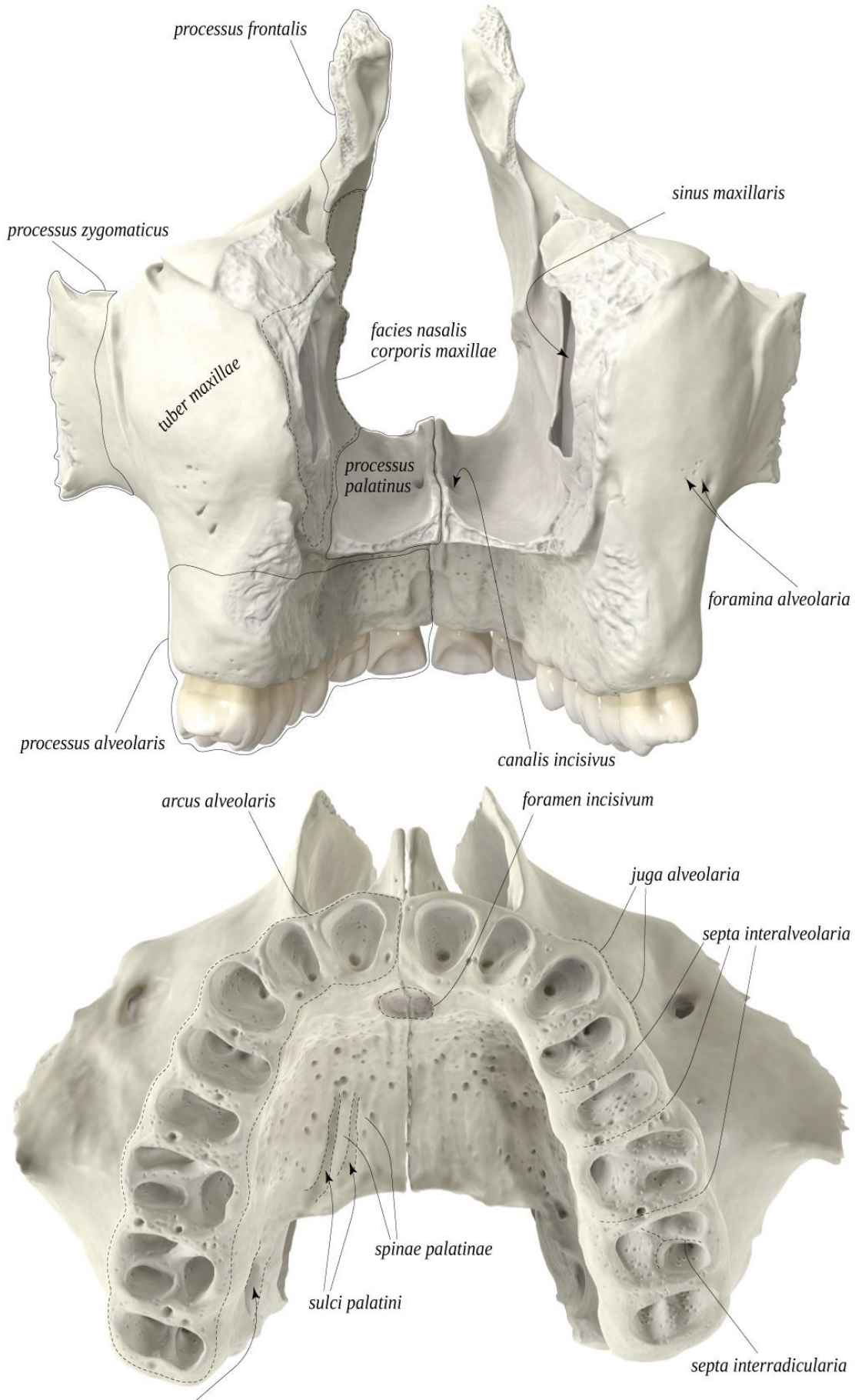

G'ulomov Iqboljon



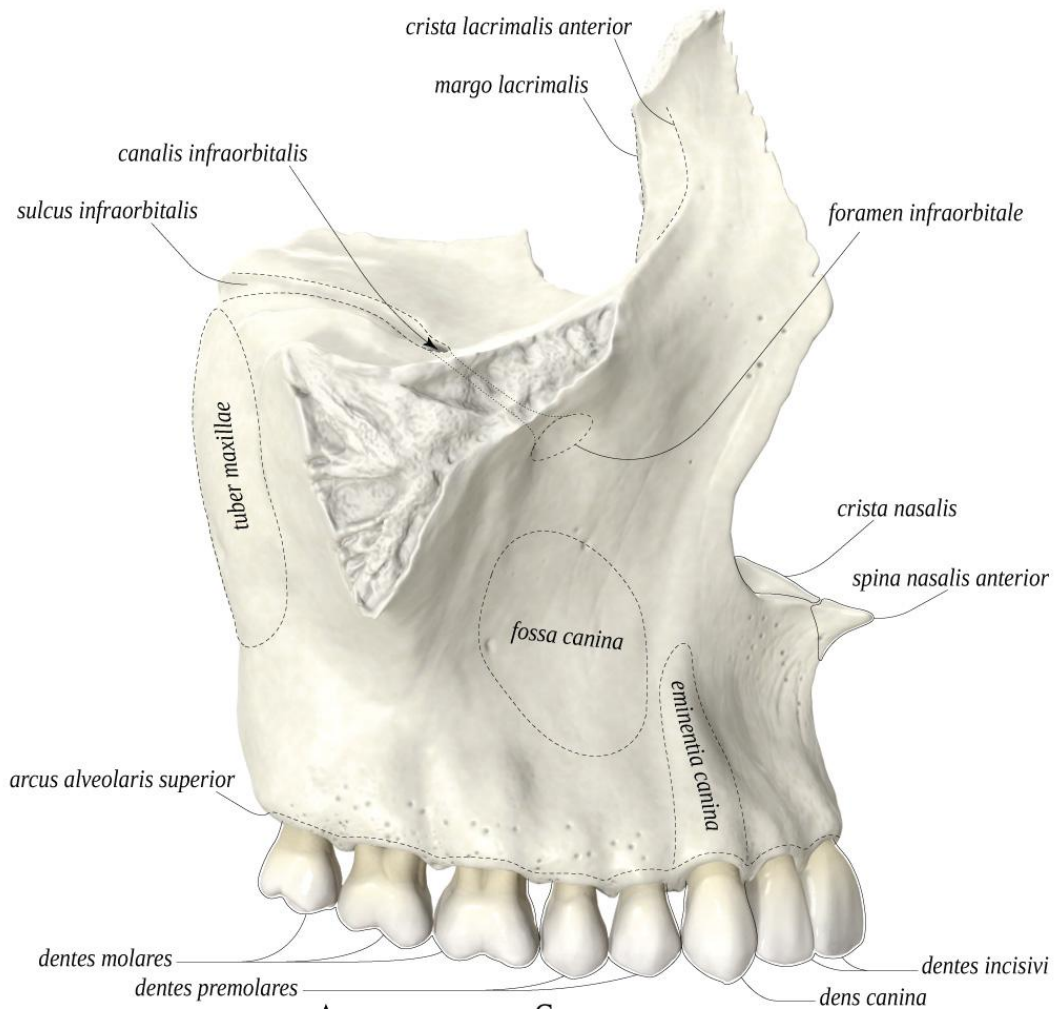

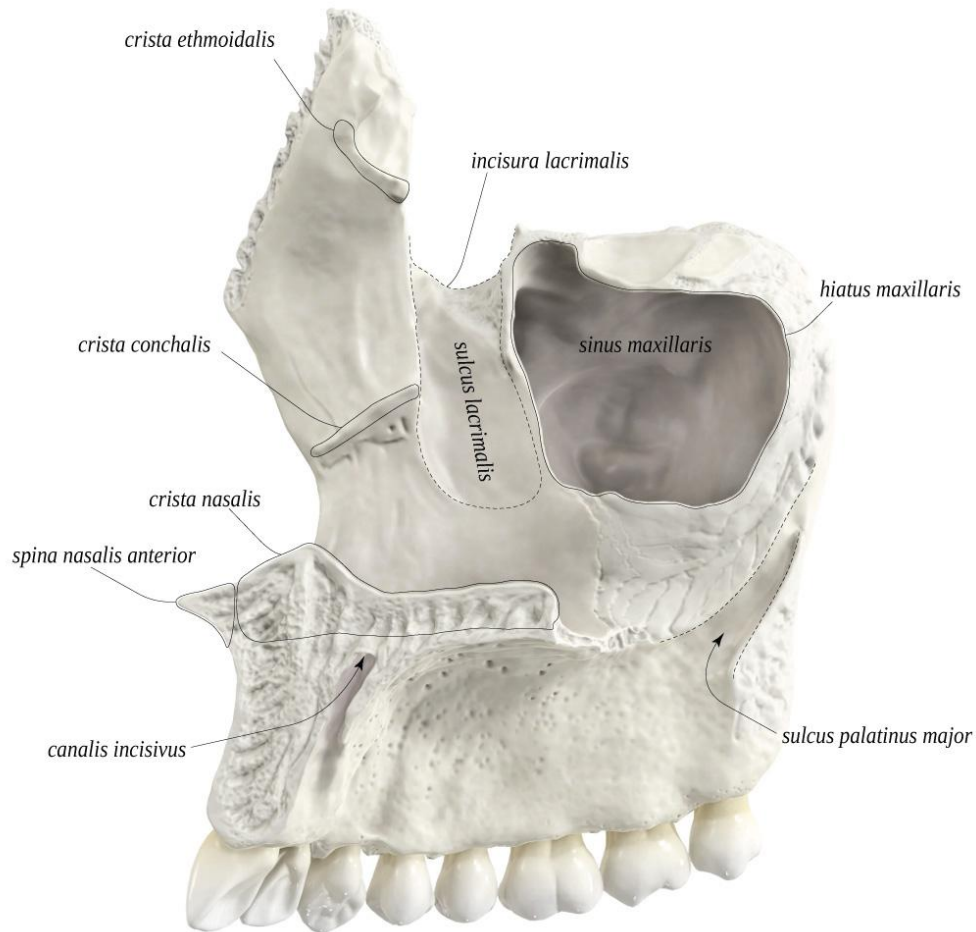

A

C

G'ulomov Iqboljon
KO'Z YOSH SUYAGINING TUZILISHI

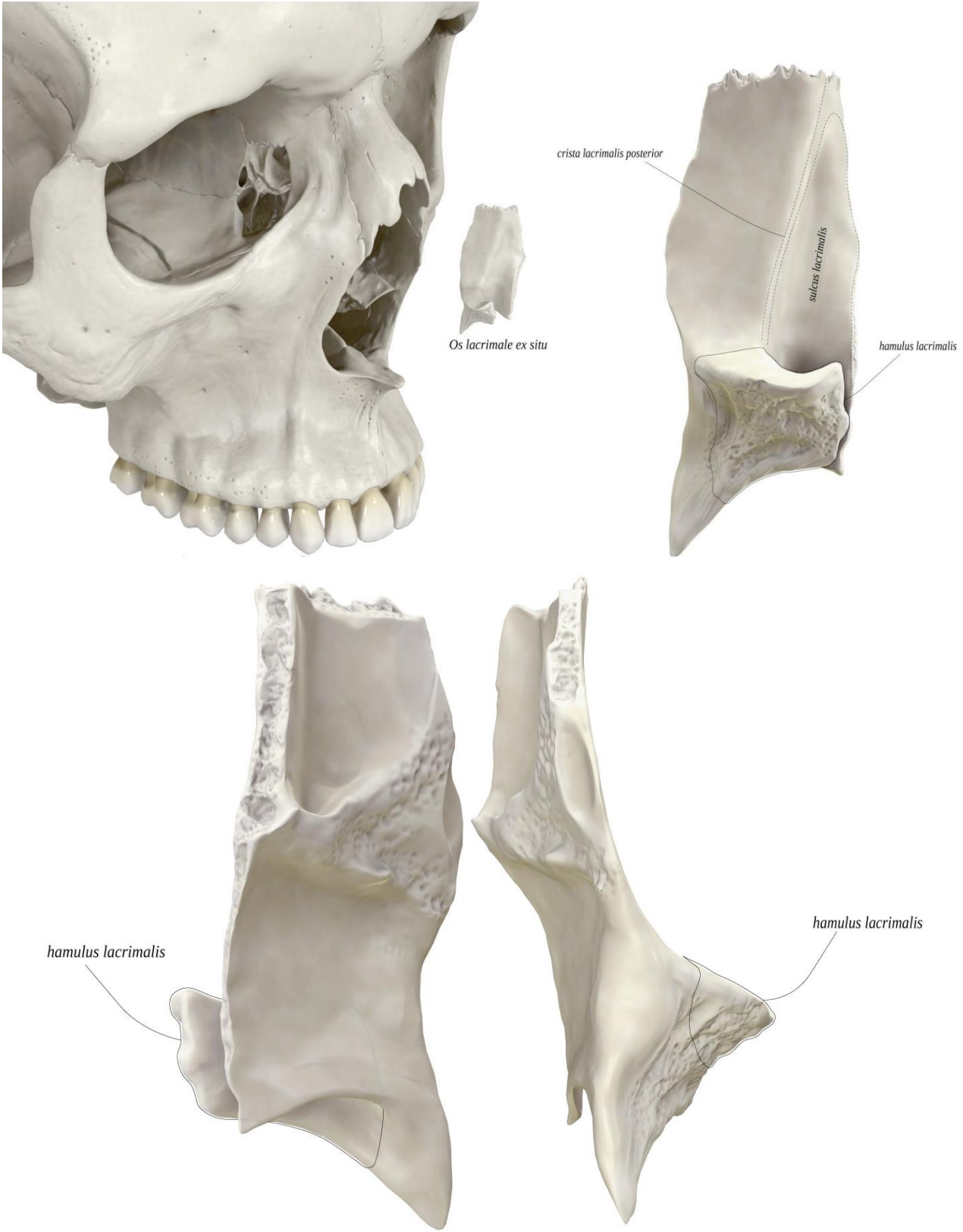

G'ulomov Iqboljon
YANOQ SUYAGINING TUZILISHI

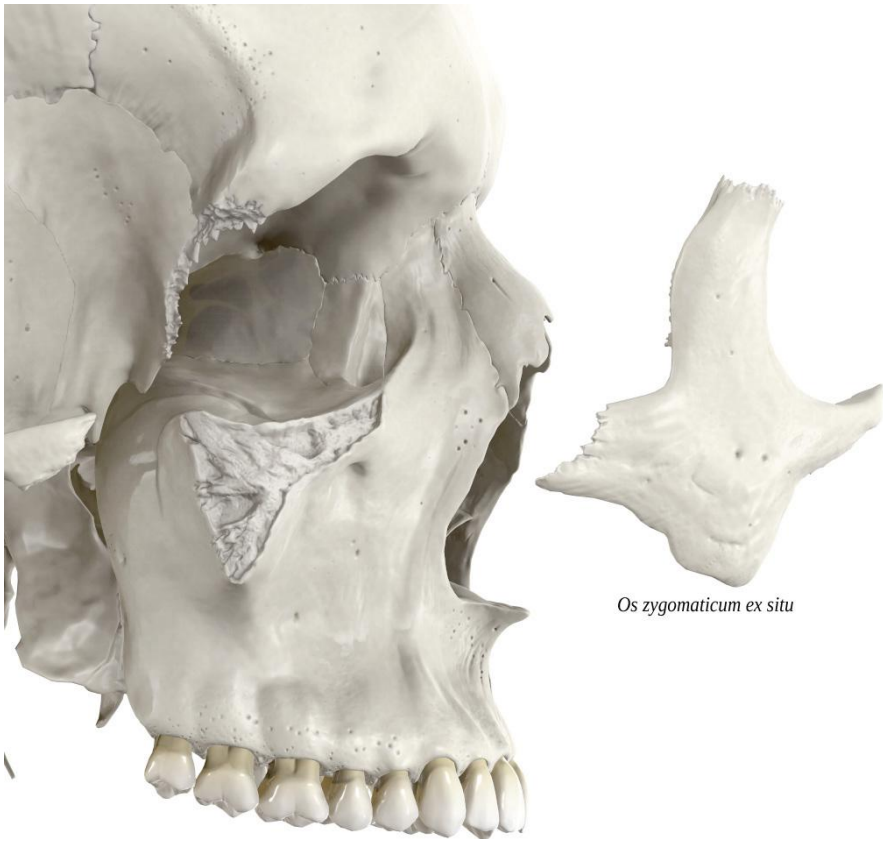

Os zygomaticum ex situ

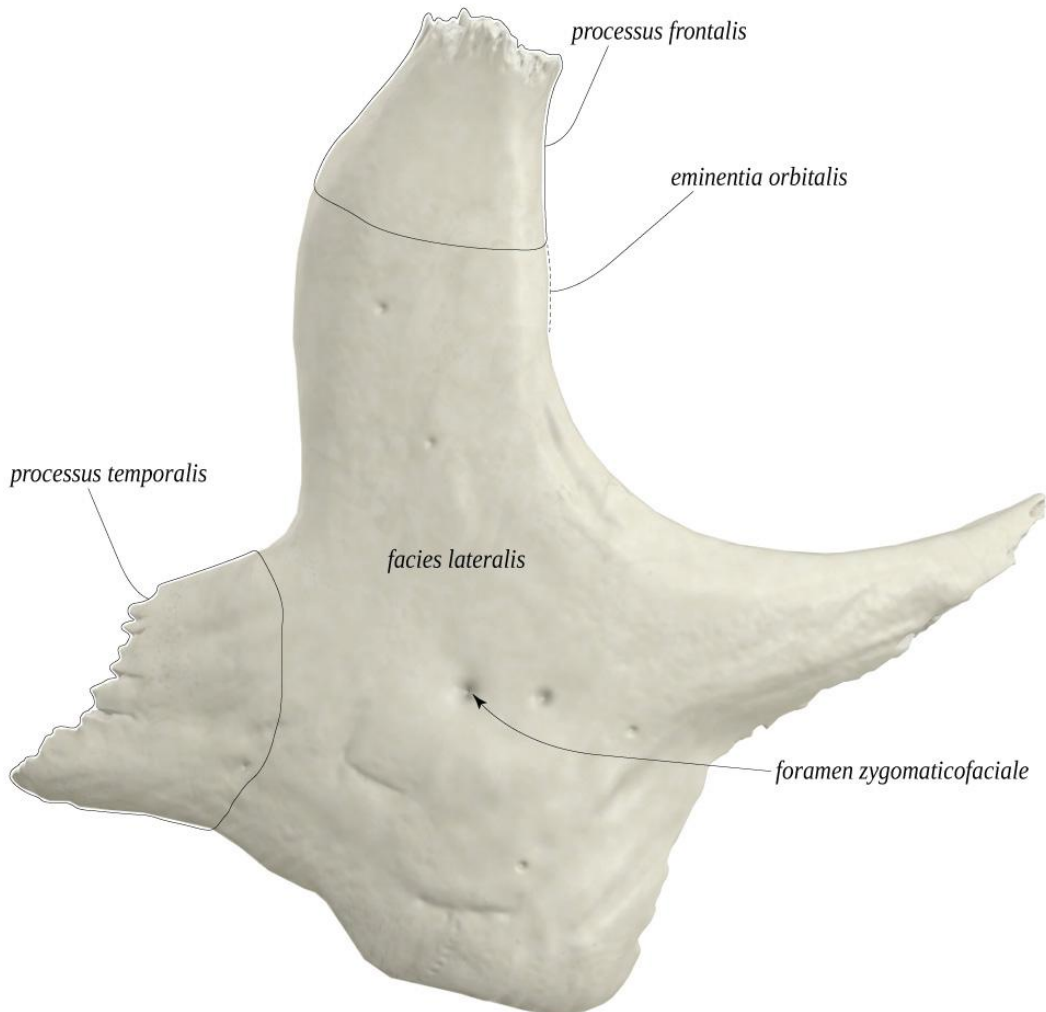

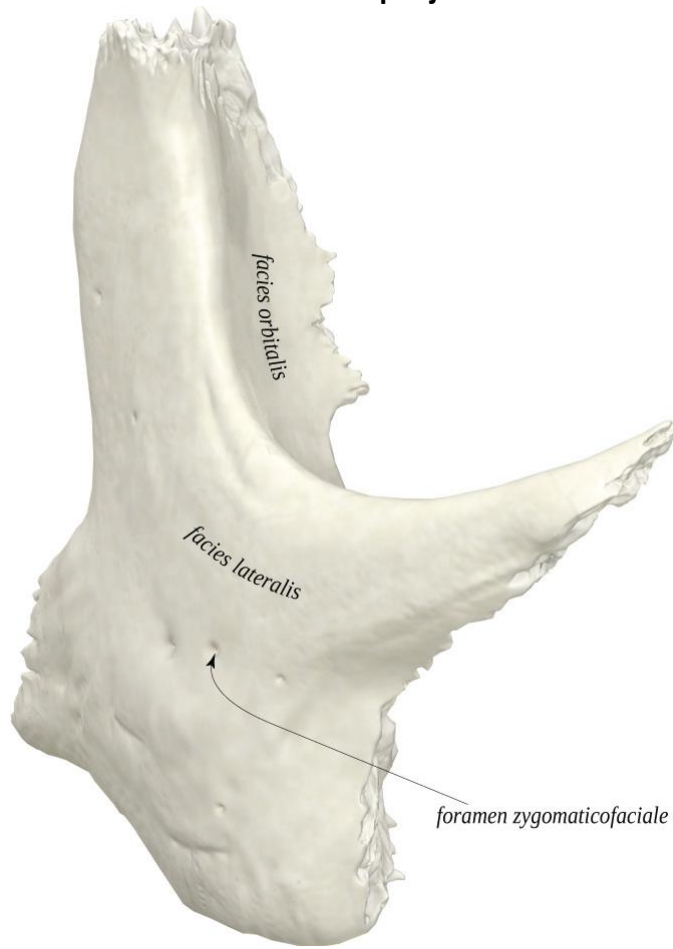

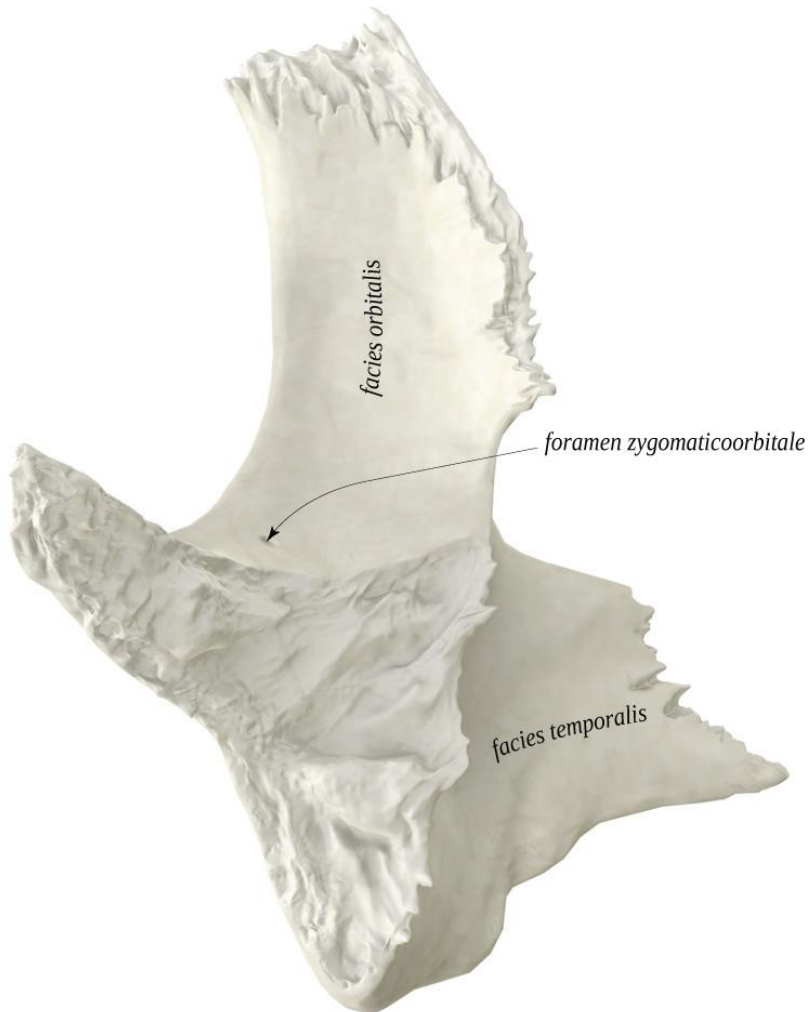

G'ulomov Iqboljon



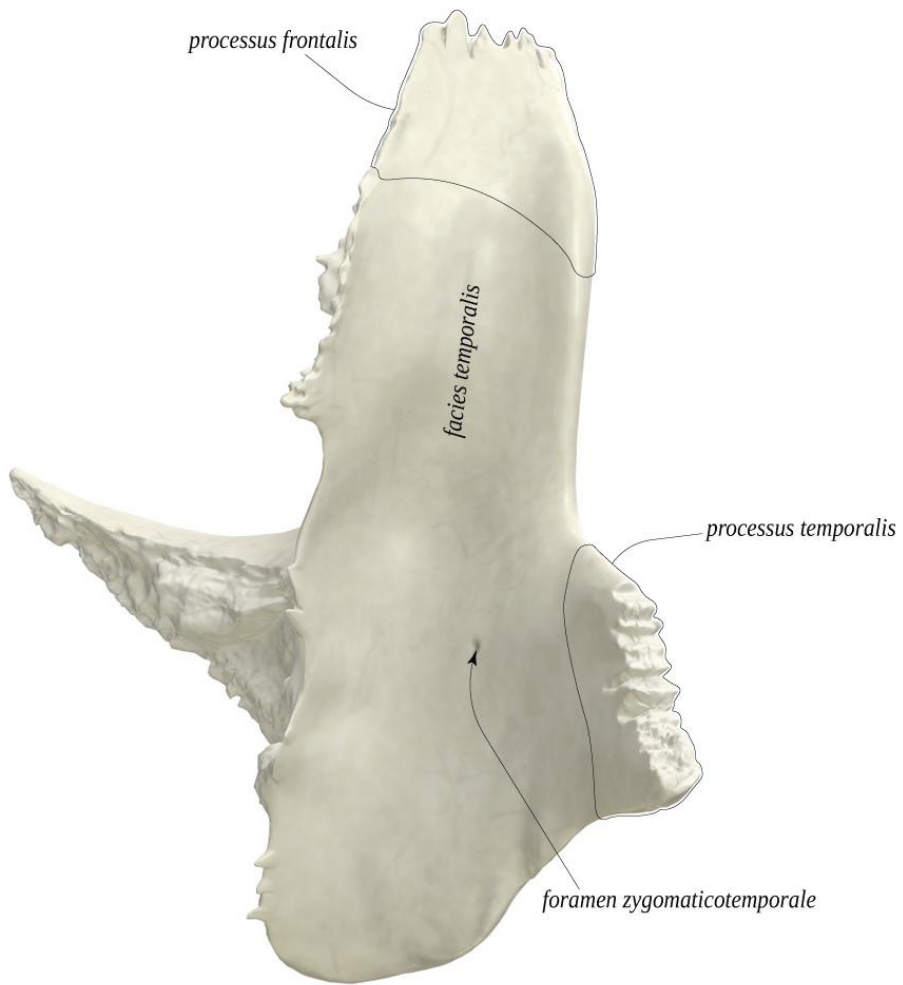

TANGLAY SUYAGINING TUZILISHI

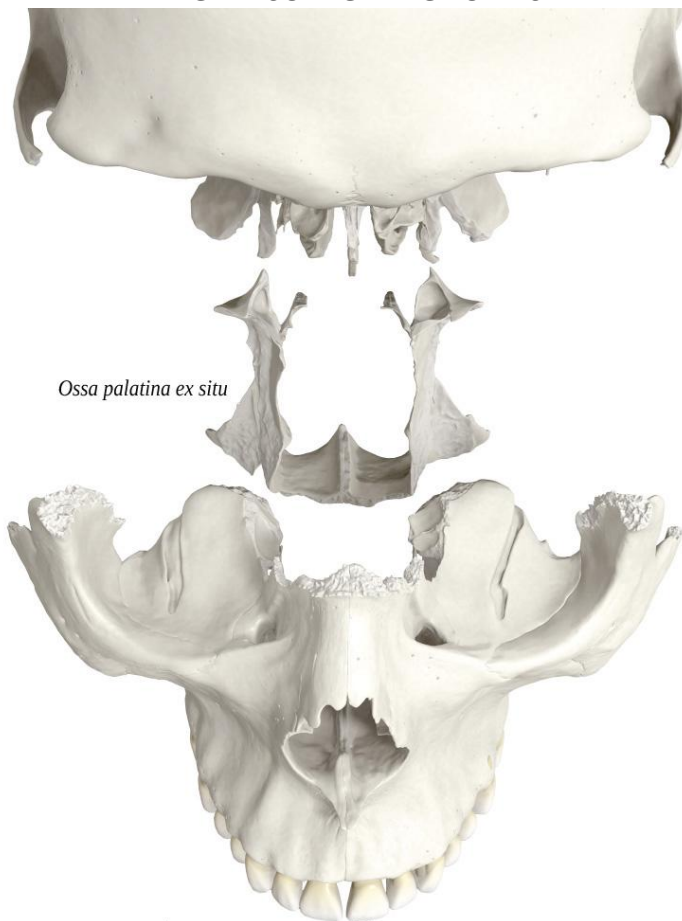

G'ulomov Iqboljon



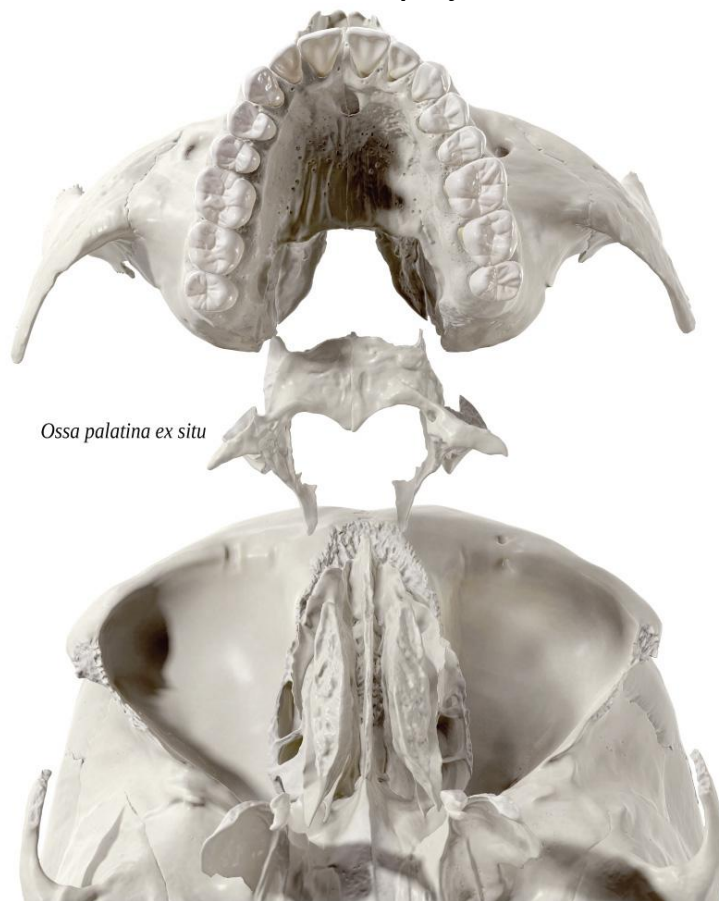

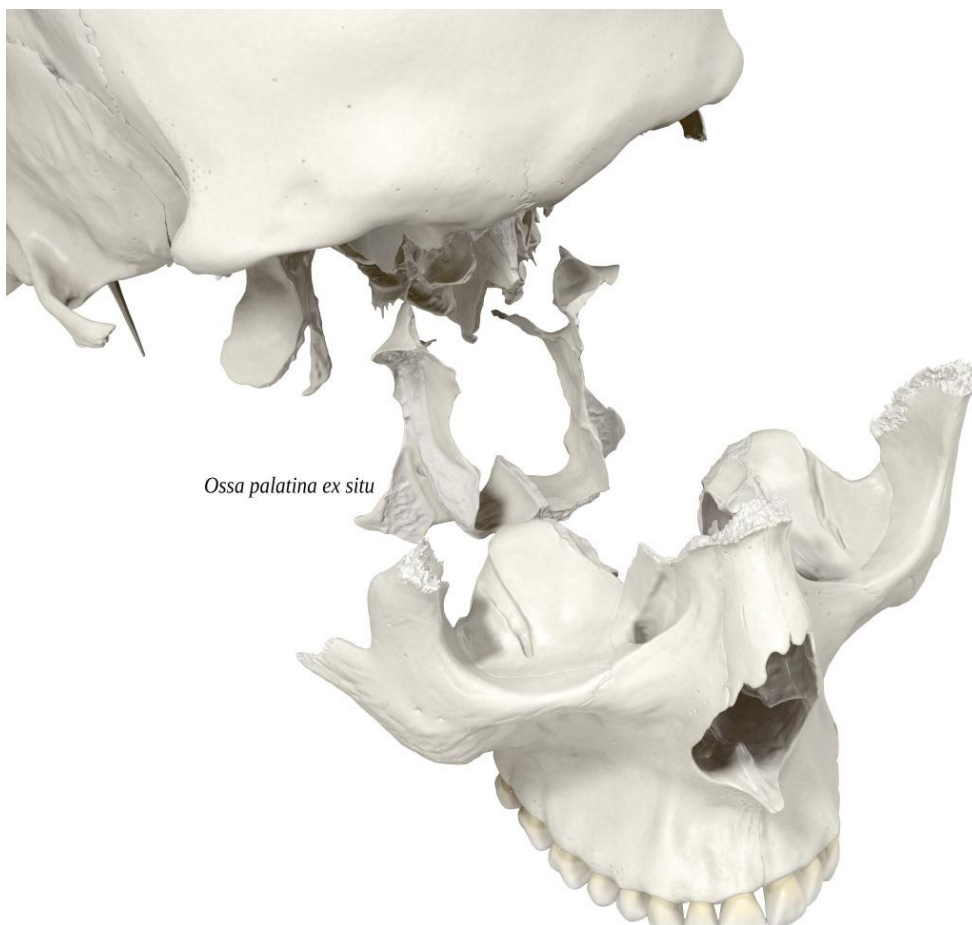

G'ulomov Iqboljon



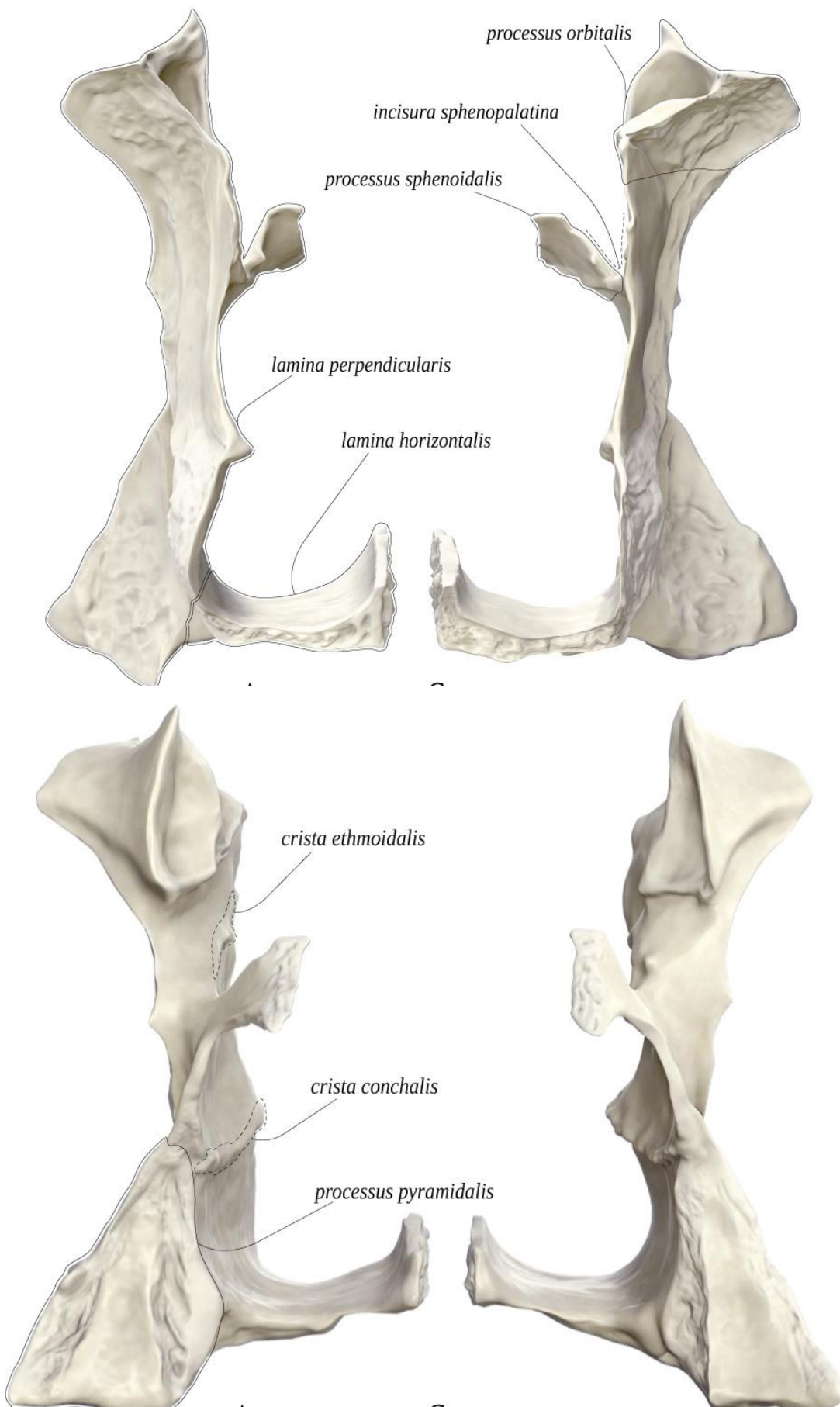

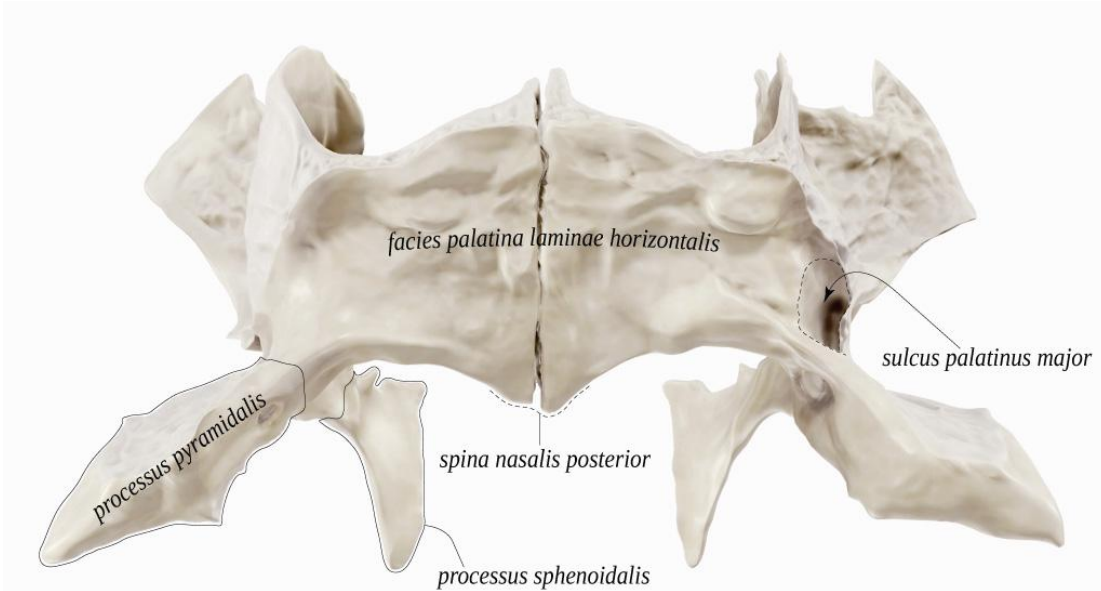

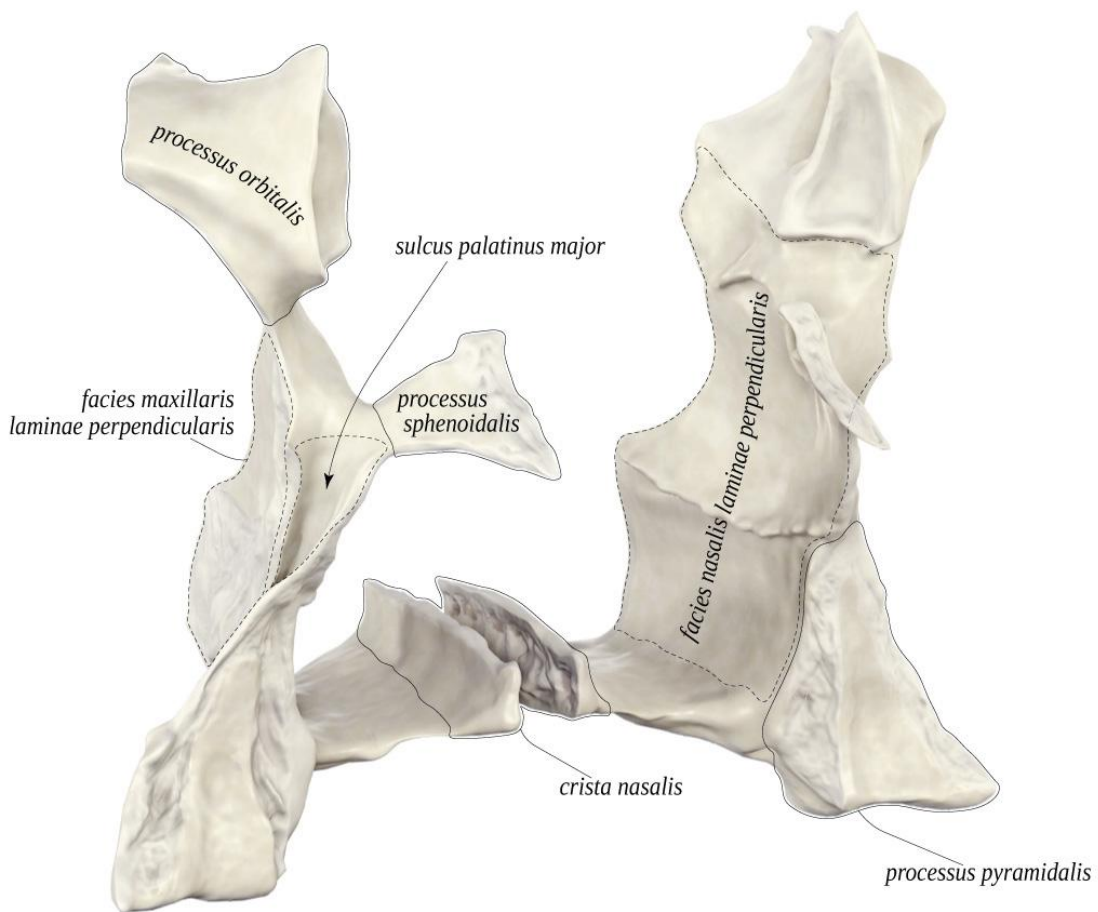

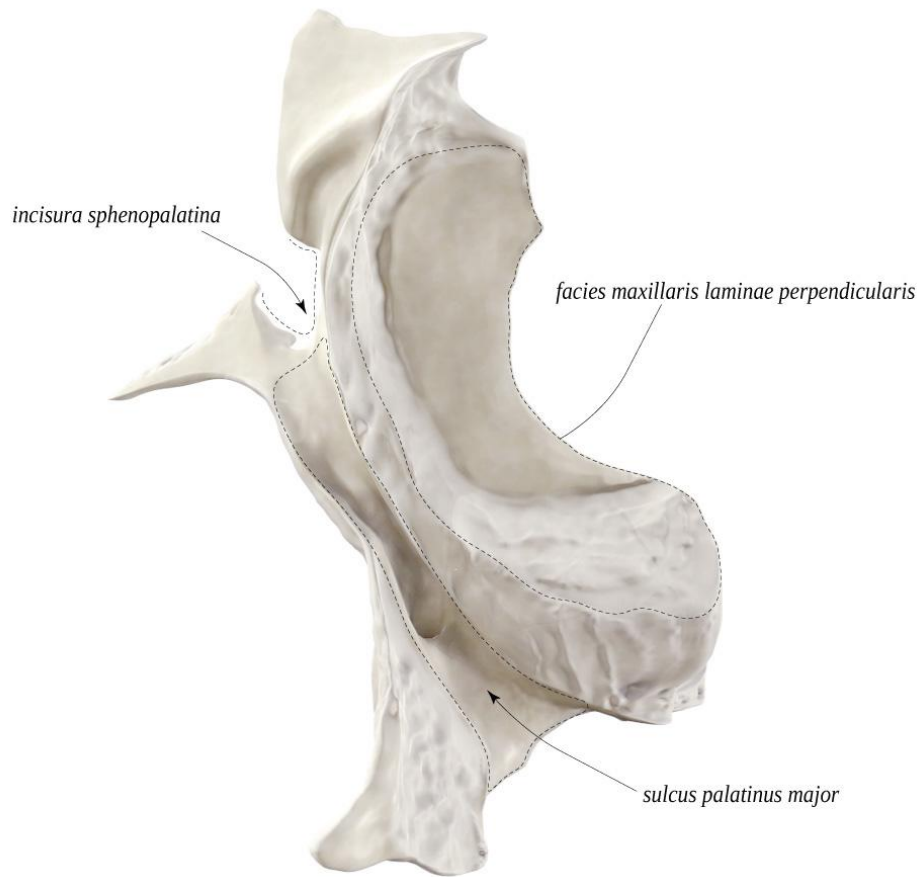

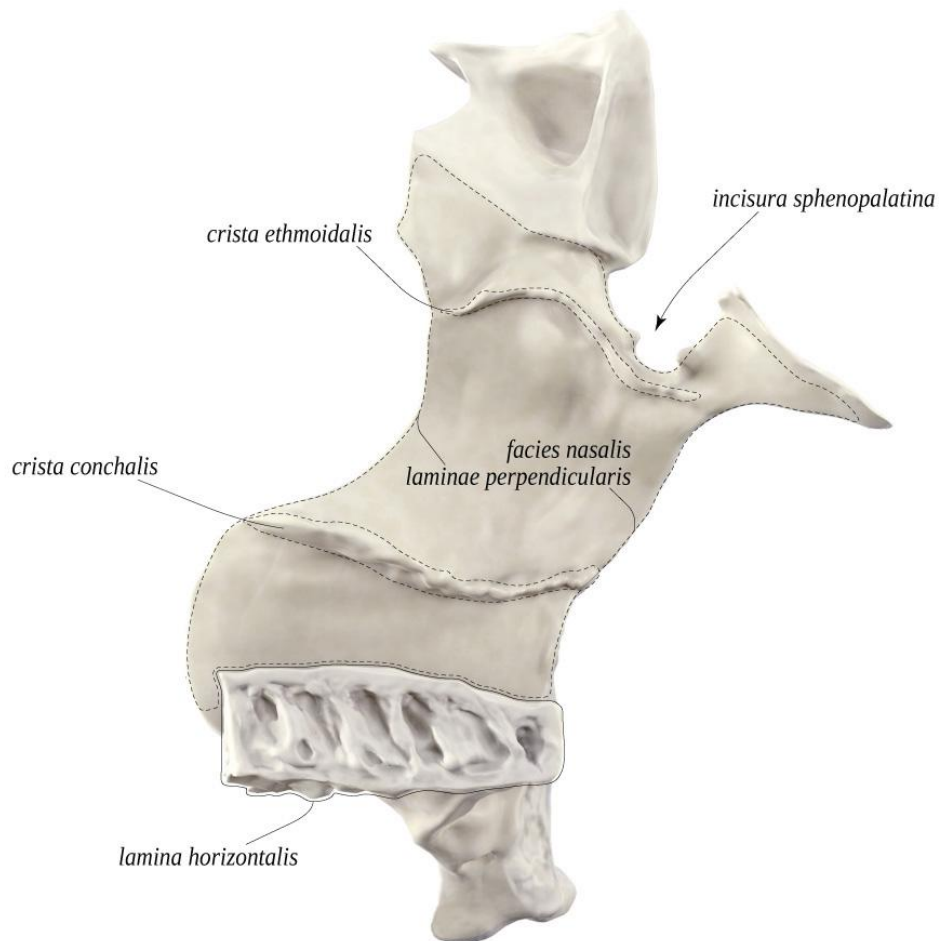

G'ulomov Iqboljon
BURUNNING PASTKI CHIG'ANOG'INING TUZILISHI



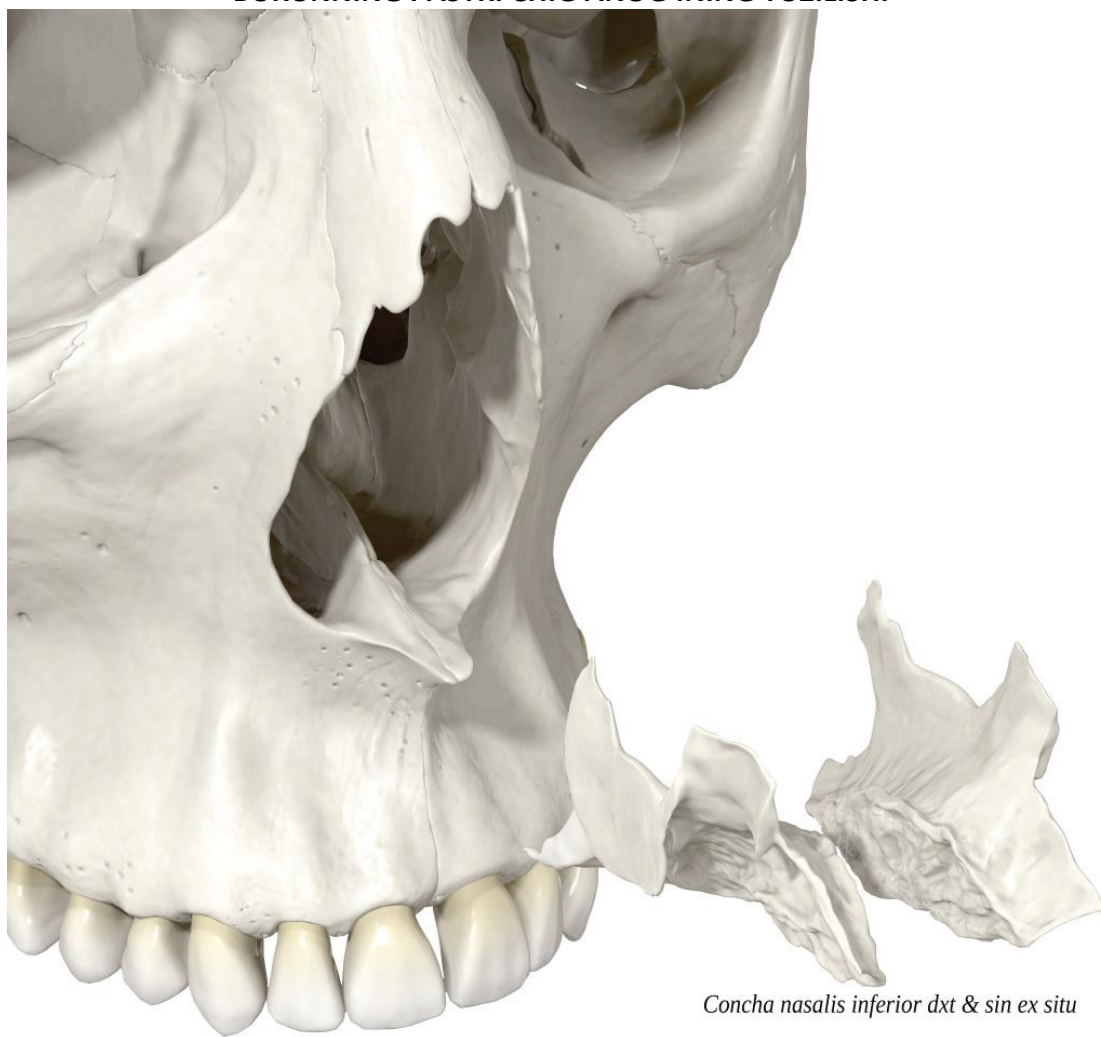

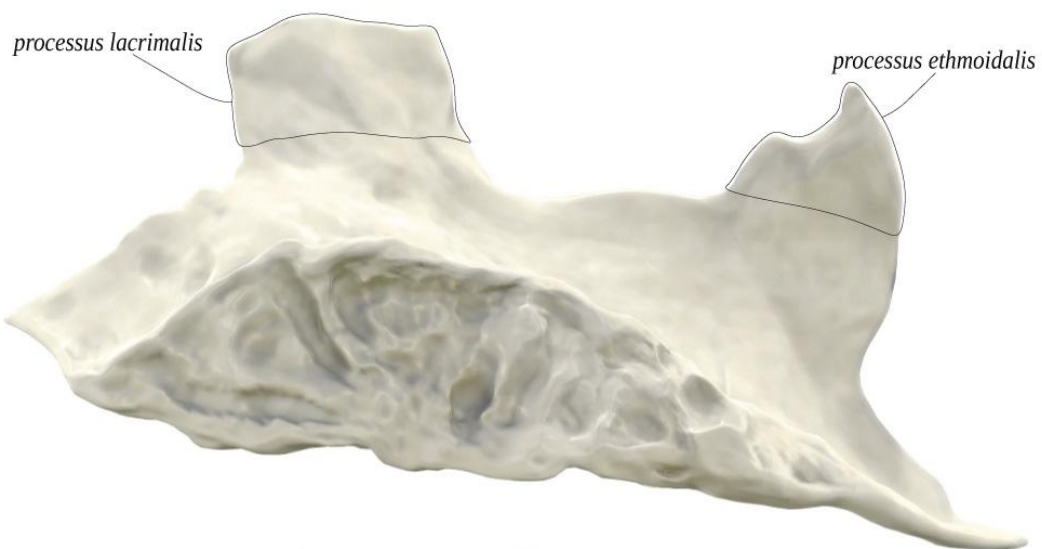

G'ulomov Iqboljon



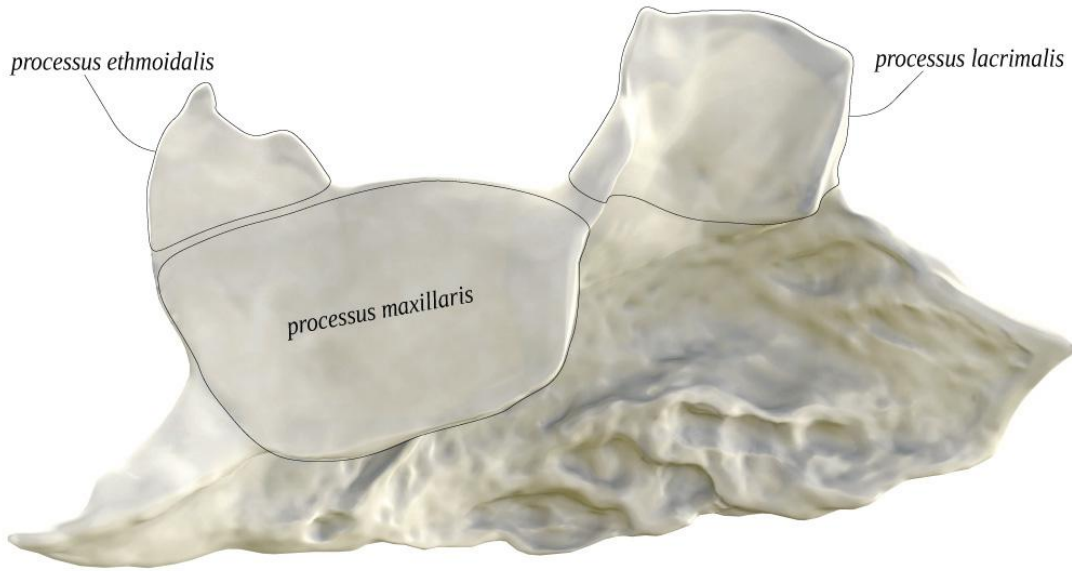

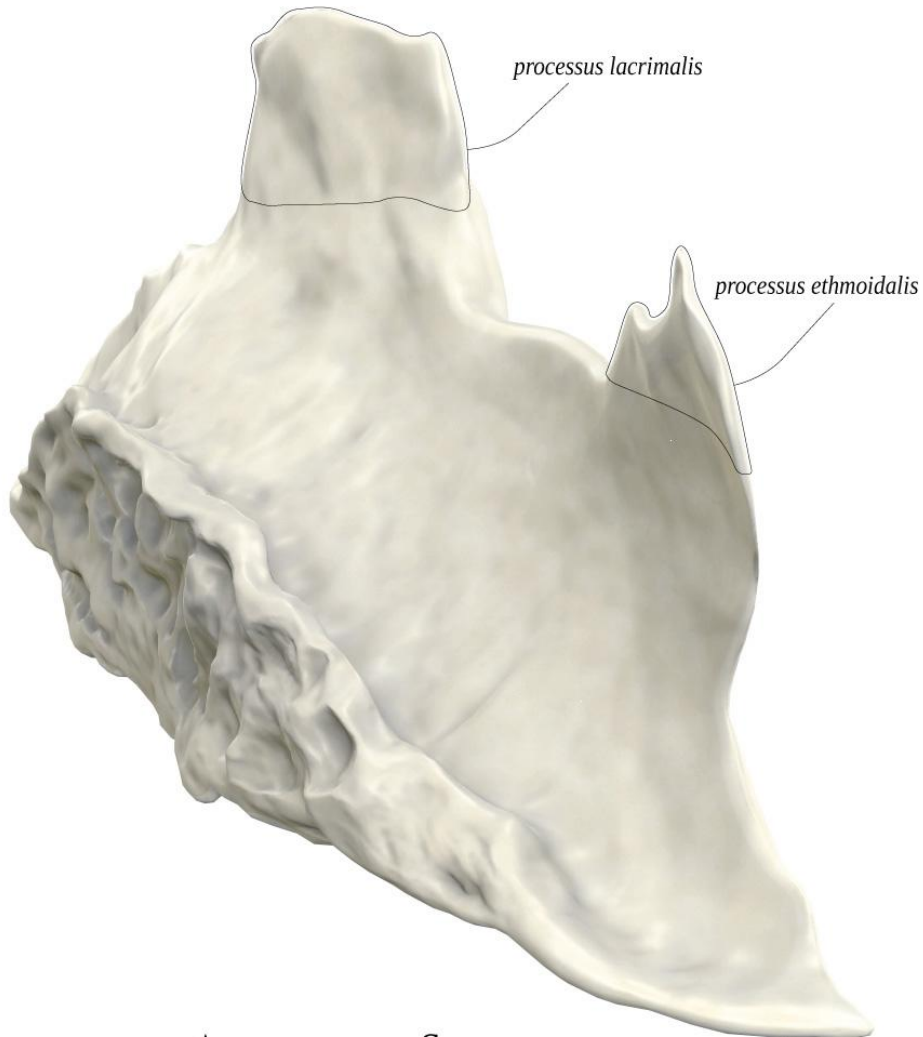

G'ulomov Iqboljon
DIMOG' SUYAGINING TUZILISHI



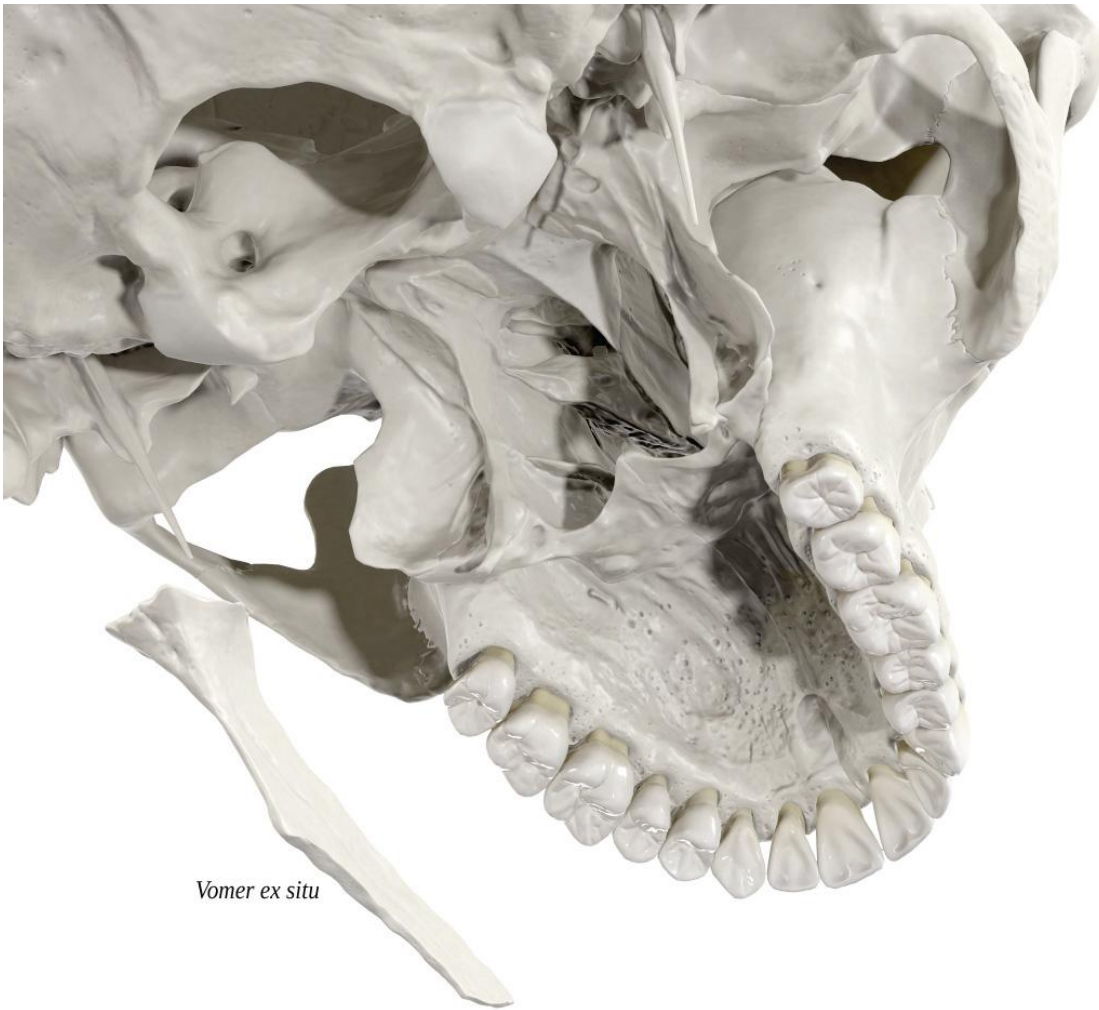

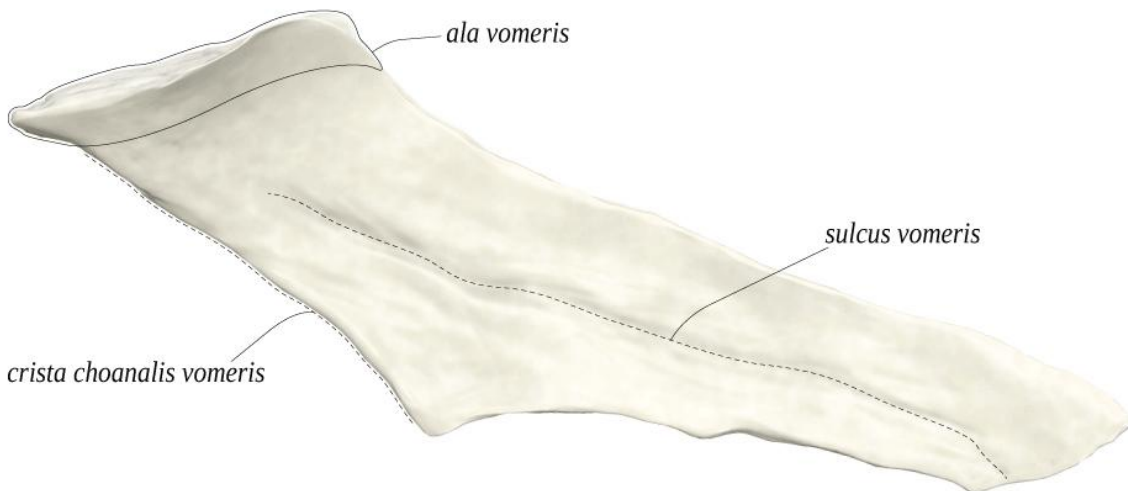

G'ulomov Iqboljon



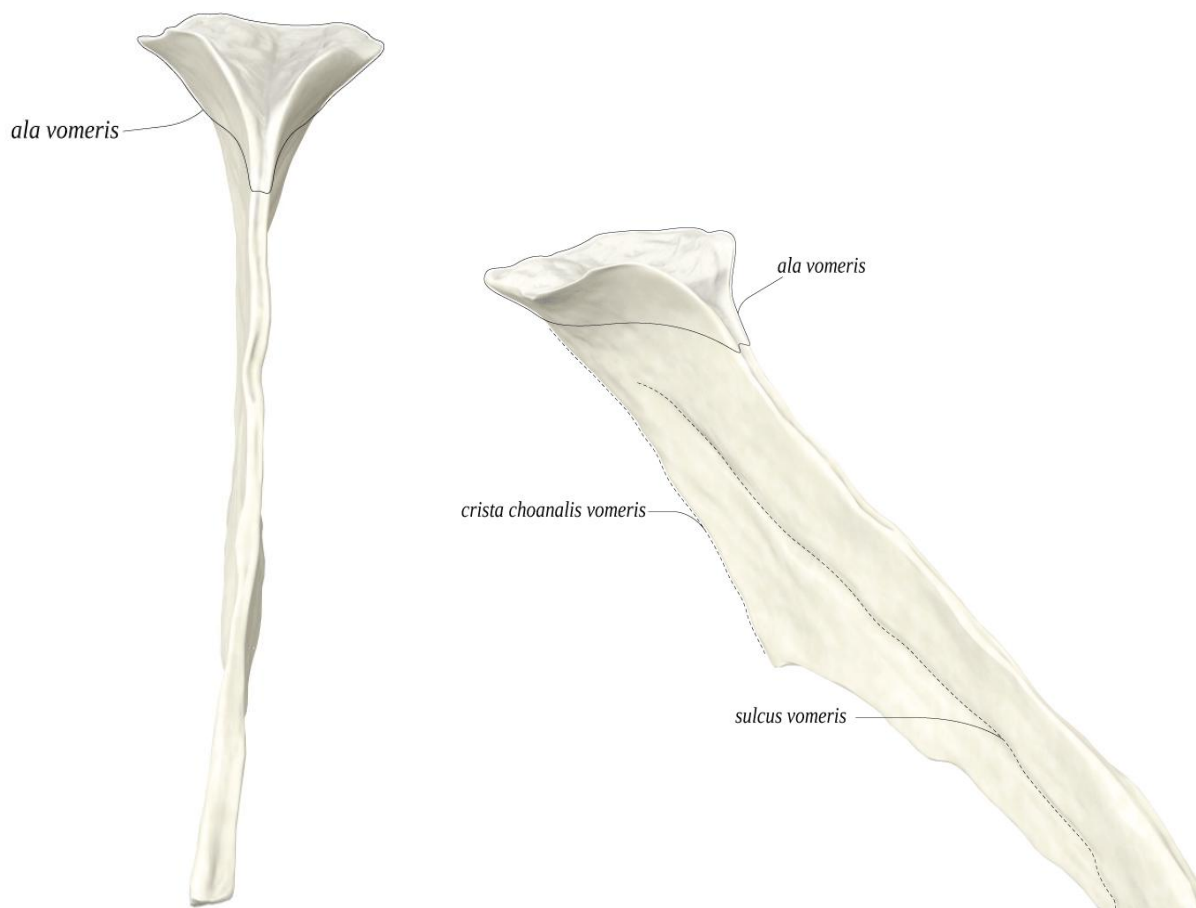

PASTKI JAG' SUYAGINING TUZILISHI



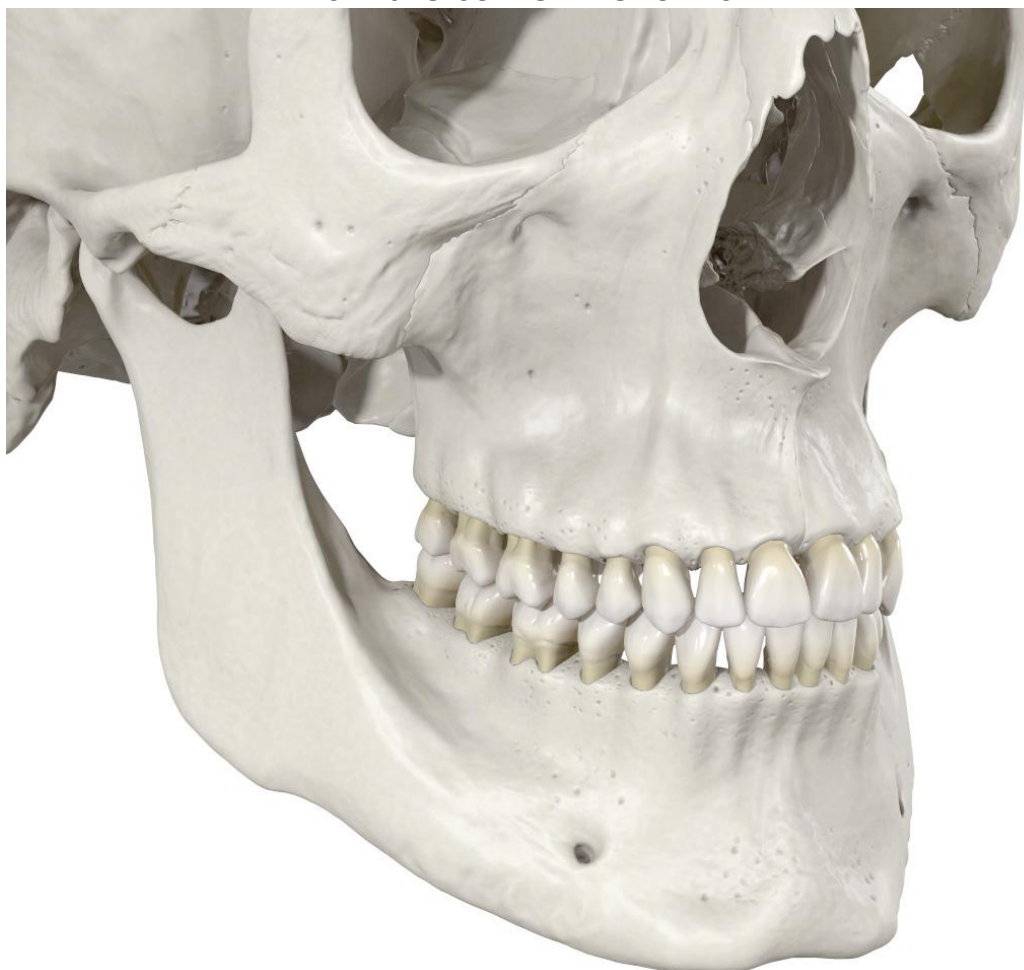

G'ulomov Iqboljon



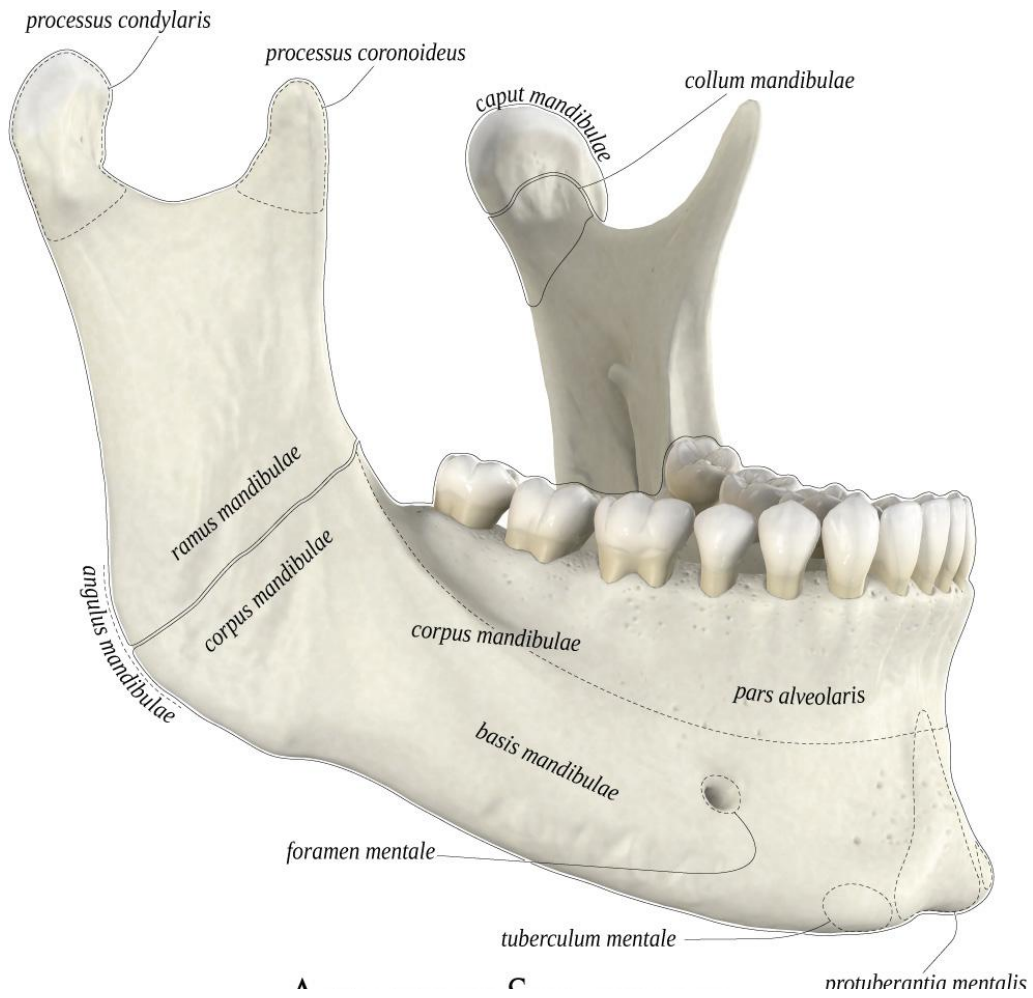

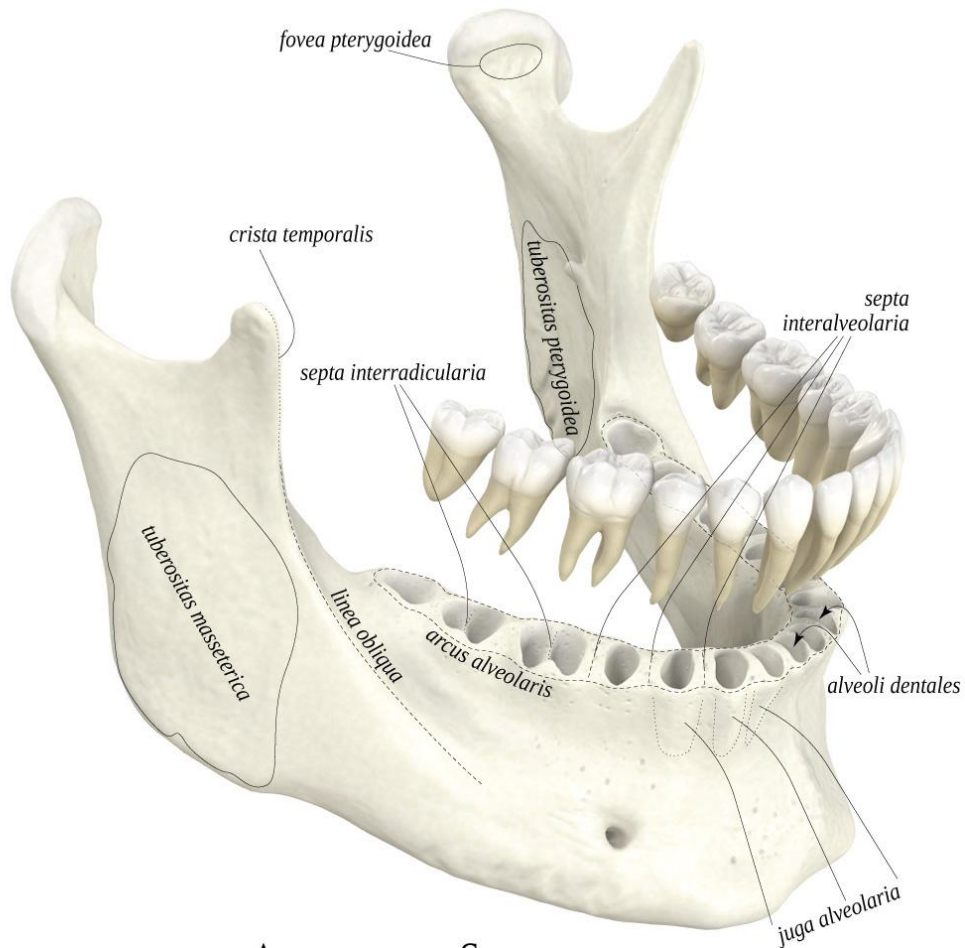

G'ulomov Iqboljon



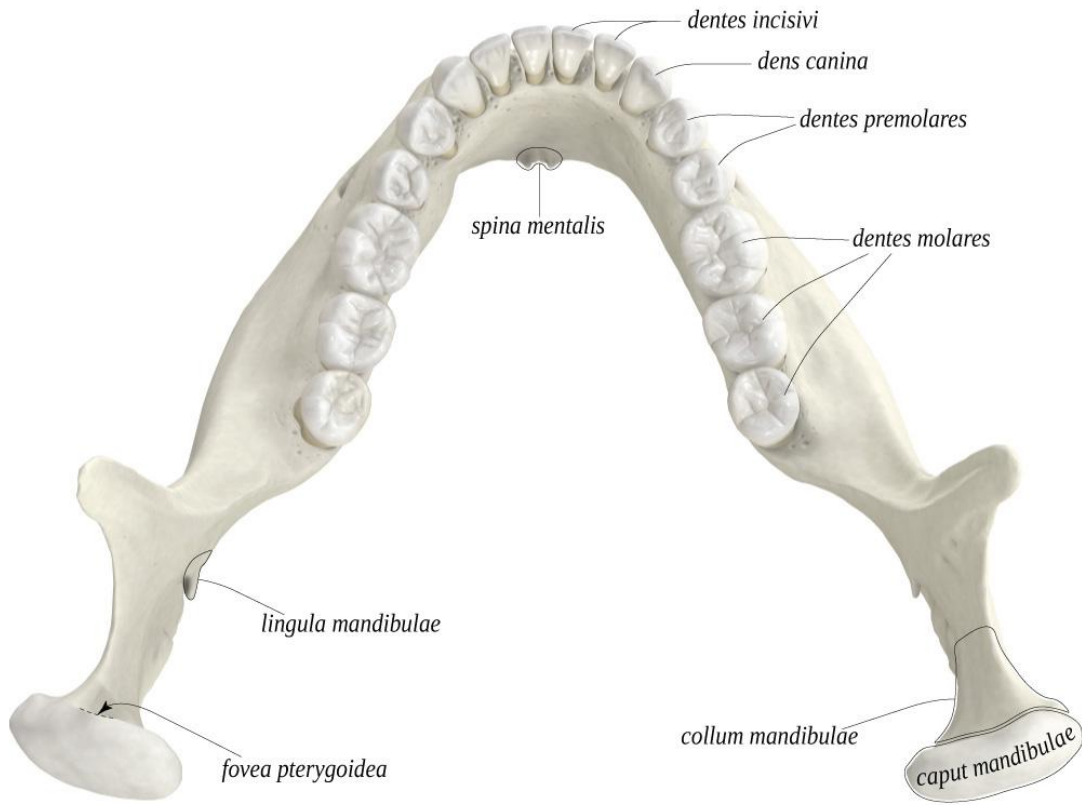

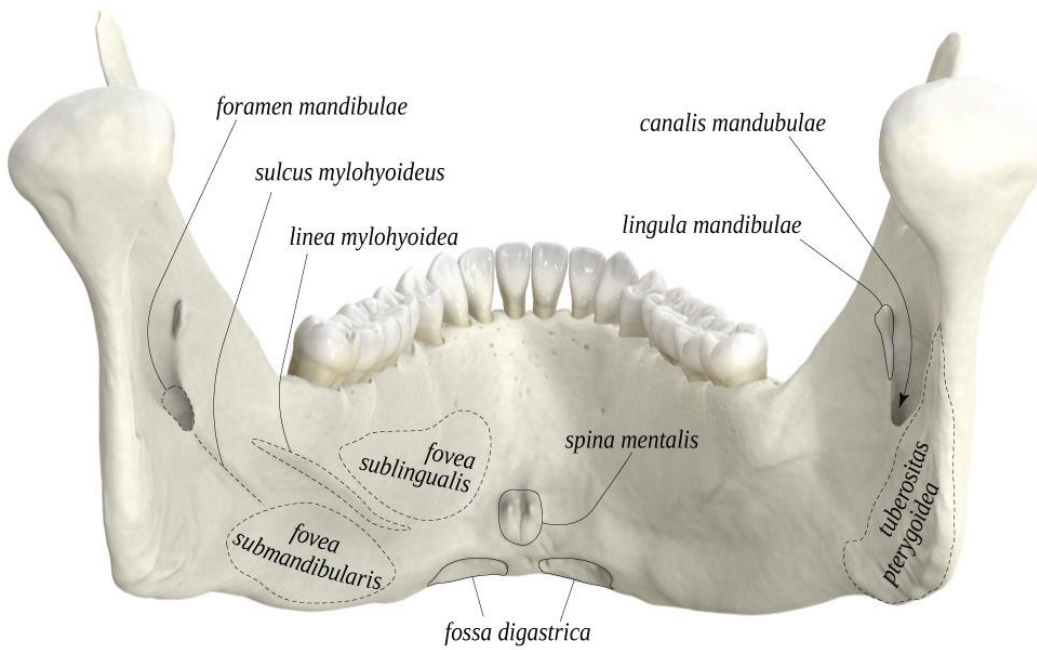

G'ulomov Iqboljon
TIL OSTI SUYAGINING TUZILISHI



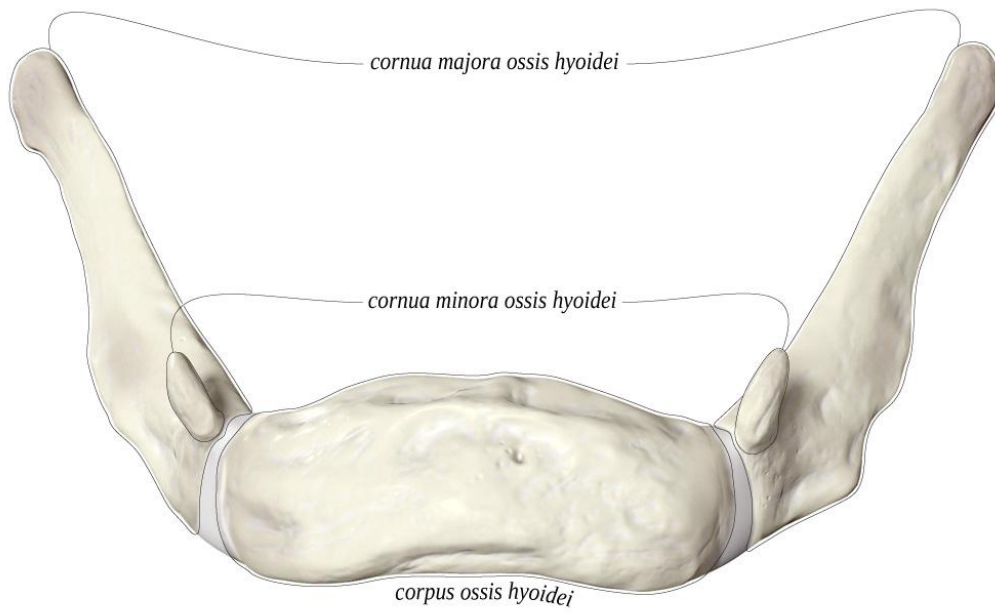

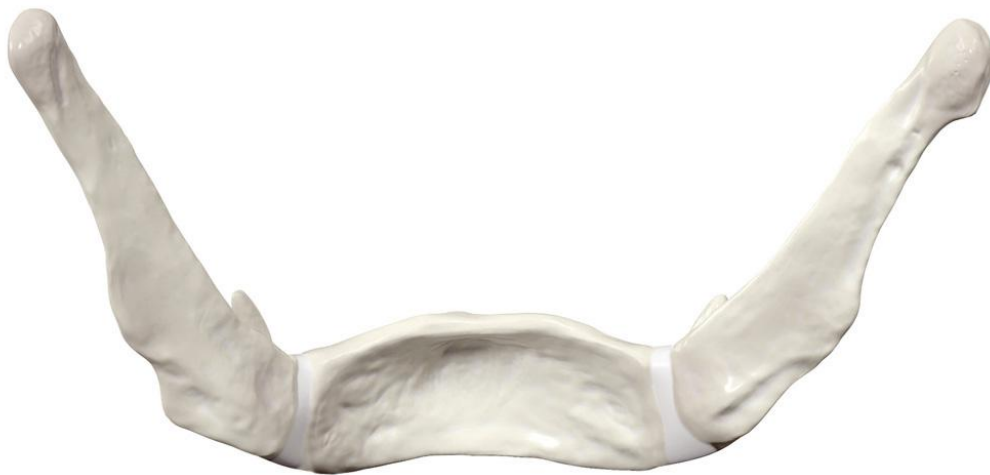

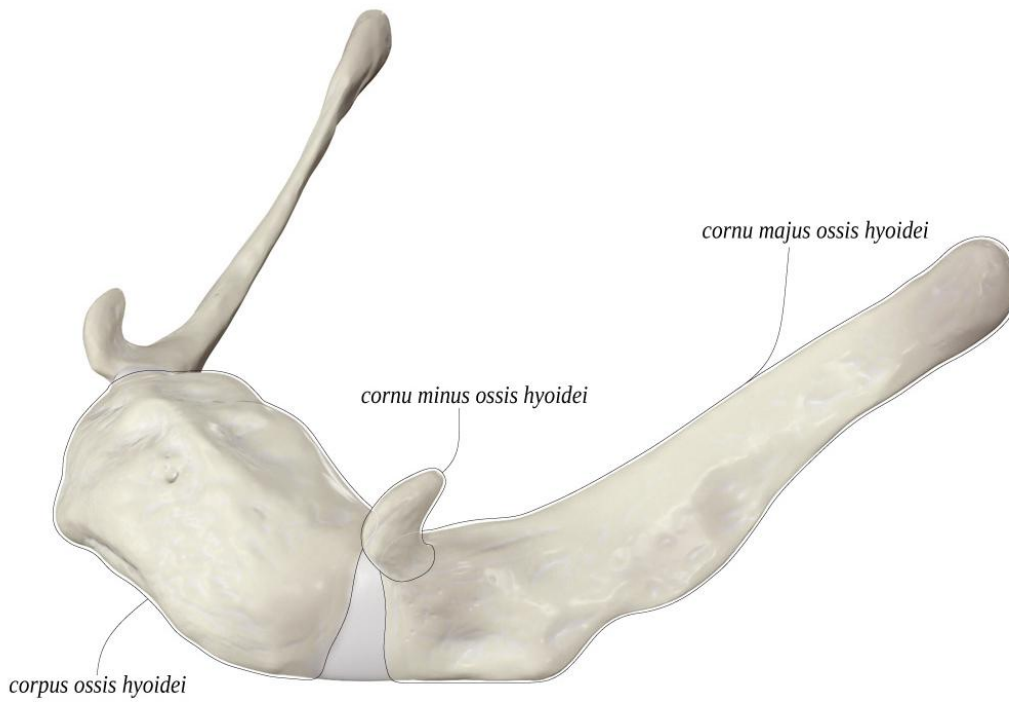

G'ulomov Iqboljon
YUZ SUYAKLARINING KOMPLEKS TUZILISHI

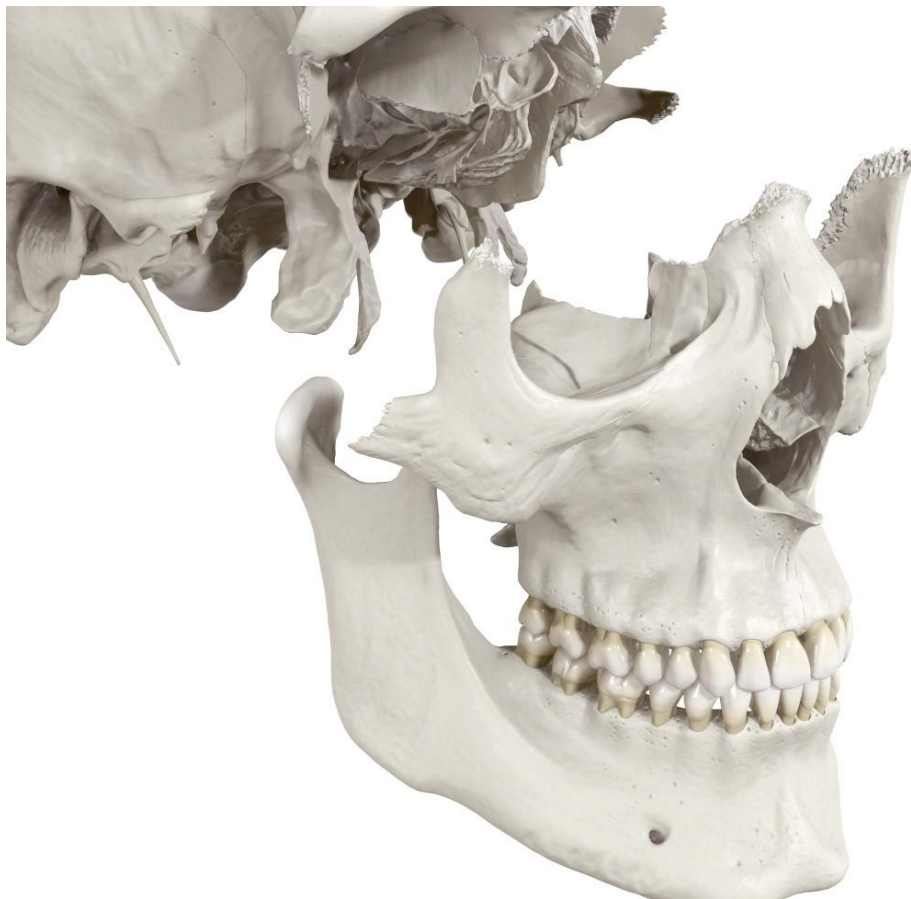

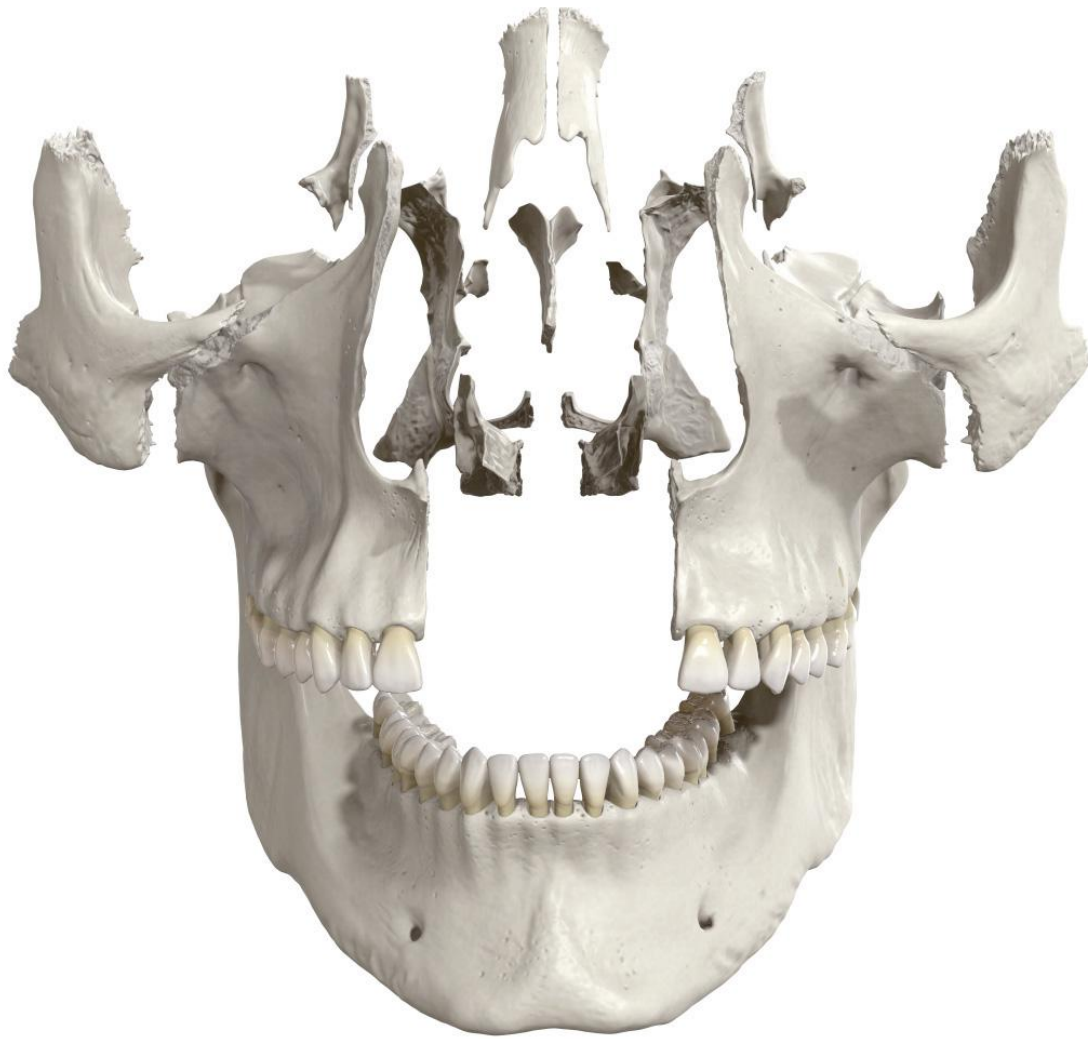

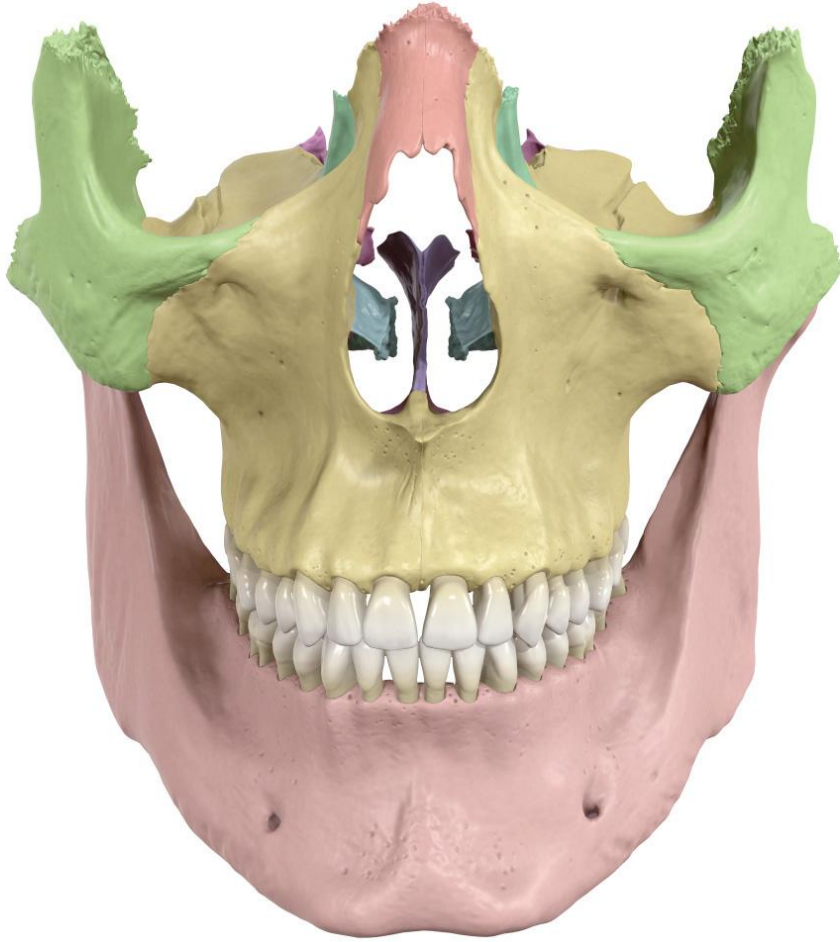

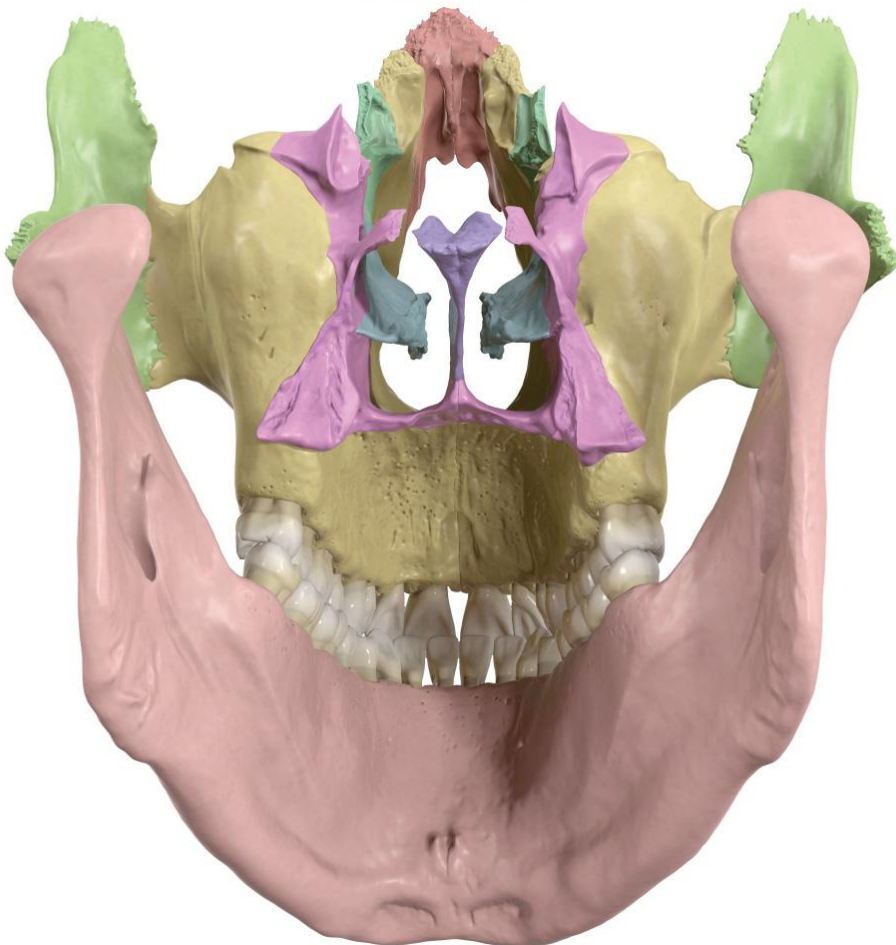

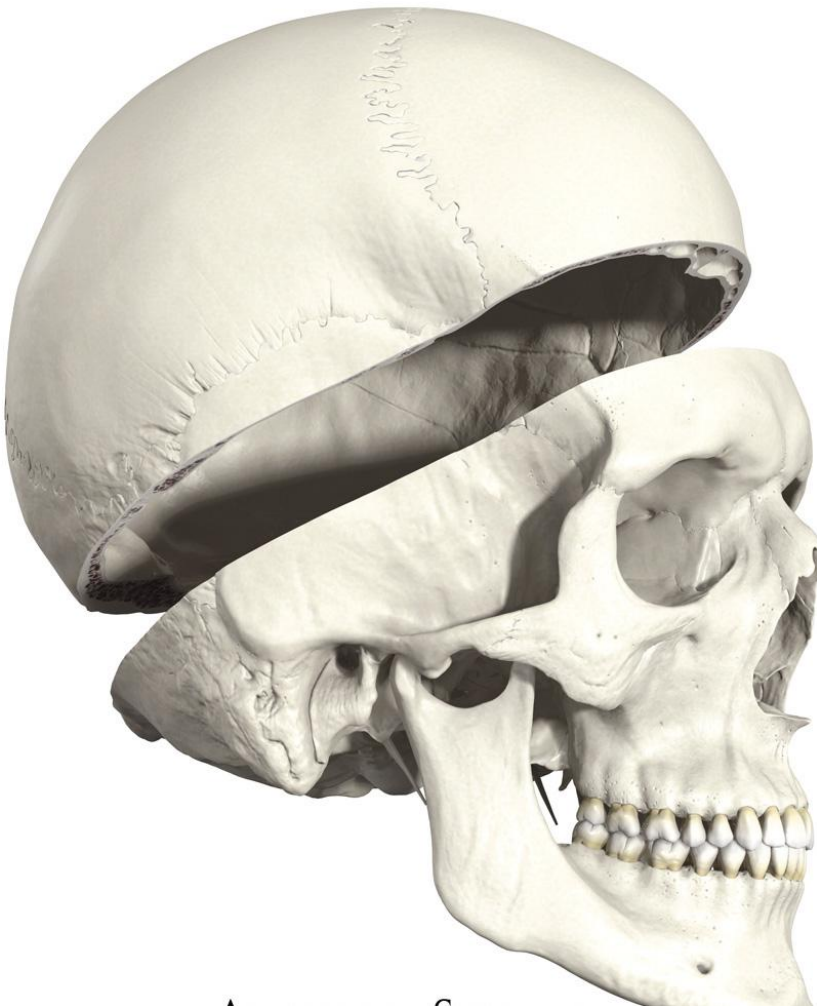

G'ulomov Iqboljon



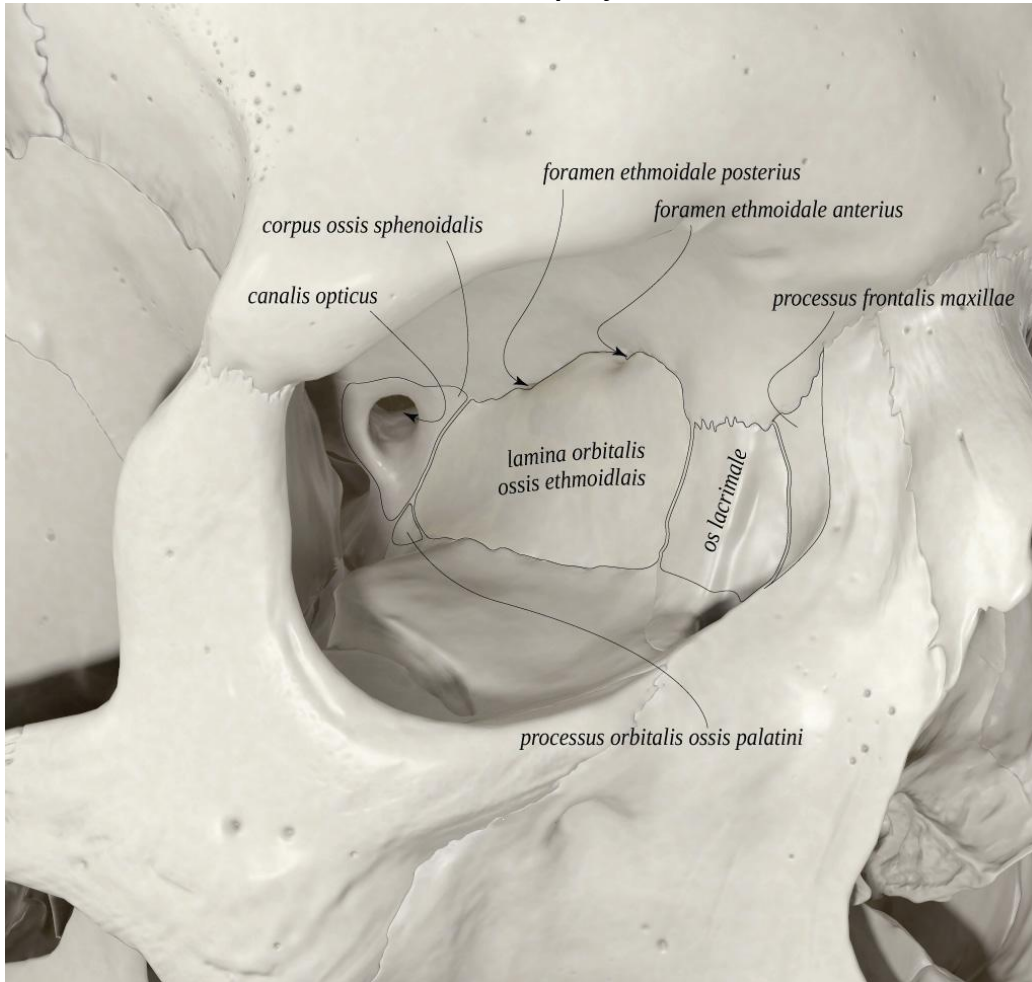

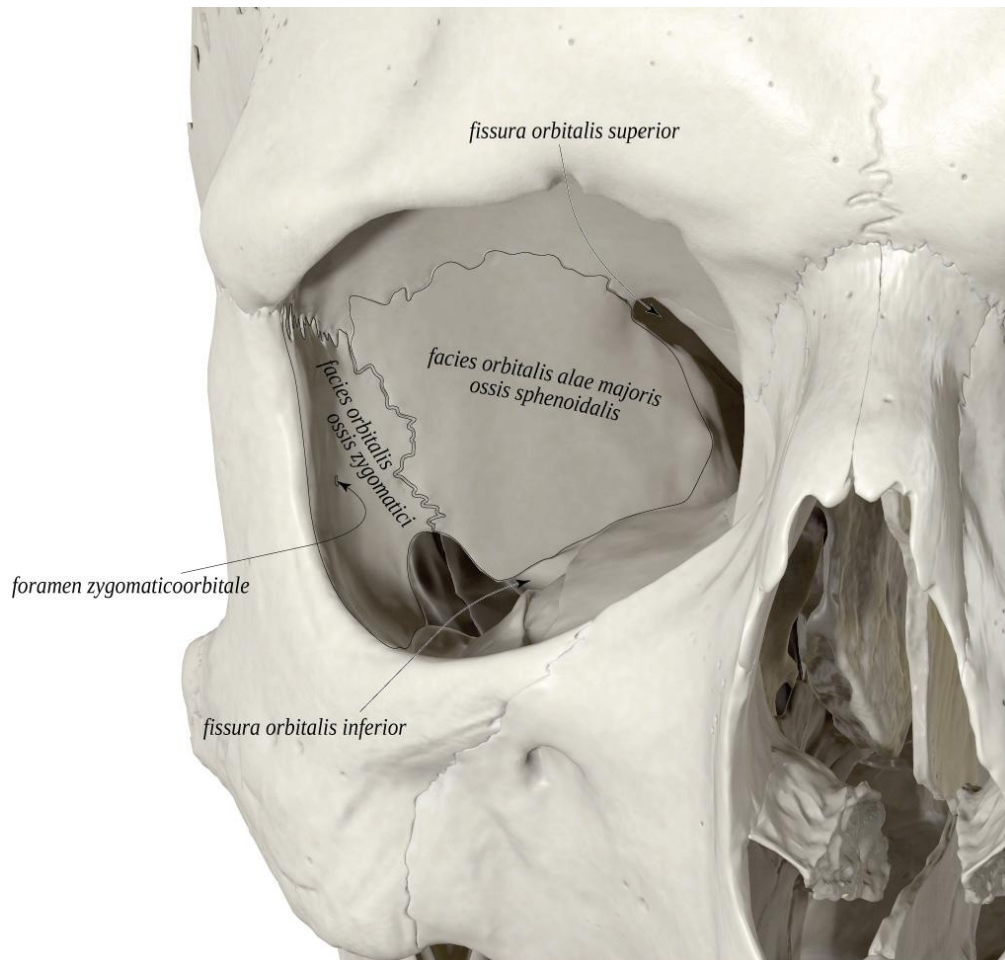

G'ulomov Iqboljon
 KALLA ASOSI VA GUMBAZ QISMLARINING TUZILISHI



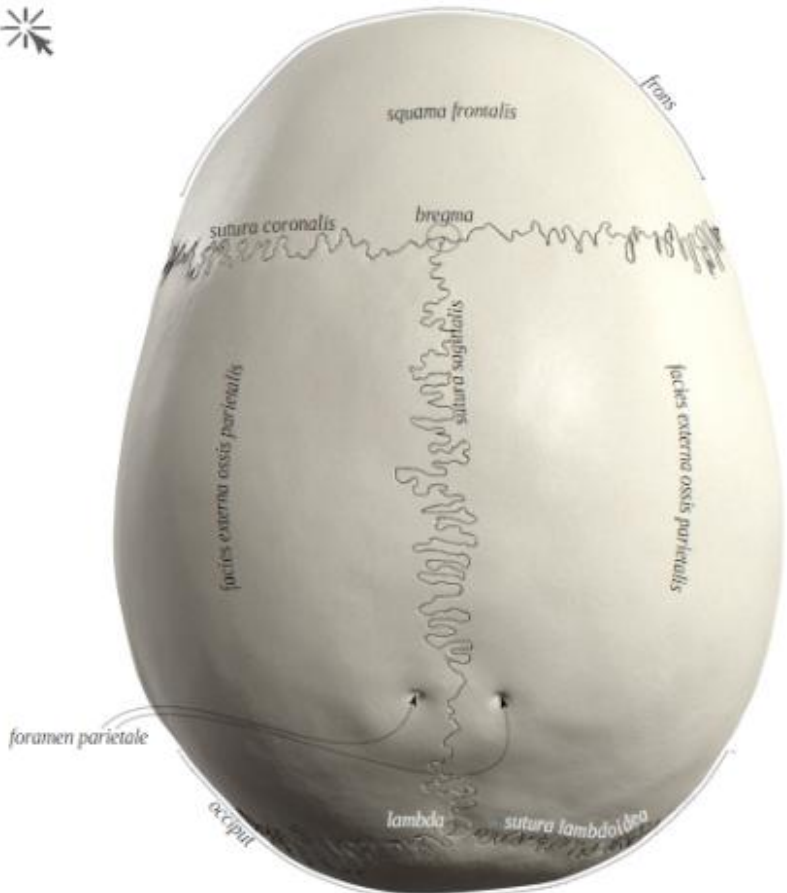

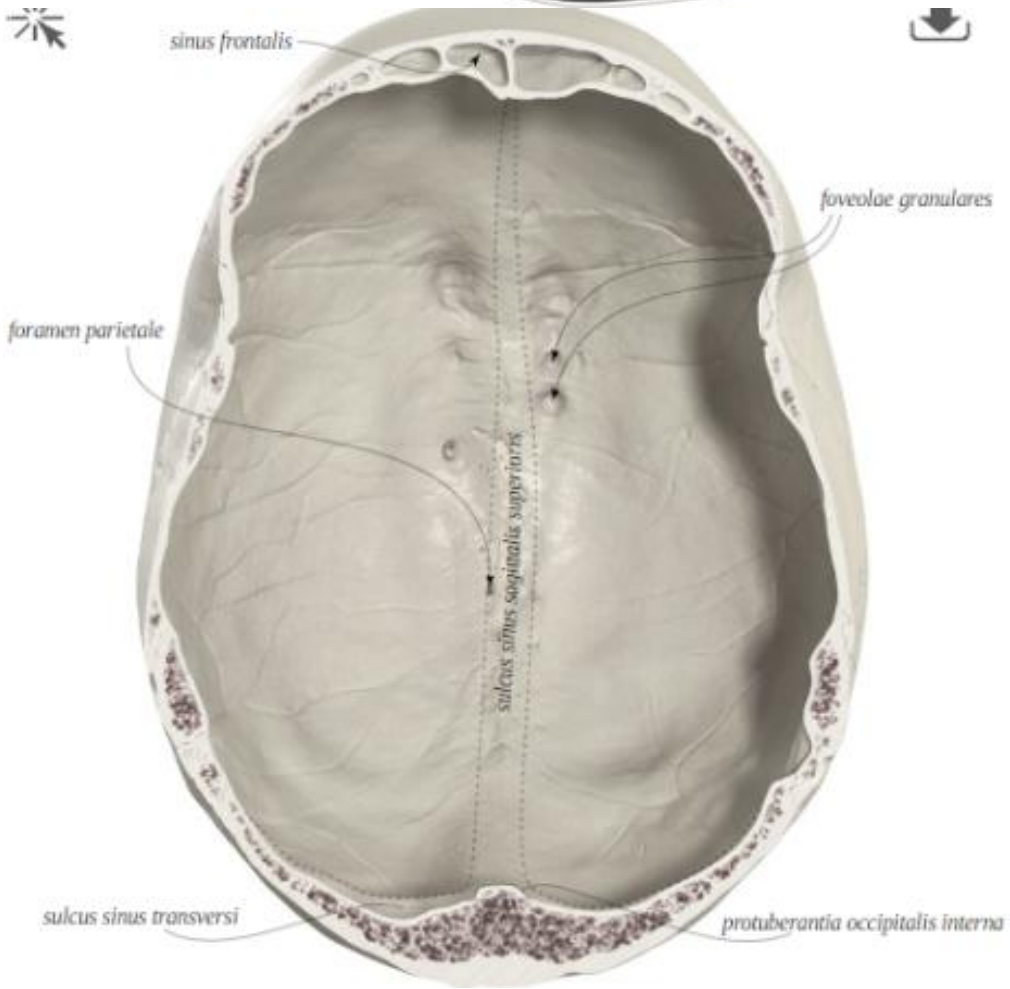

G'ulomov Iqboljon



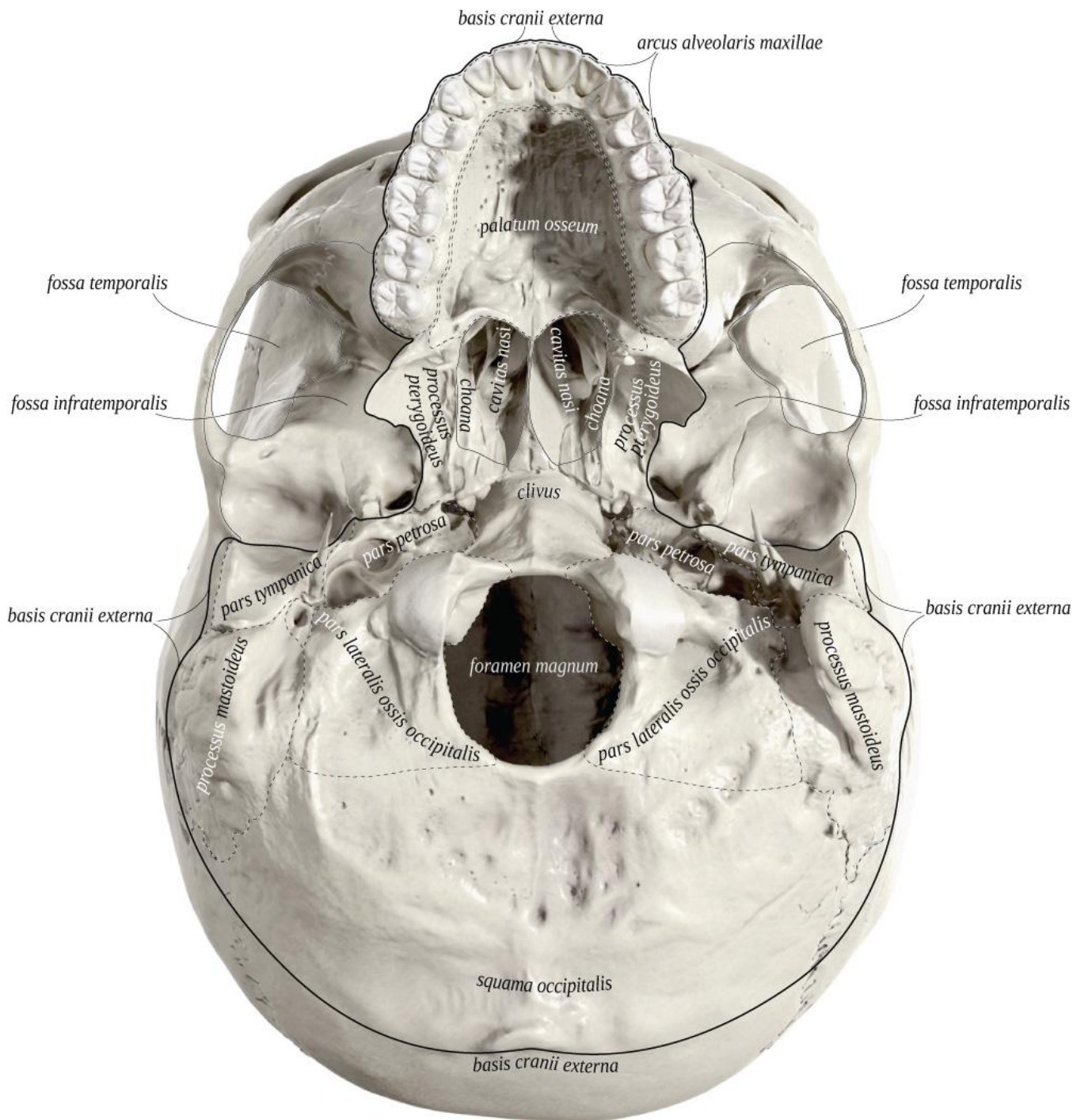

G'ulomov Iqboljon



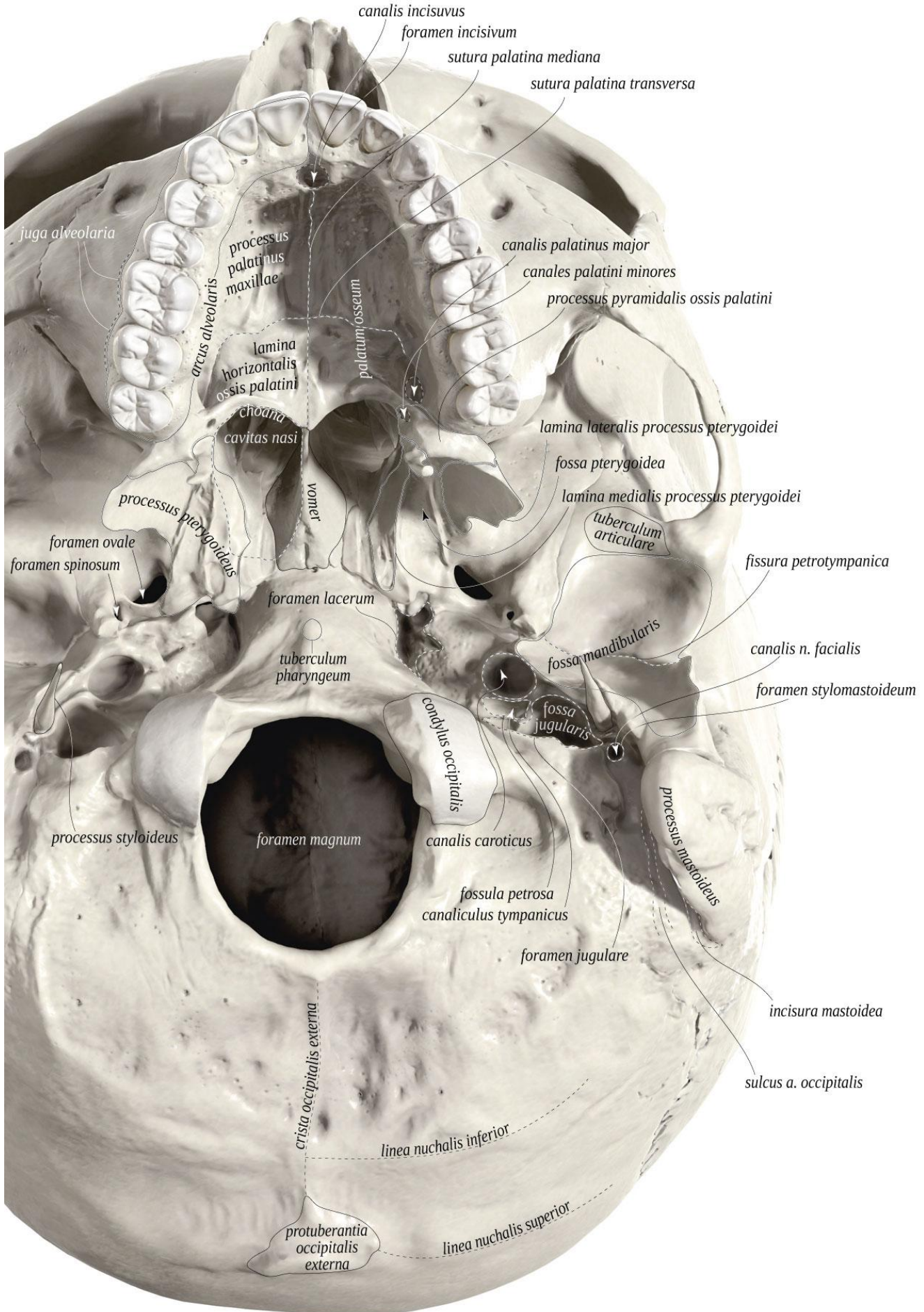

G'ulomov Iqboljon



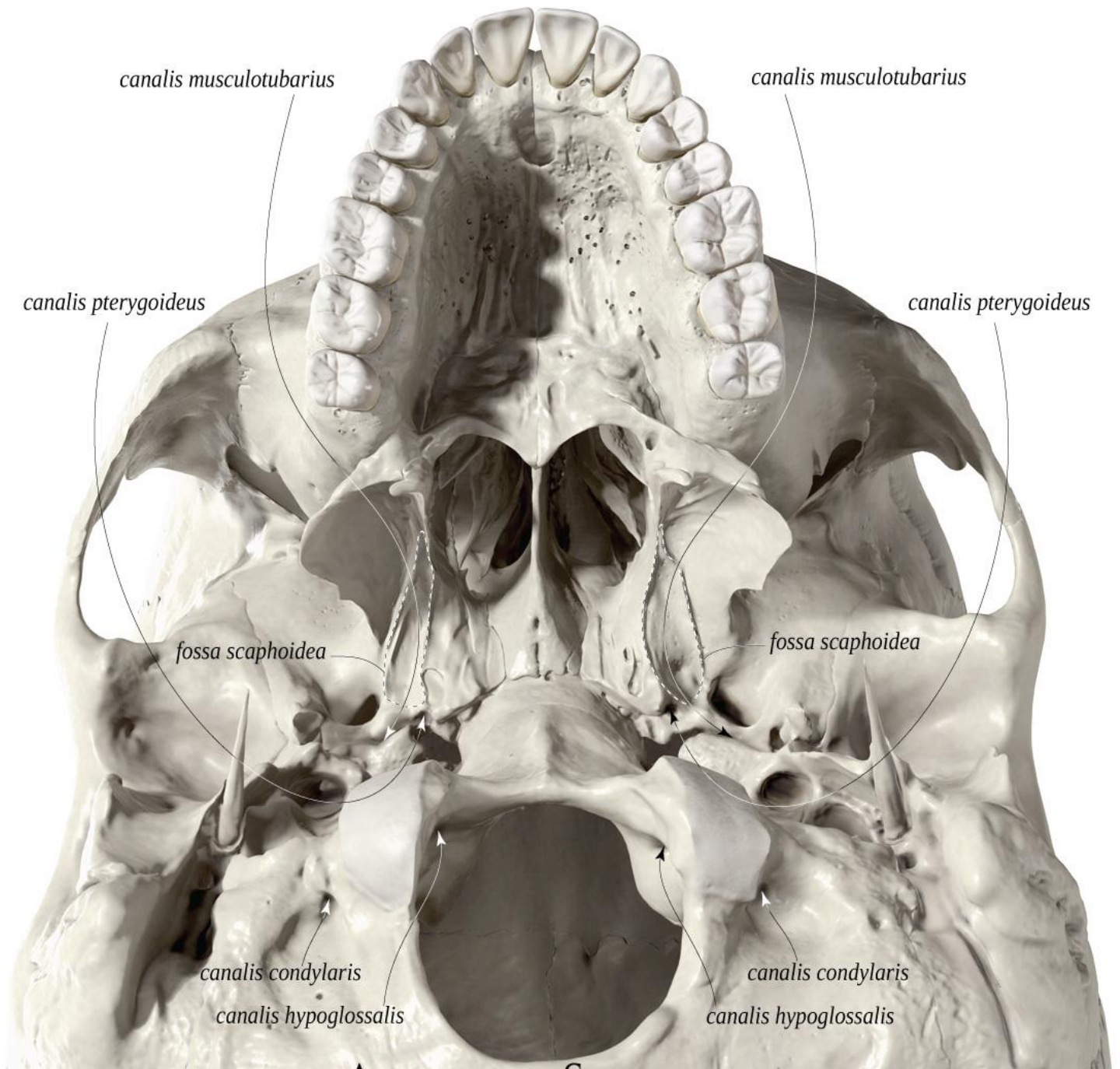

G'ulomov Iqboljon

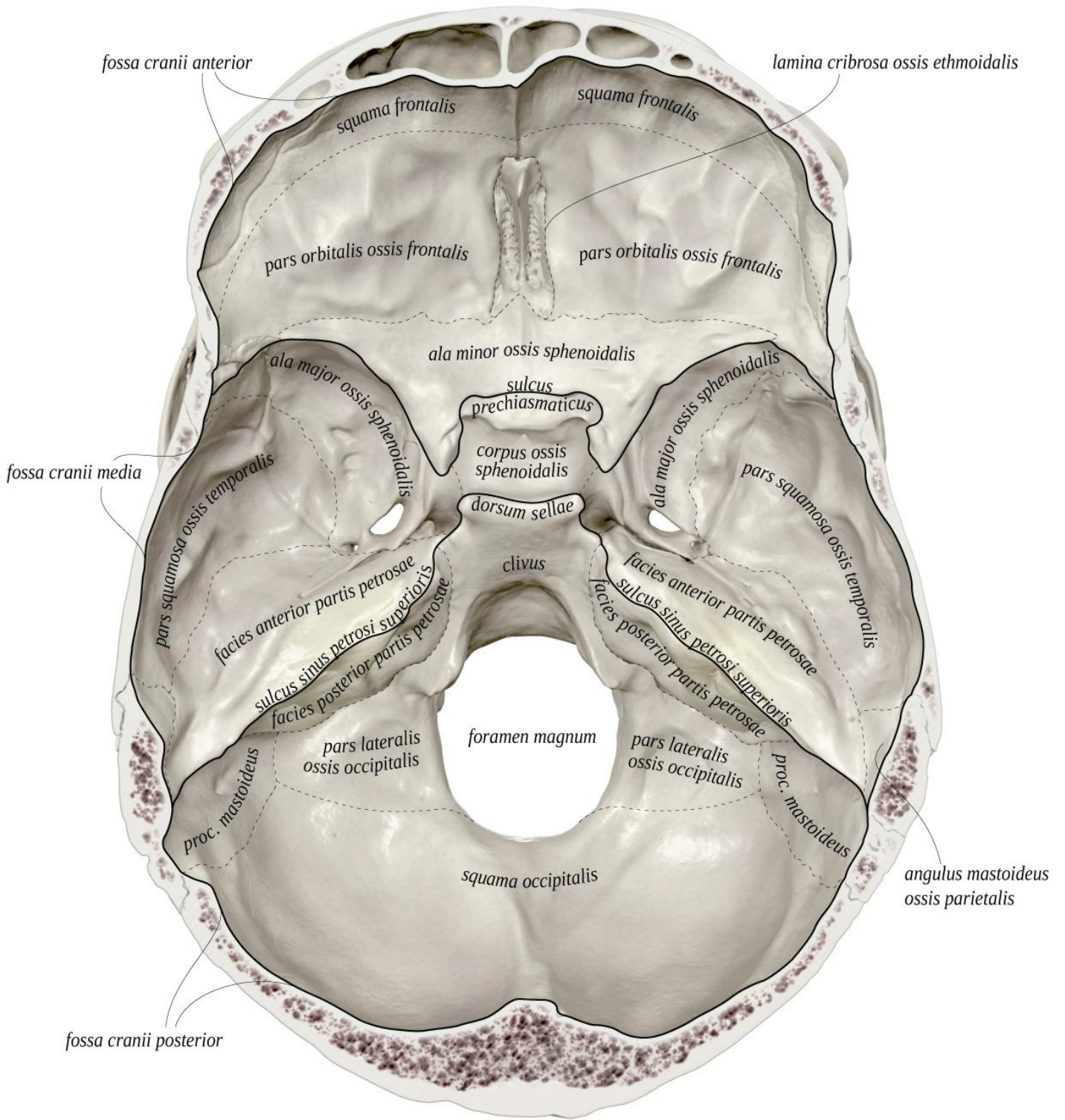

G'ulomov Iqboljon

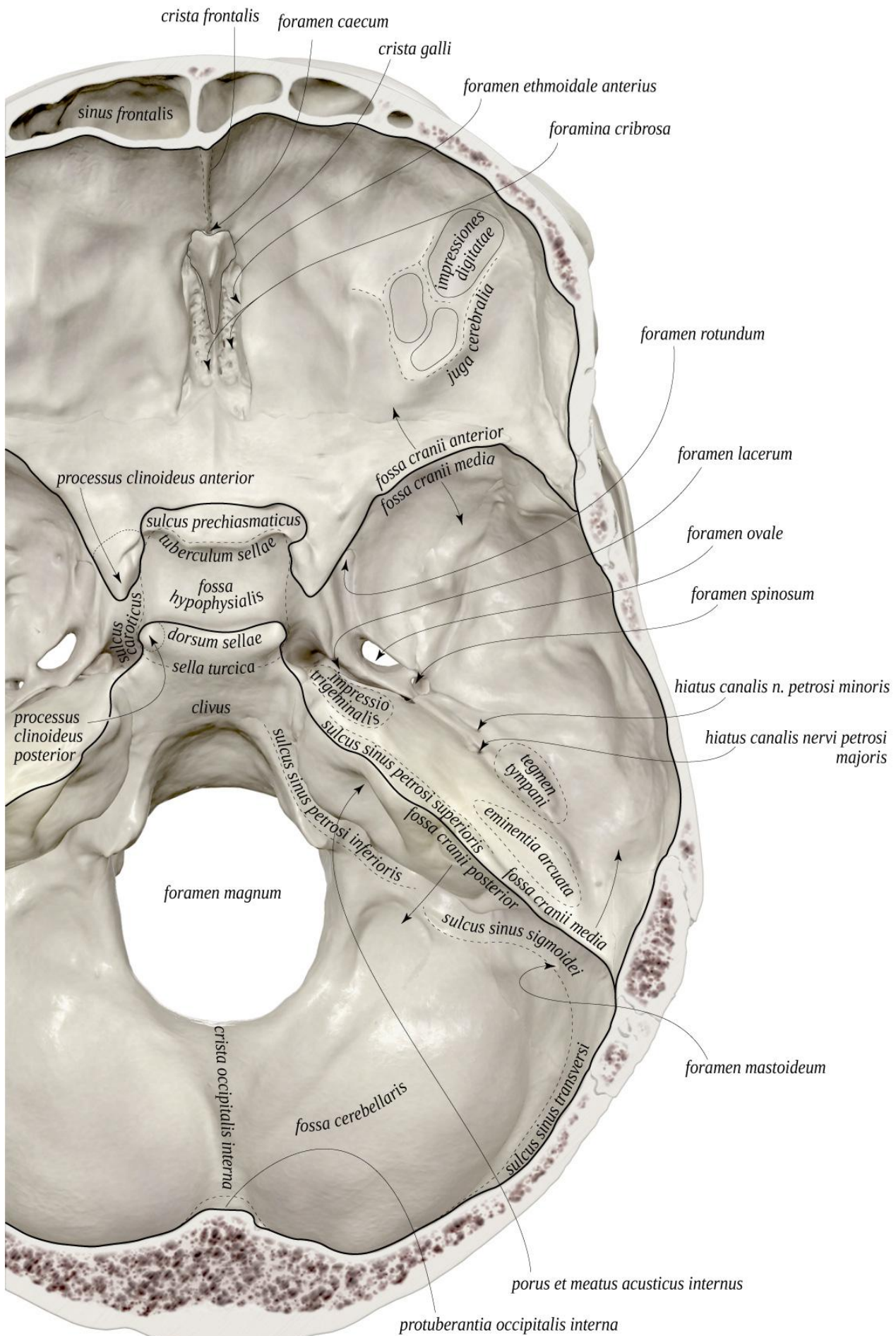

G'ulomov Iqboljon



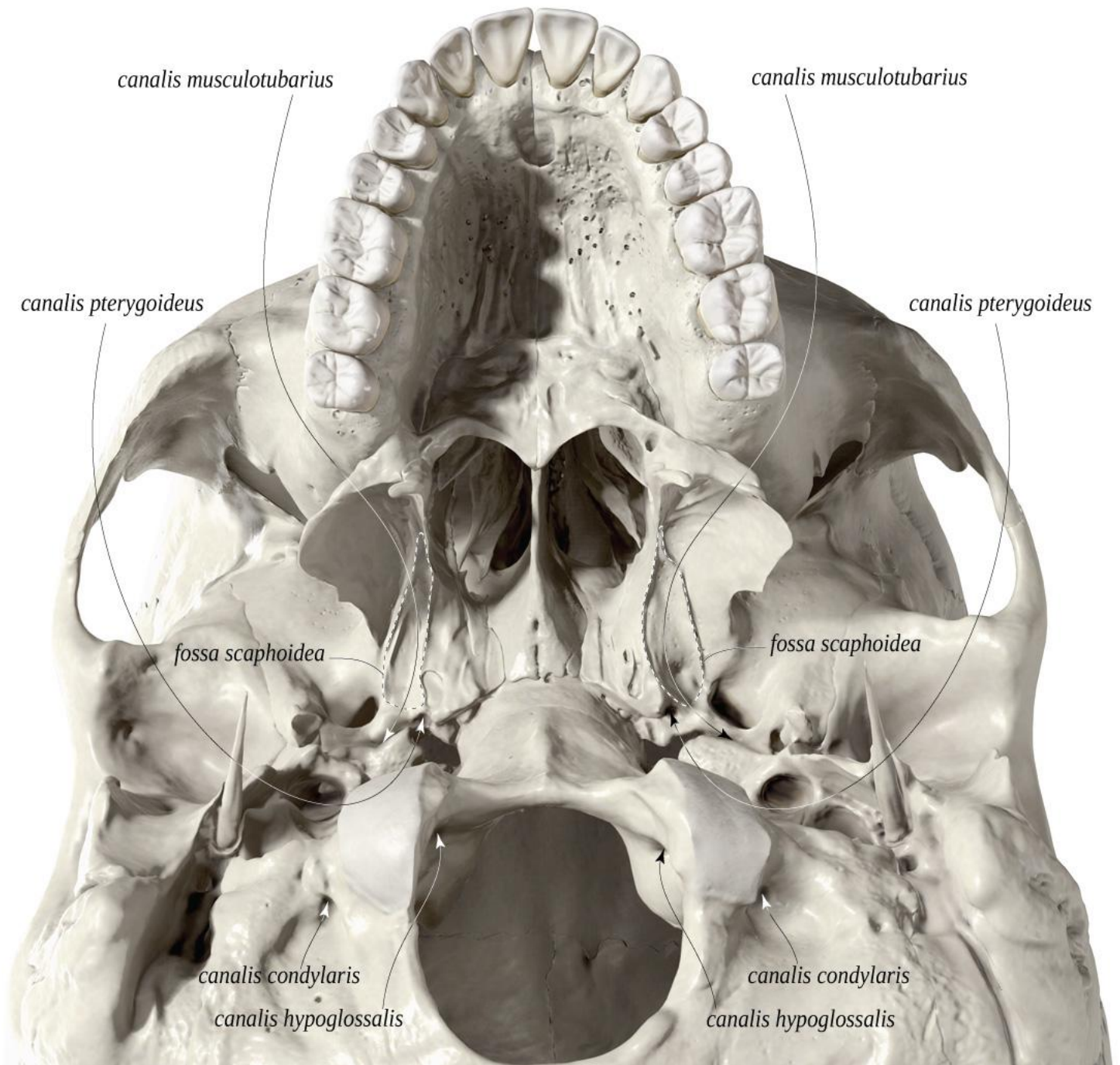

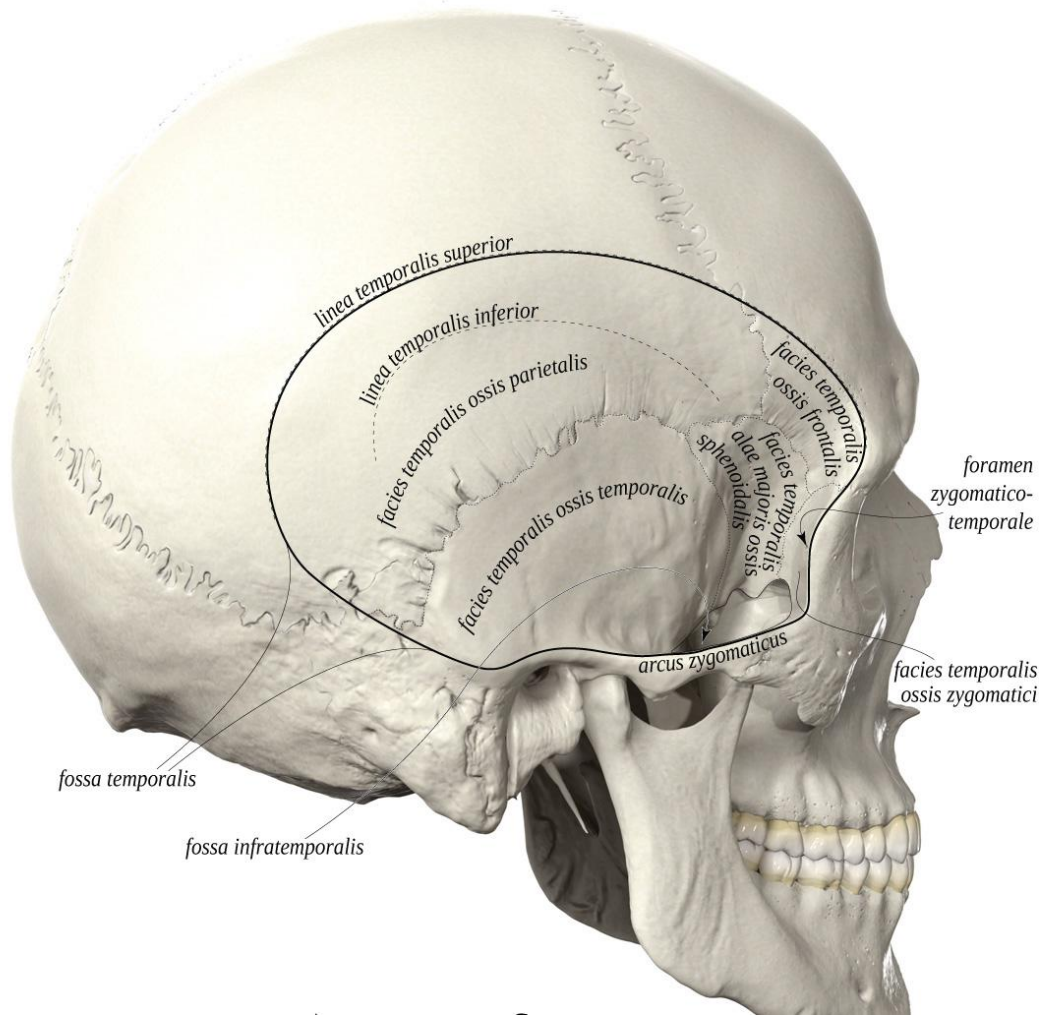

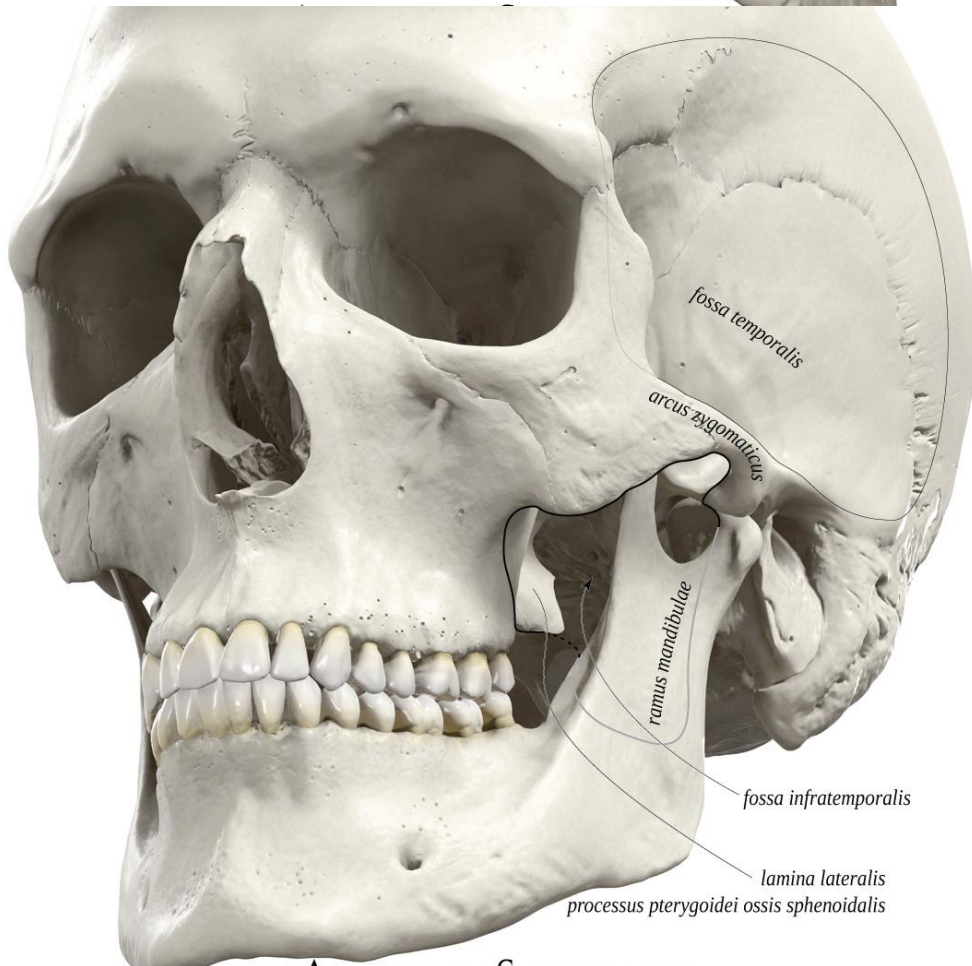

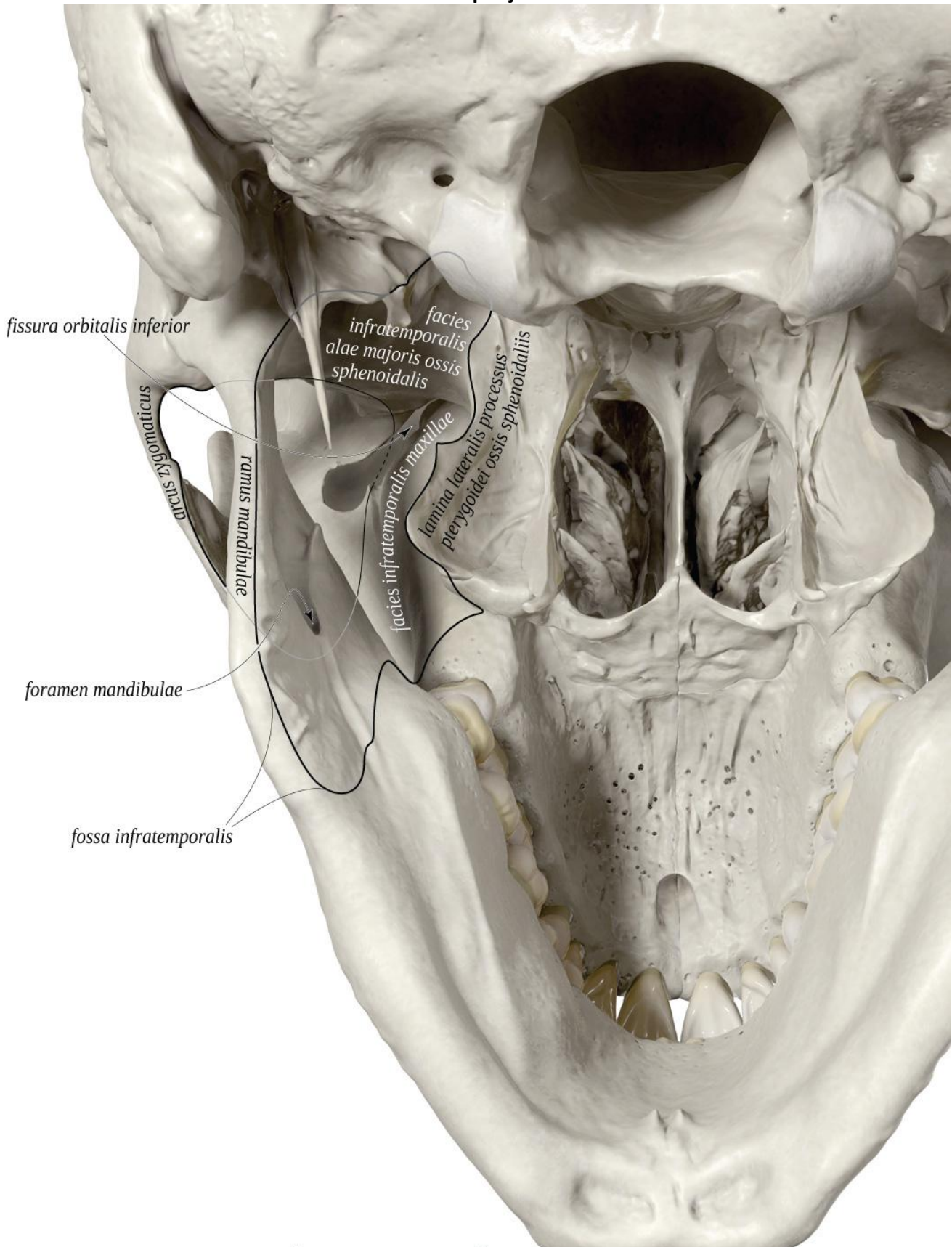

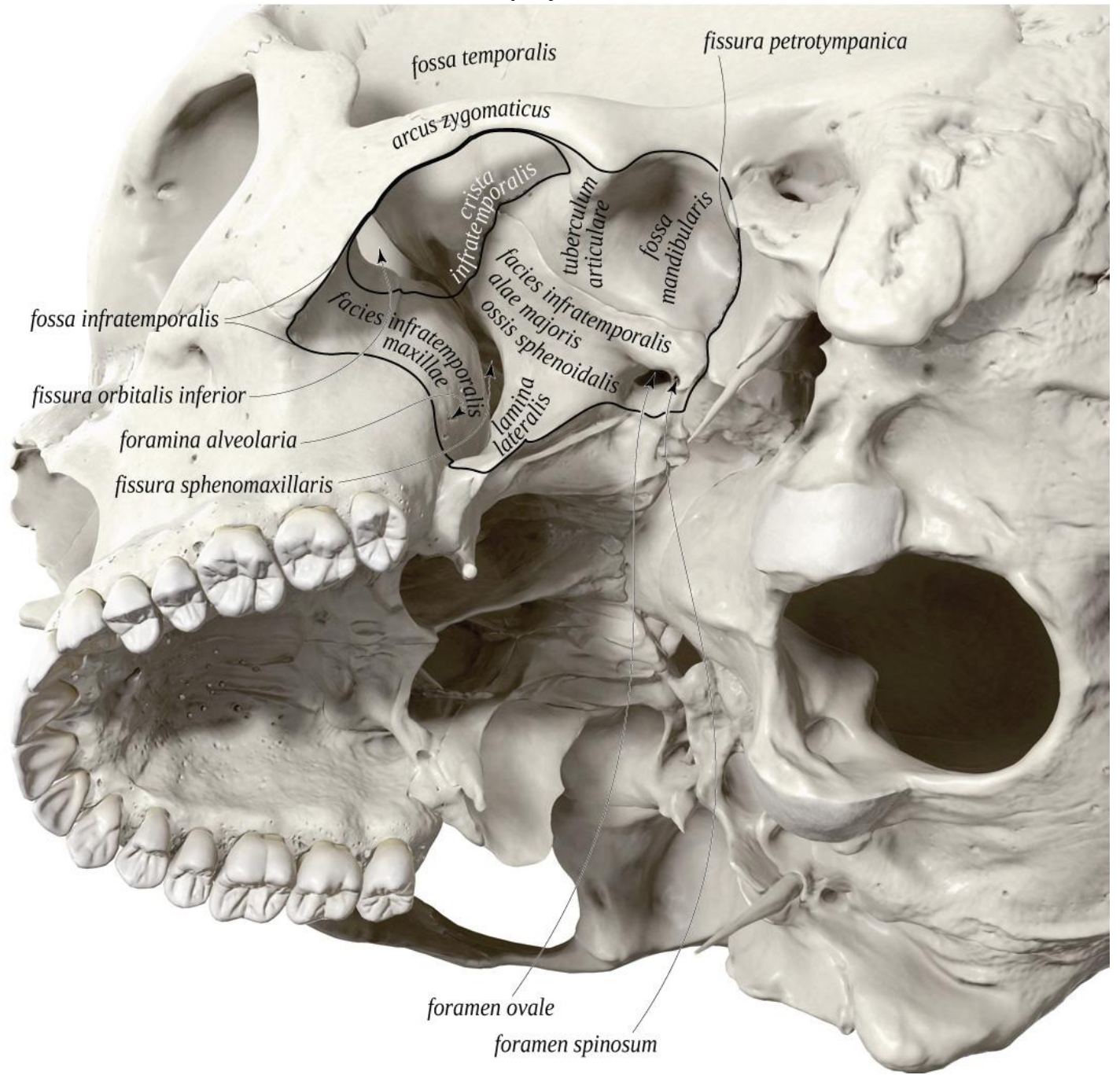

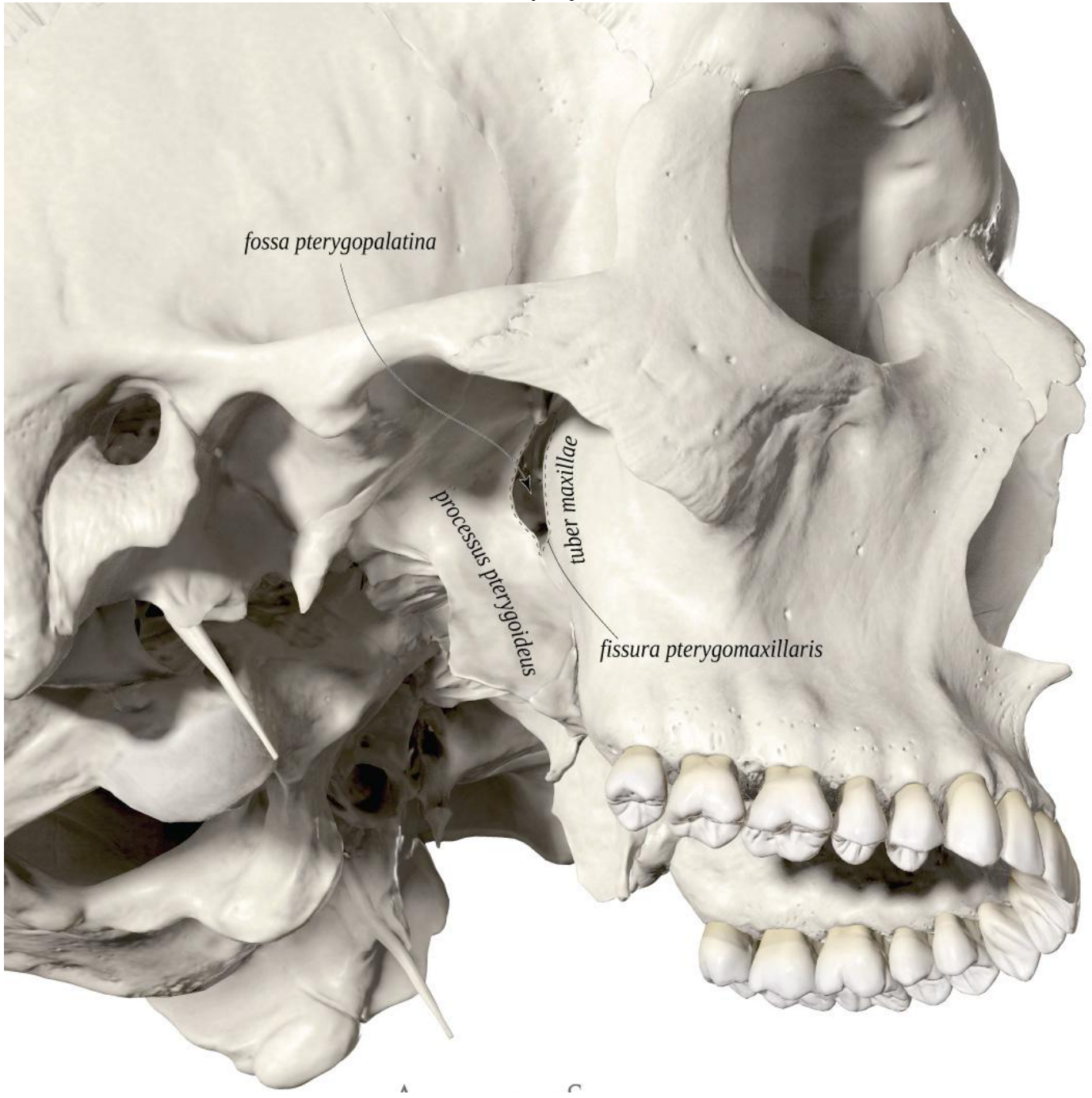

G'ulomov Iqboljon

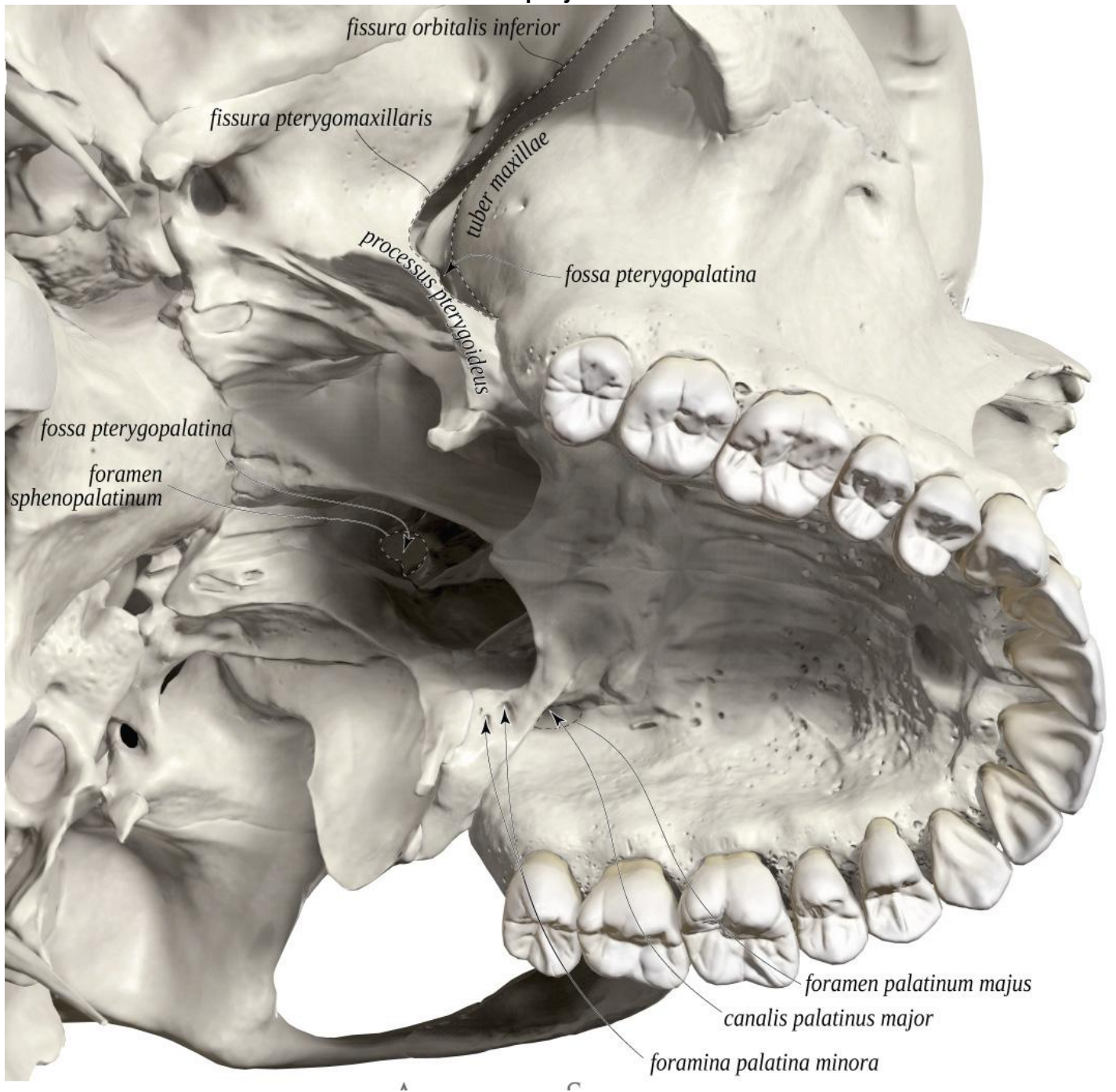

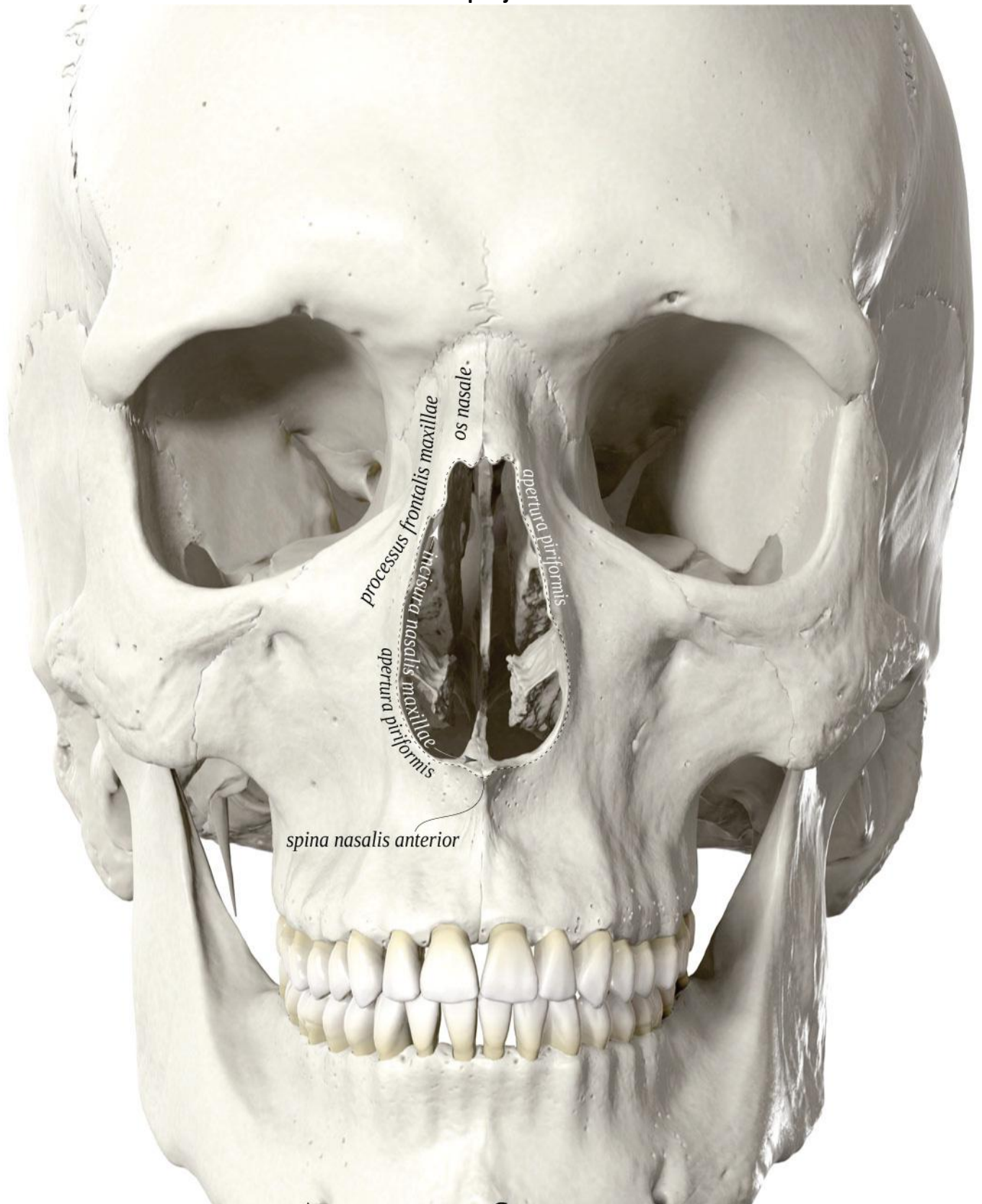

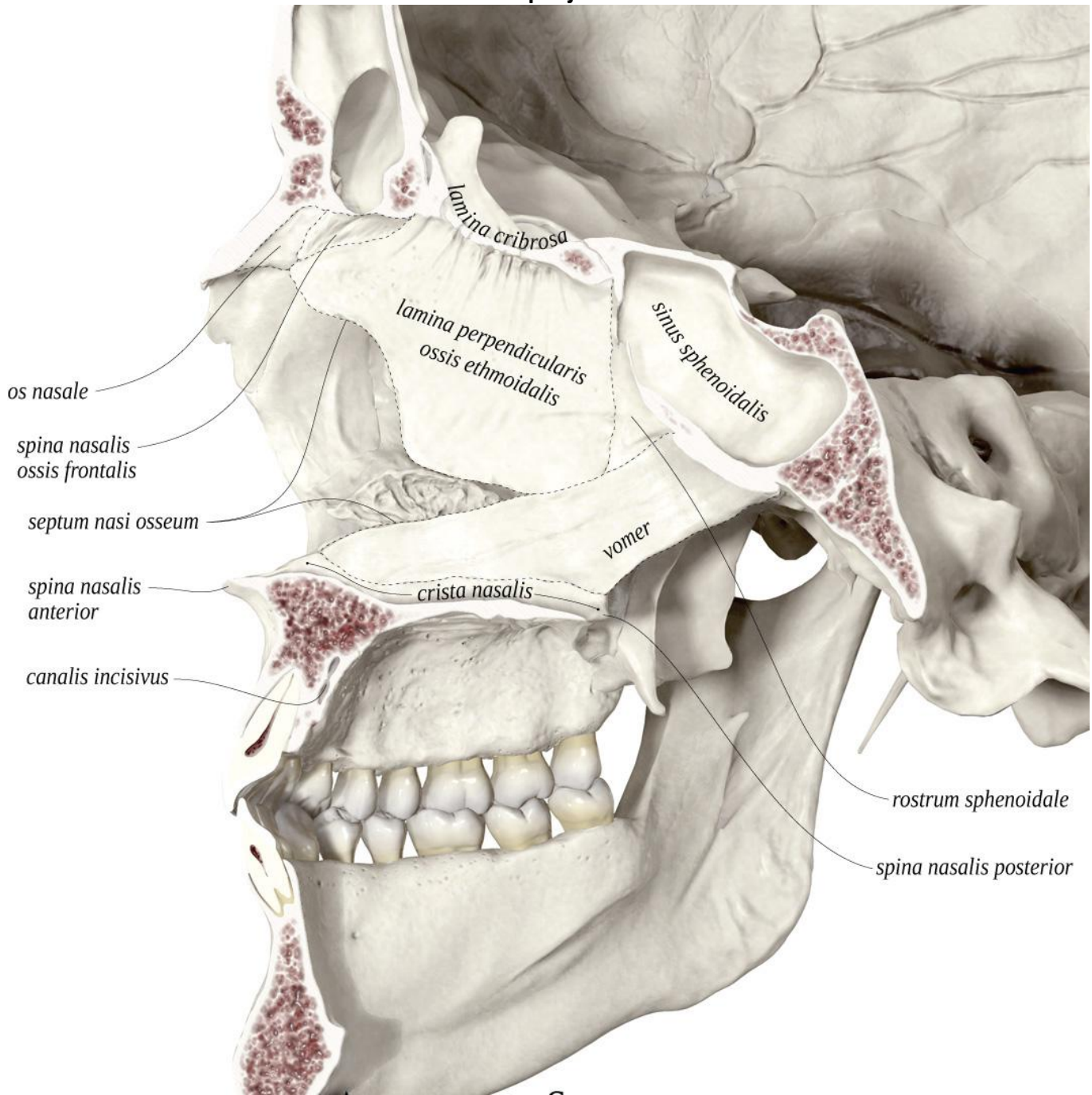

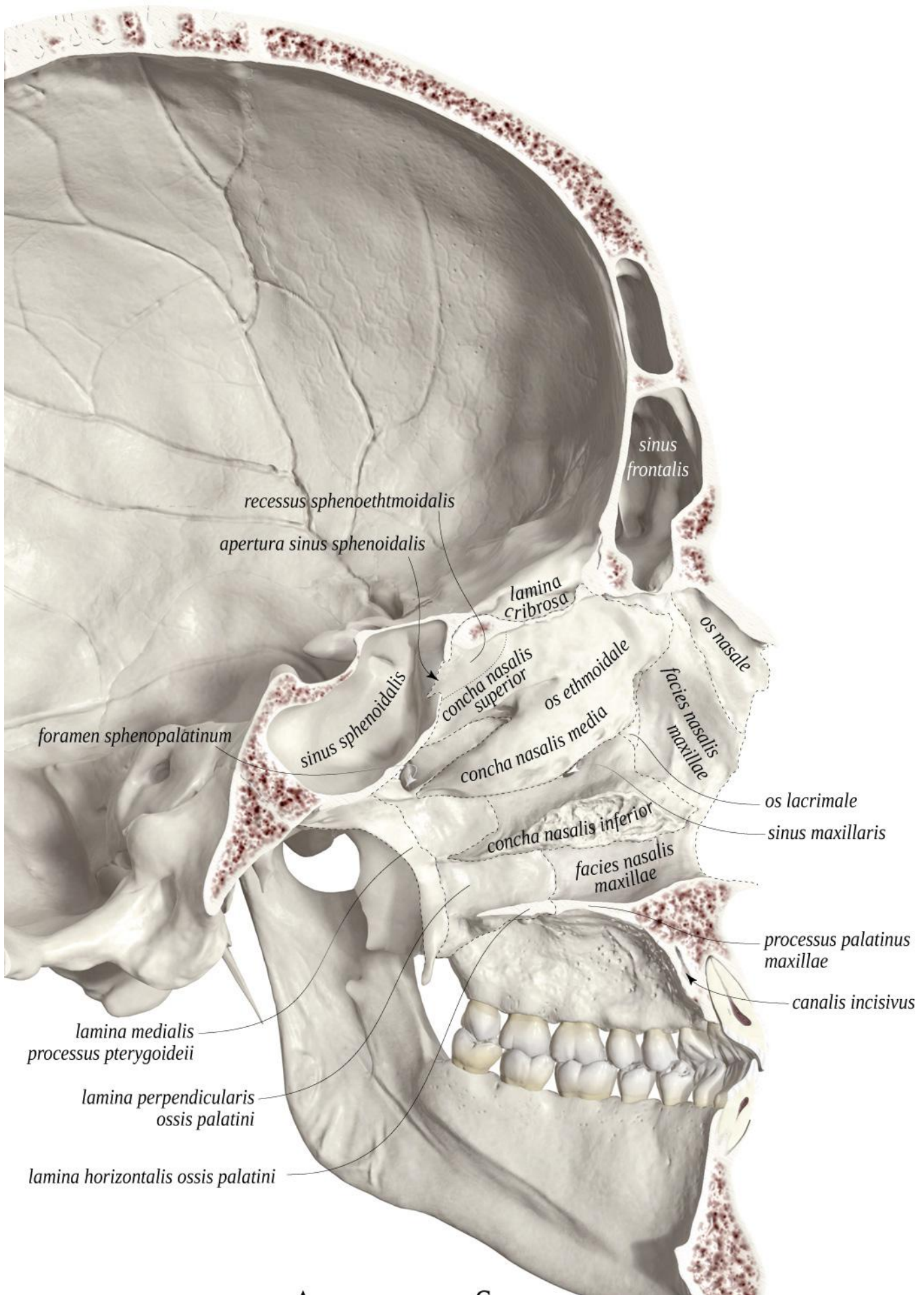

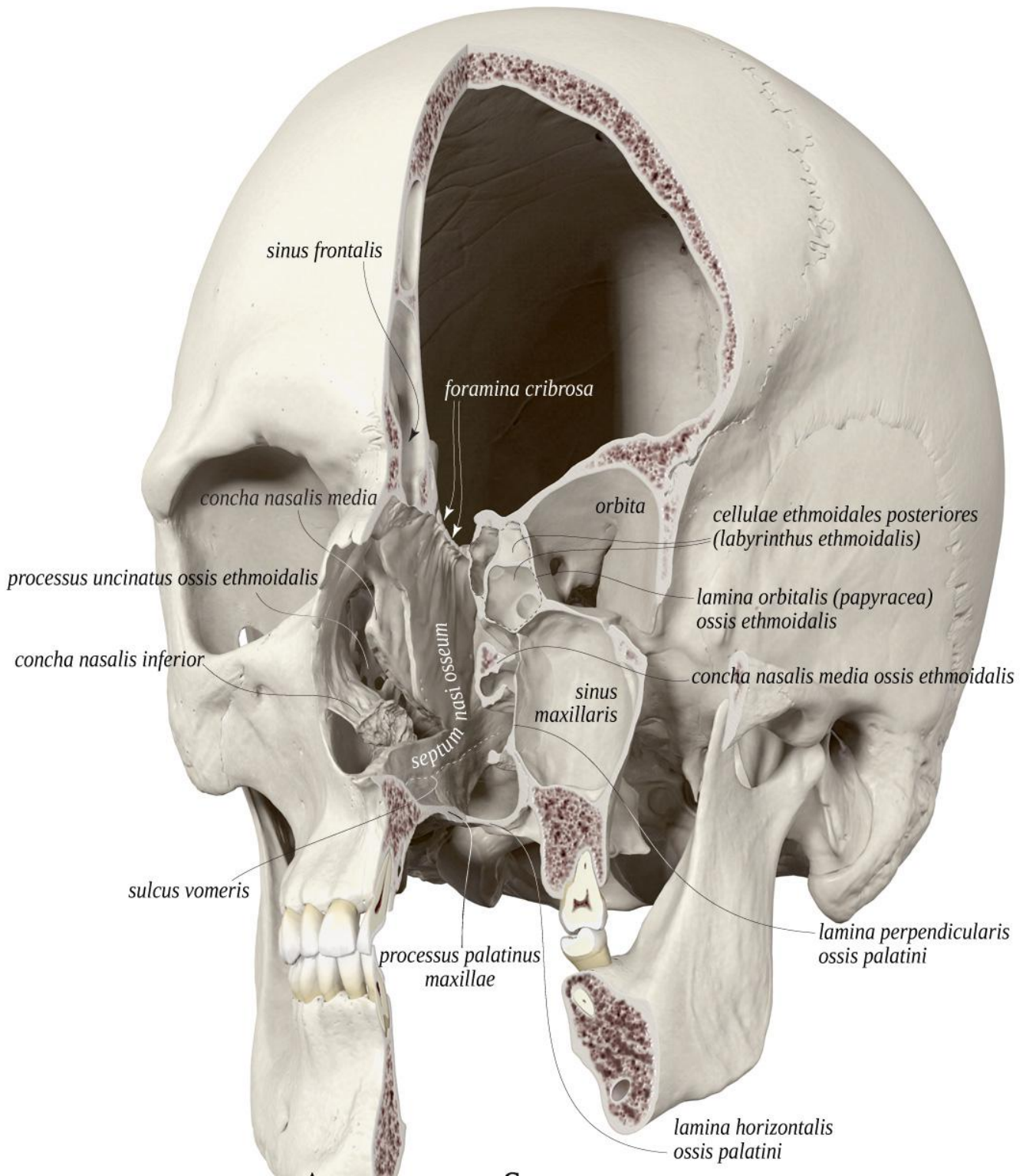

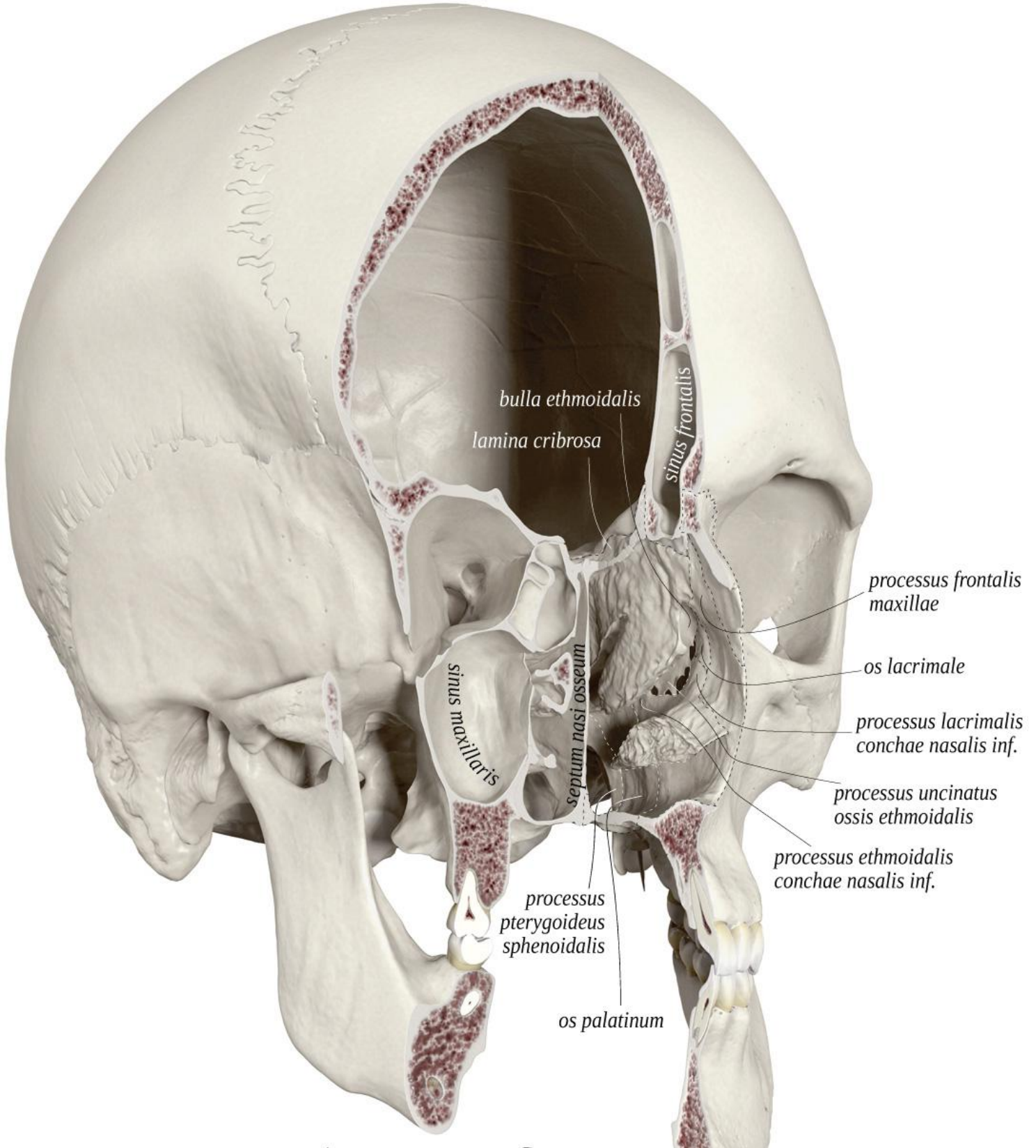

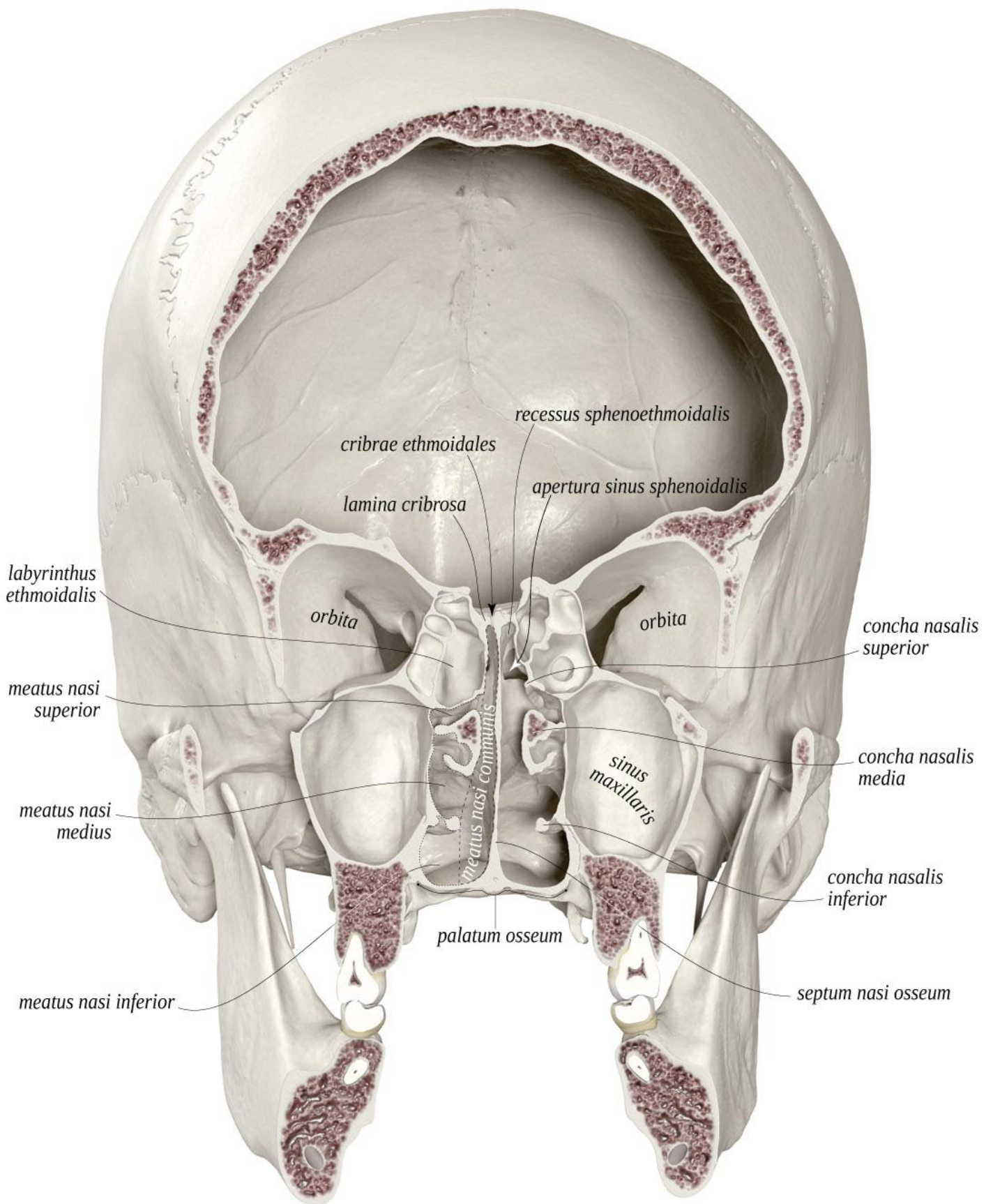

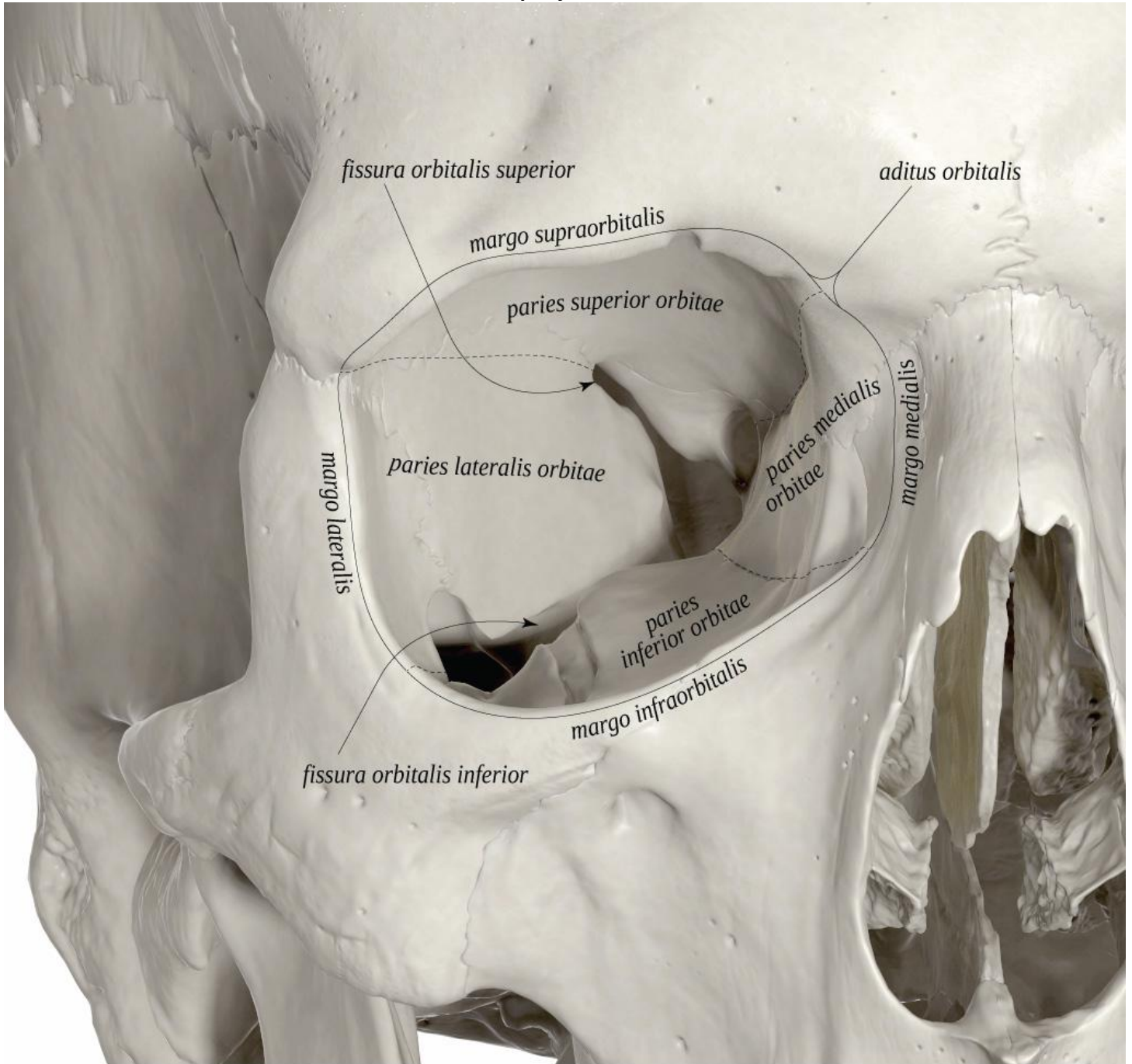

G'ulomov Iqboljon





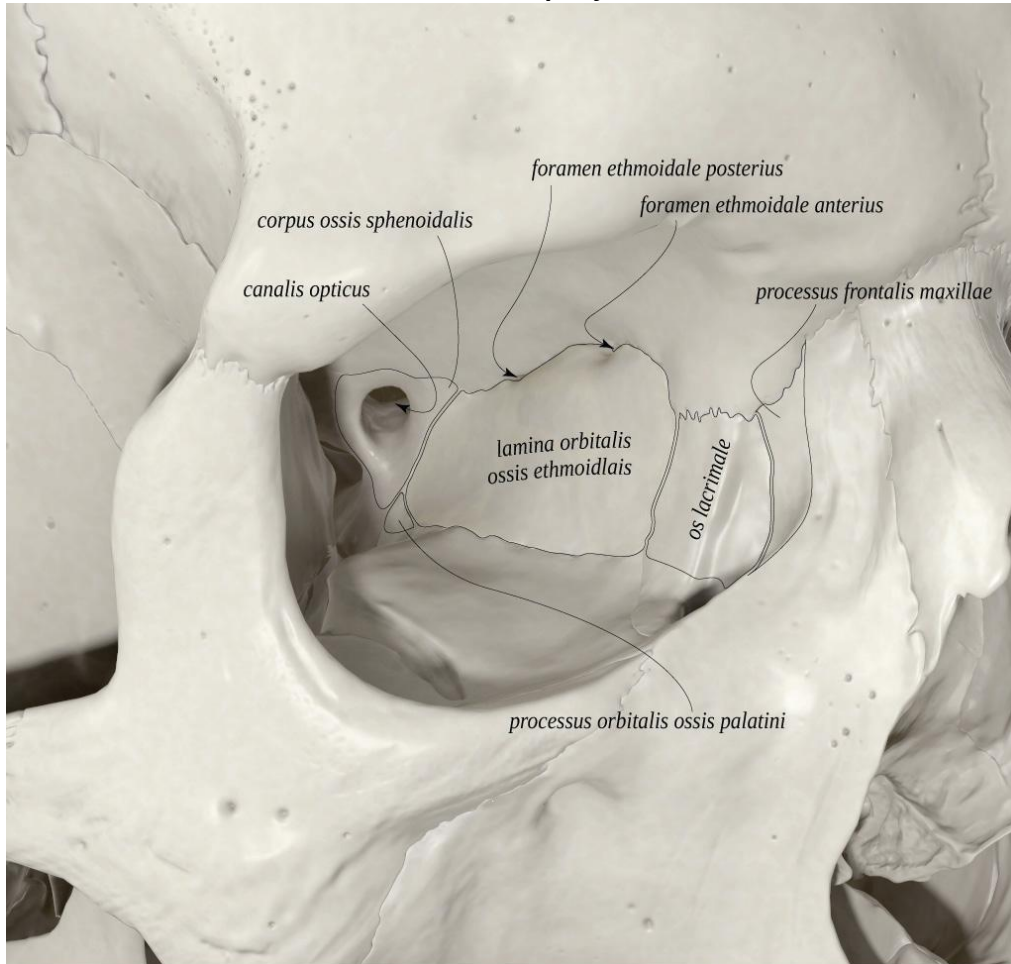

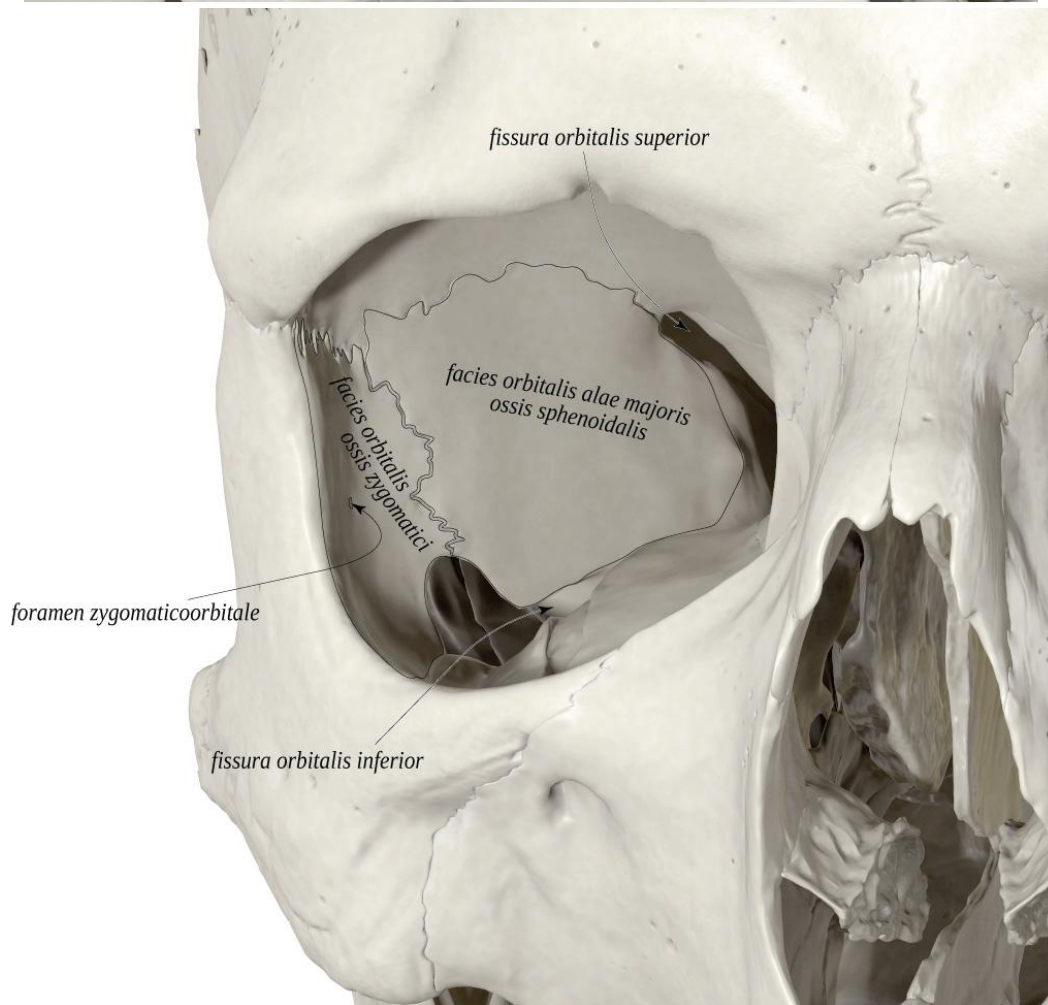

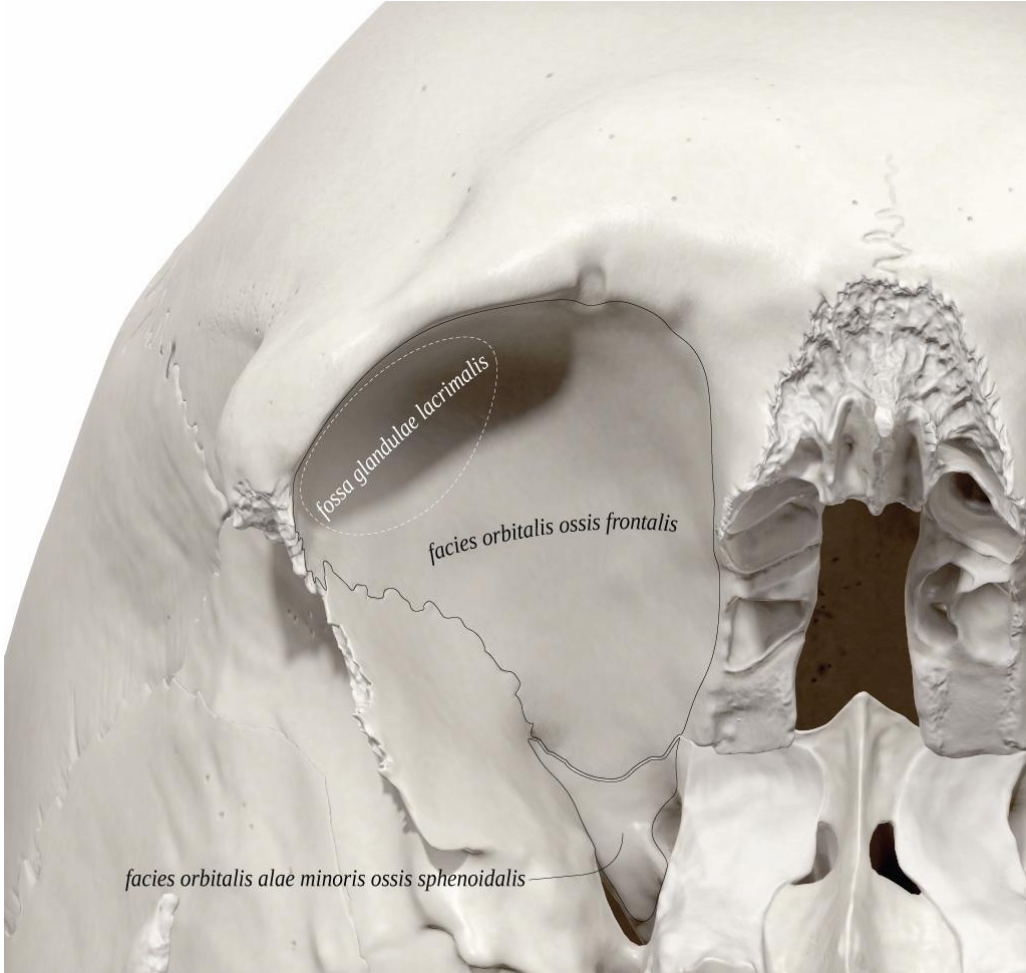

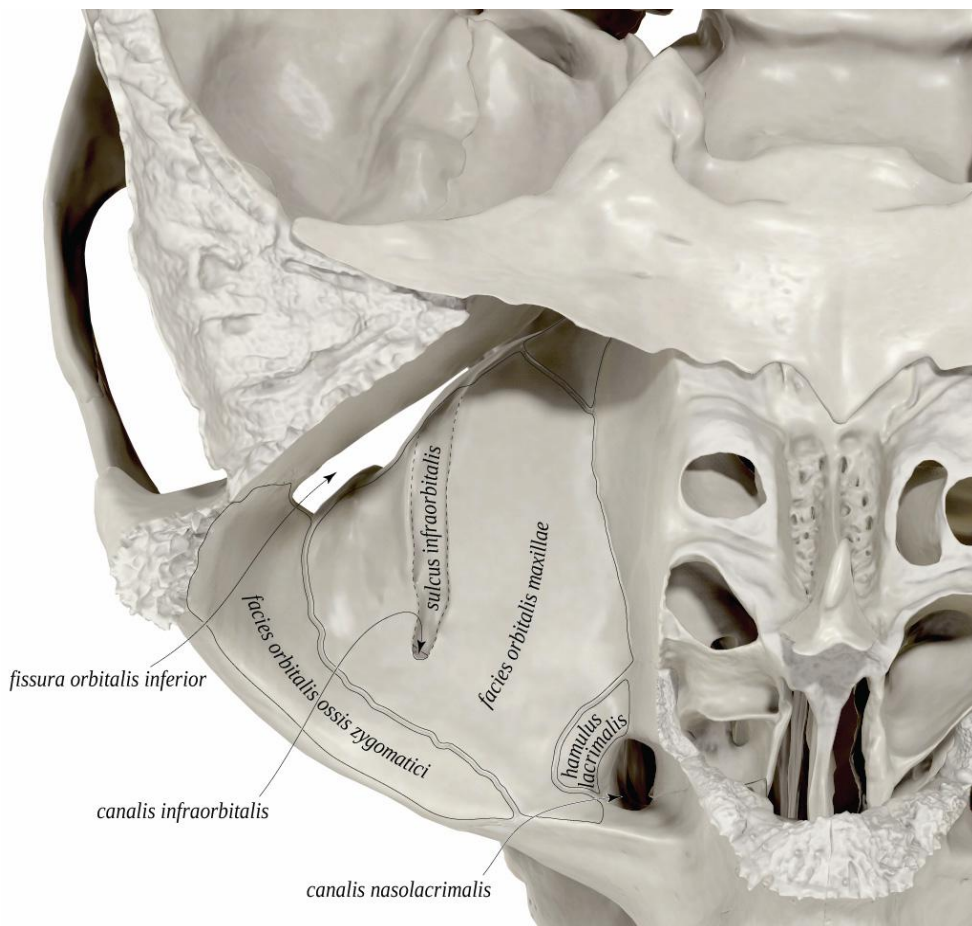

Wednesday, October 13, 2021